

Case report

Open Access

Caecal metastasis from breast cancer presenting as intestinal obstruction

Rashmi Birla*¹, Kamal Kumar Mahawar¹, Mavis Orizu¹,
Muhammad S Siddiqui² and Arun Batra³

Address: ¹Department of General Surgery, University Hospital of Hartlepool, Hartlepool, TS24 9AH, UK, ²Department Of Pathology, University Hospital of Hartlepool, Hartlepool, TS24 9AH, UK and ³Department Of Radiology, University Hospital of Hartlepool, Hartlepool, TS24 9AH, UK

Email: Rashmi Birla* - rbirla@gmail.com; Kamal Kumar Mahawar - kamal_mahawar@hotmail.com; Mavis Orizu - mavis.orizu@nth.nhs.uk; Muhammad S Siddiqui - muhammad.siddiqui@nuth.nhs.uk; Arun Batra - arun.batra@nth.nhs.uk

* Corresponding author

Published: 9 May 2008

Received: 21 November 2007

World Journal of Surgical Oncology 2008, **6**:47 doi:10.1186/1477-7819-6-47

Accepted: 9 May 2008

This article is available from: <http://www.wjso.com/content/6/1/47>

© 2008 Birla et al; licensee BioMed Central Ltd.

This is an Open Access article distributed under the terms of the Creative Commons Attribution License (<http://creativecommons.org/licenses/by/2.0>), which permits unrestricted use, distribution, and reproduction in any medium, provided the original work is properly cited.

Abstract

Background: Gastrointestinal metastasis from the breast cancer are rare. We report a patient who presented with intestinal obstruction due to solitary caecal metastasis from infiltrating ductal carcinoma of breast. We also review the available literature briefly.

Case presentation: A 72 year old lady with past history of breast cancer presented with intestinal obstruction due to a caecal mass. She underwent an emergency right hemicolectomy. The histological examination of the right hemicolectomy specimen revealed an adenocarcinoma in caecum staining positive for Cytokeratin 7 and Carcinoembryonic antigen and negative for Cytokeratin 20, CDX2 and Estrogen receptor. Eight out of 11 mesenteric nodes showed tumour deposits. A histological diagnosis of metastatic breast carcinoma was given.

Conclusion: To the best of our knowledge, this is the first case report of solitary metastasis to caecum from infiltrating ductal carcinoma of breast. Awareness of this possibility will aid in appropriate management of such patients.

Background

Metastasis from the breast cancer to the gastrointestinal tract is rare. Presentation of such patients can mimic that of primary bowel neoplasm and the exact diagnosis is often only made on detailed immunohistochemical study. Appropriate management requires the condition to be kept in mind while dealing with such cases. We report a lady who presented with intestinal obstruction due to solitary caecal metastasis from infiltrating ductal carcinoma of breast. We also review the available literature briefly.

Case presentation

A 72 year old lady presented to us as an emergency with abdominal pain, intermittent vomiting and worsening constipation of a few days duration. She also reported a significant weight loss over past few months. Her relevant past history included rheumatoid arthritis and pT1 N0 M0 carcinoma of the right breast, 3 years ago, for which she underwent wide local excision and axillary node sampling followed by adjuvant radiotherapy. She was also on Arimidex as hormonal therapy. Her general examination was unremarkable and the abdominal examination revealed a

distended abdomen with a suggestion of fullness in the right iliac fossa.

A computed tomography (CT) scan of the abdomen showed a caecal mass causing intestinal obstruction (figure 1). The patient underwent an emergency right hemicolectomy and made a satisfactory postoperative recovery.

At 13 months follow up she had no signs of recurrence of tumour. CT Scan of her chest and abdomen did not show any visceral metastasis. A Magnetic Resonance Imaging Scan and Bone Scan with intravenous MBq Tc 99m-HDP with imaging at 3 hours ruled out bony metastasis. Carcinoembryonic Antigen (CEA) and Cancer Antigen 15-3 (CA153) levels done 6 monthly in the follow up period were within normal limits.

The histology of the wide local excision and axillary sampling specimen had revealed a grade 1 infiltrating ductal carcinoma (Figure 2A and 2B) with no lymphovascular invasion. The tumour was 11 mm in maximum diameter and the closest radial margin was 6 mm inferiorly. None of the thirteen lymph nodes recovered showed any evidence of metastasis. It was positive for both Estrogen and Progesterone receptors. Expression of HER 2 protein was negative. There was only focal ductal carcinoma in situ (DCIS) seen within the tumour.

On histopathological examination of the right hemicolectomy specimen, an ulcerated tumour was identified in the caecum. Multiple sections from the caecum showed an adenocarcinoma with tumour cells in nests and groups

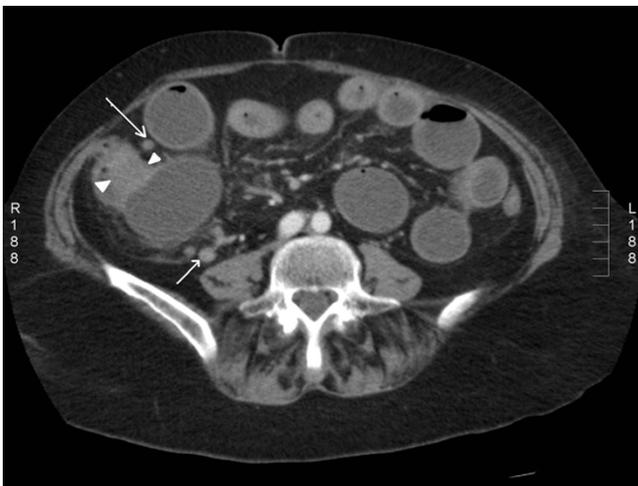

Figure 1
An axial CT image showing dilated small bowel loops and concentric thickening of caecal wall (arrow heads) close to the ileocaecal junction. Pericolic and ileocolic lymphnodes are also seen (arrow).

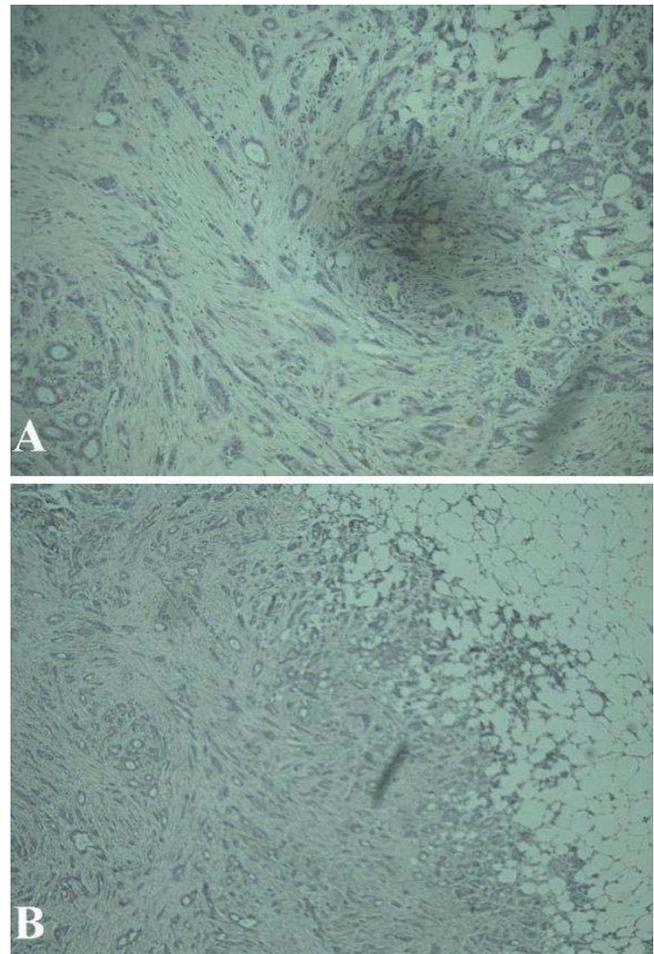

Figure 2
Photomicrograph A) and B): Primary breast infiltrating ductal carcinoma.

with focal cribriform pattern. The tumour extended into the mucosa, muscle and the subserosa. No transformation to malignant epithelium was identified in multiple sections (figure 3A and 3B). Proximal and distal resection margins were tumour free. Immunohistochemistry showed positive staining with Cytokeratin (CK) 7 (figure 4A) and CEA (figure 4B) whereas staining with CK20 (figure 4C), CDX2 (figure 4D) and Estrogen receptor(ER) were negative. Progesterone receptor (PR) showed equivocal nuclear staining. Eight out of eleven mesenteric nodes showed tumour deposits. A histological diagnosis of metastatic breast carcinoma was made in light of the histological pattern of the tumour, previous history of breast cancer, positive immunostaining with CK7 and CEA and negative with CK20 and CDX2.

Discussion

Breast cancer is the commonest cancer in females in the western population. Common sites of metastasis are

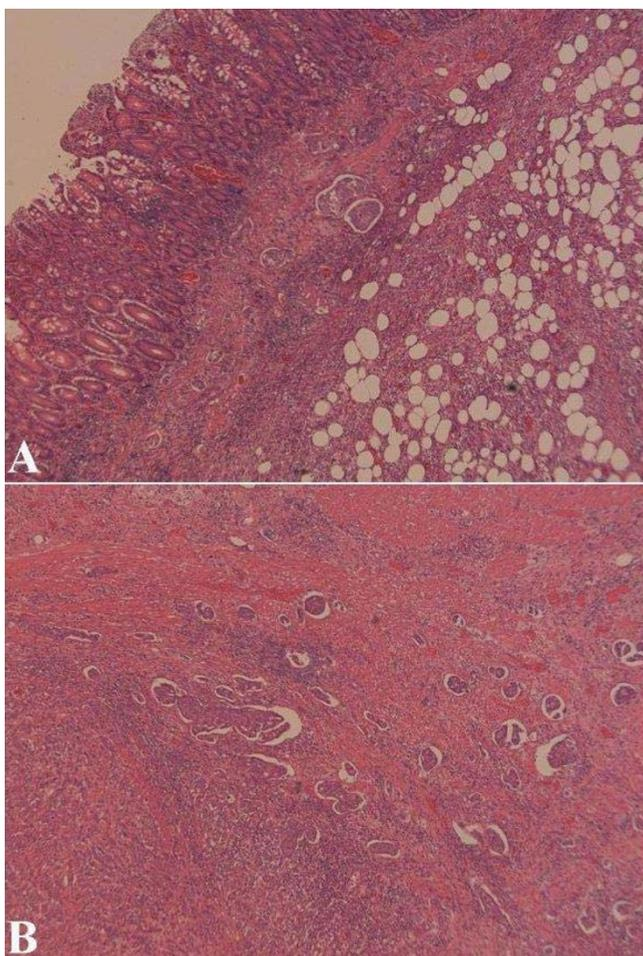

Figure 3
Photomicrograph **A**) H and E stained slide showing tumour groups in the lamina propria, muscle and fat covered by benign colonic mucosa, **B**) Tumour cell groups in the wall and in the vessels.

lymph nodes, bone, lungs, liver, brain and skin. Metastasis to the gastro intestinal tract, though very rare is known, and may require surgical intervention [1,2]. In an autopsy study of 707 patients by Cifuentes and Pickren [3] metastases to the gastrointestinal tract were detected in 16% cases with breast carcinoma (stomach 10%, small intestine 9%, and large intestine 8%). There have been isolated case reports of metastasis to rectum [4] and ileocaecal valve [5].

Although, breast cancer metastases to gastrointestinal tract usually arise from lobular variety and are usually disseminated on presentation, solitary metastasis from ductal carcinoma to the ileocecal valve is reported [5]. Wai Lun Law *et al* [6] have also described a case of scirrhous colonic metastasis, infiltrative in nature from ductal carci-

noma of the breast. However, to the best of our knowledge, this is the only report of solitary metastasis to the caecum from infiltrating ductal carcinoma of the breast.

Patients with a history of breast cancer presenting with anaemia and/or bowel obstruction should be investigated for possible metastasis to bowel [7].

Establishing the histological origin of adenocarcinoma i.e. primary or metastatic however can be challenging. There isn't any single marker available to aid in determining the primary site in cases of metastatic adenocarcinomas, and therefore a combination of markers is often employed.

Metastatic breast cancers are usually positive for CK 7, CEA, ER, PR and gross cystic disease fluid protein 15 (GCDFP 15) [2,8]. CK 7 and CEA positivity is non-specific [5]. However, CK 20 is almost invariably present in gastrointestinal tumours and absent in breast carcinomas [5,9]. JH Legendijk *et al* [10] have also observed in their study that although the immunostaining patterns show a considerable overlap, the breast carcinomas were typically positive for GCDFP-15 and often for ER, and negative for vimentin whereas colonic carcinomas showed prominent positivity for CEA and CK20, while no staining was seen for ER and vimentin.

Seog-Yun Park *et al* [11] have recently proposed a decision tree and a design of multiple-marker panels using 10 markers (CDX2, CK7, CK20, thyroid transcription factor 1 (TTF-1), CEA, MUC2, MUC5AC, SMAD4, ER, GCDFP-15) to determine the origin from seven primary sites (colon, stomach, lung, pancreas, bile duct, breast, ovaries). In their study, they found the immunostaining profile for the origin of metastatic adenocarcinomas from the breast to be GCDFP-15+/TTF-1-/CDX2-/CK7+/CK20- or ER+/TTF-1-/CDX2-/CK20-/CEA-/MUC5AC- and that of colorectal origin to be TTF-1-/CDX2+/CK7-/CK20+ or TTF-1-/CDX2+/CK7-/CK20-/(CEA+ or MUC2+).

In an interesting case report by Santini D *et al*, an increase in Cancer Antigen (CA) 19.9 was used to diagnose ileocaecal valve metastasis from breast cancer in an otherwise asymptomatic patient [12].

Hence positive staining for CK 7 and negative staining for CK 20 and CDX2 in our patient favours a diagnosis of metastatic breast carcinoma [2,5,8,9,11].

The original breast cancer was positive for both ER and PR. The histopathological specimen of caecal tumour after right hemicolectomy stained negative for ER and equivocal for PR. Such discordance in hormone receptor status between primary and metastatic breast cancer lesions has

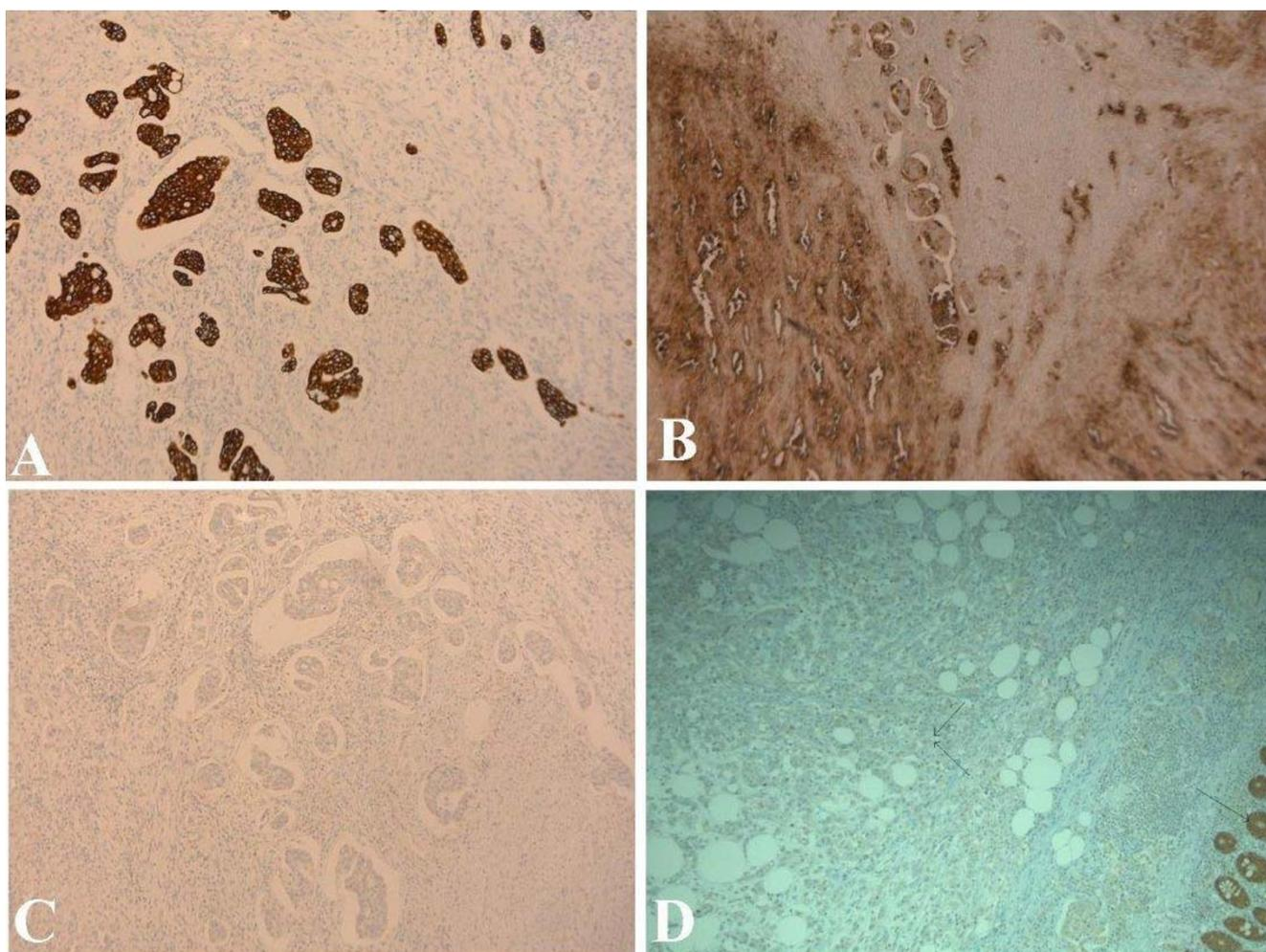

Figure 4
 photomicrograph **A)** Immunostaining showing CK7 positivity in tumour cell groups. **B):** Immunostaining showing CEA positivity in tumour cell groups. **C):** Immunostaining showing CK20 negativity in tumour cell groups. **D):** Immunostaining for CDX2. There is positive staining in normal colonic mucosa (single arrow) whereas the tumour beneath the mucosa stains negative (two arrows).

been noted by other authors [13,14] previously. Lower EE *et al* [13] noticed a higher incidence of discordance with distant metastasis compared to local recurrence.

Heterogeneity in receptor status within a tumour mass has also been described [15]. There is no consensus on possible causes but endocrine treatment, variations in tissue sampling and technical difficulty have been suggested for the discordance in the receptor status [13,16].

It is important to be aware of the possibility of gastrointestinal metastasis from breast as the management may be different from a primary bowel neoplasm. Metastatic breast cancer with intestinal involvement may warrant systemic hormonal or chemotherapy either alone or combined with surgery [17]. In our case, we did not suspect

the lesion to be a caecal metastasis from breast until indicated by histopathology. Also, since the patient was obstructed, she needed the surgery on emergency basis. Both these factors precluded any possible preoperative systemic anti cancer treatment in this patient. An initial attempt at postoperative adjuvant chemotherapy also had to be quickly abandoned due to poor patient tolerance.

Bowel surgery in post mastectomy patients who have undergone Transverse Rectus Abdominis Myocutaneous (TRAM) flap would need careful preoperative planning of surgical incision and any possible stoma [6].

There have been interesting case reports in literature, of metastatic breast cancer presenting with bowel perforation in patients receiving chemotherapy [18,19] as well as

those not receiving chemotherapy [20]. Daniel A *et al* [21] have reported a case of oesophageal perforation in a patient with oesophageal metastasis from breast. Careful evaluation of gastrointestinal tract in patients with advanced breast cancer receiving chemotherapy may prevent intestinal perforation [19].

Conclusion

Gastrointestinal metastasis from breast carcinoma may mimic primary bowel neoplasm in presentation. Immunohistochemistry may aid in differentiating between the two conditions. Accurate diagnosis will help in formulating a proper management plan. Surgeons should bear this condition in mind while treating patients with a past history of breast cancer presenting with bowel obstruction.

List of abbreviations

CK: Cytokeratin; CEA: Carcinoembryonic antigen; ER: Estrogen receptor; PR: Progesterone receptor; GCDPF: Gross cystic disease fluid protein; CA: Cancer antigen; DCIS: Ductal carcinoma in situ; CT: Computed tomography; MRI: Magnetic Resonance Imaging; TRAM: Transverse Rectus Abdominis Myocutaneous

Competing interests

The authors declare that they have no competing interests.

Authors' contributions

RB reviewed the literature and wrote the manuscript. KM conceived the case report and helped with writing of the manuscript. MO helped in collecting the images. MS was pathologist on the case, and helped with pathological sections in the manuscript. AB helped with the radiological images. All authors read the manuscript and agreed with it.

Acknowledgements

Written informed consent was obtained from the patient for publication of this case report and any accompanying images.

References

- Asch MJ, Wiedel PD, Habib DV: **Gastrointestinal metastases from carcinoma of the Breast: Autopsy study and 18 cases requiring operative intervention.** *Arch Surg* 1968, **96(5)**:840-843.
- Tohfe M, Shami P, Aftimos G, Saade M: **Gastrointestinal metastases from breast cancer: a case report.** *Southern Medical Journal* 2003, **96(6)**:624-625.
- Cifuentes N, Pickren JW: **Metastases from carcinoma of mammary gland: an autopsy study.** *J Surg Oncol* 1979, **11(3)**:193-205.
- Bamias A, Baltayiannis G, Kamina S, Fatouros M, Lymperopoulos E, Agnanti N, Tsianos E, Pavlidis N: **Rectal metastases from lobular carcinoma of the breast: Report of a case and literature review.** *Annals of Oncology* 2001, **12**:715-718.
- Hsieh P, Yeh C, Chen J, Changchien C: **Ileocecal breast carcinoma metastasis: Letter to the Editor.** *International Journal of Colorectal Disease* 2004, **19(6)**:607-608.
- Law W, Chu K: **Scirrhous colonic metastasis from ductal carcinoma of the breast.** *Dis Colon Rectum* 2003, **46(10)**:1424-1427.
- Michalopoulos A, Papadopoulos V, Zatagias A, Fahantidis E, Apostolidis S, Haralabopoulos E, Netta S, Sasopoulou I, Harlaftis N: **Metastatic breast adenocarcinoma masquerading as colonic primary: Report of two cases.** *Techniques in Coloproctology* 2004, **8(1)**:s135-s137.
- Franceschini G, Manno A, Mulè A, Verbo A, Rizzo G, Sermoneta D, Petito L, D'alba P, Maggiore C, Terribile D, Masetti R, Coco C: **Gastro-intestinal symptoms as clinical manifestation of peritoneal and retroperitoneal spread of an invasive lobular breast cancer: report of a case and review of the literature.** *BMC Cancer* 2006, **6**:193.
- Tot T: **The role of cytokeratins 20 and 7 and estrogen receptor analysis in separation of metastatic lobular carcinoma of the breast and metastatic signet ring cell carcinoma of the gastrointestinal tract.** *APMIS* 2000, **108(6)**:467-472.
- Legendijk JH, Mullink H, van Diest PJ, Meijer GA, Meijer CJ: **Immunohistochemical differentiation between primary adenocarcinomas of the ovary and ovarian metastases of colonic and breast origin: Comparison between a statistical and an intuitive approach.** *Journal of Clinical Pathology* 1999, **52**:283-290.
- Seog-Yun Park, Baek-Hee Kim, Jung-Ho Kim, Sun Lee, Kang Gyeong Hoon: **Panels of immunohistochemical markers help determine primary sites of metastatic adenocarcinoma.** *Arch Pathol Lab Med* 2007, **131**:1561-1567.
- Santini D, Altomare A, Vincenzi B, Perrone G, Bianchi A, Rabitti C, Montesarchio V, Esposito V, Baldi A, Tonini G: **An increase of CA 19.9 as the first clinical sign of ileocecal valve metastasis from breast cancer.** *In Vivo* 2006, **20(1)**:165-168.
- Lower EE, Glass EL, Bradley DA, Blau R, Heffelfinger S: **Impact of metastatic estrogen receptor and progesterone receptor status on survival.** *Breast Cancer Res Treat* 2005, **90(1)**:65-70.
- Holdaway IM, Bowditch JV: **Variation in receptor status between primary and metastatic breast cancer.** *Cancer* 1983, **52(3)**:479-485.
- Osborne CK: **Heterogeneity in hormone receptor status in primary and metastatic breast cancer.** *Semin Oncol* 1985, **12(3)**:317-326.
- Jakesz R, Dittrich C, Hanusch J, Kolb R, Lenzhofer R, Moser K, Rainer H, Reiner G, Schemper M, Spona J, *et al.*: **Simultaneous and sequential determinations of steroid hormone receptors in human breast cancer: Influence of intervening therapy.** *Ann Surg* 1985, **201(3)**:05-310.
- Signorelli C, Pomponi-Formiconi D, Nelli F, Francesco Pollera C: **Single colon metastasis from breast cancer a clinical case report.** *Tumori* 2005, **91**:424-427.
- Seewaldt V, Cain JM, Greer BE, Tamimi H, Figge DC: **Bowel complications with taxol therapy.** *J Clin Oncol* 1993, **11**:1198.
- Hata K, Kitayama J, Shinozaki M, Komuro Y, Watanabe T, Takano T, Iwase S, Nagawa H: **Intestinal perforation due to metastasis of breast carcinoma, with special Reference to Chemotherapy: a Case Report.** *Japanese Journal of Clinical Oncology* 2001, **31**:162-164.
- Cornu-Labat G, Ghani A, Smith DJ, McDonald AD, Kasirajan K: **Small-bowel perforation secondary to metastatic carcinoma of the breast.** *Am Surg* 1998, **64(4)**:312.
- Anaya Daniel A, Mujun Yu Riyad Karmy-Jones: **Esophageal Perforation in a Patient With Metastatic Breast Cancer to Esophagus.** *Ann Thorac Surg* 2006, **81**:1136-1138.

Publish with **BioMed Central** and every scientist can read your work free of charge

"BioMed Central will be the most significant development for disseminating the results of biomedical research in our lifetime."

Sir Paul Nurse, Cancer Research UK

Your research papers will be:

- available free of charge to the entire biomedical community
- peer reviewed and published immediately upon acceptance
- cited in PubMed and archived on PubMed Central
- yours — you keep the copyright

Submit your manuscript here:
http://www.biomedcentral.com/info/publishing_adv.asp

