CASE REPORT



Warfarin-related nephropathy with acute kidney injury in a patient with immunoglobulin A nephropathy

Hiroki Ishii¹ · Keiji Hirai¹ · Katsunori Yanai¹ · Taisuke Kitano¹ · Mitsutoshi Shindo¹ · Haruhisa Miyazawa¹ · Kiyonori Ito¹ · Yuichiro Ueda¹ · Yoshio Kaku¹ · Taro Hoshino¹ · Honami Mori¹ · Susumu Ookawara¹ · Yoshihiko Ueda² · Yoshiyuki Morishita¹

Received: 11 September 2017 / Accepted: 21 March 2018 / Published online: 24 March 2018 © Japanese Society of Nephrology 2018

Abstract

A 55-year-old man with Marfan syndrome taking warfarin for anticoagulant therapy after aortic valve replacement developed acute kidney injury (serum creatinine level of 9.01 mg/dL) and gross macrohematuria. Renal biopsy showed red cell casts in the renal tubules, glomerular crescent formation in the glomeruli with immunoglobulin A deposition, and global sclerosis. Based on these findings, the patient was diagnosed with warfarin-related nephropathy with acute kidney injury characterized by immunoglobulin A nephropathy with crescents. The warfarin was withdrawn, and his hematuria and renal function improved without immunosuppressive agents.

Keywords Acute kidney injury · Warfarin-related nephropathy · Immunoglobulin A nephropathy · Crescents

Introduction

Warfarin is widely used as anticoagulant therapy to prevent primary and secondary thromboembolic events. Several adverse effects of warfarin therapy on the kidney have been reported; these adverse effects are collectively called warfarin-related nephropathy, which is characterized by hematuria and acute kidney injury [1–4]. This condition is more common in patients with than without renal diseases, including immunoglobulin A (IgA) nephropathy, nephrosclerosis, focal segmental glomerulosclerosis, and lupus nephritis [5]. In most cases of warfarin-related nephropathy, red blood cell casts in the renal tubules obstruct urine flow, resulting in acute kidney injury; however, the glomeruli are not usually involved [5]. We herein report a case of warfarin-related nephropathy characterized by crescents in the glomeruli in addition to red blood cell casts in the renal tubules in a patient with IgA nephropathy.

Keiji Hirai keijihirai@kfy.biglobe.ne.jp

Case report

A 55-year-old man underwent aortic valve replacement with a mechanical valve at the age of 42 years for the treatment of aortic regurgitation due to Marfan syndrome. He began taking warfarin as an anticoagulant agent after the operation. Most recently, he had been taking warfarin at 3 mg/ day, aspirin at 100 mg/day, lansoprazole at 15 mg/day, and ticlopidine at 200 mg/day. His last checkup (7 months before admission) had revealed mild microscopic hematuria without proteinuria, normal renal function (serum creatinine level of 0.76 mg/dL), and a prothrombin time-international normalized ratio (PT-INR) of 1.14. He noticed gross macrohematuria 8 days before admission. He underwent a work-up for the gross macrohematuria 2 days before admission, and severe renal impairment was found. He was then referred to our nephrology center for diagnosis and treatment of his renal impairment.

Upon admission, mild leg edema was detected, but no extrarenal bleeding was observed. His systolic/diastolic blood pressure was 168/94 mmHg. His serum creatinine level was elevated at 9.01 mg/dL, and his PT-INR was prolonged to 3.75 beyond the treatment range. Urinalysis showed macrohematuria and numerous microscopic foci of hematuria with many dysmorphic red blood cells and moderate proteinuria at 0.95 g/gCr. The patient was negative for

Division of Nephrology, First Department of Integrated Medicine, Saitama Medical Center, Jichi Medical University, 1-847 Amanuma-cho, Omiya-ku, Saitama, Saitama, Japan

² Department of Diagnostic Pathology, Dokkyo University Koshigaya Medical Center, Saitama, Japan

antineutrophil cytoplasmic antibody, antiglomerular basement membrane antibody, antinuclear antibody, and antistreptolysin O. The concentrations of serum complement, such as C3 and C4, were within the normal range. The other laboratory data obtained at admission are shown in Table 1. Ultrasonography and computed tomography showed that the size of the bilateral kidneys was normal with no urinary tract obstruction. Warfarin was suspended, because the PT-INR

Table 1 Laboratory results on admission

Examination	Value	Reference range		
Blood test				
White blood cells (/µL)	18,960	3,900–9,800		
Red blood cells (/µL)	365×10^{4}	$427 - 570 \times 10^4$		
Hemoglobin (g/dL)	12.0	12.0-17.6		
Hematocrit (%)	35.4	39.8-51.8		
Mean corpuscular volume	97.0	83-101		
Platelets ($\times 10^3/\mu L$)	389	130-369		
Sodium (mEq/L)	136	138–145		
Potassium (mEq/L)	5.0	3.6-4.8		
Chloride (mEq/L)	101	100-110		
Calcium (mg/dL)	7.9	8.6-10.1		
Phosphate (mg/dL)	4.6	2.7-4.6		
Blood urea nitrogen (mg/dL)	75	8–20		
Creatinine (mg/dL)	9.01	0.65 - 1.07		
Blood glucose (mg/dL)	157	70-100		
HbA1c (%)	5.1	4.6-6.2		
IgG (mg/dL)	1,922	870-1,700		
IgA (mg/dL)	392	110-410		
IgM (mg/dL)	48	33-190		
Antistreptolysin O (U/mL)	91	<250		
C3 (mg/dL)	116	65–135		
C4 (mg/dL)	24	13–35		
CH50 (U/mL)	48.4	30.0-45.0		
Antinuclear antibody	40	<40		
PR3-ANCA (IU/mL)	< 1.0	< 1.0		
MPO-ANCA (IU/mL)	< 1.0	<1.0		
Antiglomerular basement mem- brane antibody (IU/mL)	< 1.0	<3.5		
Urinary test				
Red blood cells (/HPF)	Numerous (dysmor- phic)	<5		
Proteinuria (g/gCr)	0.95	< 0.15		
Urinary β 2-microglobulin (µg/L)	11,521	<230		

ANCA antineutrophil cytoplasmic antibody, *HbA1c* hemoglobin A1c, *IgA* immunoglobulin A, *IgG* immunoglobulin G, *IgM* immunoglobulin M, *C3* complement component 3, *C4* complement component 4, *CH50* 50% complement activity, *MPO* myeloperoxidase, *PR-3* proteinase-3, *HPF* high-power field

was prolonged beyond the treatment range and gross hematuria was present. After the PT-INR had normalized, renal biopsy was performed with administration of heparin on the 9th hospital day. The histological analysis revealed that 13% (7/53) of the glomeruli showed crescents (11% cellular crescents and 2% fibrocellular crescents) (Fig. 2a) and that 38% (20/53) of the glomeruli showed global sclerosis (Fig. 2b). The mesangial matrix showed mildly increased cellularity and IgA and C3 deposition (Fig. 2c, d). Electron microscopy showed the presence of electron-dense deposits in mesangial areas (Fig. 2e). No subepithelial or endothelial deposits were observed. Several red blood cell casts were observed in the renal tubules (Fig. 2f). Perls' Prussian blue stain revealed hemosiderin deposition in 20% of the proximal tubular epithelial cells (Fig. 2g). Based on these histological findings, the patient was diagnosed with acute kidney injury with warfarin-related nephropathy in the presence of IgA nephropathy. He was treated by supportive care including infusion of extracellular fluid solution without any immunosuppressive agents. On the 11th hospital day, his serum creatinine level decreased to 4.8 mg/dL. The gross macrohematuria and proteinuria also decreased. The warfarin was then carefully resumed at a dose of 1 mg/day. His renal function and macrohematuria and proteinuria gradually improved, and he was discharged from our center on the 15th hospital day. He has since received regular outpatient treatment in our department. At 18 months after discharge, his serum creatinine level had decreased to 1.43 mg/dL, his proteinuria had decreased to the normal range (0.06 g/gCr), and his urine continued to show microscopic hematuria (50-100 red blood cells per high-power field) (Fig. 1).

Discussion

We have herein described a case of warfarin-related nephropathy with crescents leading to acute kidney injury in a patient with IgA nephropathy. Warfarin-related nephropathy has been reported to induce acute kidney injury [4]. The mechanism of acute kidney injury by warfarin is considered to involve obstruction of tubules by red blood cell casts and hemoglobin-induced nephrotoxicity. These pathological changes are induced by glomerular bleeding caused by the over-anticoagulation effect of warfarin [6, 7]. A previous study showed that over-anticoagulation due to a warfarin overdose and a PT-INR that exceeds 3.0 may be considered to cause glomerular bleeding [8]. In the present case, the PT-INR was prolonged to 3.75, and this over-anticoagulation by warfarin may have triggered the warfarin-related nephropathy. The cause of the prolonged PT-INR could not be identified. The PT-INR often shows considerable intra-patient **Fig. 1** Patient's clinical course. The horizontal axis shows the number of days from admission. A renal biopsy was performed on the 9th hospital day. Cr, creatinine

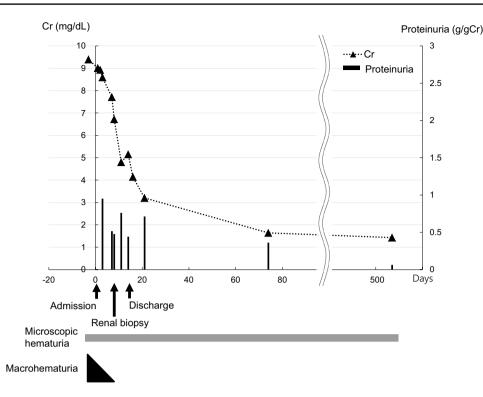

variability. Various factors such as patients' adherence, drug interactions, comorbidities, and acute illnesses are known to influence the PT-INR. No factors that may affect the PT-INR were identified in the present case. Another study revealed that the histological findings of warfarin-related nephropathy are characterized by the obstruction of a low percentage of tubules (2-20%) with red blood cell casts and no active glomerular lesions [9]. In a different study, accumulation of hemosiderin (iron-based degraded hemoglobin from red blood cells) was detected in the renal tubulointerstitial space [10]. The histological changes of the kidney in the present case are consistent with those in previous reports. Notably, most patients with warfarin-related nephropathy reportedly have underlying kidney diseases including IgA nephropathy (Table 2) [5, 11–14]. In addition, cellular and fibrocellular crescents were observed in 13% of the glomeruli of our patient. To our knowledge, this is the first study to show crescentic changes in the glomeruli in association with warfarin-related nephropathy. The patient may have had IgA nephropathy as an underlying renal disease, because the renal biopsy showed mildly increased mesangial

matrix cellularity and IgA and C3 deposition on immunofluorescent staining. The microscopic hematuria before and after admission also suggests this possibility. Furthermore, the elevations of serum IgA level and IgA/C3 ratio, which can predict diagnosis of IgA nephropathy, were observed in this patient [15]. Macrohematuria-induced acute kidney injury has been reported in several cases of IgA nephropathy. However, we consider that the cause of acute kidney injury in this case was warfarin-related nephropathy rather than IgA nephropathy. First, there was no evidence of prior infection. Prior infection was reportedly observed in many cases of IgA nephropathy with macrohematuria. Second, mesangial proliferation was mild. In one study, diffuse mesangial proliferation was observed in all patients with AKI and concurrent IgA nephropathy [16]. Third, deposition of IgA with immunofluorescence staining in the kidney was mild. Immunofluorescence staining showed strong IgA staining in patients with AKI with IgA nephropathy, but not in patients with warfarin nephropathy [5]. Conversely, a relationship among Marfan syndrome, IgA nephropathy, and warfarin nephropathy has not been reported. Further

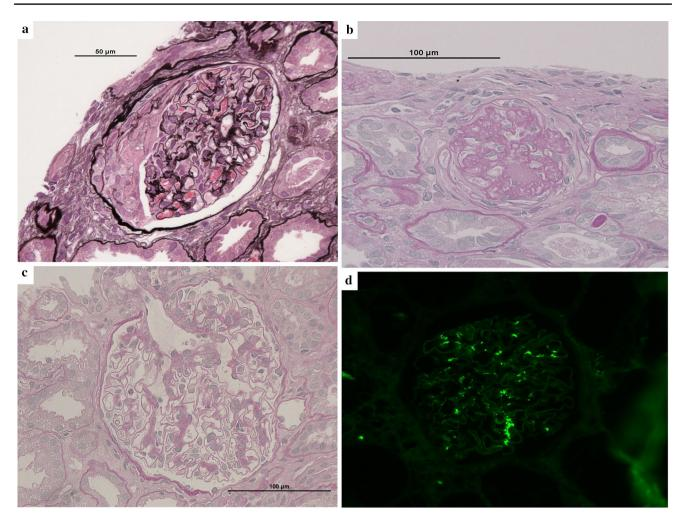

Fig. 2 Renal biopsy findings. **a** Glomerulus with cellular crescentic formation (periodic acid-Schiff stain; magnification, $\times 400$). **b** Glomerulus with global sclerosis (periodic acid–Schiff stain; magnification, $\times 400$). **c** Glomerulus with increased mesangial cellularity (periodic acid-Schiff stain; magnification, $\times 400$). **d** Granular mesangial IgA deposits (immunofluorescence; magnification, $\times 200$). *IgA*

immunoglobulin A. **e** Scattered small electron-dense deposits in the paramesangial area (uranyl acetate lead citrate stain; magnification, $\times 3000$). **f** Intratubular red blood cell casts (hematoxylin–eosin stain; magnification, $\times 200$). **g** Hemosiderin deposits in proximal tubular epithelial cells (Perls' Prussian blue stain; magnification, $\times 200$)

studies are required to investigate the mechanism of glomerular crescent formation in patients with warfarin-related nephropathy.

In conclusion, we have described a case of AKI with warfarin-related nephropathy with crescents in a patient

with IgA nephropathy. Regular blood and urine examinations including measurement of the PT-INR should be regularly performed in patients who are taking warfarin.

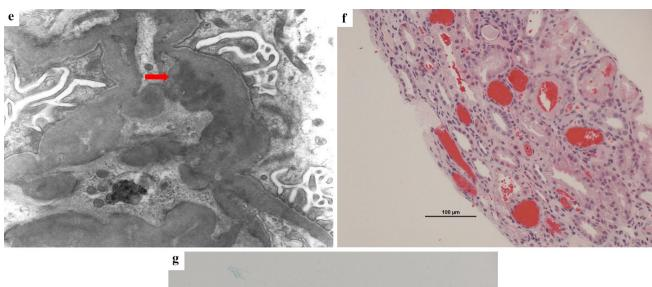

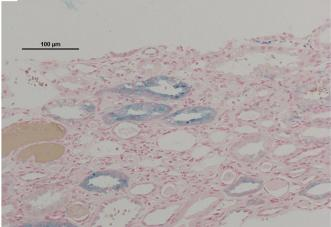

Fig. 2 (continued)

 Table 2
 Clinicopathological findings in warfarin-related nephropathy

Patient [references]	Age/sex	Underlying renal disease	PT-INR (IU)	Basal sCr (mg/dL)	sCr at biopsy	Crescents (mg/dL)	Outcome
1 [1]	27/F	Lupus nephritis	8	0.6	3.1	(-)	Complete recovery
2 [1]	73/M	Moderate interstitial fibrosis	3	2.6	6.5	(-)	Dialysis
3 [1]	61/M	Nephrosclerosis	2	3	4.8	(-)	Dialysis
4 [1]	76/F	FSGS	7	0.9	3.4	(-)	Dialysis
5 [1]	38/F	IgA nephropathy	3.9	0.7	0.9	(-)	Complete recovery
6 [1]	82/F	IgA nephropathy	2.8	1.1	4.5	(-)	Complete recovery
7 [1]	80/M	DN and IgA nephropathy	5.2	1.1	3.9	(-)	Dialysis
8 [1]	63/M	Nephrosclerosis	3.7	1.0	2.5	(-)	Complete recovery
9 [1]	55/M	IgG nephropathy	3.8	0.8	9.1	(-)	Complete recovery
10 [11]	59/M	Thin basement membrane disease	3.6	1.0	8.4	(-)	Incomplete recovery
11 [12]	74/M	CKD (unknown cause)	4.62	1.8	3.5	(-)	Dialysis
12 [13]	56/M	FSGS	6.08	1.4	11.5	(-)	Incomplete recovery
13 [14]	56/F	Nephrosclerosis	4.95	0.8	3.5	(-)	Incomplete recovery
14[our case]	55/M	IgA nephropathy	3.75	0.76	6.7	(-)	Incomplete recovery

DN diabetic nephropathy, CKD chronic kidney disease, FSGS focal segmental glomerulosclerosis, IgA immunoglobulin A

Compliance with ethical standards

Conflict of interest The authors have declared that no conflict of interest exists.

Ethical approval All procedures performed in studies involving human participants were in accordance with the ethical standards of the institutional and/or national research committee and with the 1964 Helsinki declaration and its later amendments or comparable ethical standards.

Informed consent Informed consent was obtained from the patient in this case report.

References

- 1. Volpi A, Ferrario GM, Giordano F, Antiga G, Battini G, Fabbri C, et al. Acute renal failure due to hypersensitivity interstitial nephritis induced by warfarin sodium. Nephron. 1989;52(2):196.
- Dajani YF. Hematuria in patients on anticoagulants. N Engl J Med. 1977;297(4):222.
- 3. Klinger ME, Tanenbaum B, Elguezabal A. Pseudo-tumors of the kidney secondary to anticoagulant therapy. J Urol. 1971;106(4):507–11.
- Brodsky SV, Nadasdy T, Rovin BH, Satoskar AA, Nadasdy GM, Wu HM, et al. Warfarin-related nephropathy occurs in patients with and without chronic kidney disease and is associated with an increased mortality rate. Kidney Int. 2011;80(2):182 – 90.
- Brodsky SV, Satoskar A, Chen J, Nadasdy G, Eagen JW, Hamirani M, et al. Acute kidney injury during warfarin therapy associated with obstructive tubular red blood cell casts: a report of 9 cases. Am J Kidney Dis. 2009;54(6):1121–6.
- Kincaid-Smith P, Bennett WM, Dowling JP, Ryan GB. Acute renal failure and tubular necrosis associated with hematuria due to glomerulonephritis. Clin Nephrol. 1983;19(4):206–10.

- Heyman SN, Brezis M. Acute renal failure in glomerular bleeding: a puzzling phenomenon. Nephrol Dial Transplant. 1995;10(5):591–3.
- Brodsky SV, Collins M, Park E, Rovin BH, Satoskar AA, Nadasdy G, et al. Warfarin therapy that results in an international normalization ratio above the therapeutic range is associated with accelerated progression of chronic kidney disease. Nephron Clin Pract. 2010;115(2):c142-6.
- Brodsky SV. Anticoagulants and acute kidney injury: clinical and pathology considerations. Kidney Res Clin Pract. 2014;33(4):174 – 80.
- Martin Cleary C, Moreno JA, Fernandez B, Ortiz A, Parra EG, Gracia C, et al. Glomerular haematuria, renal interstitial haemorrhage and acute kidney injury. Nephrol Dial Transplant. 2010;25(12):4103–6.
- Abt AB, Carroll LE, Mohler JH. Thin basement membrane disease and acute renal failure secondary to gross hematuria and tubular necrosis. Am J Kidney Dis. 2000;35(3):533–6.
- Santos C, Gomes AM, Ventura A, Almeida C, Seabra J. An unusual cause of glomerular hematuria and acute kidney injury in a chronic kidney disease patient during warfarin therapy. Nefrologia. 2013;33(3):400–3.
- Larpparisuth N, Cheunsuchon B, Chawanasuntorapoj R, Vasuvattakul S, Vareesangthip K. Warfarin related nephropathy: the first case report in Thailand. J Med Assoc Thai. 2015;98(2):212–6.
- Ng CY, Tan CS, Chin CT, Lim SL, Zhu L, Woo KT, et al. Warfarin related nephropathy: a case report and review of the literature. BMC Nephrol. 2016;17:15.
- Maeda A, Gohda T, Funabiki K, Horikoshi S, Shirato I, Tomino Y. Significance of serum IgA levels and serum IgA/C3 ratio in diagnostic analysis of patients with IgA nephropathy. J Clin Lab Anal. 2003;17(3):73 – 6.
- Bennett WM, Kincaidsmith P. Macroscopic hematuria in mesangial IgA nephropathy: correlation with glomerular crescents and renal dysfunction. Kidney Int. 1983;23(2):393–400.