CLINICAL RESEARCH

Clinical Orthopaedics and Related Research®

A Cell-free Scaffold-based Cartilage Repair Provides Improved Function Hyaline-like Repair at One year

Alberto Siclari MD, Gennaro Mascaro MD, Chiara Gentili MD, Ranieri Cancedda PhD, Eugenio Boux MD

Abstract

Background Bone marrow stimulation techniques in cartilage repair such as drilling are limited by the formation of fibrous to hyaline-like repair tissue. It has been suggested such techniques can be enhanced by covering the defect with scaffolds. We present an innovative approach using a polyglycolic acid (PGA)-hyaluronan scaffold with platelet-rich-plasma (PRP) in drilling.

Questions/purposes We asked whether (1) PRP immersed in a cell-free PGA-hyaluronan scaffold improves patient-

Each author certifies that he or she has no commercial associations that might pose a conflict of interest in connection with the submitted article.

All ICMJE Conflict of Interest Forms for authors and *Clinical Orthopedics and Related Research* editors and board members are on file with the publication and can be reviewed upon request. Each author certifies that his or her institution approved the human protocol for this investigation that all investigations were conducted in conformity with ethical principles of research and that informed consent for participation in the study was obtained. This work was performed at Ospedale degli Infermi di Biella ASLBI.

Struttura Complessa di Ortopedia e Traumatologia, Ospedale degli Infermi di Biella ASLBI, Str. Cantone Rondolina 50, 13900 Biella, Piemonte, Italy e-mail: alsicl@libero.it

G. Mascaro

Servizio di Immunoematologia e Medicina Trasfusionale, Ospedale degli Infermi di Biella ASLBI, Biella, Italy

C. Gentili

Istituto Nazionale per la Ricerca sul Cancro, Genova, Italy

R. Cancedda

Dipartimento di Oncologia, Biologia e Genetica, Università di Genova & Istituto Nazionale per la Ricerca sul Cancro, Genova, Italy reported 1-year outcomes for the Knee injury and Osteoarthritis Score (KOOS), and (2) implantation of the scaffold in combination with bone marrow stimulation leads to the formation of hyaline-like cartilage repair tissue.

Patients and Methods We reviewed 52 patients who had arthroscopic implantation of the PGA-hyaluronan scaffold immersed with PRP in articular cartilage defects of the knee pretreated with Pridie drilling. Patients were assessed by KOOS. At 9 months followup, histologic staining was performed in specimens obtained from five patients to assess the repair tissue quality.

Results The KOOS subscores improved for pain (55 to 91), symptoms (57 to 88), activities of daily living (69 to 86), sports and recreation (36 to 70), and quality of life (38 to 73). The histologic evaluation showed a homogeneous hyaline-like cartilage repair tissue.

Conclusions The cell-free PGA-hyaluronan scaffold combined with PRP leads to cartilage repair and improved patient-reported outcomes (KOOS) during 12 months of followup. Histologic sections showed morphologic features of hyaline-like repair tissue. Long-term followup is needed to determine if the cartilage repair tissue is durable.

Level of Evidence Level IV, therapeutic study. See the Guidelines for Authors for a complete description of levels of evidence.

Introduction

Knee cartilage lesions are diagnosed with increasing frequency [1-3], perhaps owing to widespread use of arthroscopy. Chondral or osteochondral defects have been reported in 60% [13] to 67% [37] of patients in studies reporting knee arthroscopies. The choice of treatment

A. Siclari (🖂), E. Boux

usually is based on the size, depth, and location of the defect. Bone marrow-stimulating techniques such as Pridie drilling [26] or microfracturing [34] frequently are used as the first-line surgical procedure. The Pridie drilling technique is a minimally invasive procedure that induces a healing response by establishing access to the bone marrow in areas of cartilage defects. Access to the subchondral bone is established by multiple drill holes although these typically are deeper than the defects created by microfracturing [5]. Limitations of these techniques are poor repair tissue quality, ranging from hyaline to fibrous cartilage [33], and a decrease of clinical scores in patients who are 40 years old or younger at 18 to 36 months [18]. To overcome these limitations, advanced minimally invasive one-step techniques are needed that would enhance the patient-reported outcome scores and matrix components of the cartilage repair tissue [10]. Advanced one-step cartilage repair techniques combine bone-marrow stimulation with absorbable scaffolds. These scaffolds may allow for homogenous three-dimensional cell distribution, initial mechanical stability, and easy surgical handling. In addition, compared with matrix-assisted chondrocyte implantation, they avoid biopsy harvest, reduce donor-site morbidity, and allow for long-term storage and on-demand use.

A wide range of biomaterials has been proposed [2, 22, 37, 38]. Polymers like PGA-hyaluronan for in vivo cartilage tissue repair reportedly gave rise to hyaline cartilage in animal studies [7, 8] and in clinical applications [22, 38]. PRP has been used in trauma and orthopaedic surgery [1, 27, 30] because it is an autologous source of various growth factors [21]. Injection of PRP in 115 knees with chronic degenerative symptoms reduced pain and improved knee function and quality of life in younger patients as assessed by International Knee Documentation Committee (IKDC) score and visual analog scale (VAS) score at 1 and 2 years of followup [6, 17]. One study suggested the importance of keeping PRP-derived growth factors and cytokines in the wound site and slowly releasing them as the wound site becomes infiltrated with repair cells [9]. Adding calcium chloride to gel PRP apparently prolongs the growth-factor secretion of up to 7 days [9]. In an ovine model, PRP was used as a gel stimulating cartilage repair after microfracture [19]. In a study of 20 patients with osteochondral lesions, PRP combined with a hyaluronan scaffold induced cartilaginous tissue regeneration and improved functional scores (IKDC and KOOS) at 2 years followup [4]. For chondral patellar defects, a pilot study reported five patients who had a PRP gel used to fill microfractured cartilage defects covered with a porcine type I/III collagen membrane [6]. Patients improved in VAS pain score and KOOS, however, MRI showed three of the five patients had incomplete filling [6]. None of the patients had isointense signal intensities on MRI [6], suggesting poor quality of the repair tissue. Therefore, we propose covering the defect with a cell-free PGA-hyaluronan scaffold immersed in PRP gel to induce hyaline-like cartilage repair tissue and improvement in knee function.

To confirm its utility, we therefore asked whether (1) PRP immersed in a PGA-hyaluronan scaffold improves the patient-reported 1-year outcome in KOOS and (2) implantation of the scaffold in combination with bone marrow stimulation leads to formation of hyaline-like cartilage repair tissue.

Patients and Methods

In this prospective study, we reviewed 52 patients with 1-year followup who underwent arthroscopic implantations of a cell-free PGA-hyaluronan scaffold immersed with PRP to treat full-thickness articular cartilage knee defects from August 2007 to January 2009 (Table 1). Defects were classified according to the International Cartilage Repair Society (ICRS) score [3]. Indications for the cartilage repair technique were symptomatic, traumatic, and degenerative chondral defects (Outerbridge Grades III-IV) in synovial joints. Contraindications for the technique were the presence of metabolic, inflammatory, neoplastic, or immunologic diseases and complex knee instability; these conditions should be investigated and managed before any treatment with reparative cartilage repair techniques. For this study, we included 25- to 65-year-old patients with symptomatic full-thickness chondral loss in the weightbearing surface of the femur, tibia, patella, or trochlear groove. Patients with partial-thickness defects, misalignment (mechanical axis deviation greater than 2°), knee infection, knee instability, prior treatment of the knee, concomitant surgery, nocturnal pain, systematic immunemediated diseases, and systematic disease-induced arthritis

Table 1. Characteristics of the patients

Characteristic	Patient data
Sex	Female $(n = 32)$, Male $(n = 20)$
Age (years)	44.3 (range, 31-65)
Body mass index (kg/m ²)	24.0 (range, 19.1-31.2)
Defect size of lesion (cm ²)	2.75 (1.5–5)
Outerbridge classification of first lesion	III $(n = 16) - IV (n = 36)$
Localization of first lesion	Medial femoral condyle $(n = 12)$
	Medial tibial condyle $(n = 31)$
	Lateral tibial condyle $(n = 9)$
Concomitant surgery	None
Previous surgical procedures	None

were excluded (Table 2). All patients were recalled specifically for this study at followups of 3, 6, 9, and 12 months, and all data were obtained from medical records and radiographs. No patients were lost to followup.

Forty-seven of the 52 patients (90%) had progressive articular degeneration with focal degenerative cartilage defects and the defects were classified using preoperative radiographs according to a modified Kellgren-Lawrence grading system described by Pearson et al. [23]. Of the 47 patients, 21 had Grade I osteoarthritis, 15 had Grade II osteoarthritis, and 11 had Grade III osteoarthritis. None of the patients had any contraindication for the technique. Five of 52 patients had a posttraumatic lesion and underwent surgery within 6 months after the injury. In these five patients no associated meniscus lesions were assessed.

All arthroscopies were performed by one surgeon (AS). For arthroscopic surgery, a one-step procedure with a standard high anterolateral portal was used. Arthroscopy was performed with the patient in the supine position. The defects ranged from 15 mm² to 50 mm² (mean defect size, 27.5 mm^2). We performed the bone marrow-stimulating procedure and implantation as follows (Fig. 1). We exposed the subchondral bone of the defect area, preserving the calcified cartilage layer by removing the damaged

Table 2. Physical examinations and exclusion criteria for patients

Instability side	Test	Exclusion criteria
Anterior	Lachman	Side-to-side laxity
	Anterior drawer	Side-to-side laxity
	Pivot shift	Grade 2
Posterior	Posterior drawer	Posterior translation greater than 6 mm
Rotator	Jerk	Positive
Varus-valgus	Stress 0°-30°	5 mm

cartilage with a shaver. Afterward, we drilled perforations of approximately 2 cm in depth into the subchondral bone using a K-wire. The PGA-hyaluronan scaffold (chondrotissue[®]; BioTissue AG, Zurich, Switzerland) then was immersed in 3 mL autologous PRP for 5 to 10 minutes, which one of us (GM) prepared previously from the patient's blood samples (not conditioned PRP; mean concentration, 832.1×10^2 platelets/µL; 6.1×10^2 leukocytes/ µL), as described by Zimmerman et al. [39]. The chondrotissue[®] scaffold is an absorbable nonwoven felt of pure PGA combined with fermentative and freeze-dried hvaluronic acid (average molecular weight, 1200 kDa) and a porosity of approximately 70%. According to the manufacturer, within 7 days, the scaffold loses 50% of the mechanical stability in liquids and generally shows complete absorption in as many as 60 days. We cut the scaffold to fit the size of the defect and implanted the PRP-enriched PGA-hyaluronan scaffold into the defect. For secure fixation, we fixed the implant in the femoral defect (Fig. 1A) using Smart Nails® (ConMed Linvatec Italy, Milano, Italy), as described previously [38]. In tibial defects, we fixed the PGA-hyaluronan scaffold using autologous PRP gelled by calcium gluconate and thrombin additives to achieve an adhesive fibrin-like glue (Fig. 1B). First, we glued the PGA-hyaluronan scaffold into the defect rim and then covered the whole implant with the autologous PRP glue. Patients followed a postoperative rehabilitation protocol (Table 3).

One of us (AS) evaluated each patient clinically using the KOOS at 3, 6, 9, and 12 months after surgery [29]. The KOOS is divided into subcategories for pain, symptoms, activities of daily living, sports and recreation function, and knee-related quality of life. We scored the five subcategories of KOOS separately: pain (nine items); symptoms (seven items); activities of daily living (17 items); sports and recreation (five items), and quality of life (four items).

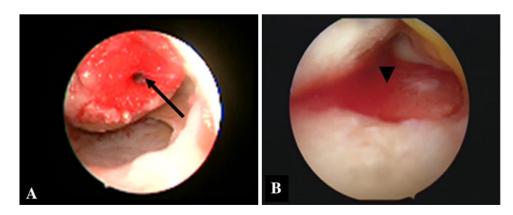

Fig. 1A–B The implanted PGA-hyaluronan scaffold is shown. (A) A PRP-immersed PGA-hyaluronan scaffold is placed into the femoral defect and fixed with a Smart Nail \mathbb{R} (black arrow). (B) Fixation of the scaffold in the tibial defect is performed using fibrin-like

autologous PRP glue. The PGA-hyaluronan scaffold was placed in the defect by an arthroscopic grasp and glued into the defect rim. Additionally the PGA-hyaluronan scaffold was covered with fibrinlike autologous PRP glue (black arrow).

Protocol	Weeks 0–2	Week 3	Weeks 4–6	After 6 weeks
Mobilization/ loading	Beginning 6 hours after surgery: active motion exercises without continuous passive motion: there is no expected pain after surgery, so the patient is requested to move the treated knee as much as possible	Foot sole contact with walking support/ braces at the beginning of the week up to free mobility at the end of the week	Free mobility	Free mobility
	No load is permitted	Partial load at the beginning of the week, increase of loading to full body weight until the end of this week by patient's own estimation	From Week 4 to Week 6, full body weight, complete load	Full body weight, complete load
Walking, sports	No	Mobilization	Swimming, cycling to strengthen muscles, one day of rest after each sport day	Normal active life and daily activities resume work/ recreation
Physiotherapy	No	No	No	No

Table 3. Postoperative rehabilitation protocol

We transformed scores to a zero- to 100-Likert scale, with zero representing extreme knee problems and 100 representing no knee problems. Each subcategory was calculated as the sum of all included items. Scores between zero and 100 represent the percentage of the total possible score of 100, with a score of 100 representing no knee problems [30].

All patients underwent MRI 6 months after surgery. All coronal and sagittal images were examined by one observer (DC) to assess defect filling, effusion, and bone marrow edema. No additional clinical grading was performed for any of the 52 patients. We examined 10 patients using second-look arthroscopy to assess repair tissue quality and tissue integration. These patients underwent a second surgery for a kissing lesion. In five of these 10 patients, we took repair tissue biopsy specimens at 9 months followup. Cartilage-bone cylinders of the newly formed cartilage repair tissue in the defect area (former chondrotissue® implant) of approximately 2.4 mm in diameter and 8.9 mm in length were obtained with a Jamshidi (R) needle (Nicolai GmbH, Langenhagen, Germany). One of us (CG) examined two slides from each specimen. The sections were stained (CG) with hematoxylin and eosin (H & E) (Sigma-Aldrich, St Louis, MO) to evaluate tissue morphology, cell distribution, and cartilage repair tissue integration, and with anti-Type II collagen monoclonal antibody to identify the presence of Type II collagen. Slides were stained with hematoxylin for 4 minutes and with eosin for 2 minutes to reveal morphologic features of the repair tissue and its integration. For the immunohistochemical analysis, sections were incubated with anti-collagen type II antibody (CIICI anti-COLII, DSHB University of Iowa, Iowa City, IA, USA) for 1 hour at room temperature. Afterward,

sections were washed and incubated with biotinylated antimouse IgG, peroxidase-conjugated egg-white avidin, and 3-amino-9-ethylcarbazole substrate for 15 minutes (all from Jackson Laboratory Inc, West Grove, PA, USA). Staining was documented using a light microscope (Axiovert 10, Zeiss, Göttingen, Germany) equipped with a digital camera (Olympus DP10, Olympus Optical, Tokyo, Japan).

We tested for normal distribution of the KOOS using a Kolmogorov-Smirnov test. Owing to the nonparametric distribution of the data, we used the Friedman repeated measures analysis of variance by ranks to determine differences in preoperative and postoperative scores at 3, 6, 9, and 12 months. We performed pairwise multiple comparison procedures using the Student-Newman-Keuls method to determine differences in respective KOOS subcategories (pain, symptoms, activity of daily living, sports and recreation function, and knee-related quality of life) at each of the five times. All tests were performed using statistical software (SigmaStat 3.5, Statcon, Witzenhausen, Germany).

Results

Patients who received PRP immersed in a cell-free PGAhyaluronan scaffold had improved median KOOS as early as 3 months after surgery (p < 0.001) and at 6, 9, and 12 months (p < 0.001 each) postoperatively (Fig. 2). The median KOOS pain subcategory and symptom subcategory improved from preoperatively to the last followup: 55 to 91 (p < 0.001) and 57 to 88 (p < 0.001), respectively. Compared with the time before surgery, patients showed improvements in activities of daily living (69 to 86; Fig. 2A–E Clinical evaluation was performed using the KOOS. PRP immersed in a cell-free PGA-hyaluronan scaffold for treatment of fullthickness cartilage defects improved patients' reported outcome (KOOS) as early as 3 months postoperatively and at 6, 9, and 12 months after surgery. KOOS scores are based on (A) pain, (B) symptoms, (C) activities of daily living (ADL); (D) sports/ recreation; and (E) quality of life (QoL). A KOOS of 100 indicates no knee problems and a KOOS of zero indicates severe knee problems.

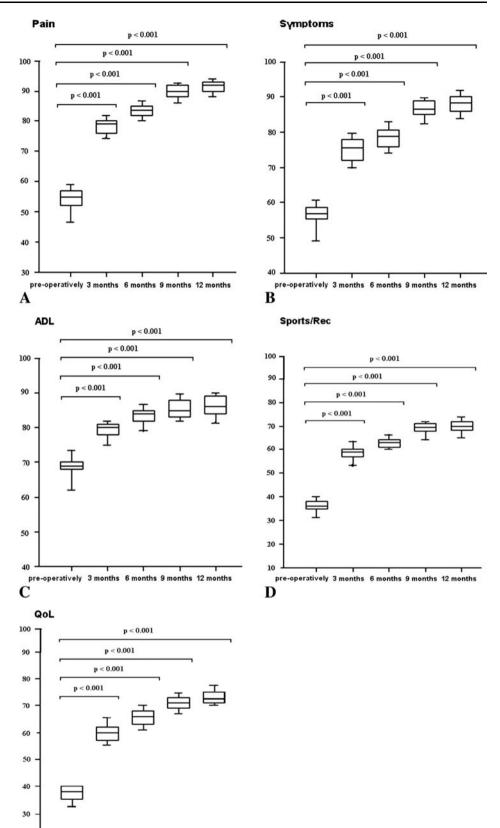

20

E

pre-operatively 3 months 6 months 9 months 12 months

p < 0.001), sports and recreation function (36 to 70; p < 0.001) and knee-related quality of life (38 to 73; p < 0.001) at 12 months postoperatively. All KOOS

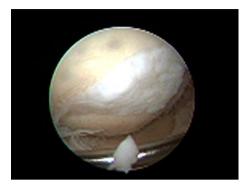

Fig. 3 In a second-look arthroscopy of a femoral defect at the 9-month followup, the repair tissue appeared whiter than the normal surrounding cartilage and had some small corrugations and an asymptomatic hypertrophy. During palpation, it appeared firmly attached to the subchondral bone and subjectively had a tough consistency, similar to normal cartilage.

subcategories improved at 3 months postoperatively compared with the KOOS before surgery and this improvement increased continuously for up to 12 months.

The repair tissue of the 10 patients examined by secondlook arthroscopy 9 months after surgery seemed whiter than the normal surrounding cartilage and showed some small corrugations and an asymptomatic hypertrophy (Fig. 3). During palpation, the repair tissue appeared firmly attached to the bone and subjectively had a consistency similar to that of normal cartilage. Histologic evaluation of the five biopsy specimens showed homogeneous repair tissue with round chondrocytic cells (Fig. 4A), and good integration of the repair tissue to the underlying subchondral bone (Fig. 4B) and to the native adjacent cartilage (Fig. 4C). Immunohistochemistry of the central biopsy region showed intracellular formation of type II collagen (Fig. 4D) and cloudy type II collagen formation in the extracellular matrix of the repair tissue (Fig. 4D), indicating hyaline-like cartilage tissue. No residues of the PGAhyaluronan scaffold were found, which indicated complete absorption of the biodegradable PGA fibers.

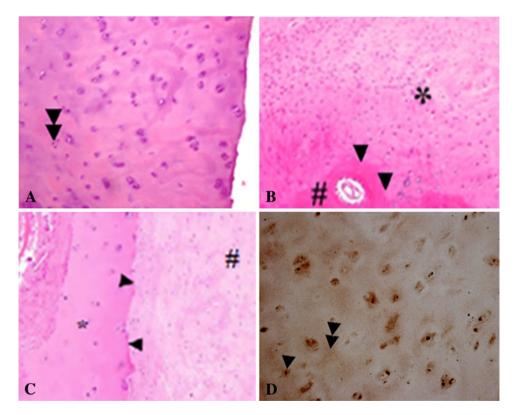

Fig. 4A–D Histologic and immunohistochemical evaluations of repair tissue biopsy specimens were performed 9 months after implantation of the PGA-hyaluronan scaffold immersed with PRP. (**A**) The central region of the specimen showed a repair tissue with multiple round chondrocytic cells and a single-cell distribution (double arrowheads) (Stain, hematoxylin & eosin; original magnification, $\times 200$). (**B**) The cartilage-bone interface showed good bonding (arrowheads) of the repair tissue (asterisk) to the underlying subchondral bone (diamond)

(Stain, hematoxylin & eosin; original magnification, $\times 200$). (C) The cartilage repair tissue (diamond) adjacent to the native cartilage (asterisk) exhibited good integration of the repair tissue (Stain, hematoxylin & eosin; original magnification, $\times 200$). (D) In the central biopsy region, immunohistochemical staining of type II collagen showed intracellular formation of type II collagen (single arrowhead) and cloudy type II collagen formation in the extracellular matrix of the repair tissue (double arrowheads) (Original magnification, $\times 200$).

We observed effusion in 11 of the 52 patients at Day 7. The effusions were drained with no recurrence. During the year of followup we identified no patients with implant loosening, debonding, infections, inflammations, allergic reactions, thrombosis, or symptomatic hypertrophy. No patients required reoperation.

Discussion

Bone marrow-stimulating techniques in cartilage repair such as drilling and microfracture are limited by the formation of fibrous to hyaline-like repair tissue [33]. To enhance these techniques several authors have suggested covering defects with absorbable scaffolds [22, 38]. An advanced scaffold-based approach used a collagen membrane combined with PRP gel to cover microfractured chondral cartilage defects [6]. Despite patient-reported improvement in VAS pain and KOOS, none of the patients showed isointense signal intensities on MRI at 24 months followup [6], suggesting the formation of poor-quality cartilage repair tissue. In this study, we present an innovative approach using a cell-free PGA-hyaluronan scaffold immersed with PRP gel to investigate whether (1) PRP immersed in a PGA-hyaluronan scaffold improves patientreported 1-year outcome in KOOS and (2) implantation of the scaffold in combination with bone marrow stimulation leads to the formation of hyaline-like cartilage repair tissue.

Our prospective study has some limitations. First, it is an uncontrolled single-cohort observational case report study of 52 patients with focus on evaluation of clinical scores and potential complications. Thus we did not have a control group. Second, the KOOS data are limited to those obtained during a 12-month clinical followup, therefore lacking long-term evaluation. Therefore, we cannot say whether these implants will be durable. Third, the histologic evaluation of the repair tissue is limited to specimens obtained from five patients; we did not use MRI to evaluate defect filling or PCR to analyze repair tissue quality. Durability of the repaired cartilage and the potential to reduce subsequent osteoarthritis are unknown. However long-term, controlled studies addressing optimal defect size, age of patients, need for a PRP control group, inclusion of MRI (eg, 3-T delayed gadolinium-enhanced MRI) [25], and PCR analysis are suggested to further evaluate this promising treatment method. Finally, we did not examine the cost effectiveness of this approach. The implant costs are on average 2727/3409 US dollars depending on the defect size and fixation technique. Thus, the costs for the implant are approximately 70% lower than for an autologous chondrocyte implantation (ACI).

We used representative studies from the literature for our comparisons and synthesis (Table 4). Injection of PRP in knees with chronic degenerative symptoms reportedly reduced pain and improved knee function as assessed by VAS pain and IKDC scores in younger patients at 1 year followup [16]. Two randomized controlled studies have investigated whether cartilage regeneration after chondrocyte implantation is superior to microfracture treatment for cartilage defects of the knee [31, 32]. In the second study, at 36 months chondrocyte implantation was associated with greater improvement in the KOOS compared with the microfracture group: 21.25 versus 15.83, respectively [31]. We found similar improvements in KOOS (31) at 12 months followup compared with that reported by Saris et al. [31, 32]. Additional studies using one-step cartilage repair approaches showed improvements in KOOS of 46 (mean) at 24 months followup using a hyaluronan scaffold [4] and 28 at 2 years followup for a collagen type I/III membrane [6]. These findings are similar to those of our study (31) in which the patients improved in KOOS as early as 3 months after surgery and up to the 12 months followup, suggesting that our results are equivalent.

Hyaline-like cartilage is assumed to be more durable and smooth than fibrocartilage repair tissue [11]. In a previous study reporting 67 patients with 2 years followup comparing ACI with microfracture, none of the 55 of 67 patients with predominantly hyaline-like cartilage repair tissue had later failure [15]. Preclinical studies, covering microfractured ovine cartilage defects with a PGA-hyaluronan scaffold immersed with autologous serum, showed hyaline-like repair tissue formation in contrast to inferior fibrocartilage formation in a noncovered microfracture control group [7, 8]. Clinical case report studies suggest the use of this technique for cartilage repair resulted in defect filling, formation of hyaline-like cartilage, and improvement in patients' pain and knee function at the 1- and 2-year followups [22, 38]. Previous scaffold application with a PRP gel showed better histologic total scores than for the microfracture-only group [19] and resulted in proteoglycan-enriched and type II collagen-positive repair tissue [4]. Our histologic findings at the 9-month followup are in line with those of previous studies [4, 7, 8] showing the formation of hyaline-like cartilage repair tissue with type II collagen.

We found knee effusions in 20% of the patients with no recurrence after drainage; presumably this is induced by Pridie drilling. Our rate is similar to those reported for other cartilage repair techniques such as microfracture and ACI, which show effusions from 5% to 31% [12, 28]. Tatari et al. found drilling of the osteochondral surface led to higher amounts of fluid and bleeding owing to the penetration of the subchondral bone in comparison to nondrilling [35]. They recommended suction drainage to prevent subsequent effusions in these arthroscopic procedures [35]. All of our patients had improvement at

OllowupFindingsSimonthsOverall KOOS for ACISimonthsOverall KOOS for ACIand for MFX group(A KOOS = 15.5)and for MFX group(A KOOS = 1.25)than for MFX group(A KOOS = 21.25)than for MFX group(A KOOS = 1.5.83)comparable(A KOOS = 1.5.83)comparable(A KOOS = 1.5.83)comparable(A KOOS = 1.5.5)than for MFX group(A KOOS = 1.5.83)(A KOOS = 1.5.83)(A KOOS = 1.5.83)compared withpreoperativeproperative(A KOOS = 1.5.83)(A KOOS = 1.5.83)	Clinical evaluation	uu		Onality of cartilao	e renair tiss	lle	Safety evaluation		
FollowupFindingstt al. [31]18 monthsOverall KOOS for ACI group (A KOOS = 15.5) and for MFX group (A KOOS = 18.4) comparablett al. [30]36 monthsOverall KOOS greater (A KOOS = 12.5) than for MFX group (A KOOS = 12.5) than for MFX group (A KOOS = 21.25) than for MFX group (A KOOS = 15.83) comparableal.12 monthsPRP intraarticular injection in chronic degenerative condition of the knee (115 knees): pain reduction and quality of the knee (115 knees): pain reduction and quality of the knee (115 knees): pain reduction and improved in 5 patientsnder et al.48 monthsType <i>I</i> /III collagen membrane with PRP gel: overall KOOS improved in 5 patientsnder et al.12 monthsHyaluronan scaffold with PRP: improved condition as assessed by the liternational Knee Dokumentation Committee score and KOOS in 20 patients		TO		Autor of the second second second	win undat a	200	mommin home		
 [31] 18 months Overall KOOS for ACI group (A KOOS = 15.5) and for MFX group (A KOOS = 15.5) and for MFX group (A KOOS = 18.4) comparable (30) 36 months Overall KOOS greater for ACI group (A KOOS = 21.25) than for MFX goup (A KOOS = 21.25) than for MFX goup (A KOOS = 15.83) compared with preperative injection in chronic degenerative condition of the knee (15 knees): pain reduction and quality of life in younger patients r et al. 48 months Type I/III collagen membrane with PRP gel: overall KOOS improved in 5 patients . [4] 24 months Hyaluronan scaffold with PRP improved for condition as assessed by the International KOOS in 20 patients . [4] 24 months Hyaluronan scaffold with PRP improved for the International KOOS in 20 patients 	udy	Followup	Findings	Study	Followup	Findings	Study	Followup	Findings
 [30] 36 months Overall KOOS greater for ACI group (A KOOS = 21.25) than for MFX goup (A KOOS = 15.83) compared with preoperative 12 months PRP intraarticular injection in chronic degenerative condition of the knee (115 knees); pain reduction and improvement in knee function and quality of life in younger patients improved in 5 patients [4] 24 months Hyaluronan scaffold with PRP; improved of hermation condition as assessed by the International Committee score and KOOS in 20 patients I2 months PGA-hyaluronan 	rris et al. [31]	18 months	Overall KOOS for ACI group (Δ KOOS = 15.5) and for MFX group (Δ KOOS = 18.4) comparable	Knutsen et al. [15]	24 months	Predominantly hyaline-like cartilage repair tissue formation after MFX and ACI in 80 patients	Henderson et al. [12]	3 months	Knee effusion rate of 5% after ACI for treatment of focal chondral defects of the knee
 12 months PRP intraarticular injection in chronic degenerative condition of the knee (115 knees): pain reduction and quality of life in younger patients r et al. 48 months Type <i>I</i>/III collagen membrane with PRP gel: overall KOOS improved in 5 patients . [4] 24 months Hyaluronan scaffold with PRP: improved condition as assessed by the Internation I committee score and KOOS in 20 patients udv 12 months PGA-hvaluronan 	uris et al. [30]	36 months	Overall KOOS greater for ACI group (Δ KOOS = 21.25) than for MFX goup (Δ KOOS = 15.83) compared with preoperative	Erggelet et al. [8]	3 months	PGA-hyaluronan scaffold immersed with autologous serum showed hyaline-like Type II collagen positive repair tissue in contrast to MFX control group in ovine model	Rodrigo et al. [27]	Postoperative	Knee effusion rate of 31% after using bone marrow-stimulating techniques in full-thickness knee defects
 48 months Type I/III collagen membrane with PRP gel: overall KOOS improved in 5 patients 24 months Hyaluronan scaffold with PRP: improved condition as assessed by the International Knee Dokumentation Committee score and KOOS in 20 patients 12 months PGA-hyaluronan 	[16]	12 months	PRP intraarticular injection in chronic degenerative condition of the knee (115 knees): pain reduction and improvement in knee function and quality of life in younger patients	Ergelet et al. [7]	6 months	PGA-hyaluronan scaffold immersed with autologous serum showed hyaline-like Type II collagen positive repair tissue in contrast to MFX control group in ovine model	Tatari et al. [34]	4-15 days	Drilling the osteochondral bone led to higher amounts of fluid and bleeding compared with nondrilling
24 months Hyaluronan scaffold with PRP: improved condition as assessed by the International Knee Dokumentation Committee score and KOOS in 20 patients 12 months PGA-hvaluronan	hollander et al. [6]	48 months	Type I/III collagen membrane with PRP gel: overall KOOS improved in 5 patients	Zantop & Petersen [37]	12 months	PGA-hyaluronan scaffold immersed with autologous serum showed good defect filling	Saris et al. [30]	36 months	Higher failure rates for MFX $(7 = 11.5\%)$ than for ACI $(2 = 3.9\%)$
Dokumentation Committee score and KOOS in 20 patients 12 months PGA-hvaluronan	uda et al. [4]	24 months	Hyaluronan scaffold with PRP: improved condition as assessed by the International Knee	Patrascu et al. [22]	24 months	PGA-hyaluronan scaffold showed the formation of hyaline-like cartilage and patient's improvement	Knutsen et al. [14]	5 years	Same failure rates in ACI and MFX groups (9 failures = 23%)
12 months PGA-hvaluronan			Dokumentation Committee score and KOOS in 20 patients	Milano et al. [19]	6 months	Ovine model: better histologic total scores for MFX used with PRP than for MFX control group	Peterson et al. [24]	2–9 years	Failure rates of 5% for scaffold-based implants
12 months PGA-hyaluronan				Buda et al. [4]	12 months	Hyaluronan scaffold with PRP: cartilage repair tissue biopsy showed proteoglycan-rich matrix and positivity for Type II collagen	Minas [20]	24 months	Failure rates of 13% and revision surgery rate of 25% for scaffold- based implants
scaffold immersed with PRP: overall KOOS improved compared with preoperative in 52 patients (Δ KOOS = 31)	urrent study	12 months	PGA-hyaluronan scaffold immersed with PRP: overall KOOS improved compared with preoperative in 52 patients (Δ KOOS = 31)	Current study	9 months	PGA-hyaluronan scaffold immersed with PRP: formation of hyaline-like cartilage repair tissue with Type II collagen positivity	Current study	12 months At Day 7	No failure rate and no reoperations Knee effusion in 11 of 52 patients with no recurrence after drainage

Table 4. Literature comparison

12 months with no overt failures. Failure rates in cartilage and/or cartilage repair techniques are variable. Higher failure rates have been reported for microfracture (11.5%) than for ACI (3.9%) [31]. One long-term 5-year followup study documented a similar failure rate of 23% in patients having ACI and microfracture [14]. For ACI, previous studies described failure rates between 5% [24] and 13% [20] and the necessity for revision surgery of 25% [20]. In relation to these findings, we presume the use of PGA-hyaluronan scaffolds immersed with PRP are associated with low complication rates and allows durable repair.

Our observations suggest an arthroscopically applied PGA-hyaluronan scaffold immersed with PRP after bone marrow stimulation resulted in early improvement of the KOOS for patients and hyaline-like cartilage repair tissue in five patients who had the biopsy. Thus, short-term implantation of a PGA-hyaluronan scaffold in combination with PRP appears to be a reasonable one-step cartilage repair procedure. Long-term followup will be required to determine the durability of the repair tissue.

Acknowledgments We thank D. Confalone (DC) MD for interpreting the MRIs to assess defect filling, effusion, and bone marrow edema.

References

- 1. Alsousou J, Thompson M, Hulley P, Noble A, Willett K. The biology of platelet-rich plasma and its application in trauma and orthopaedic surgery: a review of the literature. *J Bone Joint Surg Br.* 2009;91:987–996.
- Benthien JP, Behrens P. Autologous matrix-induced chondrogenesis (AMIC): a one-step procedure for retropatellar articular resurfacing. *Acta Orthop Belg.* 2010;76:260–263.
- 3. Brittberg M, Winalski CS. Evaluation of cartilage injuries and repair. J Bone Joint Surg Am. 2003;85(suppl 2):58–69.
- Buda R, Vannini F, Cavallo M, Grigolo B, Cenacchi A, Giannini S. Osteochondral lesions of the knee: a new one-step repair technique with bone-marrow-derived cells. *J Bone Joint Surg Am.* 2010;92(suppl 2):2–11.
- Chen H, Hoemann CD, Sun J, Chevrier A, McKee MD, Shive MS, Hurtig M, Buschmann MD. Depth of subchondral perforation influences the outcome of bone marrow stimulation cartilage repair. J Orthop Res. 2011;29:1178–1184.
- Dhollander AA, De Neve F, Almqvist KF, Verdonk R, Lambrecht S, Elewaut D, Verbruggen G, Verdonk PC. Autologous matrix-induced chondrogenesis combined with platelet-rich plasma gel: technical description and a five pilot patients report. *Knee Surg Sports Traumatol Arthrosc.* 2011;19:536–542.
- Erggelet C, Endres M, Neumann K, Morawietz L, Ringe J, Haberstroh K, Sittinger M, Kaps C. Formation of cartilage repair tissue in articular cartilage defects pretreated with microfracture and covered with cell-free polymer-based implants. *J Orthop Res.* 2009;27:1353–1360.
- Erggelet C, Neumann K, Endres M, Haberstroh K, Sittinger M, Kaps C. Regeneration of ovine articular cartilage defects by cell-free polymer-based implants. *Biomaterials*. 2007;28: 5570–5580.

- Foster TE, Puskas BL, Mandelbaum BR, Gerhardt MB, Rodeo SA. Platelet-rich plasma: From basic science to clinical applications. *Am J Sports Med.* 2009;37:2259–2272.
- Frisbie DD, Oxford JT, Southwood L, Trotter GW, Rodkey WG, Steadman JR, Goodnight JL, McIlwraith CW. Early events in cartilage repair after subchondral bone microfracture. *Clin Orthop Relat Res.* 2003;407:215–227.
- Hayes DW Jr, Brower RL, John KJ. Articular cartilage: anatomy, injury, and repair. *Clin Podiatr Med Surg*, 2001;18:35–53.
- Henderson I, Francisco R, Oakes B, Cameron J. Autologous chondrocyte implantation for treatment of focal chondral defects of the knee: a clinical, arthroscopic, MRI and histologic evaluation at 2 years. *Knee*. 2005;12:209–216.
- Hjelle K, Solheim E, Strand T, Muri R, Brittberg M. Articular cartilage defects in 1,000 knee arthroscopies. *Arthroscopy*. 2002; 18:730–734.
- 14. Knutsen G, Drogset JO, Engebretsen L, Grontvedt T, Isaksen V, Ludvigsen TC, Roberts S, Solheim E, Strand T, Johansen O. A randomized trial comparing autologous chondrocyte implantation with microfracture: findings at five years. *J Bone Joint Surg Am.* 2007;89:2105–2112.
- Knutsen G, Engebretsen L, Ludvigsen TC, Drogset JO, Grontvedt T, Solheim E, Strand T, Roberts S, Isaksen V, Johansen O. Autologous chondrocyte implantation compared with microfracture in the knee: a randomized trial. *J Bone Joint Surg Am.* 2004;86:455–464.
- Kon E, Buda R, Filardo G, Di Martino A, Timoncini A, Cenacchi A, Fornasari PM, Giannini S, Marcacci M. Platelet-rich plasma: intra-articular knee injections produced favorable results on degenerative cartilage lesions. *Knee Surg Sports Traumatol Arthrosc.* 2010;18:472–479.
- 17. Kon E, Gobbi A, Filardo G, Delcogliano M, Zaffagnini S, Marcacci M. Arthroscopic second-generation autologous chondrocyte implantation compared with microfracture for chondral lesions of the knee: prospective nonrandomized study at 5 years. *Am J Sports Med.* 2009;37:33–41.
- Kreuz PC, Erggelet C, Steinwachs MR, Krause SJ, Lahm A, Niemeyer P, Ghanem N, Uhl M, Sudkamp N. Is microfracture of chondral defects in the knee associated with different results in patients aged 40 years or younger? *Arthroscopy*. 2006;22:1180– 1186.
- Milano G, Sanna Passino E, Deriu L, Careddu G, Manunta L, Manunta A, Saccomanno MF, Fabbriciani C. The effect of platelet rich plasma combined with microfractures on the treatment of chondral defects: an experimental study in a sheep model. *Osteoarthritis Cartilage*. 2010;18:971–980.
- Minas T. Autologous chondrocyte implantation for focal chondral defects of the knee. *Clin Orthop Relat Res.* 2001;391(suppl): S349–S361.
- 21. Nikolidakis D, Jansen JA. The biology of platelet-rich plasma and its application in oral surgery: literature review. *Tissue Eng Part B Rev.* 2008;14:249–258.
- 22. Patrascu JM, Freymann U, Kaps C, Poenaru DV. Repair of a post-traumatic cartilage defect with a cell-free polymer-based cartilage implant: a follow-up at two years by MRI and histological review. J Bone Joint Surg Br. 2010;92:1160–1163.
- Pearson RG, Kurien T, Shu KS, Scammell BE. Histopathology grading systems for characterisation of human knee osteoarthritis: reproducibility, variability, reliability, correlation, and validity. *Osteoarthritis Cartilage*. 2011;19:324–331.
- Peterson L, Minas T, Brittberg M, Nilsson A, Sjogren-Jansson E, Lindahl A. Two- to 9-year outcome after autologous chondrocyte transplantation of the knee. *Clin Orthop Relat Res.* 2000;374: 212–234.
- 25. Pinker K, Szomolanyi P, Welsch GC, Mamisch TC, Marlovits S, Stadlbauer A, Trattnig S. Longitudinal evaluation of cartilage

composition of matrix-associated autologous chondrocyte transplants with 3-T delayed gadolinium-enhanced MRI of cartilage. *AJR Am J Roentgenol.* 2008;191:1391–1396.

- Schmidt H, Hasse E. Arthroscopic surgical treatment of circumscribed cartilage damage with spongiolization or Pridie drilling. *Beitr Orthop Traumatol*. 1989;36:35–37.
- 27. Qi YY, Chen X, Jiang YZ, Cai HX, Wang LL, Song XH, Zou XH, Ouyang HW. Local delivery of autologous platelet in collagen matrix simulated in situ articular cartilage repair. *Cell Transplant.* 2009;18:1161–1169.
- Rodrigo JJ, Steadman JR, Silliman JF, Fulstone HA. Improvement of full-thickness chondral defect healing in the human knee after debridement and microfracture using continuous passive motion. *Am J Knee Surg.* 1994;7:109–116.
- Roos EM, Roos HP, Lohmander LS, Ekdahl C, Beynnon BD. Knee Injury and Osteoarthritis Outcome Score (KOOS): development of a self-administered outcome measure. *J Orthop Sports Phys Ther.* 1998;28:88–96.
- 30. Saito M, Takahashi KA, Arai Y, Inoue A, Sakao K, Tonomura H, Honjo K, Nakagawa S, Inoue H, Tabata Y, Kubo T. Intraarticular administration of platelet-rich plasma with biodegradable gelatin hydrogel microspheres prevents osteoarthritis progression in the rabbit knee. *Clin Exp Rheumatol.* 2009;27:201–207.
- 31. Saris DB, Vanlauwe J, Victor J, Almqvist KF, Verdonk R, Bellemans J, Luyten FP; TIG/ACT/01/2000&EXT Study Group. Treatment of symptomatic cartilage defects of the knee: characterized chondrocyte implantation results in better clinical outcome at 36 months in a randomized trial compared to microfracture. Am J Sports Med. 2009;37(suppl 1):10S–19S.
- 32. Saris DB, Vanlauwe J, Victor J, Haspl M, Bohnsack M, Fortems Y, Vandekerckhove B, Almqvist KF, Claes T, Handelberg F,

Lagae K, van der Bauwhede J, Vandenneucker H, Yang KG, Jelic M, Verdonk R, Veulemans N, Bellemans J, Luyten FP. Characterized chondrocyte implantation results in better structural repair when treating symptomatic cartilage defects of the knee in a randomized controlled trial versus microfracture. *Am J Sports Med.* 2008;36:235–246.

- Steadman JR, Briggs KK, Rodrigo JJ, Kocher MS, Gill TJ, Rodkey WG. Outcomes of microfracture for traumatic chondral defects of the knee: average 11-year follow-up. *Arthroscopy*. 2003;19:477–484.
- Steadman JR, Rodkey WG, Rodrigo JJ. Microfracture: surgical technique and rehabilitation to treat chondral defects. *Clin Orthop Relat Res.* 2001;391(suppl):S362–S369.
- 35. Tatari H, Dervisbey M, Muratli K, Ergor A. Report of experience in 190 patients with the use of closed suction drainage in arthroscopic knee procedures. *Knee Surg Sports Traumatol Arthrosc.* 2005;13:458–462.
- Widuchowski W, Widuchowski J, Trzaska T. Articular cartilage defects: study of 25,124 knee arthroscopies. *Knee*. 2007;14:177– 182.
- Williams CG, Kim TK, Taboas A, Malik A, Manson P, Elisseeff J. In vitro chondrogenesis of bone marrow-derived mesenchymal stem cells in a photopolymerizing hydrogel. *Tissue Eng.* 2003;9: 679–688.
- Zantop T, Petersen W. Arthroscopic implantation of a matrix to cover large chondral defect during microfracture. *Arthroscopy*. 2009;25:1354–1360.
- Zimmermann R, Reske S, Metzler P, Schlegel A, Ringwald J, Eckstein R. Preparation of highly concentrated and white cellpoor platelet-rich plasma by plateletpheresis. *Vox Sang.* 2008; 95:20–25.