CLINICAL REPORT

Transgastric Endoscopic Retrograde Cholangiopancreatography for the Management of Biliary Tract Disease after Roux-en-Y Gastric Bypass Treatment for Obesity

Marcelo Falcão · Josemberg Marins Campos ·
Manoel Galvão Neto · Almino Ramos · Thiago Secchi ·
Erivaldo Alves · Eduardo Franca · Fauze Maluf-Filho ·
Álvaro Ferraz

Published online: 31 March 2012

© Springer Science+Business Media, LLC 2012

Abstract Roux-en-Y gastric bypass (RYGB) is an effective treatment for morbid obesity. However, it may lead to diseases of the bilio-pancreatic tract. We evaluated transgastric endoscopic retrograde cholangiopancreatography (ERCP) for managing common biliary tract diseases in patients that underwent RYGB treatment for obesity. This prospective study was conducted between 2003 and 2010 at three medical institutions. We included 23 patients with a mean body mass index of 28.2 kg/m² after RYGB treatment. ERCP was performed in all patients to manage biliary tract diseases within 9 to 27 months (mean 16.3 months) of RYGB surgery. The gastrotomy was conducted through the anterior wall of the greater curve of the excluded stomach. A duodenoscope was introduced in the direction of the ostomy to perform the ERCP with sphincterotomy. All patients underwent an ERCP and papillotomy without incident. Ten patients underwent

M. Falcão · J. M. Campos · E. Franca · Á. Ferraz Federal University of Pernambuco, Recife, Brazil

M. G. Neto · A. Ramos · T. Secchi Gastro Obeso Center, São Paulo, Brazil

E. Alves Nucleus of Treatment of Obesity Surgery, Salvador, Brazil

F. Maluf-Filho
 Real e Benemérita Sociedade Portuguesa de Beneficência - Hospital
 São Joaquim,
 São Paulo, Brazil

M. Falcão (☒) Rua Dr. Augusto Lopes Pontes, 895/601—Costa Azul, 41760-035 Salvador, Bahia, Brazil e-mail: dr.marcelofalcao@gmail.com



simultaneous cholecystectomy. A total of 17 gallstones were removed. The average gastrotomy duration was 92.69 min; the average hospital stay was 2 days. One patient had mild acute pancreatitis that resolved clinically. There was no mortality. Laparoscopy-assisted transgastric ERCP was feasible and safe for patients after RYGB. The necessary equipment is available in most bariatric surgery centers.

Keywords Bariatric surgery · Gastric bypass · Choledocholithiasis · ERCP · Laparoscopy · Transgastric surgery

Introduction

In response to the obesity pandemic, bariatric surgery has become the gold standard for treating morbid obesity. In the last 10 years, Roux-en-Y gastric bypass (RYGB) has been the surgical technique of choice [1]. At present, approximately 140,000 of these procedures are carried out each year in the USA [1].

In patients with morbid obesity, the gallstone incidence is three to four times greater than in the general population [2]. Weight loss after RYGB predisposes the patient to the occurrence of gallstones, particularly in the first year. Up to 52 % of patients that undergo RYGB may be diagnosed with gallstones. Endoscopic retrograde cholangiopancreatography (ERCP) is considered the first line treatment for choledocholithiasis [3–5]. However, conventional access to the major ampulla is more difficult in this group of patients due to the tortuosity of the jejunum [6–8]. Considering the exponential increase in RYGB procedures and the related etiology of gallstones, attention has been focused on potential options for accessing the major ampulla [4].

One potential option is to use laparoscopy for direct access to the excluded stomach. The aim of this study was to describe a technique for laparoscopic transgastric access, evaluate its feasibility in accessing the major ampulla, and perform ERCP in patients with biliary tract diseases after RYGB treatment for obesity.

Materials and Methods

This was an uncontrolled, prospective study that included 23 consecutive patients who had previously undergone laparoscopic RYGB. All patients developed benign complications of the biliary tract and were referred to ERCP.

Patient Characteristics

The majority of patients were female (19/23). The average age was 35.3 years. The mean body mass index (BMI) of the patients after bariatric surgery was 28.2 kg/m²; the average time elapsed between the RYGB and ERCP procedures was 16 months (Table 1). Some patients (10/23) were submitted to laparoscopic cholecystectomy as part of the same procedure (Fig. 1).

Table 1 Patient characteristics, including demographics, BMI, and time elapsed between bariatric surgery (RYGB) and ERCP

| Patient no. | Age (years) | Gender | CVL trans operat. | BMI (kg/m²) | Time between RYGB and ERCP (months) |
|-------------|-------------|--------|-------------------|-------------|-------------------------------------|
| 1 | 35 | W | Yes | 33.1 | 9 |
| 2 | 29 | W | Yes | 29.8 | 13 |
| 3 | 33 | W | No | 25.4 | 21 |
| 4 | 31 | M | Yes | 29.1 | 10 |
| 5 | 36 | W | No | 30.3 | 16 |
| 6 | 42 | M | No | 27.8 | 17 |
| 7 | 32 | W | No | 31.7 | 11 |
| 8 | 28 | W | No | 22.4 | 23 |
| 9 | 31 | W | No | 28.3 | 19 |
| 10 | 27 | W | Yes | 29.2 | 13 |
| 11 | 44 | W | No | 24.1 | 22 |
| 12 | 29 | M | Yes | 31.3 | 14 |
| 13 | 34 | W | No | 30.2 | 15 |
| 14 | 39 | M | Yes | 31.2 | 26 |
| 15 | 28 | W | No | 24.3 | 20 |
| 16 | 33 | W | No | 29.3 | 17 |
| 17 | 38 | W | Yes | 26.4 | 20 |
| 18 | 44 | W | Yes | 27.6 | 27 |
| 19 | 32 | W | No | 25.6 | 16 |
| 20 | 37 | W | Yes | 27.5 | 12 |
| 21 | 31 | W | No | 30.1 | 8 |
| 22 | 47 | W | No | 28.6 | 15 |
| 23 | 52 | W | Yes | 25.5 | 12 |
| | 35.30 | 19F/4M | 13N/10Y | 28.2 | 16.34 |

W women, M men, RYGB gastric bypass Roux-en-Y, CVL laparoscopic cholecystectomy, BMI body mass index, ERCP endoscopic retrograde cholangiopancreatography

Technique: Anesthesia and Procedure

The ERCP procedure was performed with an Olympus "TJF-130 video duodenoscope with Boston Scientific/Micro invasive (Natick, MA, USA) and Wilson-Cook (Winston Salem, NC, USA) accessories. The standard laparoscopy was performed with 18-mm disposable trocars (Ethicon Endo-Surgery Inc.) and three permanent surgical trocars. All procedures were conducted systematically under general anesthesia. All patients received antibiotic prophylaxis with first generation cephalosporin.

Laparoscopic access was achieved by first establishing a closed pneumoperitoneum with a Veress needle and then making four incisions. We inserted a 10-mm umbilical trocar for vision, a 12-mm trocar on the anterior axillary line in the left sub-costal region, and a 5-mm trocar in the right sub-costal region. The duodenoscope was introduced via a 15-mm trocar in the left sub-costal region. After identifying and dissecting any adherences on the anterior wall, gastrotomy was performed with a purse-string suture on the greater curve of the excluded stomach at a distance of 4 to 6 cm from the pylorus.

The duodenoscope was passed through the gastrotomy and progressed through the pylorus as far as the duodenal papilla (Figs. 2 and 3). The traditional method used for



Fig. 1 Flow chart showing the study sequence

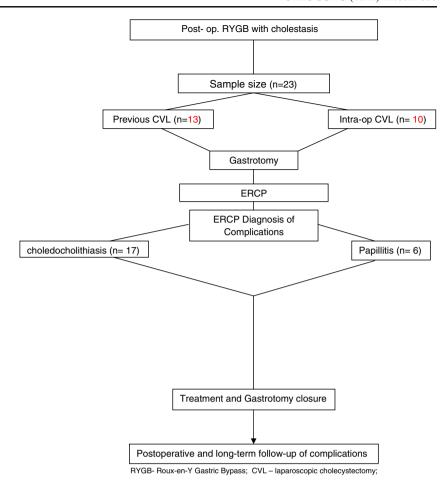

papillotomy was performed for cannulation and treatment of the biliary and pancreatic ducts. We employed radioscopy and conventional accessories, including the cannula, a guide wire, an extractor balloon, and a basket. After conclusion of the ERCP, the gastrotomy was closed in two planes with 3-0 prolene sutures. The trocars were removed under laparoscopic vision, and the incisions in the skin were sutured.

Statistical Analysis

The statistical analysis was performed with the Statistical Package for Social Science (SPSS Inc., Chicago, IL, USA, release 16.0.2, 2008). The results of quantitative variables

This prospective study evaluated a series of 23 patients that

Results

were treated with laparoscopic-assisted ERCP. The procedure resulted in a 100 % success rate (Table 2). The most common clinical pathology found was choledocholithiasis. The diagnosis was confirmed by magnetic resonance cholangiopancreatography, computed tomography (CT), and ultrasound scans. All 23 patients received an ultrasound

were presented as the mean \pm SD. Categorical variables

were expressed as proportions (relative frequency).

Fig. 2 The ERCP procedure. Introduction of the gastrotomy duodenoscope; schematic drawing of access to the duodenum through the excluded stomach; endoscopic view via cannulation of the papilla

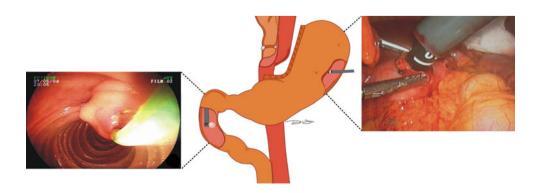



Fig. 3 Laparoscopic images of the sequence. Left—laparoscopic gastrotomy, middle—endoscopic gastrotomy route, right—gastrotomy closure

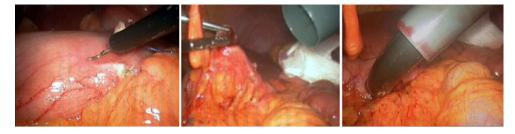

scan of the abdomen, but only four received a CT scan and magnetic resonance cholangiopancreatography.

In all cases, the ERCP procedure was concluded without intraoperative complications. Seventeen patients had common bile duct stones which were removed by sphincterotomy with laparoscopic-assisted ERCP. The papilla was swollen in six cases. Only one patient presented mild acute pancreatitis after ERCP, and that patient recovered uneventfully. In two patients who underwent cholecystectomy, antegrade catheterization of the cystic duct with a 0.035" guide wire allowed exteriorization of the wire through the papillary orifice and identification of the flat major ampulla. A needle-knife precut sphincterotomy was then executed over the exteriorized guide wire.

The mean duration of the procedure was 92.69 min and the mean period of hospitalization was 2 days. All 23 patients exhibited normal clinical results, laboratory results, and ultrasonographs of the biliary ducts at 3 and 6 months after the procedure (Fig. 1).

Discussion

Due to the large number or RYGB operations for treating obesity, laparoscopic approaches for ERCP are becoming more frequently reported. The interaction between the surgeon and the endoscopist is fundamental for the success of this procedure [9].

Table 2 Results of the ERCP procedure

| Patient no. | Clinical indication | US findings | ERCP findings | Intervention | Surgical time (min) | Hospitalization (days) |
|-------------|---------------------|---------------|---------------|--------------|---------------------|------------------------|
| 1 | CDL | Dilatation BT | CDL | SP + BSR | 134 | 3 |
| 2 | CDL | Dilatation BT | CDL | SP + BSR | 142 | 3 |
| 3 | CDL | Dilatation BT | CDL | SP + BSR | 128 | 2 |
| 4 | Cholecystitis | Dilatation BT | Papillitis | SP | 125 | 2 |
| 5 | CDL | Dilatation BT | CDL | SP + BSR | 110 | 2 |
| 6 | Obst. jaundice | Dilatation BT | Papillitis | SP | 92 | 3 |
| 7 | CDL | CDL | CDL | SP + BSR | 85 | 2 |
| 8 | Obst. jaundice | BT normal | Papillitis | SP | 94 | 2 |
| 9 | CDL | CDL | CDL | SP + BSR | 78 | 2 |
| 10 | CDL | CDL | CDL | SP + BSR | 88 | 2 |
| 11 | Obst. Jaundice | Dilatation BT | Papillitis | SP | 55 | 2 |
| 12 | Cholecystitis | Dilatation BT | Papillitis | SP | 75 | 2 |
| 13 | Cholecystitis | CCC | Papillitis | SP | 60 | 2 |
| 14 | Cholecystitis | CCC | CDL | SP + BSR | 72 | 2 |
| 15 | CDL | CDL | CDL | SP + BSR | 67 | 2 |
| 16 | CDL | Dilatation BT | CDL | SP + BSR | 87 | 2 |
| 17 | Cholecystitis | CCC | CDL | SP + BSR | 80 | 1 |
| 18 | Cholecystitis | CCC | CDL | SP + BSR | 90 | 1 |
| 19 | CDL | Dilatation BT | CDL | SP + BSR | 45 | 1 |
| 20 | CDL | CCC | CDL | SP + BSR | 105 | 4 |
| 21 | CDL | Dilatation BT | CDL | SP + BSR | 120 | 3 |
| 22 | CDL | Dilatation BT | CDL | SP + BSR | 110 | 2 |
| 23 | CDL | Dilatation BT | CDL | SP + BSR | 90 | 2 |
| | 14/CDL | 13/dilat. BT | 17/CDL | 17/SP + BSR | 92.69 | 2.13 |

CDL choledocholithiasis, CCC cholecystitis, CVL laparoscopic cholecystectomy, BT biliary tract, SP sphincterotomy, Obst. jaundice obstructive jaundice, BSR bile duct stone removal



Due to the length of the afferent loop, ballooned enteroscopes and pediatric colonoscopes have been employed to carry out oral ERCP in patients after RYGB [10]. Wright et al. described ERCP in a gastric bypass that principally used forward-facing endoscopes [11]. Mosler et al. reported massive subcutaneous emphysema after an attempted ERCP with a pediatric colonoscope in a patient that previously underwent RYGB [12]. Two major limitations to the oral approach for a ERCP after RYGB are the sparse availability of adequate accessories for the execution of procedures on the papilla and the inverted position of the major ampulla [13].

In this series, the transgastric laparoscopic approach with a duodenoscope was 100 % successful in locating and examining the papilla. This was comparable to the results achieved by Nguyen et al. [14]. The first description of the transgastric approach was reported by Schapira et al. in 1975 [15]. Ceppa et al. treated 10 patients after RYGB with transgastric laparoscopic ERCP. Of those, five were diagnosed with biliopancreatic disease, and four (80 %) underwent a papillotomy with successful results [16]. Matlock et al. used a laparoscopic approach with a gastrotomy in 10 patients diagnosed with biliopancreatic disease after RYGB. They achieved 100 % success in the catheterization of the biliary tract [17].

In the present study, all patients underwent sphincterotomy with no serious complications. Lopes et al. presented a series of nine patients after RYGB who were treated with laparoscopic transgastric endoscopy. They reported a 90 % success rate in catheterization and a 100 % success rate for the sphincterotomy. Moderate pancreatitis occurred in two patients and intra-operative pneumothorax in one patient; all three complications were immediately resolved [18]. In this study, we observed one case of mild pancreatitis that was resolved clinically. Patel et al. presented a series of eight patients who had been treated for obesity with RYGB. Of those, six received open surgery and two received laparoscopy. The latter two patients subsequently underwent gastrotomy and transgastric ERCP with a 100 % success rate and no complications [9].

As expected, choledocholithiasis was the most common clinical diagnosis in the present series. Access to the biliopancreatic tract with laparoscopic assistance has been shown to be both safe and highly successful in patients after RYGB. The use of standard endoscopic equipment facilitates the procedure and also enables direct evaluation of the abdominal cavity for treating internal hernias or adherences [18]. The complications described in other series were within acceptable limits. Despite the inherent risk involved in anesthesia and laparoscopic surgery, no mortality has been reported. The disadvantages of this approach are the need for a larger surgical/endoscopic team, the relatively long period required for execution, and consequently the higher cost [9, 13, 18].



This series of cases demonstrated that transgastric endoscopic retrograde cholangiopancreatography was feasible and safe for the management of biliary tract disease in patients treated with Roux-en-Y gastric bypass for obesity.

Conflict of Interest All contributing authors declare that they have no conflicts of interest.

References

- Buchwald H, Oien DM. Metabolic/bariatric surgery worldwide 2008. Obes Surg. 2009;19(12):1605–11.
- Wattchow DA, Hall JC, Whiting MJ, et al. Prevalence and treatment of gall stones after gastric bypass surgery for morbid obesity. Br Med J (Clin Res Ed). 1983;286(6367):763.
- Griffen Jr WO, Bivins BA, Bell RM, et al. Gastric bypass for morbid obesity. World J Surg. 1981;5(6):817–22.
- Martinez J, Guerrero L, Byers P, et al. Endoscopic retrograde cholangiopancreatography and gastroduodenoscopy after Roux-en-Y gastric bypass. Surg Endosc. 2006;20(10):1548–50.
- 5. Mason EE, Ito C. Gastric bypass in obesity. Surg Clin North Am. 1967;47(6):1345–51.
- Adler DG, Baron TH, Davila RE, et al. ASGE guideline: the role of ERCP in diseases of the biliary tract and the pancreas. Gastrointest Endosc. 2005;62(1):1–8.
- Chu YC, Yang CC, Yeh YH, et al. Double-balloon enteroscopy application in biliary tract disease—its therapeutic and diagnostic functions. Gastrointest Endosc. 2008;68(3):585–91.
- Taha MI, Freitas Jr WR, Puglia CR, et al. Predictive factors for cholelithiasis in the morbidly obese submitted to Roux-en-Y gastroplasty. Rev Assoc Med Bras. 2006;52(6):430–4.
- Patel JA, Patel NA, Shinde T, et al. Endoscopic retrograde cholangiopancreatography after laparoscopic Roux-en-Y gastric bypass: a case series and review of the literature. Am Surg. 2008;74(8):689–93.
- Emmett DS, Mallat DB. Double-balloon ERCP in patients who have undergone Roux-en-Y surgery: a case series. Gastrointest Endosc. 2007;66(5):1038–41.
- Wright BE, Cass OW, Freeman ML. ERCP in patients with longlimb Roux-en-Y gastrojejunostomy and intact papilla. Gastrointest Endosc. 2002;56(2):225–32.
- Mosler P, Fogel EL. Massive subcutaneous emphysema after attempted endoscopic retrograde cholangiopancreatography in a patient with a history of bariatric gastric bypass surgery. Endoscopy. 2007;39 Suppl 1:E155.
- Lopes TL, Baron TH. Endoscopic retrograde cholangiopancreatography in patients with Roux-en-Y anatomy. J Hepatobiliary Pancreat Sci. 2011;18(3):332–8.
- Nguyen NT, Hinojosa MW, Slone J, et al. Laparoscopic transgastric access to the biliary tree after Roux-en-Y gastric bypass. Obes Surg. 2007;17(3):416–9.
- Schapira L, Falkenstein DB, Zimmon DS. Endoscopy and retrograde cholangiography via gastrostomy. Gastrointest Endosc. 1975;22(2):103.
- Ceppa FA, Gagne DJ, Papasavas PK, et al. Laparoscopic transgastric endoscopy after Roux-en-Y gastric bypass. Surg Obes Relat Dis. 2007;3(1):21–4.
- Matlock J, Freeman ML. Endoscopic therapy of benign biliary strictures. Rev Gastroenterol Disord. 2005;5(4):206–14.
- Lopes TL, Clements RH, Wilcox CM. Laparoscopy-assisted ERCP: experience of a high-volume bariatric surgery center (with video). Gastrointest Endosc. 2009;70(6):1254–9.

