



Differences in race, molecular and tumor characteristics among women diagnosed with invasive ductal and lobular breast carcinomas

Lindsay A. Williams¹ · Katherine A. Hoadley² · Hazel B. Nichols¹ · Joseph Geradts³ · Charles M. Perou⁴ · Michael I. Love^{4,5} · Andrew F. Olshan¹ · Melissa A. Troester^{1,2,6}

Received: 15 August 2018 / Accepted: 6 December 2018 / Published online: 8 January 2019
© Springer Nature Switzerland AG 2019

Abstract

Background The dominant invasive breast cancer histologic subtype, ductal carcinoma, shows intrinsic subtype diversity. However, lobular breast cancers are predominantly Luminal A. Both histologic subtypes show distinct relationships with patient and tumor characteristics, but it is unclear if these associations remain after accounting for intrinsic subtype.

Methods Generalized linear models were used to estimate relative frequency differences (RFDs) and 95% confidence intervals (95% CIs) for the associations between age, race, tumor characteristics, immunohistochemistry (IHC) and RNA-based intrinsic subtype, TP53 status, and histologic subtype in the Carolina Breast Cancer Study (CBCS, $n = 3,182$) and The Cancer Genome Atlas (TCGA, $n = 808$).

Results Relative to ductal tumors, lobular tumors were significantly more likely to be Luminal A [CBCS RNA RFD: 44.9%, 95% CI (39.6, 50.1); TCGA: RFD: 50.5%, 95% CI (43.9, 57.1)], were less frequent among young (≤ 50 years) and black women, were larger in size, low grade, less frequently had TP53 pathway defects, and were diagnosed at later stages. These associations persisted among Luminal A tumors ($n = 242$).

Conclusions While histology is strongly associated with molecular characteristics, histologic associations with age, race, size, grade, and stage persisted after restricting to Luminal A subtype. Histology may continue to be clinically relevant among Luminal A breast cancers.

Keywords Breast cancer · Histologic subtype · Intrinsic subtype

Electronic supplementary material The online version of this article (<https://doi.org/10.1007/s10552-018-1121-1>) contains supplementary material, which is available to authorized users.

✉ Melissa A. Troester
troester@unc.edu

¹ Department of Epidemiology, Gillings School of Global Public Health, University of North Carolina at Chapel Hill, 135 Dauer Dr, Chapel Hill, NC 27599, USA

² Lineberger Comprehensive Cancer Center, University of North Carolina at Chapel Hill, Chapel Hill, NC 27599, USA

³ Department of Population Sciences, City of Hope National Medical Center, Duarte, CA 91010, USA

Introduction

Invasive breast cancer is composed of several distinct histologic subtypes. Ductal carcinoma is most commonly diagnosed, representing 60–80% of tumors and lobular carcinoma represents up to 15% of cases [1–3]. Previous clinical research has shown that compared to ductal carcinoma,

⁴ Department of Genetics, University of North Carolina at Chapel Hill, Chapel Hill, NC 27599, USA

⁵ Department of Biostatistics, Gillings School of Global Public Health, University of North Carolina at Chapel Hill, Chapel Hill, NC 27599, USA

⁶ Department of Pathology and Laboratory Medicine, School of Medicine, University of North Carolina at Chapel Hill, Chapel Hill, NC 27599, USA

lobular carcinoma tends to be diagnosed in women at older ages, presents as larger, lower grade tumors, is more frequently diagnosed at higher stage, and is associated with a higher rate of bilateral disease [1, 4–32]. While studies have shown that lobular tumors are often Luminal A intrinsic subtype, it is unclear if the observed associations between histologic subtype and tumor characteristics are similar in direction and magnitude when restricted to Luminal A tumors. As genomic tests become more widely utilized in clinical settings, it will be important to understand the relationship between histology and molecular subtype and whether both impact clinical outcomes.

A recent analysis from The Cancer Genome Atlas project (TCGA) found lobular tumors to be predominantly Luminal A intrinsic subtype and distinct from ductal tumors, which show a greater diversity of intrinsic subtypes [33]. However, TCGA samples are not racially diverse and do not span early stage of disease. Therefore, we examined the relationship between histologic and molecular subtypes in a population-based sample with larger numbers of black women, PAM50 subtype, a validated TP53 gene signature, and histologic subtype among participants in the Carolina Breast Cancer Study (1993–2013) and placed these results in context of the same associations estimated in TCGA.

Methods

Study populations

The present analysis includes 4,359 cases of invasive breast cancer from the Carolina Breast Cancer Study (CBCS), Phases 1–3 (1993–2013). The CBCS is a population-based study among women from North Carolina [34], designed to oversample younger women (aged < 50 years at diagnosis) and black women [35]. Initiated in 1993, the CBCS recruited participants from 24 (Phase 1–2) and 44 (Phase 3) of the 100 North Carolina counties using rapid case ascertainment via the North Carolina Central Cancer Registry. After giving written informed consent, CBCS breast cancer cases were enrolled under an Institutional Review Board protocol approved at the University of North Carolina. CBCS eligibility criteria included being female, a first diagnosis of invasive or *in situ* (Phase 2 only) breast cancer, aged 20–74 years at diagnosis, and residence in specified counties. Only invasive cases were included in the current analysis. Participants provided consent to access tumor tissue blocks/slides and medical records from treatment centers.

TCGA study population has been described previously [33, 36]. A total of 808 tumors from women with newly diagnosed invasive breast cancer were used in this analysis. Cases were enrolled at numerous medical institutions and provided informed consent for access to tumor tissue

specimens, which were used for histologic subtype classification, RNA extraction, RNA sequencing, and other molecular assays. Age at diagnosis, race, tumor size, lymph node status, and stage of disease were abstracted from the medical records. TCGA data is publicly available [33, 36].

Histologic subtype

Eligible CBCS cases had invasive tumor tissue available for centralized pathology review by the study pathologist. Single histologic subtype tumors were $\geq 80\%$ representative of a single histology and mixed tumors contained $\geq 20\%$ of a second histologic subtype in a tumor of another dominant (< 80%) histologic subtype. The following histologic subtypes were included in the main analysis: ductal ($n = 2,856$) and lobular ($n = 326$). In select analyses, we also considered: mixed ductal/lobular ($n = 473$) and an ‘other’ category ($n = 704$) including mixed ductal/non-lobular ($n = 285$), mucinous ($n = 89$), mixed ductal/metaplastic ($n = 63$), metaplastic ($n = 44$), DCIS w/focal invasion ($n = 44$), undifferentiated high grade ($n = 29$), tubular ($n = 23$), micropapillary ($n = 21$), papillary ($n = 19$), medullary ($n = 18$), pleomorphic lobular ($n = 17$), anaplastic ($n = 14$), apocrine ($n = 11$), cribriform ($n = 9$), neuroendocrine ($n = 3$), other ($n = 15$). Cases with unknown ($n = 99$) or missing ($n = 376$) histologic subtype were excluded.

In the TCGA, histologic subtype was available for all 808 women and was determined using clinical diagnostic criteria for histology applied by an expert pathologist committee [33]. A consensus ruling on histologic subtype was reached using the pathology reports and pathologist committee classification.

IHC-based 3-marker subtypes

For CBCS 1–2, estrogen receptor (ER) and progesterone receptor (PR) status was abstracted from medical records for approximately 80% of cases. The remaining cases with available tumor tissue had whole slide immunohistochemistry (IHC) staining performed at UNC on tumor tissue samples. The percent positivity for estrogen receptor (ER) and progesterone receptor (PR) was determined by a study pathologist using contemporaneous clinical definitions. Human epidermal growth factor receptor 2 (HER2) IHC staining was performed at UNC; positivity was defined as membrane/membrane plus cytoplasmic staining classified as weak or greater intensity in $\geq 10\%$ of tumor cells [37, 38].

In CBCS3, 98% of cases had ER, PR, and HER2 data abstracted from the medical records, serving as the primary data source to determine IHC subtype for CBCS3. For the remaining 2% of cases without medical record data on ER, PR, and HER2, IHC staining was performed at UNC. For

these 2% of cases, positivity cut points of $\geq 10\%$ were used for ER and PR. HER2 positivity was defined as 3+ staining intensity [negative was defined as 0/1+ (equivocal cases with 2+ staining were excluded)] [39]. As Allott et al. [39] have described, for the 2% of CBCS3 cases without medical records ER, PR or HER2 data in this analysis, multiple tissue microarray (TMA) cores per case were stained for ER, PR, and HER2 and a core-to-case collapsing method was applied to classify the case as positive/negative for each marker [39]. Percent positivity and staining intensity was determined by automated algorithms (Aperio Technologies).

In TCGA, ER and PR status were provided from Tissue Source Sites using contemporaneous positivity cut points. HER2 data was available for a majority of cases, but where unavailable was supplemented by TCGA using HER2 copy number rather than FISH data [33, 36].

Across CBCS and TCGA, ER, PR, and HER2 status, was used to create 3-marker IHC-based subtypes defined as: Luminal A (ER+ or PR+ [any hormone receptor positive; HR+], HER2–), Luminal B (ER+ or PR+ [HR+], HER2+), Triple Negative (TN) (ER–, PR–, HER2–), and HER2+ (ER–, PR–, HER2+).

RNA-based intrinsic subtypes

For CBCS3, RNA counting (Nanostring) assays were carried out on a randomly sampled subset of available FFPE tumor tissue cores ($n = 1,122$) [39, 40]. RNA was isolated from 2, 1.0-mm cores from the same FFPE block using the Qiagen RNeasy FFPE kit (cat# 73504). Samples lacking sufficient quality data ($n = 101$) or cases with > 1 tumor block ($n = 8$) were excluded. RNA-based intrinsic subtype was determined using the PAM50 gene signature described by Parker et al. [40]. Based on the highest Pearson correlation with a subtype-defined centroid and each tumor was categorized into one of five intrinsic subtypes (Luminal A, Luminal B, HER2, Basal-like, Normal-like).

For TCGA, RNA was extracted from flash frozen tumor samples as previously described [33, 36]. Data accessed via https://tcgadata.nci.nih.gov/docs/publications/brca_2015/. PAM50 intrinsic subtype was determined using RNA gene expression data from microarrays or RNA sequencing data and categorized into one of the five intrinsic subtypes using an algorithm similar to that applied in CBCS3 [40, 41].

TP53 status

TP53 status was determined by immunohistochemistry (IHC) and RNA expression for CBCS3 cases as described elsewhere [42]. Briefly, IHC TP53 status was available for CBCS3 cases via IHC staining performed at the UNC Translational Pathology Laboratory. CBCS3 TMA construction

with 1–4, 1 mm cores per participant, has been previously described [39]. A control TMA containing TP53 positive and negative breast tissue/cell lines was included in every staining run along with a negative control (no primary antibody).

Details of the TP53 scoring algorithm have been published [42, 43]. Briefly, TP53 staining was measured with the Aperio Nuclearv9 algorithm by quantifying tumor cellularity and was combined with the Genie Histology Pattern Recognition tool to classify the number of tumor and normal epithelial cells per core, allowing for tumor cell enrichment. To determine the average percent positivity, a method of core-to-case collapsing [39] and a percent-positivity weighting method [42, 43] were employed. Weighted percent TP53 positivity was negative/wild-type ($< 10\%$) or positive/mutant ($\geq 10\%$).

RNA-based TP53 status was determined for CBCS3 cases by detection of pathway deficiencies. In addition to the PAM50 genes, the Nanostring probe set contained 52 genes for a previously validated TP53 signature [41], which is independent of intrinsic subtype and classifies tumors as TP53 mutant-like or wild-type-like based on a similarity-to-centroid approach (Pearson coefficient) [41]. RNA-based TP53 status was available in TCGA. TP53 status (mutant-like or wild-type-like), as determined by the aforementioned TP53 gene signature, was determined using RNA gene expression data from microarrays in the same manner described above for CBCS3 [40, 41].

Statistical analysis

Generalized linear models were used to estimate relative frequency differences (RFDs) and 95% confidence intervals (95% CIs) as the measure of association between age, race, tumor characteristics, IHC subtype, intrinsic subtype, TP53 status and histologic subtype [44]. In CBCS1–3, unweighted sample size counts are presented alongside weighted percentages to account for the CBCS sampling design. The following variables were studied in association with histologic subtype in CBCS and TCGA: age (≤ 50 , > 50), race [CBCS: self-reported black, non-black ($> 98\%$ white, 2% other (referred to as white); TCGA: black and white (other races were excluded in race-specific analyses due to low sample sizes)], combined tumor grade (CBCS1/3 only) (low-intermediate, high), AJCC stage of disease (I/II, III/IV), lymph node status (positive, negative), tumor size (≤ 2 cm, > 2 cm), ER (negative/positive), PR(negative/positive), HER2 (negative/positive), 3-marker IHC-based subtype, PAM50 intrinsic breast cancer subtype (excluding Normal-like subtype), and TP53 status (IHC: negative/wild-type, positive/mutant; RNA: mutant-like, wild-type-like). Sample

percentages and generalized linear model analyses were performed in SAS v9.4 (SAS Institute, Cary, NC). Graphs were constructed using GraphPad Prism v7.02 for Windows (GraphPad Software, La Jolla, CA). *p* values were produced for a two-sided test with an alpha of 0.05 for statistical significance.

Results

Lobular characteristics in CBCS and TCGA

IHC-based and RNA-based intrinsic subtype distributions by histologic subtype, are presented in Fig. 1. Histologic

a CBCS IHC



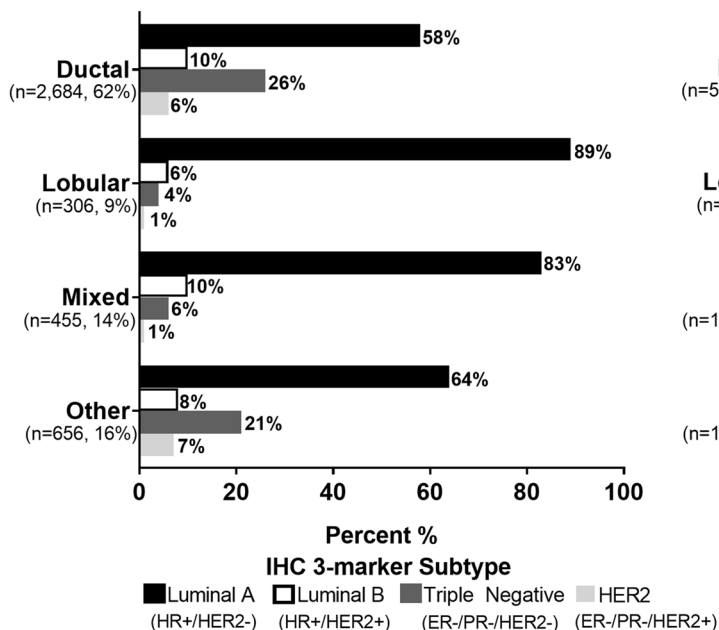

b CBCS PAM50



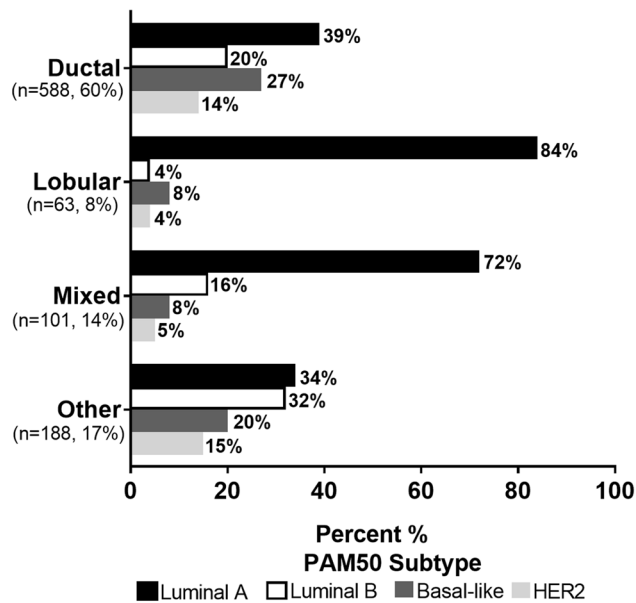

c TCGA IHC



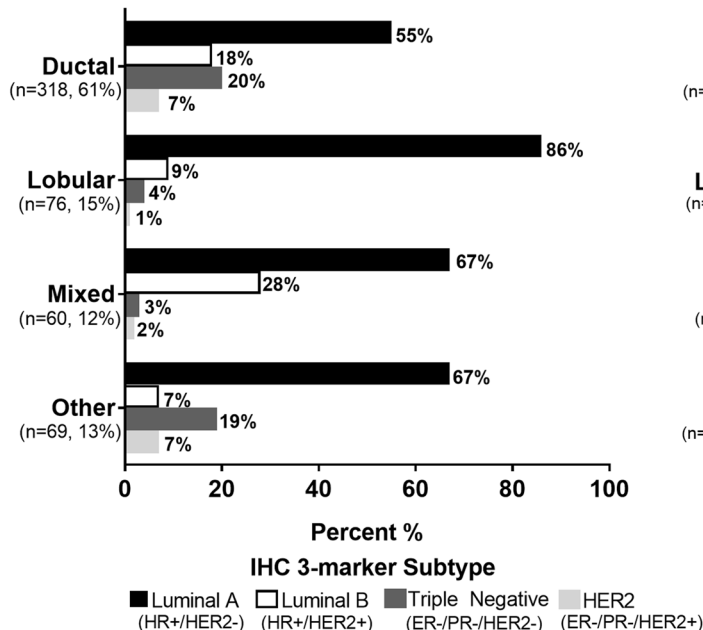

d TCGA PAM50

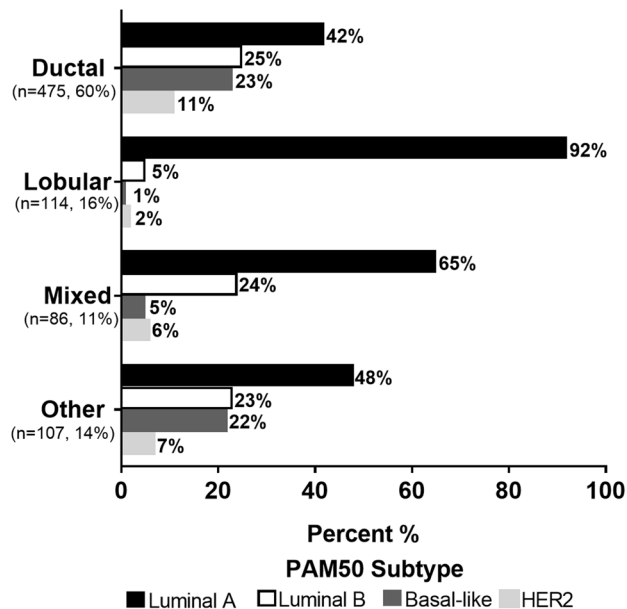

Fig. 1 a Histologic subtype and IHC subtype distributions in CBCS1-3. b Histologic and PAM50 intrinsic subtype distributions in CBCS3. c Histologic subtype and IHC subtype distributions in TCGA. d Histologic and PAM50 intrinsic subtype distributions in TCGA

distributions for CBCS3 and TCGA were similar, but TCGA had a slightly higher percentage of lobular tumors (CBCS; 9%; TCGA:15%) and a lower proportion of mixed tumors (CBCS: 16%; TCGA: 12%).

Compared to ductal tumors, lobular tumors displayed consistent differences in patient and tumor characteristics in CBCS and TCGA (Table 1). Associations between histology and age and race were weak, with black women and women ≤ 50 years of age less likely to be diagnosed with lobular disease in both studies. Compared to ductal, lobular tumors tended to be larger (CBCS Lobular relative frequency difference (RFD) (> 2 cm vs ≤ 2 cm): 14.0%, 95% CI [10.7, 17.4]), lower grade (CBCS Lobular RFD [high vs. low-intermediate]: -43.4% , 95% CI [-45.2 , -41.6]), and higher stage (CBCS Lobular RFD [III/IV vs. I/II]: 12.6, 95% CI [9.7, 15.4]). In CBCS and TCGA, lobular tumors were less frequently ER $-$, PR $-$, and HER2 $+$. The magnitude and direction of RFDs for the associations between patient and tumor characteristics and histologic subtypes were similar in CBCS and TCGA (Table 1).

Based on a TCGA report of fewer TP53 DNA mutations among lobular tumors relative to ductal tumors [33], we assessed the distribution of TP53 status by histologic subtype in CBCS (Table 2). We evaluated TP53 mutant status by IHC (CBCS3) and by RNA (CBCS3 and TCGA). Compared to ductal, lobular tumors were less likely to have TP53 mutant status (CBCS3: IHC mutant vs wild-type RFD: -21.0% ; 95% CI [-24.4 , -17.6]; RNA mutant-like vs wild-type-like RFD: -34.5% [-39.5 , -29.4]) with a slightly larger magnitude association for lobular tumors in TCGA (RNA mutant-like vs wild-type-like RFD: -41.8% ; 95% CI [-50.9 , -32.8]) (results not shown).

Molecular subtype by RNA and IHC

We observed few differences in molecular subtype distributions within histologic subtypes between CBCS and TCGA. Supplemental Fig. 1 displays the distributions of Luminal A and Triple Negative (TN)/Basal-like tumors by lobular and ductal histologic subtype and by study. Lobular tumors were predominantly Luminal A and proportions were similar by molecular subtyping method and study (CBCS IHC [Luminal A: HR+/HER2 $-$]: 89%, RNA: 84%; TCGA IHC [Luminal A: HR+/HER2 $-$]: 86%, RNA: 92%). Ductal tumors displayed more diversity in molecular subtype than lobular tumors. Proportions of ductal tumors with Luminal A subtype were similar between studies, but varied by technical method with lower percentages of ductal tumors classified as Luminal A by RNA than by IHC (Luminal A: HR+/HER2 $-$) in both CBCS3 and TCGA (CBCS IHC: 58%, RNA: 39%; TCGA IHC 55%, RNA:42%). Ductal tumors from CBCS had higher proportions of TN/Basal-like subtype than TCGA

by IHC and RNA (CBCS IHC: 26%, RNA: 27%; TCGA IHC: 20%, RNA: 23%).

We observed more pronounced differences in intrinsic subtype distribution according to technical method. The RFD and 95% CI for Luminal A compared to Non-Luminal A subtypes (IHC: Luminal B [HR+/HER2 $+$], TN, and HER2 $+$; RNA, PAM50: Luminal B, Basal-like, HER2-enriched) among lobular compared to ductal tumors are presented in Supplemental Fig. 2. Lobular tumors were more likely to be classified as Luminal A (IHC subtype: HR+/HER2 $-$), with similar magnitude RFDs in CBCS1-3 and TCGA (CBCS: RFD [LumA vs. Non-LumA]: 30.9%, 95% CI: [28.6, 33.2]; TCGA: RFD 30.8%, 95% CI: [21.1, 40.4]). The same association held for Luminal A RNA-based subtype, but the magnitude of effect was stronger (CBCS: RFD [LumA vs. Non-LumA]: 44.9%, 95% CI [39.6, 50.1]); TCGA: RFD: 50.5%, 95% CI [43.9, 57.1]). Thus, 3-marker IHC subtype results attenuated the association between histology and Luminal A subtype.

Histologic associations among Luminal A tumors

Analyses were performed among Luminal A tumors to determine if the observed associations between histologic subtype and tumor characteristics, race, and age persisted after accounting for intrinsic subtype (Table 2). When restricted to PAM50 Luminal A subtype, differences persisted for race and age with black and younger women less likely to be diagnosed with lobular as compared to ductal disease, and these estimates were similar to those observed among tumors of all PAM50 subtypes. Similarly, in RNA analyses restricted to Luminal A subtype, lobular tumors remained larger in size, less likely to be high grade, and were diagnosed at higher stages of disease than ductal tumors. Associations for tumor characteristics and histologic subtype were similar in magnitude and direction by 3-marker IHC-based Luminal A subtype in CBCS1-3 (results not shown). Ductal and lobular tumors displayed similar differences in TP53 mutant status when determined by IHC and RNA.

Discussion

Characteristics of lobular tumors were quantitatively different from those of ductal tumors in CBCS and TCGA. In both studies, lobular tumors were significantly more likely to be Luminal A, both IHC- and RNA-defined, and have lower frequencies of TP53 pathway defects than ductal tumors. As previously reported, we found lobular disease to be more common among older and white women [4, 6, 10, 11, 45] more likely to be low-intermediate tumor grade, larger tumor size, and diagnosed at later stage of disease [1, 4, 6, 9–11, 14, 16, 17, 19, 22–24, 33, 37, 46–50]. However, we show

Table 1 Relative frequency differences (RFD) and 95% confidence intervals (95% CI) for the associations between age, race, and tumor characteristics for lobular compared to ductal tumors in the Carolina Breast Cancer Study Phases 1–3 and The Cancer Genome Atlas

	CBCS1-3			TCGA		
	Ductal <i>n</i> (%*)	Lobular <i>n</i> (%*)	RFD (95% CI) ^a	Ductal <i>n</i> (%*)	Lobular <i>n</i> (%*)	RFD (95% CI) ^a
Race						
White	1,463 (76.7) (72.4) ^b	200 (83.9) (10.7) ^b	Referent	340 (84.6) (67.2) ^b	107 (92.2) (21.2) ^b	Referent
Black	1,393 (23.3) (80.7) ^b	126 (16.1) (7.5) ^b	−7.3 (−9.8, −4.8)	62 (15.4) (82.7) ^b	9 (7.8) (12.0) ^b	−7.6 (−13.7, −1.7)
Age at diagnosis						
> 50	1,232 (62.7)	166 (71.2)	Referent	320 (66.1)	98 (77.2)	Referent
≤ 50	1,624 (37.2)	160 (28.8)	−8.4 (−11.5, −5.4)	164 (33.9)	29 (22.8)	−11.1 (−19.5, −2.6)
Tumor size (cm)						
≤ 2	1,444 (58.8)	140 (44.8)	Referent	134 (29.2)	21 (16.7)	Referent
> 2	1,348 (41.2)	176 (55.2)	14.0 (10.7, 17.4)	325 (70.8)	105 (83.3)	12.5 (4.8, 20.3)
Missing	64	10		25	1	
Tumor grade[^]						
Low-intermediate	976 (53.7)	233 (97.7)	Referent			
High	1,153 (46.3)	9 (2.9)	−43.4 (−45.2, −41.6)			
Missing	727	84				
Lymph node status						
Negative	1,717 (65.0)	187 (58.6)	Referent	230 (48.4)	54 (42.9)	Referent
Positive	1,110 (35.0)	135 (41.4)	6.5 (3.2, 9.7)	245 (51.6)	72 (57.1)	5.6 (−4.2, 15.3)
Missing	29	4		9	1	
AJCC stage						
I, II	2,388 (88.1)	237 (75.6)	Referent	372 (78.3)	79 (62.7)	Referent
III, IV	407 (11.9)	81 (24.4)	12.6 (9.7, 15.4)	103 (21.7)	47 (37.3)	15.6 (6.4, 24.8)
Missing	61	8		9	1	
ER+						
ER−	1,641 (65.5)	284 (90.8)	Referent	321 (70.7)	113 (94.2)	Referent
Missing	1,164 (34.5)	39 (9.2)	−25.3 (−27.4, −23.2)	133 (29.3)	7 (5.8)	−23.5 (−29.4, −17.5)
PR+						
PR−	1,377 (54.3)	248 (76.4)	Referent	278 (61.4)	97 (81.5)	Referent
Missing	1,424 (45.7)	73 (23.6)	−22.0 (−24.9, −19.1)	175 (38.6)	22 (18.5)	−20.1 (−28.4, −11.9)
HER2−						
HER2+	55	5		31	8	
Missing	2,227 (83.3)	289 (93.1)	Referent	240 (74.8)	68 (89.5)	Referent
Missing	482 (16.7)	20 (6.9)	−9.7 (−11.6, −7.9)	81 (25.2)	8 (10.5)	−14.7 (−23.1, −6.3)
TP53 IHC[#]						
Wild-type	147	17		163	51	
Mutant	482 (73.1)	73 (94.2)	Referent			
Missing	213 (26.9)	6 (5.8)	−21.0 (−24.4, −17.6)			

*All percentages weighted for sampling fractions

[^]Grade unavailable for CBCS Phase 2 and TCGA

[#]TP53 IHC unavailable for TCGA

^aUnivariable model for each tumor characteristic and histologic subtype

^bRow percentages

that the associations between lobular subtype and patient/tumor characteristics, with the exception of TP53 status, persisted among Luminal A subtype only, suggesting that

histology contributes to these observed associations even after restricting to a single, and the dominant, molecular subtype.

Table 2 Relative frequency differences (RFD) and 95% confidence intervals (95% CI) for the associations between patient and tumor characteristics for lobular compared to ductal tumors, overall and among Luminal A intrinsic subtype tumors in the Carolina Breast Cancer Study Phase 3

	PAM50 Luminal A			All PAM50 subtypes [^]		
	Ductal <i>n</i> (% ^a)	Lobular <i>n</i> (% ^a)	RFD (95% CI)	Ductal <i>n</i> (% ^a)	Lobular <i>n</i> (% ^a)	RFD (95% CI)
Race						
White	119 (84.0)	35 (89.0)	Referent	287 (76.0)	39 (84.6)	Referent
Black	73 (16.0)	15 (11.0)	−5.0 (−10.2, 0.0)	301 (24.0)	24 (15.4)	−8.6 (−13.7, −3.6)
Age at diagnosis						
>50	106 (72.6)	30 (78.8)	Referent	314 (66.6)	23 (77.8)	Referent
≤50	86 (27.4)	20 (21.2)	−6.2 (−12.9, 0.0)	274 (33.4)	40 (22.2)	−11.2 (−17.0, −5.4)
Tumor size (cm)						
≤2	124 (70.7)	16 (32.7)	Referent	304 (57.9)	24 (35.5)	Referent
>2	68 (29.3)	34 (67.3)	38.0 (30.6, 45.5)	283 (42.1)	39 (64.5)	22.5 (15.9, 29.0)
Missing				1		
Tumor grade						
Low-intermediate	144 (81.1)	48 (95.8)	Referent	211 (45.1)	61 (96.4)	Referent
High	48 (18.9)	2 (4.2)	−14.7 (−18.9, −10.7)	377 (54.9)	2 (3.6)	−51.4 (−54.8, −48.1)
Lymph node status						
Negative	126 (69.5)	31 (57.5)	Referent	343 (61.4)	36 (52.3)	Referent
Positive	66 (30.5)	19 (42.5)	12.1 (4.3, 19.8)	244 (38.6)	27 (47.7)	9.1 (2.3, 15.9)
AJCC stage						
I, II	168 (89.9)	35 (64.2)	Referent	493 (86.5)	45 (63.5)	Referent
III, IV	24 (10.1)	15 (35.8)	25.7 (18.6, 32.8)	95 (13.5)	18 (36.5)	23.0 (16.6, 29.4)
TP53 IHC						
Wild-type	137 (90.8)	37 (95.2)	Referent	313 (69.8)	46 (91.4)	Referent
Mutant	18 (9.2)	4 (4.8)	−4.3 (−8.5, −0.1)	158 (30.2)	6 (8.6)	−37.8 (−42.7, −32.9)
Missing	37	9		117	11	
TP53 RNA						
Wild-type-like	184 (97.0)	50 (100.0)		344 (50.6)	54 (87.2)	Referent
Mutant-like	8 (3.0)	0 (0.0)	Not estimable	244 (49.4)	9 (12.8)	−21.5 (−26.3, −16.8)
Missing	0	0				

^aAll percentages weighted for the CBCS sampling fractions[^]Excluding normal-like subtype samples

We observed associations that were quantitatively similar between two studies (CBCS and TCGA), but found that associations varied somewhat by technical method. In our study, the RFD for Luminal A subtype was 31% (comparing lobular to ductal) by IHC, but was 45% and 51% by RNA (CBCS3 and TCGA, respectively). In a sample of 75 lobular tumors from the I-SPY trial, Lips et al. (2012) determined PAM50 subtypes and reported an RFD of 44% for Luminal A subtype among lobular compared to ductal tumors, similar to our findings [50]. Other studies using IHC have reported RFDs for Luminal A subtype among lobular compared to ductal tumors ranging from 6 to 39%, reflecting tremendous molecular variability in the tumors studied [14, 16, 19, 22, 37, 47–49, 51, 52]. Proportions of Luminal A ductal tumors were also different between IHC subtype and RNA subtype data, suggesting RNA subtyping may be

important for understanding associations between intrinsic subtype and histology.

In our study, we observed higher proportions of TP53 mutant-like tumors (RNA) than TP53 accumulation (IHC) in each histologic subtype. Compared to ductal tumors, lobular tumors were less frequently TP53 mutant by IHC, as previously reported [4, 10, 11], and less frequently TP53 mutant-like by RNA in CBCS3 and TCGA. Nearly 50% of CBCS3 ductal tumors were TP53 mutant-like by RNA, whereas only 13% of lobular tumors showed the same molecular profile. This difference was also pronounced in TCGA, where the RFD for TP53 mutation among lobular (versus ductal) was greater than 40% (results not shown). However, when we restricted our analyses to Luminal A subtype tumors, we observed very low frequencies of either ductal or lobular tumors that were TP53 mutant by IHC or mutant-like by

RNA suggesting that TP53 status may be largely associated with molecular, rather than histologic subtype.

Our study should be interpreted in light of some limitations. We used centralized pathology review to classify tumors as a pure histologic subtype if < 80% of a dominant histologic subtype was present. Classification rules for histologic subtypes vary and a uniform definition has not been established. In TCGA, an expert panel sought consensus for lobular versus ductal carcinoma and all discrepancies were adjudicated. These differences in classification could explain the differences histologic subtype frequencies between the two studies [33]. However, overall direction of each association was very similar between the two studies for all patient and tumor characteristics examined. Due to low sample sizes of lobular tumors with non-Luminal A subtypes, we were unable to examine lobular associations with tumor and patient characteristics among molecular subtypes other than Luminal A. Likewise, we were unable to study molecular characteristics of the rare histologic subtypes diagnosed in less than 2% of cases in CBCS. Rare histologic and molecular subtype combinations will likely require large, consortia-based investigations.

To conclude, patterns of association between lobular tumors and patient and tumor characteristics were similar when restricted to Luminal A intrinsic subtype, suggesting histology reflects some robust biological differences. Future research may leverage the molecular differences between lobular and ductal tumors to improve classification and prognostication.

Acknowledgments We would like to thank that participants who generously participated in these studies. This work was supported by the Komen Graduate Training and Disparities Research Training Grant (LAW); Komen Career Catalyst Grant (CCR16376756) (KAH); National Institutes of Health: P50 CA058223 and U01 CA179715 (AFO and MAT); R01 HG009125, P01 CA142538, and P30 ES010126 (MIL), and U54 CA156733 (MAT), R01 CA19575401 (CMP).

References

- Arps DP, Healy P, Zhao L et al (2013) Invasive ductal carcinoma with lobular features: a comparison study to invasive ductal and invasive lobular carcinomas of the breast. *Breast Cancer Res Treat* 138:719–726. <https://doi.org/10.1007/s10549-013-2493-2>
- Makki J (2015) Diversity of breast carcinoma: histological subtypes and clinical relevance. *Clin Med Insights Pathol* 8:23–31. <https://doi.org/10.4137/CPath.S31563.TYPER>
- Rosen PP (2009) Rosen's breast pathology, 3rd edn. Lippincott Williams & Wilkins, Philadelphia
- Arpino G, Bardou VJ, Clark GM, Elledge RM (2004) Infiltrating lobular carcinoma of the breast: tumor characteristics and clinical outcome. *Breast Cancer Res* 6:R149–R156. <https://doi.org/10.1186/bcr767>
- Cristofanilli M, Gonzalez-Angulo A, Sneige N et al (2005) Invasive lobular carcinoma classic type: response to primary chemotherapy and survival outcomes. *J Clin Oncol* 23:41–48. <https://doi.org/10.1200/JCO.2005.03.111>
- Li CI, Uribe DJ, Daling JR (2005) Clinical characteristics of different histologic types of breast cancer. *Br J Cancer* 93:1046–1052. <https://doi.org/10.1038/sj.bjc.6602787>
- Li CI (2010) Risk of mortality by histologic type of breast cancer in the United States. *Horm Cancer* 1:156–165. <https://doi.org/10.1007/s12672-010-0016-8>
- Pestalozzi BC, Zahrieh D, Mallon E et al (2008) Distinct clinical and prognostic features of infiltrating lobular carcinoma of the breast: combined results of 15 International Breast Cancer Study Group clinical trials. *J Clin Oncol* 26:3006–3014. <https://doi.org/10.1200/JCO.2007.14.9336>
- Phipps AI, Li CI, Kerlikowske K et al (2010) Risk factors for ductal, lobular, and mixed ductal-lobular breast cancer in a screening population. *Cancer Epidemiol Biomarkers Prev* 19:1643–1654. <https://doi.org/10.1158/1055-9965.EPI-10-0188>
- Rakha EA, Gill MS, El-Sayed ME et al (2009) The biological and clinical characteristics of breast carcinoma with mixed ductal and lobular morphology. *Breast Cancer Res Treat* 114:243–250. <https://doi.org/10.1007/s10549-008-0007-4>
- Zengel B, Yararbas U, Duran A et al (2015) Comparison of the clinicopathological features of invasive ductal, invasive lobular, and mixed (invasive ductal + invasive lobular) carcinoma of the breast. *Breast Cancer* 22:374–381. <https://doi.org/10.1007/s12282-013-0489-8>
- Metzger Filho O, Giobbie-Hurder A, Mallon E et al (2015) Relative effectiveness of letrozole compared with tamoxifen for patients with lobular carcinoma in the BIG 1–98 Trial. *J Clin Oncol* 33:2772–2779. <https://doi.org/10.1200/JCO.2015.60.8133>
- Badowska-Kozakiewicz AM, Patera J, Sobol M, Przybylski J (2015) The role of oestrogen and progesterone receptors in breast cancer—immunohistochemical evaluation of oestrogen and progesterone receptor expression in invasive breast cancer in women. *Współczesna Onkol* 3:220–225. <https://doi.org/10.5114/wo.2015.51826>
- Azim HA, Malek RA, Azim HA (2014) Pathological features and prognosis of lobular carcinoma in Egyptian breast cancer patients. *Womens Health (Lond Engl)* 10:511–518. <https://doi.org/10.2217/whe.14.48>
- Biglia N, Maggiorotto F, Liberale V et al (2013) Clinical-pathologic features, long term-outcome and surgical treatment in a large series of patients with invasive lobular carcinoma (ILC) and invasive ductal carcinoma (IDC). *Eur J Surg Oncol* 39:455–460. <https://doi.org/10.1016/j.ejso.2013.02.007>
- Braunstein LZ, Brock JE, Chen Y-H et al (2015) Invasive lobular carcinoma of the breast: local recurrence after breast-conserving therapy by subtype approximation and surgical margin. *Breast Cancer Res Treat* 149:555–564. <https://doi.org/10.1007/s10549-015-3273-y>
- Cha YJ, Jung WH, Cho NH, Koo JS (2015) Expression of sarcosine metabolism-related proteins in invasive lobular carcinoma: comparison to invasive ductal carcinoma. *Yonsei Med J* 56:598–607. <https://doi.org/10.3349/ymj.2015.56.3.598>
- Delpech Y, Coutant C, Hsu L et al (2013) Clinical benefit from neoadjuvant chemotherapy in oestrogen receptor-positive invasive ductal and lobular carcinomas. *Br J Cancer* 108:285–291. <https://doi.org/10.1038/bjc.2012.557>
- García-Fernández A, Lain JM, Chabrera C et al (2015) Comparative long-term study of a large series of patients with invasive ductal carcinoma and invasive lobular carcinoma. Loco-regional recurrence, metastasis, and survival. *Breast J* 21:533–537. <https://doi.org/10.1111/tbj.12455>
- Kwast ABG, Groothuis-Oudshoorn KCGM, Grandjean I et al (2012) Histological type is not an independent prognostic factor

- for the risk pattern of breast cancer recurrences. *Breast Cancer Res Treat* 135:271–280. <https://doi.org/10.1007/s10549-012-2160-z>
21. Rakha E, El-Sayed ME, Menon S et al (2008) Histologic grading is an independent prognostic factor in invasive lobular carcinoma of the breast. *Breast Cancer Res Treat* 111:121–127. <https://doi.org/10.1007/s10549-007-9768-4>
 22. Jung S-Y, Jeong J, Shin S-H et al (2010) The invasive lobular carcinoma as a prototype luminal A breast cancer: a retrospective cohort study. *BMC Cancer* 10:664. <https://doi.org/10.1186/1471-2407-10-664>
 23. Bharat A, Gao F, Margenthaler JA (2009) Tumor characteristics and patient outcomes are similar between invasive lobular and mixed invasive ductal/lobular breast cancers but differ from pure invasive ductal breast cancers. *Am J Surg* 198:516–519. <https://doi.org/10.1016/j.amjsurg.2009.06.005>
 24. Suryadevara A, Paruchuri LP, Banisaeed N et al (2010) The clinical behavior of mixed ductal/lobular carcinoma of the breast: a clinicopathologic analysis. *World J Surg Oncol* 8:51. <https://doi.org/10.1186/1477-7819-8-51>
 25. Connors AL, Jones KN, Hruska CB et al (2015) Direct-conversion molecular breast imaging of invasive breast cancer: imaging features, extent of invasive disease, and comparison between invasive ductal and lobular histology. *Am J Roentgenol* 205:W374–W381. <https://doi.org/10.2214/AJR.14.13502>
 26. Tavassoli F, Schnitt SJ, Hoefler H et al (2003) Intraductal proliferative lesions. In: Tavassoli F, Devilee P (eds) *World Health Organization classification of tumours. Pathology and genetics of tumours of the breast and female genital organs*. IARC Press, Lyon, pp 63–74
 27. Vlug E, Ercan C, van der Wall E et al (2014) Lobular breast cancer: pathology, biology, and options for clinical intervention. *Arch Immunol Ther Exp (Warsz)* 62:7–21. <https://doi.org/10.1007/s00005-013-0251-0>
 28. Weiss A, Chang DC (2016) A comparison of breast-specific gamma imaging of invasive lobular carcinomas and ductal carcinomas. *JAMA Surg* 150(8):815–816. <https://doi.org/10.1001/jamasurg.2015.0962>
 29. Langlands F, White J, Kearins O et al (2015) Contralateral breast cancer: incidence according to ductal or lobular phenotype of the primary. *Clin Radiol* 71:159–163. <https://doi.org/10.1016/j.crad.2015.10.030>
 30. Kanumuri P, Hayse B, Killelea BK et al (2015) Characteristics of Multifocal and multicentric breast cancers. *Ann Surg Oncol* 22:2475–2482. <https://doi.org/10.1245/s10434-015-4430-6>
 31. Arps DP, Jorns JM, Zhao L et al (2014) Re-excision rates of invasive ductal carcinoma with lobular features compared with invasive ductal carcinomas and invasive lobular carcinomas of the breast. *Ann Surg Oncol* 21:4152–4158. <https://doi.org/10.1245/s10434-014-3871-7>
 32. Cao A-Y, Huang L, Wu J et al (2012) Tumor characteristics and the clinical outcome of invasive lobular carcinoma compared to infiltrating ductal carcinoma in a Chinese population. *World J Surg Oncol* 10:152. <https://doi.org/10.1186/1477-7819-10-152>
 33. Ciriello G, Gatzka ML, Beck AH et al (2015) Comprehensive molecular portraits of invasive lobular breast cancer. *Cell* 163:506–519. <https://doi.org/10.1016/j.cell.2015.09.033>
 34. Newman B, Moorman PG, Millikan R et al (1995) The Carolina Breast Cancer Study: integrating population-based epidemiology and molecular biology. *Breast Cancer Res Treat* 35:51–60
 35. Moorman PG, Millikan RC, Newman B (2001) Oral contraceptives and breast cancer among African-American women and White women. *J Natl Med Assoc* 93:329–334
 36. The Cancer Genome Atlas Network (2012) Comprehensive molecular portraits of human breast tumors. *Nature* 490:61–70. <https://doi.org/10.1038/nature11412.Comprehensive>
 37. Carey LA, Perou CM, Livasy CA et al (2006) Race, breast cancer subtypes, and survival in the Carolina Breast Cancer Study. *JAMA* 295:2492–2502. <https://doi.org/10.1001/jama.295.21.2492>
 38. O'Brien KM, Cole SR, Tse C-K et al (2010) Intrinsic breast tumor subtypes, race, and long-term survival in the Carolina Breast Cancer Study. *Clin Cancer Res* 16:6100–6110. <https://doi.org/10.1158/1078-0432.CCR-10-1533>
 39. Allott EH, Cohen SM, Geradts J et al (2016) Performance of three-biomarker immunohistochemistry for intrinsic breast cancer subtyping in the AMBER consortium. *Cancer Epidemiol Biomarkers Prev* 25:470–478. <https://doi.org/10.1158/1055-9965.EPI-15-0874>
 40. Parker JS, Mullins M, Cheang MCU et al (2009) Supervised risk predictor of breast cancer based on intrinsic subtypes. *J Clin Oncol* 27:1160–1167. <https://doi.org/10.1200/JCO.2008.18.1370>
 41. Troester MA, Herschkowitz JJ, Oh DS et al (2006) Gene expression patterns associated with p53 status in breast cancer. *BMC Cancer* 6:276. <https://doi.org/10.1186/1471-2407-6-276>
 42. Williams LA, Butler EN, Sun X et al (2018) TP53 protein levels, RNA-based pathway assessment, and race among invasive breast cancer cases. *NPJ Breast Cancer* June 25:4:13. <https://doi.org/10.1038/s41523-018-0067-5>
 43. Taylor NJ, Nikolaishvili-Feinberg N, Midkiff BR et al (2015) Rational manual and automated scoring thresholds for the immunohistochemical detection of TP53 missense mutations in human breast carcinomas. *Appl Immunohistochem Mol Morphol* 24:1–7
 44. Spiegelman D, Hertzmark E (2005) Easy SAS calculations for risk or prevalence ratios and differences. *Am J Epidemiol* 162:199–200. <https://doi.org/10.1093/aje/kwi188>
 45. Furberg H, Millikan R, Dressler L et al (2001) Tumor characteristics in African American and white women. *Breast Cancer Res Treat* 68(1):33–43
 46. Iorfida M, Maiorano E, Orvieto E et al (2012) Invasive lobular breast cancer: subtypes and outcome. *Breast Cancer Res Treat* 133:713–723. <https://doi.org/10.1007/s10549-012-2002-z>
 47. Caldarella A, Buzzoni C, Crocetti E et al (2013) Invasive breast cancer: a significant correlation between histological types and molecular subgroups. *J Cancer Res Clin Oncol* 139:617–623. <https://doi.org/10.1007/s00432-012-1365-1>
 48. Lim ST, Yu JH, Park HK et al (2014) A comparison of the clinical outcomes of patients with invasive lobular carcinoma and invasive ductal carcinoma of the breast according to molecular subtype in a Korean population. *World J Surg Oncol* 12:56. <https://doi.org/10.1186/1477-7819-12-56>
 49. Engstrøm MJ, Opdahl S, Vatten LJ et al (2015) Invasive lobular breast cancer: the prognostic impact of histopathological grade, E-cadherin and molecular subtypes. *Histopathology* 66:409–419. <https://doi.org/10.1111/his.12572>
 50. Lips EH, Mukhtar R, Yau C et al (2012) Lobular histology and response to neoadjuvant chemotherapy in invasive breast cancer. *Breast Cancer Res Treat* 136:35–43. <https://doi.org/10.1007/s10549-012-2233-z>
 51. Sisti JS, Collins LC, Beck AH et al (2016) Reproductive risk factors in relation to molecular subtypes of breast cancer: results from the nurses' health studies. *Int J Cancer* 138:2346–2356. <https://doi.org/10.1002/ijc.29968>
 52. Cha YJ, Kim YH, Cho NH, Koo JS (2014) Expression of autophagy related proteins in invasive lobular carcinoma: comparison to invasive ductal carcinoma. *Int J Clin Exp Pathol* 7:3389–3398