



Reduced grey matter volume of amygdala and hippocampus is associated with the severity of autistic symptoms and language abilities in school-aged children with Autism Spectrum Disorder: an exploratory study

Vardan Arutiunian¹ · Elizaveta Davydova^{3,6} · Darya Pereverzeva³ · Alexander Sorokin^{3,4} · Svetlana Tyushkevich³ · Uliana Mamokhina³ · Kamilla Danilina^{3,7} · Olga Dragoy^{2,5}

Received: 7 April 2023 / Accepted: 29 May 2023 / Published online: 11 June 2023
© The Author(s), under exclusive licence to Springer-Verlag GmbH Germany, part of Springer Nature 2023

Abstract

The core symptoms of Autism Spectrum Disorder (ASD) are impairments in social interaction/communication and the presence of stereotyped and repetitive behaviour. The amygdala and hippocampus are involved in core functions in the “social brain” and, thus, may be of particular interest in ASD. Previous studies demonstrated inconsistent results, revealing both increased and reduced volume of these brain structures in individuals with ASD. In this study, we investigated the grey and white matter volumes of amygdala and hippocampus in primary-school-aged children with and without ASD. Also, we assessed the relationships between the volume of brain structures and behavioural measures in children with ASD. A total of 36 children participated in the study: 18 children with ASD (13 boys, age range 8.01–14.01 years, mean age (M_{age}) = 10.02, standard deviation (SD) = 1.76) and 18 age- and sex-matched typically developing controls (13 boys, age range 7.06–12.03 years, M_{age} = 10.00, SD = 1.38). The whole-brain structural magnetic resonance imaging (MRI) was applied to acquire T1 images for each child. The results showed a bilateral reduction in grey matter volume of amygdala and hippocampus in children with ASD, but no difference was found in white matter volume. Importantly, pathological reduction in grey matter volume of amygdala was associated with lower language skills and more severe autistic traits; also, a reduced grey matter volume of the left hippocampus was related to lower language skills in the ASD group.

Keywords Autism Spectrum Disorder · Grey/white matter volume · Amygdala · Hippocampus · Communication and language

✉ Vardan Arutiunian
vardan.arutyunyan89@gmail.com

¹ Center for Child Health, Behavior and Development, Seattle Children’s Research Institute, 1920 Terry Ave., Seattle, WA 98101, USA

² Center for Language and Brain, HSE University, Moscow, Russia

³ Federal Resource Center for ASD, Moscow State University of Psychology and Education, Moscow, Russia

⁴ Haskins Laboratories, New Haven, CT, USA

⁵ Institute of Linguistics, Russian Academy of Sciences, Moscow, Russia

⁶ Chair of Differential Psychology and Psychophysiology, Moscow State University of Psychology and Education, Moscow, Russia

⁷ Scientific Research and Practical Center of Pediatric Psychoneurology, Moscow, Russia

Introduction

Difficulties in social interaction and communication and the presence of stereotyped and repetitive behaviour are among the core symptoms of Autism Spectrum Disorder (ASD; American Psychiatric Association 2013). Recent magnetic resonance imaging (MRI) studies have identified numerous structural brain abnormalities associated with core and co-occurring symptoms of ASD (Ecker 2017). The amygdala in tandem with hippocampus has been consistently investigated in ASD, given their involvement in core functions in the “social brain” and, thus, in core symptoms of this disorder (Banker et al. 2021; Goodman et al. 2014). Previous findings, however, provided contradictory evidence for the alterations in these regions.

Studies in the amygdala have demonstrated both volume enlargement and its reduction in children with ASD (Aylward et al. 1999; Murphy et al. 2012) as well as no difference between the ASD group and typically developing (TD) controls (Haar et al. 2016). Similarly, abnormalities in hippocampus in individuals with ASD were associated with both greater and lower volume (Eilam-Stock et al. 2016; Xu et al. 2020), while also there was an evidence for absence of difference between ASD and TD groups (Aylward et al. 1999). In addition, some studies have shown the atypical asymmetry of amygdala and hippocampus in children with ASD, whereas other findings did not demonstrate it (Monterrey et al. 2017; Richards et al. 2020). The studies also have revealed relationships between pathological increase as well as decrease in the volume of amygdala/hippocampus and social communication deficit, emotional problems, cognitive functioning, and language skills in individuals with ASD (e.g. Bachevalier and Loveland 2006; Banker et al. 2021; DeLong 1992). Inconsistencies in the findings may be caused by the difference in the age range of participants, methodology, highly heterogeneous nature of ASD population, etc.

This exploratory study aimed to investigate a volume of amygdala and hippocampus of primary-school-aged children with ASD compared to age- and sex-matched TD controls as well as patterns of asymmetry of these brain structures. Also, the study addressed the relationships between the volume of amygdala/hippocampus and clinical/behavioural characteristics in ASD group measured in formal assessment (non-verbal IQ, language skills, and the severity of autistic symptoms). The significance of the study is twofold: first, our sample of children included only primary-school-aged participants, whereas most of the studies consisted of children from a broader age range, so we were able to investigate the neurobiological mechanisms of clinical symptoms of a narrow and less-studied group of individuals with ASD. Second, we focused not on the total volume of amygdala and hippocampus (or only grey matter volume) as many studies did but on the grey and white matter volumes of these brain structures separately in the same groups of participants; this could help to understand the roles of grey/white matter in the difference of volume between ASD and TD groups as well as their association with clinical measures separately.

Methods

Participants

The data were collected from 18 children with ASD (13 boys, age range 8.01–14.01 years, mean age (M_{age}) = 10.02, standard deviation (SD) = 1.76) and 18 age- and sex-matched TD controls (13 boys, age range 7.06–12.03 years,

M_{age} = 10.00, SD = 1.38). The ASD group met the criteria of the International Classification of Diseases—10, and 16 out of 18 children were also assessed with Autism Diagnosis Observation Schedule—Second Edition, ADOS-2 (Lord et al. 2012). A behavioural assessment of both groups of children included the screening of non-verbal intelligence (IQ) (Kaufman and Kaufman 2004; Raven 2000; Wechsler 1991), language abilities (Arutiunian et al. 2022), and severity of autistic symptoms measured with Autism Spectrum Quotient: Children's Version, AQ (Auyeung et al. 2008). All children had normal hearing (based on the screening with Audiogram version 4.6.1.3, Professional Audiometric System; Sennheiser HAD 280 audiometry headphones) and normal or corrected-to-normal vision. Table 1 provides the demographic information for both groups.

Structural MRI acquisition and processing

The whole-brain structural MRIs were acquired with a 1.5 T Siemens Avanto scanner with the following parameters: repetition time = 1900 ms, echo time = 3.37 ms, flip angle = 15°, matrix size = 256 × 256 × 176, voxel size = 1.0 × 1.0 × 1.0 mm³. Before MRI acquisition, each child had the opportunity to familiarise himself with the equipment, and an assistant provided a detailed explanation about procedure. No sedation was used during the scanning, and a total scanning time was ~ 7 min.

The MRI data processing was performed with Computational Anatomy Toolbox, CAT12 (<http://www.neuro.uni-jena.de/cat/>) and Statistical Parametric Mapping 12 (<https://www.fil.ion.ucl.ac.uk/spm/software/spm12/>) on Matlab R2017a, using standard pipeline: an alignment of T1-weighted MRIs with the anterior commissure–posterior commissure (AC–PC) plane; segmentation into native-space grey matter, white matter, and cerebrospinal fluid images (the results of the segmentation of each MRI were inspected for the quality; all images had resolution = 85% 'good', two children with ASD had Image Quality Rating (IQR) = 'sufficient' and other participants had IQR from 'good' to 'excellent' based on the image quality measures provided by CAT12); an alignment of brain images from the native-space to the Montreal Neurological Institute standard space MNI-152 template; 4) a standard smoothing procedure with 8 mm FWHM Gaussian kernel. The normalised and smoothed volume data (grey/white matter) were extracted for the left and right amygdalae and hippocampi for further statistical analysis.

Statistical analysis

Linear mixed-effects models with nested contrasts were used to (1) compare volumes of amygdala and hippocampus between ASD and TD groups of children; (2) provide

Table 1 Demographic information for ASD and TD groups of children, $M \pm SD$ (range)

Characteristics	Group		<i>t</i>	<i>p</i>
	ASD, <i>N</i> = 18	TD, <i>N</i> = 18		
	boys, <i>N</i> = 13; girls, <i>N</i> = 5	boys, <i>N</i> = 13; girls, <i>N</i> = 5		
Age in years	10.02 ± 1.76 (8.01–14.01)	10.00 ± 1.38 (7.06–12.03)	0.31	0.76
Mean language score ^a	0.77 ± 0.21 (0.20–0.93)	0.95 ± 0.02 (0.90–0.99)	−3.49	0.002**
AQ total score	84.39 ± 19.35 (45–120)	51.28 ± 15.14 (25–83)	5.60	< 0.001***
Non-verbal IQ ^b	87.50 ± 18.64 (41–118)	32.00 ± 2.94 (23–36)	–	–
ADOS, raw score				
Module 1 (<i>N</i> _{children} = 1)	12	–	–	–
Module 2 (<i>N</i> _{children} = 4)	14.50 ± 5.92 (8–20)	–	–	–
Module 3 (<i>N</i> _{children} = 11)	10.63 ± 2.01 (8–14)	–	–	–
ADOS ^c , severity score				
Module 1 (<i>N</i> _{children} = 1)	6	–	–	–
Module 2 (<i>N</i> _{children} = 4)	6.20 ± 1.70 (4–8)	–	–	–
Module 3 (<i>N</i> _{children} = 11)	6.50 ± 1.00 (5–8)	–	–	–

We run *t* tests to compare the characteristics of ASD and TD groups of children. The significance is labelled with * $p < 0.05$, ** $p < 0.01$, *** $p < 0.001$.

^aMean language score is a mean score across all subtests of the Russian Child Language Assessment Battery (Arutiunian et al. 2022), a standardised test for assessment of phonology, vocabulary, morphosyntax, and discourse in both production and comprehension. The information about language tests as well as scoring is freely available online: 1) <https://osf.io/uaxrd>, 2) <https://osf.io/x8hty>.

^bBecause non-verbal intelligence was measured with different tools in ASD and TD groups (K ABC – II, WISC – III, and Raven’s Matrices), we do not provide the comparison in non-verbal IQ. All TD children were within the normal range, according to Raven’s Coloured Progressive Matrices. We used cut-off values presented in the original publication for each age-group (i.e. 22 for 7–7.5-year-olds, 23 for 7.5–8-year-olds, etc.).

^cThe Autism Diagnosis Observation Schedule—Second Edition (ADOS-2) calibrated severity score has a range of 0–10, with a score of ≥ 4 consistent with a diagnosis of ASD

between-hemisphere (left vs. right) comparisons in the volumes of amygdala and hippocampus in children with and without ASD separately; and (3) assess the relationships between volumes of amygdala/hippocampus and behavioural measures in children with ASD. Correlation matrices were applied to explore the association between volumes of brain structures in ASD and TD groups separately.

The models were estimated in R (R Core Team 2019) with the *lme4* package (Bates et al. 2015); the data were plotted with *ggplot2* (Wickham 2016) and *corrplot* (Wei and Simko 2021) packages. Supplementary file 1 provides all R codes used in the analysis with the structures/formulae for each model.

Results

The tables with full model outcomes are provided in Supplementary file 2. A graphical illustration of regions investigated in the study can be seen in Fig. 1A.

Between-group comparisons in the volume of brain structures

The results showed a bilateral reduction in grey matter volume of amygdala and hippocampus in children with ASD (p values are significant at the $\alpha = 0.025$ level): left amygdala, $\beta = 0.11$, $SE = 0.04$, $t = 3.00$, $p = 0.003$; right amygdala, $\beta = 0.10$, $SE = 0.04$, $t = 2.91$, $p = 0.004$; left hippocampus, $\beta = 0.25$, $SE = 0.10$, $t = 2.60$, $p = 0.009$; right hippocampus, $\beta = 0.22$, $SE = 0.10$, $t = 2.33$, $p = 0.02$. There were no differences between groups in white matter volume of these brain structures (see Supplementary file 2, Tables 1–4; Fig. 1B).

Correlation matrices demonstrated that children with ASD have less associated with each other brain regions compared to TD controls (p values are significant at the $\alpha = 0.001$ level; Fig. 1C).

Asymmetry of brain structures in children with and without ASD

For amygdala, we did not find a difference in both grey and white matter volumes between left and right hemispheres

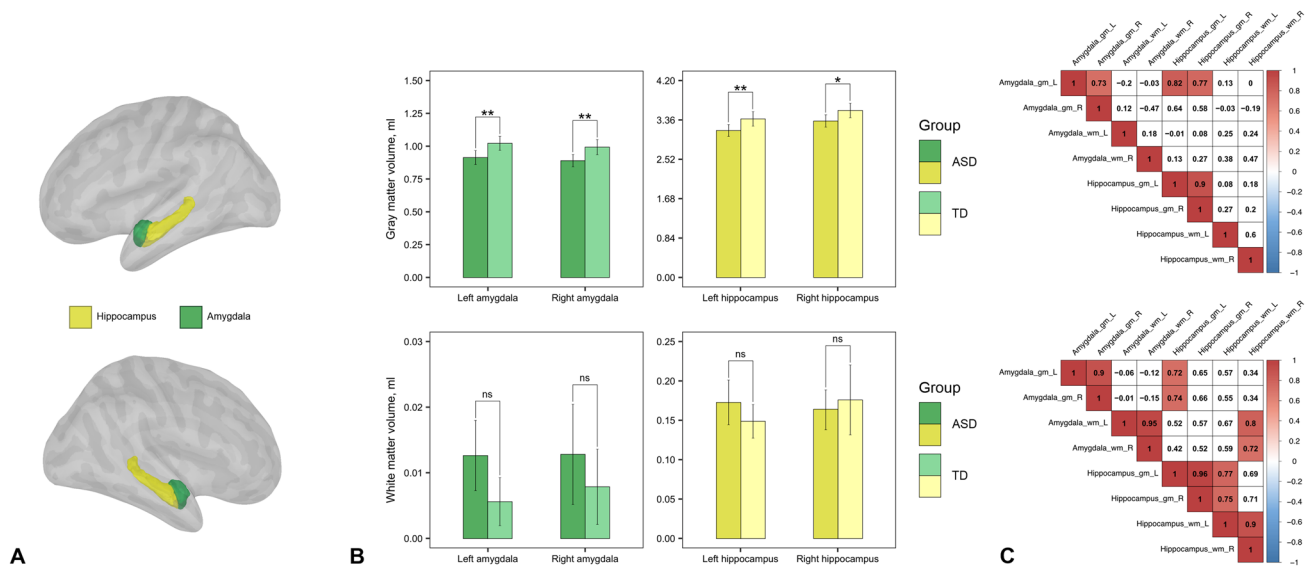

Fig. 1 The comparison of brain structures in children with and without ASD: **A** a graphical illustration of brain regions investigated in the study; **B** between-group differences in grey/white matter volume of amygdala and hippocampus (the significance is labelled with $*p < 0.05$, $**p < 0.01$, *ns* non-significant). Lighter green/yellow colours correspond to the TD group, darker green/yellow colours correspond to the ASD group; **C** Pearson correlations between all brain

structures (upper matrix corresponds to the ASD group, lower matrix corresponds to the TD group). The scale refers to the correlation coefficient. Correlations that were not significant at $p = 0.001$ (corresponding to a Bonferroni correction for 36 statistical tests) are shown on a white background. *L*—left hemisphere; *R*—right hemisphere; *gm*—grey matter; *wm*—white matter

in both groups of children. For hippocampus, there was no difference in white matter volume in children with and without ASD, but there was significant difference in grey matter volume between hemispheres in both groups (p values are significant at the $\alpha = 0.025$ level): ASD, $\beta = 0.21$, $SE = 0.02$, $t = 8.57$, $p < 0.001$; TD, $\beta = 0.18$, $SE = 0.02$, $t = 7.48$, $p < 0.001$. The results indicated that grey matter volume was larger in the right hippocampus in both groups of children (see Supplementary file 2, Tables 5–8).

The relationships between grey matter volume of brain structures and behavioural measures in children with ASD

To analyse how pathological reduction in grey matter volume of amygdala and hippocampus in children with ASD is related to clinical and behavioural measures, we fitted models with grey matter volume as a dependent variable and the individual characteristics of children (age, non-verbal IQ, language score, severity of autistic symptoms) as predictors. For amygdala, we found a significant relationship between grey matter volume and both language score and ADOS severity score: lower volume in both hemispheres was associated with lower language abilities and more severe autistic traits. For the left hippocampus, a lower grey matter volume was related to worse language skills (Table 2; see also Supplementary file 2, Tables 9, 10).

Discussion

In the present study, we investigated a grey/white matter volume of amygdala and hippocampus in children with ASD in comparison to age- and sex-matched TD controls. Additionally, we assessed the relationships between the volume of brain structures and behavioural characteristics of children with ASD, such as non-verbal IQ, language skills, and the severity of autistic symptoms. Overall, the results revealed a reduction of grey matter volume in both amygdala and hippocampus in the ASD group and also a significant association between abnormalities in grey matter volume and the severity of autistic symptoms/language skills in children with ASD.

Between-group comparisons showed that children with ASD have a bilateral decrease in grey matter volume of amygdala and hippocampus in comparison to TD controls, but no difference was found in white matter volume of these brain structures. Our results are in line with some of the previous findings showed that school-aged children with ASD had a reduced total brain volume (Baribeau and Anagnostou 2013; Courchesne et al. 2011; Libero et al. 2014) and, specifically, a reduced volume of brain regions related to psychopathology of ASD (Aylward et al. 1999; Eilam-Stock et al. 2016). In contrast to this evidence, most of the studies reported an increased brain volume in ASD; however, the vast majority of this research addressed toddlers and

Table 2 The relationships between grey matter volume of brain structures and behavioural measures in children with ASD (summary of models results)

Predictors	Left hemisphere						Right hemisphere					
	Amygdala			Hippocampus			Amygdala			Hippocampus		
	β	<i>t</i>	<i>p</i>	β	<i>t</i>	<i>p</i>	β	<i>t</i>	<i>p</i>	β	<i>t</i>	<i>p</i>
Age	– 0.02	– 1.35	0.178	– 0.08	– 1.73	0.084	– 0.02	– 1.23	0.217	– 0.04	– 0.88	0.379
Non-verbal IQ	– 0.00	– 1.81	0.071	– 0.01	– 1.34	0.138	– 0.00	– 0.29	0.768	– 0.01	– 1.99	0.047
ADOS	– 0.07	– 3.24	0.001*	– 0.14	– 2.03	0.043	– 0.05	– 2.31	0.021*	– 0.15	– 2.20	0.028
Mean language score	0.31	3.15	0.002*	0.71	2.38	0.017*	0.31	3.16	0.002*	0.59	1.98	0.047
AQ_social ^a	0.00	0.74	0.458	0.02	1.10	0.273	0.01	1.21	0.227	0.01	0.82	0.412
AQ_communication	0.01	1.32	0.185	0.01	0.61	0.543	– 0.00	– 0.32	0.748	0.02	0.80	0.424

Bonferroni correction was applied. Predictors significant at $\alpha=0.05$ significance level are highlighted in bold. Predictors that retained their significance following the Bonferroni correction (significant at the $\alpha=0.025$ level) are also labelled with *

We included in the model only the scales that assessed the ‘core symptoms’ of ASD (AQ_social and AQ_communication)

preschoolers with ASD, whereas studies in school-aged children with ASD are limited. Our findings confirmed the hypothesis that children’s age may account for inconsistencies in the results of brain volume in ASD and showed that brain volume can be reduced in older children compared to very young individuals with ASD (Baribeau and Anagnostou 2013). It is important to note, however, that the white matter volume of amygdala and hippocampus did not differ between children with and without ASD.

Although we found a difference in grey matter volumes of both amygdala and hippocampus between ASD and TD groups of children, there was no between-group difference in the pattern of asymmetry in these brain structures. Our results are in line with the comprehensive study of Richards et al. (2020) which showed that school-aged children with ASD were not differed from age-matched TD controls in the asymmetry of total volumes of amygdala and hippocampus. We contributed to these findings highlighting that not only the asymmetry of total volumes of amygdala and hippocampus but also the asymmetry in grey and white matter volumes of these brain structures separately did not differ between groups of children.

Given the known involvement of amygdala and hippocampus in the social communication and language functions, we assessed whether the pathological reduction in grey matter volume of these brain structures observed in the ASD group were associated with behavioural measures of these children. For amygdala, the results indicated that more reduced volume in both hemispheres was related to more impaired language skills and more severe autistic symptoms, which is in line with the previous findings (e.g. Nacewicz et al. 2006). For the hippocampus, we found a significant relationship between volume and language skills only in the left hemisphere, indicating that the lower volume was related to more severe language impairment. This can be explained by the fact that specifically the left hippocampus

is connected to the language cortical network and associated with verbal memory (Ezzati et al. 2016). Importantly, the reduction of grey matter volume in both brain structures was not associated with children’s non-verbal IQ. It means that although non-verbal IQ can be related to language abilities and social functioning in ASD (see Arutiunian et al. 2022; Hirose et al. 2020), the neuropathology of different behavioural measures is distinct in this population. In addition, it has been demonstrated that amygdala and hippocampus are involved in core functions in the “social brain” and, subsequently, are more related to language and communication functions rather than non-verbal intelligence (Banker et al. 2021; Goodman et al. 2014). It is also important to note that the volume of brain structures was associated with the severity of autistic symptoms measured with ADOS but not AQ. One of the explanations of this discrepancy can be the fact that ADOS is a direct measure of child behaviour, whereas AQ is a parent report.

We acknowledge some limitations of our study. First, we argued that the volume of brain structures in school-aged children with ASD is reduced in comparison to increased volume in younger ASD participants. However, since the present study is not longitudinal, this statement is hypothetical. To test the possible developmental changes in volumes of amygdala and hippocampus, it is necessary to apply a longitudinal design and obtain the MRI images in preschool and school-aged periods. Second, to generalise the findings to the whole ASD population, it is necessary to include a larger sample of participants in the future research.

Conclusion

The present study focused on the grey/white matter volume of amygdala and hippocampus in a group of less-studied primary-school-aged children with ASD. The results showed a

reduction of grey matter volume in both brain structures and, importantly, revealed the association between this reduction and the severity of autistic symptoms and language skills but not with non-verbal cognition in children with ASD. This highlighted the specific contribution of amygdala and hippocampus to social/communication skills of children with ASD and their involvement in core functions in the “social brain”.

Supplementary Information The online version contains supplementary material available at <https://doi.org/10.1007/s00429-023-02660-9>.

Acknowledgements We thank Roman Cheremin for providing access to the resources of the Center for Speech Pathology and Neurorehabilitation, Moscow, Russia. We also thank Olga Buivolova and Natalia Deeva for their assistance with participant recruitment in the MRI part of the study. Special thanks go to all children who participated in the study.

Author contributions VA: conceptualization, methodology, investigation, data curation, formal analysis, writing—original draft, writing—review and editing, project administration; ED: investigation; DP: investigation; AS: investigation; ST: investigation; UM: investigation; KD: investigation; OD: writing—review and editing, resources. All authors read and approved the final manuscript.

Funding This work is an output of a research project implemented as a part of the Basic Research Program at the National Research University Higher School of Economics (HSE University).

Data availability The datasets generated and analysed during the current study are not publicly available as it is human data but are available from the corresponding author on reasonable request.

Declarations

Conflict of interest The authors declare that the study was conducted in the absence of any commercial or financial relationships that could be construed as a potential conflict of interest.

Ethical approval The approval for this study was obtained from the HSE University Committee on Interuniversity Surveys and the Ethical Assessment of Empirical Research (for the TD group) and the local ethics committee of the Moscow State University of Psychology and Education (for the ASD group). The study was conducted in accordance with the Declaration of Helsinki.

Consent to participate A parent of each child signed a written consent form.

References

- American Psychiatric Association (2013) Diagnostic and statistical manual of mental disorders: DSM-5, 5th edn. American Psychiatric Publication, Washington/London
- Arutiunian V, Lopukhina A, Minnigulova A, Shlyakhova A, Davydova E, Pereverzeva D, Sorokin A, Tyushkevich S, Mamokhina U, Danilina K, Dragoy O (2022) Language abilities of Russian primary-school-aged children with autism spectrum disorder: evidence from comprehensive assessment. *J Autism Dev Disord* 52(2):584–599. <https://doi.org/10.1007/s10803-021-04967-0>
- Auyeung B, Baron-Cohen S, Wheelwright S, Allison C (2008) The autism spectrum quotient: Children’s version (AQ-Child). *J Autism Dev Disord* 38(7):1230–1240. <https://doi.org/10.1007/s10803-007-0504-z>
- Aylward EH, Minshew NJ, Goldstein G, Honeycutt NA, Augustine AM, Yates KO, Barta PE, Pearlson GD (1999) MRI volumes of amygdala and hippocampus in non-mentally retarded autistic adolescents and adults. *Neurology* 53(9):2145–2150. <https://doi.org/10.1212/WNL.53.9.2145>
- Bachevalier J, Loveland KA (2006) The orbitofrontal-amygdala circuit and self-regulation of social-emotional behavior in autism. *Neurosci Biobehav Rev* 30(1):97–117. <https://doi.org/10.1016/j.neubiorev.2005.07.002>
- Banker SM, Gu X, Schiller D, Foss-Feig JH (2021) Hippocampal contributions to social and cognitive deficits in autism spectrum disorder. *Trends Neurosci* 44(10):793–807. <https://doi.org/10.1016/j.tins.2021.08.005>
- Baribeau DA, Anagnostou E (2013) A comparison of neuroimaging findings in childhood onset schizophrenia and autism spectrum disorder: a review of the literature. *Front Psychol* 4:175. <https://doi.org/10.3389/fpsyg.2013.00175>
- Bates D, Mächler M, Bolker BM, Walker SC (2015) Fitting linear mixed-effects models using lme4. *J Stat Softw* 67:1–48. <https://doi.org/10.18637/jss.v067.i01>
- Courchesne E, Campbell K, Solso S (2011) Brain growth across the life span in autism: age-specific changes in anatomical pathology. *Brain Res* 1380:138–145. <https://doi.org/10.1016/j.brainres.2010.09.101>
- DeLong GR (1992) Autism, amnesia, hippocampus, and learning. *Neurosci Biobehav Rev* 16(1):63–70. [https://doi.org/10.1016/S0149-7634\(05\)80052-1](https://doi.org/10.1016/S0149-7634(05)80052-1)
- Ecker C (2017) The neuroanatomy of autism spectrum disorder: an overview of structural neuroimaging findings and their translatability to the clinical settings. *Autism* 21(1):18–28. <https://doi.org/10.1177/1362361315627136>
- Eilam-Stock T, Wu T, Spagna A, Egan LJ, Fan J (2016) Neuroanatomical alterations in high-functioning adults with autism spectrum disorder. *Front Neurosci* 10:237. <https://doi.org/10.3389/fnins.2016.00237>
- Ezzati A, Katz MJ, Zammit AR, Lipton ML, Zimmerman ME, Sliwinski MJ, Lipton RB (2016) Differential association of left and right hippocampus volumes with verbal episodic and spatial memory in older adults. *Neuropsychologia* 93(Part B):380–385. <https://doi.org/10.1016/j.neuropsychologia.2016.08.016>
- Goodman J, Marsh R, Peterson BS, Packard MG (2014) Annual research review: the neurobehavioral development of multiple memory systems—implications for childhood and adolescent psychiatric disorders. *J Child Psychol Psychiatry* 55(6):582–610. <https://doi.org/10.1111/jcpp.12169>
- Haar S, Berman S, Behrmann M, Dinstein I (2016) Anatomical Abnormalities in Autism? *Cereb Cortex* 26(4):1440–1452. <https://doi.org/10.1093/cercor/bhu242>
- Hirosawa T, Kontani K, Fukai M, Kameya M, Soma D, Hino S, Kitamura T, Hasegawa C, An K, Takahashi T, Yoshimura Y, Kikuchi M (2020) Different associations between intelligence and social cognition in children with and without autism spectrum disorders. *PLoS One* 15(8):e0235380. <https://doi.org/10.1371/journal.pone.0235380>
- Kaufman AS, Kaufman NL (2004) Kaufman assessment battery for children, 2nd edn. American Guidance Service, New York
- Libero LE, DeRamus TP, Deshpande HD, Kana RK (2014) Surface-based morphometry of the cortical architecture of autism spectrum disorders: volume, thickness, area, and gyrification.

- Neuropsychologia 62:1–10. <https://doi.org/10.1016/j.neuropsychologia.2014.07.001>
- Lord C, Rutter M, DiLavore PC, Risi S, Gotham K, Bishop SL (2012) Autism diagnostic observation schedule, 2nd edn. Western Psychological Services, New York
- Monterrey JC, Philips J, Cleveland S, Tanaka S, Barnes P, Hallmayer JF, Hardan AY (2017) Incidental brain MRI findings in an autism twin study. *Autism Res* 10(1):113–120. <https://doi.org/10.1002/aur.1720>
- Murphy CM, Deeley Q, Daly EM, Ecker C, O'Brien FM, Hallahan B, Loth E, Toal F, Reed S, Hales S, Robertson DM, Craig MC, Mullins D, Barker GJ, Lavender T, Johnston P, Murphy KC, Murphy DG (2012) Anatomy and aging of the amygdala and hippocampus in autism spectrum disorder: an in vivo magnetic resonance imaging study of Asperger Syndrome. *Autism Res* 5(1):3–12. <https://doi.org/10.1002/aur.227>
- Nacewicz BM, Dalton KM, Johnstone T, Long MT, McAuliff EM, Oakes TR, Alexander AL, Davidson RJ (2006) Amygdala volume and nonverbal social impairment in adolescent and adult males with autism. *Arch Gen Psychiatry* 63(12):1417–1428. <https://doi.org/10.1001/archpsyc.63.12.1417>
- R Core Team (2019) R: a language and environment for statistical computing. R Foundation for Statistical Computing, Vienna. <https://www.R-project.org/>. Accessed 23 Mar 2023
- Raven J (2000) The Raven's progressive matrices: change and stability over culture and time. *Cogn Psychol* 41(1):1–48. <https://doi.org/10.1006/cogp.1999.0735>
- Richards R, Greimel E, Kliemann D, Koerte IK, Schulte-Körne G, Reuter M, Wachinger C (2020) Increased hippocampal shape asymmetry and volumetric ventricular asymmetry in autism spectrum disorder. *NeuroImage Clin* 26:102207. <https://doi.org/10.1016/j.nicl.2020.102207>
- Wechsler D (1991) The wechsler intelligence scale for children, 3rd edn. The Psychological Corporation, New York
- Wei T, Simko V (2021) R package 'corrplot': Visualization of a Correlation Matrix
- Wickham H (2016) ggplot 2: elegant graphics for data analysis. Springer, New York
- Xu Q, Zuo C, Liao S, Long Y, Wang Y (2020) Abnormal development pattern of the amygdala and hippocampus from childhood to adulthood with autism. *J Clin Neurosci* 78:327–332. <https://doi.org/10.1016/j.jocn.2020.03.049>

Publisher's Note Springer Nature remains neutral with regard to jurisdictional claims in published maps and institutional affiliations.

Springer Nature or its licensor (e.g. a society or other partner) holds exclusive rights to this article under a publishing agreement with the author(s) or other rightsholder(s); author self-archiving of the accepted manuscript version of this article is solely governed by the terms of such publishing agreement and applicable law.