KNEE ARTHROPLASTY



Bone marrow edema of the knee: a narrative review

Eleonora Villari¹ · Vitoantonio Digennaro¹ · Alessandro Panciera¹ · Riccardo Ferri¹ · Lorenzo Benvenuti¹ · Faldini Cesare¹

Received: 31 December 2023 / Accepted: 14 April 2024 / Published online: 20 April 2024 © The Author(s) 2024

Abstract

Bone marrow edema (BME) is a frequent MRI finding in patients with knee pain. According to the etiology, BME of the knee can be classified into three main categories: ischemic, mechanic, and reactive. The diagnosis may be difficult, because of the specificity of symptoms and the poor radiographic findings. MRI is the gold standard, showing an area of altered signal of the bone with an high signal intensity on fat-suppressed, T2 weighted images, usually in combination with an intermediate or low signal intensity on T1 weighted images. Bone marrow edema tends to be self-limiting and, in most cases, resolves without any consequences in a varying amount of time. However, since it may evolve to complete joint destruction, early diagnosis and correct treatment are crucial to prevent the articular degeneration. Conservative therapy is the first step, with no weight-bearing for 3 to 6 weeks on the affected side, in combination with the administration of anti-inflammatory drugs or painkillers to manage symptoms. In non-responding forms and more advanced stages, minimally invasive preservative surgery can provide significant results, with subchondroplasty and core decompression being the two main procedures available. Knee arthroplasty, both total (TKA) or unicompartmental (UKA), is the only effective option when the degradation of cartilage is diffuse and in patients with subchondral bone collapse.

Keywords Bone marrow edema \cdot Knee review \cdot Core decompression – subchondroplasty \cdot Total knee arthroplasty – unicompartmental knee arthroplasty

Introduction

Bone marrow edema (BME) is frequently found in individuals with knee pain [1] with a prevalence of 17% in young adults [2]. It can be identified on the MRI as an area

 Eleonora Villari eleonora.villari@ior.it
 Vitoantonio Digennaro vitoantonio.digennaro@ior.it
 Alessandro Panciera alessandro.panciera@ior.it
 Riccardo Ferri riccardo.ferri@ior.it
 Lorenzo Benvenuti lorenzo.benvenuti@ior.it
 Faldini Cesare cesare.faldini@ior.it
 1 st Orthonaedic and Traumatologic Clinic, IRCCS

¹ 1st Orthopaedic and Traumatologic Clinic, IRCCS Istituto Ortopedico Rizzoli, Via G.B. Pupilli 1, Bologna 40136, Italy of altered signal of the bone with a high signal intensity on fat-suppressed, T2 weighted images, usually in combination with an intermediate or low signal intensity on T1 weighted images [3]. Typically, BME is a non-specific MRI finding that can be the result of a variety of different mechanisms and can be found in several clinical diseases with different histological features [4]. The main symptom of BME in the knee joint is pain, due to the increasing intraosseous pressure, which is exacerbated by weight loading and during the night [3]. Bone marrow edema lesions (BML) tend to be self-limiting and, in most cases, resolve without any consequence in a varying amount of time [1]. On the other hand, BML in OA patients has been associated with the development of cartilage damage, a worsening of joint derangement, and, in the worst scenarios, the need for joint replacement [5]. This narrative review aims to examine etiology, diagnosis, and current treatment options for BME with a focus on knee pathology.

Etiology

According to the etiology, BME of the knee can be classified into three categories (Table 1).

Ischemic BME

Ischemic bone marrow edema results from a reduction of perfusion [6].

Osteonecrosis In osteonecrosis of the knee, it is possible to distinguish between three different forms: spontaneous (SPONK), secondary (SONK), and post-arthroscopic (PAONK) [7]. Spontaneous osteonecrosis (SPONK) is the consequence of subchondral insufficiency fracture [7]. Usually regards patients older than 55 years, predominantly females, without particular risk factors [7]. Clinically the onset is characterized by acute knee pain in the anteromedial compartment, exacerbated by movement and worst at night, and typically coexists with meniscal tears [7]. The initial stage is reversible, however, when cartilage degeneration progresses, osteoarthritis may develop [8]. Some authors believe that SPONK represents a BMES secondary to a subchondral insufficiency fracture rather than a true osteonecrosis [9]. Secondary osteonecrosis (SONK) affects younger patients, from 20 to 55 years, with typical risk factors such as alcohol abuse, obesity, and corticosteroid use or specific clinical conditions like sickle cell disease, myeloproliferative disorders, and Gaucher's disease [10]. Postarthroscopic osteonecrosis (PAONK) is the least common and may occur in older patients following arthroscopic surgery, especially meniscectomy and chondroplasty [7]. It is a rare condition, with an incidence of 0.2-1.5% considering knees underwent arthroscopic surgery [11].

Bone marrow edema syndrome (BMES) BMES is a transient condition with a bone marrow edema pattern, mainly characterized by its self-limited nature which generally affects middle-aged males [12]. It is defined by typical BME features at MRI along with clinical symptoms like pain, decreased joint motion, and increased interstitial fluid without a clear cause and no obvious signs of osteonecrosis, trauma, or infection [13].

Osteochondritis dissecans (OCD) OCD is a focal idiopathic alteration of subchondral bone, that primarily affects adolescent patients [14]. The osteochondral fragment is unstable and it is at risk of detachment with subsequent progression to osteoarthritis [14]. In 80% of cases, the main symptom is pain during weight bearing [15]. Transient quadriceps blocks may cause the knee to buckle in patients with an unstable or loose fragment [15].

Complex regional pain syndrome (CRPS) Also known as algodystrophy or Morbus-Sudek syndrome, is a disorder that might occur after an unidentified trauma or injury [6]. Symptoms are persistent burning pain, trophic disruptions, and sensory changes [6]. In contrast to BMES, approximately one-third of patients with CRPS evolve to chronicity [16].

Mechanical BME

Mechanical BME is the most frequent since it is mainly related to trauma [6]. In these cases, it is generally referred to as "*bone bruise*" [17]. Both acute trauma and chronic repeated stresses may lead to a breakdown of the marrow trabeculae, resulting in interstitial fluid leakage and hemorrhage to marrow spaces [5].

Bone contusion (bone bruise) It is a trabecular microfracture resulting from an impaction, distraction, or direct trauma [17]. The most frequent patterns that may result in BME are those triggered by acute anterior cruciate ligament

BME of the		
	1. Ischemic	Osteonecrosis
		 Spontaneous (SPONK)
		 Secondary (SONK)
		Post-arthroscopic (PAONK)
		Bone marrow edema syndrome (BMES)
		Osteochondritis dissecans (OCD)
		Complex regional pain syndrome (CRPS)
	2. Mechanical	Bone contusion (bone bruise)
		Stress-related BME
		Stress fractures
		 Fatigue fractures
		 Insufficiency fractures
	3. Reactive	Gonarthritis
		Osteoarthritis
		Postoperative BME
		Tumor-related BME

 Table 1 Causes of BME of th

 knee

(ACL) rupture, transitory lateral patellar dislocation, and varus and valgus injuries [17] (Fig. 1).

Stress-related BME Is due to an overload of subchondral bone, generally related to malalignment or mechanical stress [6]. In those patients, BML can be found in the overloaded compartment, with the medial femoral condyle being the most affected [6].

Stress fracture Stress fractures include fatigue and insufficiency fractures [18]. Repetitive overload of normal bone structures can result in a fatigue fracture, which typically regards runners and other athletes [18]. Instead, insufficiency fractures are the result of normal or traumatic loading on abnormal bone: they are generally spontaneous, without any trauma or overload, and develop in a pathologic bone tissue such as osteoporotic bone in elderly populations [18].

Reactive BME

Reactive bone edema is a concomitant condition associated with an underlying disease [19]. It is brought on by an inflammatory response to a contiguous process, such as intra-articular infection, osteomyelitis, inflammatory arthritis, tumors, or previous surgeries [19].

Gonarthritis A wide variety of arthritis conditions can be accompanied by bone marrow edema, for example, reactive arthritis, bacterial arthritis, and osteomyelitis [6]. In those cases, patients often present systemic symptoms like fevers

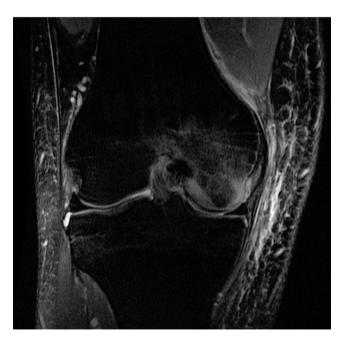

Fig. 1 Post-traumatic BME of the medial femoral condyle

or sepsis, limited range of motion of the knee, and difficulty ambulating [19].

Osteoarthritis Bone marrow edema is a common finding in knee osteoarthritis; in the final stages, osteoarthritis tends to show joint effusion, subchondral edema, geodes, and reactive synovitis [20]. Bone marrow lesions in knee osteoarthritis can change in size quickly and are associated with the progression of articular cartilage degradation and pain exacerbation [21]. As demonstrated, patients with osteoarthritis commonly experience a higher level of pain when BME is present [22] and it is also considered a poor predictor of the progression of the disease [23].

Postoperative BME Postoperative BME in the knee joint can be observed after drilling, ligament reconstructions, and surgical procedures involving the osteochondral compartment [6]. BMLs are detectable around and above the treated site and can occur up to six to twelve months following surgery [1]. It is manifested as a persisting or recurrent pain [1] (Fig. 2).

Tumor-related BME Also if tumors around the knee are uncommon, both benign and malignant tumors may be followed by a reactive bone edema [6]. The most commonly occurring are osteosarcoma, chondrosarcoma, and Ewing sarcoma which typically affect children [24]. Considering benign lesions, the main painful bone lesion that can mimic BME is osteoid osteoma, occurring in children and young adults [24].

Diagnosis

Clinical features and physical examination

The first symptom in patients with bone marrow edema is knee pain involving the affected side, which is typically acute, disabling, and exacerbated by weight-bearing [8]. Another common sign is ache while tapping the afflicted area. The majority of patients describe the onset of the pain as spontaneous, however, it could be also associated with a minor trauma [8] while its intensity varies too, shifting from being vague and subtle to developing quickly into a severe discomfort that can led to immobilization [13]. A further aspect of the pain is that it frequently persists during the night. However, sometimes BME can also be found in asymptomatic patients [25]. Clinically, the knee might be swollen and patella ballottement is positive [8]. The joint range of motion (ROM) is mostly preserved [26].

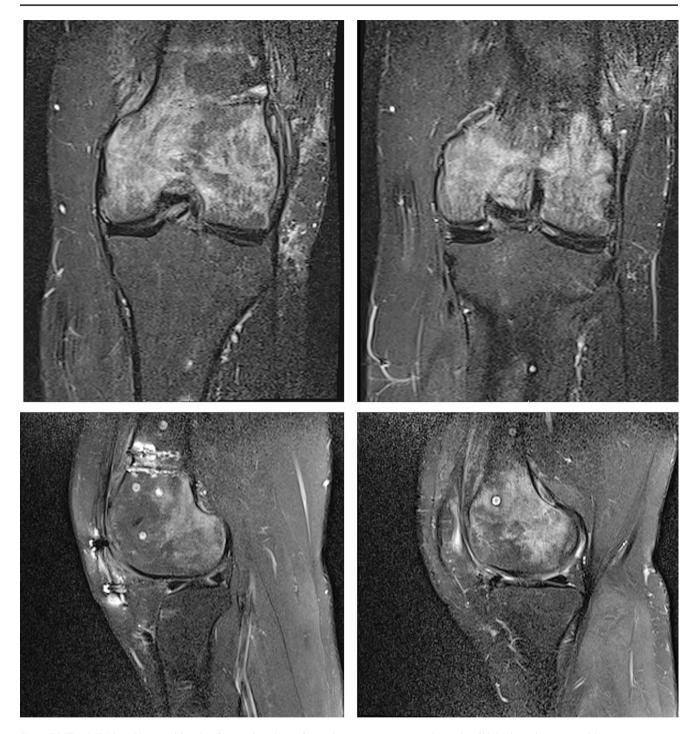

Fig. 2 BME at MRI in a 29 year old male after trocheoplasty, femoral varus osteotomy, and anterior tibial tuberosity transposition

Imaging

The first-level examination is standard radiography in anterior-posterior (AP) and lateral (LL) projections, however, in the early stages of the disease, it is unable to detect structural changes which start to show up about three to six weeks after the symptoms first arises [27]. When visible, BME can be identified as an area of variable focal loss of bone density and blurring of the trabecular structure, with poorly defined cortical borders [5, 28]. The medial femoral condyle is more frequently involved than the lateral, followed by tibia and patella [18]. MRI is the exam of choice for early detection of BME, permitting edema identification as early as 48 h from the onset of symptoms [14]. Fat-saturated sequences, such as PDW FS or STIR, should be included in the sequencing procedure for BME in three different spatial orientations [14].

The pattern of bone marrow edema at MRI is determined by the mechanism of injury: shear forces cause an oblique orientation of the bone bruise concerning the direction of the applied force, impaction trauma results in a diffuse edema, avulsion forces produce a linear bone bruise perpendicular to the axis of stress that may also cause an avulsion fracture if the trauma is sufficiently strong [29]. Recently, Dualenergy CT has proven to be effective for the identification of BME in the knee, both in the acute and chronic settings, and it is particularly useful in patients whose conditions preclude them from being evaluated through MRI [30].

Differential diagnosis

A variety of conditions has to be considered in the differential diagnosis, such as injuries like contusions and fractures, the development of cysts and erosions, and issues related to the bone marrow like hematopoietic changes and infiltrations [1]. When patients present systemic symptoms and an inflammatory arthritis is suspected, an intra-articular aspiration should be performed to sample local fluid to assess the gram stain, crystal presence, and synovial fluid cell count [19].

Treatment

Bone marrow edema of the knee is typically self-limiting and primarily requires pain management [1]. It is generally recommended to avoid weight-bearing for 3 to 6 weeks on the affected side, in combination with the administration of anti-inflammatory drugs or painkillers to manage symptoms [6]. Pharmacological and physical therapy are also included in conservative management [6]. Surgery may be necessary if conservative treatment is unsuccessful [31] (Fig. 3).

Pharmacological treatment

Conservative treatment begins with pain management [6]. Analgesic and NSAIDs are widely used [6]. In particular, acetylsalicylic acid (ASA) can be particularly useful in the early stages of disease if administrated daily, based on its anticoagulant attributes, as well as its ability to protect and positively modulate the vascular endothelium [32].

Patients with BME can benefit from the administration of bisphosphonates and vitamin D supplementation [33]. They work by decreasing osteoclast-mediated bone turnover, helping to prevent subchondral bone collapse [33]. Among the bisphosphonates, Ibandronate (intravenous), Alendronate (oral), Pamidronate (intravenous), Neridronate (intravenous), and Clodronate (intramuscular) have demonstrated effectiveness [33]. Ibandronate showed a significant improvement in pain management as compared to standard therapy of analgesics and reduced weight bearing, if administered intravenously in one to three doses of 3 mg, depending on the severity of pain and treatment response [34]. It is necessary to monitor vitamin D and calcium levels and administer supplementation as needed to lower the risk of hypocalcemia [35]. Alendronate, when administered orally at a dosage of 35 mg twice a week for 16 weeks in association with single a dose of 5 mg of intravenous zoledronic acid, showed early pain relief and reduction of the bone edema, while being well-tolerated [36]. Also Neridronate, intravenously administered in 4 doses of 100 mg, has proven to be effective [37].

Prostacyclins, through arterial and venous vasodilatation, improve microcirculation consequently it can be used not only to reduce BME but also to improve accompanying symptoms [38]. Particularly, the analogous Iloprost has shown to be helpful in the conservative treatment of ischemic and post-traumatic BME [38]. Iloprost shall be administered in intravenous infusion of 20 μ g/ml in 500 ml of sodium chloride solution, given over a period of 6 h for 5 consecutive days [39].

Physical therapy

Extracorporeal shockwave therapy (ESWT) can be used in bone marrow edema lesions to improve pain and function and to accelerate the normalization of the MRI signal [40]. It works by stimulating angiogenesis and osteogenesis through osteoblasts, periosteal cells, and vascular endothelial growth factor. ESWT demonstrated a reduction in pain and an increase in patient reported function. especially at 3 and 6 months follow-up, if provided in two to three sessions at weekly intervals or every three weeks [40].

Hyperbaric oxygen (HBO) is also a safe and non-invasive option [41]. The procedure relies on the exposure to high levels of oxygen which raises hemoglobin saturation and improves oxygen transport to the tissues [42]. HBO showed promising results in pain management and return to movement when administered once a day, 5 days a week for 1 month in association with acetylsalicylic acid and bisphosphonates [41].

Pulsed electromagnetic field (PEMF) may accelerate the healing process [43]. It increases bone mass by promoting osteoblast proliferation and differentiation and has proven to be effective in decreasing knee pain and the necrosis region during the first six months, maintaining 86% of knees from prosthetic surgery at 24-month follow-up [43]. Pulsed electromagnetic field stimulation is usually prescribed 8 h a day for 30 days [44].

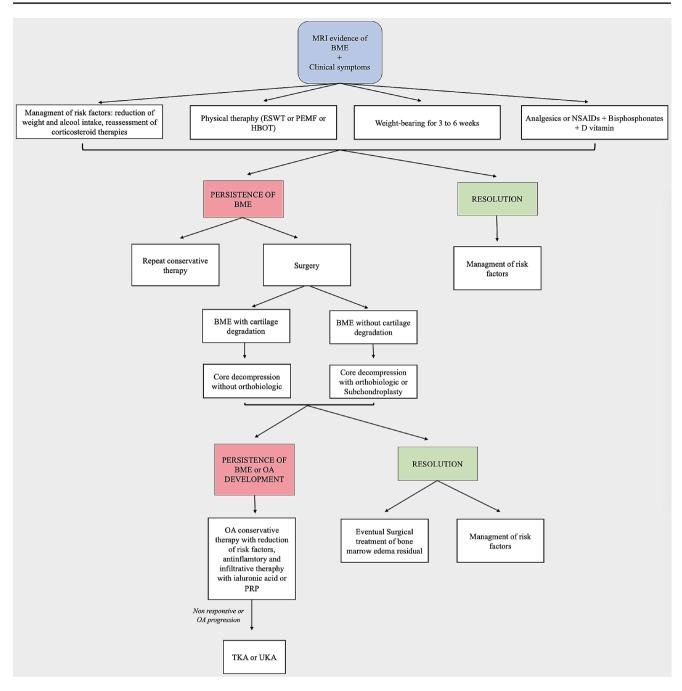

Fig. 3 Therapeutic algorithm of BME of the knee. ESWT: extracorporeal shock waves, PEMF: pulsed electromagnetic field, HBOT: hyperbaric oxygen therapy, NSAIDs: Nonsteroidal anti-inflammatory drug,

Infiltrative therapy

Platelet-rich plasma (PRP) has been used via intra-articular injections in individuals suffering from both osteoarthritis and BME of the knee [45]. A study showed a significant reduction in subchondral edema and the level of inflammatory biomarkers in synovial fluid in symptomatic patients [45].

OA: osteoarthritis, PRP: plated-rich plasma, TKA: total knee arthroplasty, UKA: unicompartmental knee arthroplasty

Mesenchymal stem cells (MSCs), obtained from adult bone marrow (BM-MSC) or adipose tissue (AD-MSC), has been recently included in possible treatment strategies via intra-articular injection [46]. The benefits depend on the MSCs ability to regulate a variety of trophic factors that help prevent oxidative damage, apoptosis, and inflammatory pathways [46].

2311

Surgical treatment of bone marrow edema

When conservative management is unsuccessful, surgery may be required to alleviate discomfort and enhance function [31]. Subchondroplasty and core decompression are the two main procedures available [31].

Core decompression (CD) is performed with a percutaneous distal femoral incision on the affected side through a drilling of the area with a bone marrow lesion [47]. The procedure is reserved for early-stage osteonecrosis BME without joint space destruction and is particularly effective in secondary osteonecrosis [48]. It is based on reducing the intraosseous hypertension, caused by the necrosis process and the influx of inflammatory cells into the damaged areas, under 30mmHg [48], which can result in rapid pain relief [49]. Usually, the bone edema is undetectable at MRI three months after surgery [31]. However the residual cavity creates a weaker area at risk of collapsing and CD, when performed alone, reported a failure rate of up to 77% [50, 51]. For this reason, core decompression has been combined with intraosseous injection of bone graft materials which are stuffed into the cavity to improve the effectiveness [51]. Autologous conditioned plasma (ACP) [47], bone grafting and bone marrow aspirate concentrate [52] and β -tricalcium phosphate [53] are the most used (Fig. 4).

Subchondroplasty (SCP) is a variation of the core decompression, developed in 2007, where the defect is stuffed with an orthobiologic: calcium phosphate (CaP) [54]. It consists of an injection of calcium phosphate (between 5 and 16 mL) through a fenestrated cannula inserted over a guide pin,

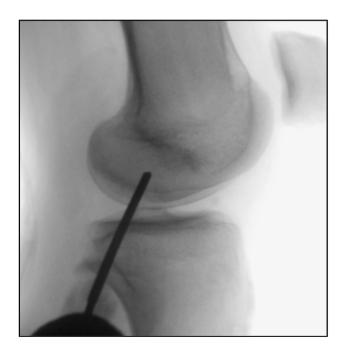

Fig. 4 Core Decompression

previously placed by fluoroscopic guidance during the procedure or tibial navigation guide [54]. The injection is continued until the fluoroscopic image shows a darkened blush [55] (Fig. 5). After that a standard arthroscopy is generally performed to improve the accuracy of the targeted injection site and for the treatment of any concurrent lesion that is discovered, such as debridement chondroplasty, meniscal repair, or meniscectomies, synovectomy, cyst drainage, and removal of loose bodies [54]. SCP is used to treat persistent, non-healing BML [56]. The two primary goals are enhancing the potential for subchondral bone remodeling and restoring the structural integrity of injured subchondral bone [55, 56].

Another variation of core decompression is *percutaneous drilling*, a technique consisting of performing multiple small percutaneous 3 mm drillings on the BML [57]. This technique, as well as core decompression, has proven to be effective in delaying more invasive surgery in patients suffering from secondary osteonecrosis of the knee [58].

Surgical treatment of BME residual

Bone marrow edema may resolve without sequelae, however, in some cases, it can result in cartilage defects that need to be treated to restore articular surface integrity and slow the progression to osteoarthritis [23]. In this setting, regenerative medicine plays a key role [59].

In conditions like OCD, in addition to drilling, arthroscopic fixation of the fragment may be necessary [15]. Moreover, if the fragment is too severely damaged to be repositioned or is detached and not found the defect can be treated with micro-fractures, mosaic osteochondral transplantation, or autologous chondrocyte transplantation [15].

Also, regenerative medicine is gaining importance, especially in young adults. It includes procedures such as *osteochondral autograft Transplant* (OAT), *fresh osteochondral allograft* (FOCA), *autologous chondrocytes implantation* (ACI), and *cell-free scaffolds*, depending on the size of the lesion [60]. Small lesions can be treated with OAT, while larger lesions (> 2 cm²) may require a cell-based or a cellfree osteochondral scaffold [60]. The last two, however, allow reconstruction with suboptimal tissue quality [60]. Considering this, fresh allografts may currently represent the best alternative because it enables the acquisition of an articular surface repair with viable physiologic osteochondral tissue [60].

Realignment could also be taken into consideration for young patients with stress-related BME and mechanical axis malalignment [61]. In fact, BMLs are more frequently found in the medial compartment, especially in patients with varus malalignment and early osteoarthritis, suggesting a malalignment-related overload of the subchondral

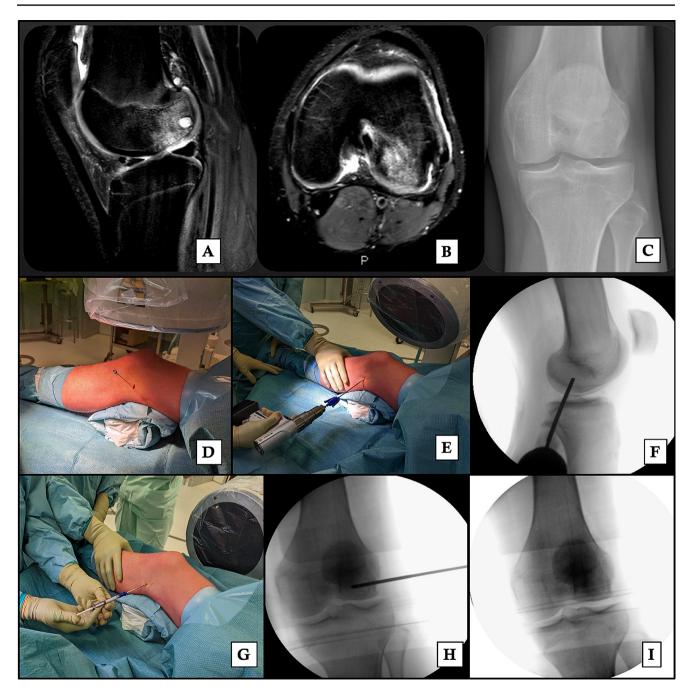

Fig. 5 26 years male with a BME of the lateral femoral condyle at MRI (A, B) and X-Ray (C) undergoing subchondroplasty. The guide pin is placed under fluoroscopic guidance (D), the fenestrated cannula is inserted inside the lesion (E) and then controlled under fluoroscopic

bone [61]. Those patients can benefit from a *high tibial osteotomy* and early lateral closing wedge osteotomy has to be considered in individuals with varus malalignment and bone marrow edema, even with mild medial osteoarthritis, due to the prognostic significance of bone marrow abnormalities in the medial compartment of the knee [62].

Arthroplasty may become necessary when the degradation of cartilage is diffuse and in patients with subchondral

guidance (F). The syringe, pre-filled with calcium phosphate, is placed (G) and controlled under fluoroscopic guidance (H). The calcium phosphate is then injected (I)

bone collapse, both total (TKA) or unicompartmental (UKA), based on the extent and the type of lesion [63]. The aim of the procedure is to restore the joint anatomy to provide a good symptomatic and functional outcome [64]. UKA may represent a solution when only one compartment is involved [65] (Fig. 6). However results are conflicting and indication is still debated: some authors reported good outcomes using UKA, with a 95% survivorship at 15-year

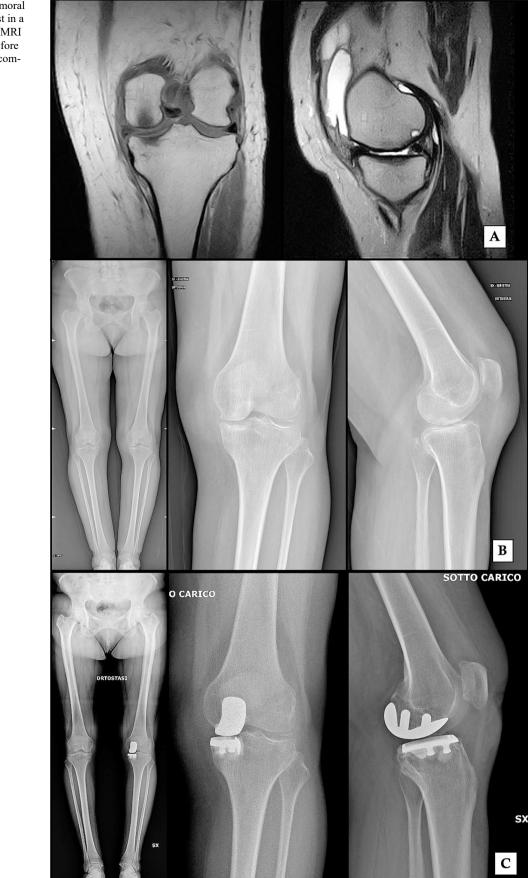

Fig. 6 BME of the medial femoral condyle and subchondral cyst in a 70 year female patient at T2 MRI sequences (A) and X-Ray before (B) and after (C) medial unicompartmental knee arthroplasty follow up [66], and claimed that medial tibial BMLs should not be considered a contraindication for medial UKA [63, 64], showing long-term results of UKA for osteonecrosis comparable to UKA for osteoarthritis [67, 68]. On the other hand, others reported higher levels of pain and less satisfaction in patients affected by BME and undergoing UKA compared to TKA [69]. TKA might be the only effective option for patients who have extensive lesions affecting multiple compartments [63]. Better TKA implant fixation in necrotic knee compartments and the absence of secondary arthritic and potential osteonecrotic transformation of further knee compartments appear to be the main advantages of total knee arthroplasty [70].

Conclusion

Bone marrow edema is a frequent find in painful knee, which might be related or not to underlying diseases. Its non-specific clinical manifestations and the lack of early radiological evidence lead to frequent misdiagnosis. Currently, there is no standard protocol for treating bone marrow edema. However, since it affects young people and may evolve to complete joint destruction, early diagnosis, and correct treatment are crucial to prevent articular degeneration. Conservative therapy is the first step, but in non-responding forms and in more advanced stages, minimally invasive preservative or surgery can provide significant results in symptom relief and function recovery of the patient. Knee arthroplasty, both total (TKA) or unicompartmental (UKA), is the only effective option when the degradation of cartilage is diffuse and in patients with subchondral bone collapse.

Supplementary Information The online version contains supplementary material available at https://doi.org/10.1007/s00402-024-05332-3.

Funding Open access funding provided by Alma Mater Studiorum - Università di Bologna within the CRUI-CARE Agreement.

Declarations

Conflicts of interests The authors declare that they have no conflict of interest

Open Access This article is licensed under a Creative Commons Attribution 4.0 International License, which permits use, sharing, adaptation, distribution and reproduction in any medium or format, as long as you give appropriate credit to the original author(s) and the source, provide a link to the Creative Commons licence, and indicate if changes were made. The images or other third party material in this article are included in the article's Creative Commons licence, unless indicated otherwise in a credit line to the material. If material is not included in the article's Creative Commons licence and your intended use is not permitted by statutory regulation or exceeds the permitted use, you will need to obtain permission directly from the copyright holder. To view a copy of this licence, visit http://creativecommons. org/licenses/by/4.0/.

References

- Kon E, Ronga M, Filardo G et al (2016) Bone marrow lesions and subchondral bone pathology of the knee. Knee Surg Sports Traumatol Arthrosc 24:1797–1814. https://doi.org/10.1007/ s00167-016-4113-2
- Antony B, Venn A, Cicuttini F et al (2016) Correlates of knee bone marrow lesions in younger adults. Arthritis Res Therapy 18:31. https://doi.org/10.1186/s13075-016-0938-9
- Starr AM, Wessely MA, Albastaki U et al (2008) Bone marrow edema: pathophysiology, differential diagnosis, and imaging. Acta Radiol 49:771–786. https://doi.org/10.1080/02841850802161023
- Roemer FW, Frobell R, Hunter DJ et al (2009) MRI-detected subchondral bone marrow signal alterations of the knee joint: terminology, imaging appearance, relevance and radiological differential diagnosis. Osteoarthr Cartil 17:1115–1131. https://doi. org/10.1016/j.joca.2009.03.012
- Manara M, Varenna M (2014) A clinical overview of bone marrow edema. Reumatismo 66:184–196. https://doi.org/10.4081/ reumatismo.2014.790
- Hofmann S, Kramer J, Vakil-Adli A et al (2004) Painful bone marrow edema of the knee: differential diagnosis and therapeutic concepts. Orthop Clin North Am 35:321–333. https://doi. org/10.1016/j.ocl.2004.04.005. ix
- Pearl MC, Mont MA, Scuderi GR (2022) Osteonecrosis of the knee: not all bone edema is the same. Orthop Clin North Am 53:377–392. https://doi.org/10.1016/j.ocl.2022.06.002
- Ecker ML, Lotke PA (1994) Spontaneous osteonecrosis of the knee. J Am Acad Orthop Surg 2:173–178. https://doi. org/10.5435/00124635-199405000-00006
- Karantanas AH, Drakonaki E, Karachalios T et al (2008) Acute non-traumatic marrow edema syndrome in the knee: MRI findings at presentation, correlation with spinal DEXA and outcome. Eur J Radiol 67:22–33. https://doi.org/10.1016/j.ejrad.2008.01.053
- Wilson C, Marappa-Ganeshan R (2023) Secondary osteonecrosis of the knee. In: StatPearls. StatPearls Publishing, Treasure Island (FL)
- Yamaguchi J, Yasuda K, Kondo E et al (2021) Extrusion of the medial meniscus is a potential predisposing factor for postarthroscopy osteonecrosis of the knee. BMC Musculoskelet Disord 22:852. https://doi.org/10.1186/s12891-021-04730-7
- Korompilias AV, Karantanas AH, Lykissas MG, Beris AE (2009) Bone marrow edema syndrome. Skeletal Radiol 38:425–436. https://doi.org/10.1007/s00256-008-0529-1
- Patel S (2014) Primary bone marrow oedema syndromes. Rheumatology 53:785–792. https://doi.org/10.1093/rheumatology/ ket324
- Gorbachova T, Melenevsky Y, Cohen M, Cerniglia BW (2018) Osteochondral lesions of the knee: differentiating the most common entities at MRI. Radiographics 38:1478–1495. https://doi. org/10.1148/rg.2018180044
- Accadbled F, Vial J, Sales de Gauzy J (2018) Osteochondritis dissecans of the knee. Orthop Traumatol Surg Res 104:S97–S105. https://doi.org/10.1016/j.otsr.2017.02.016
- Benchouk S, Buchard P-A, Luthi F (2020) Complex regional pain syndrome and bone marrow oedema syndrome: family ties potentially closer than expected. BMJ Case Rep 13:e234600. https:// doi.org/10.1136/bcr-2020-234600
- 17. Fowkes LA, Toms AP (2010) Bone marrow oedema of the knee. Knee 17:1–6. https://doi.org/10.1016/j.knee.2009.06.002

- Matcuk GR, Mahanty SR, Skalski MR et al (2016) Stress fractures: pathophysiology, clinical presentation, imaging features, and treatment options. Emerg Radiol 23:365–375. https://doi. org/10.1007/s10140-016-1390-5
- Akhavan S, Martinkovich SC, Kasik C, DeMeo PJ (2020) Bone marrow edema, clinical significance, and Treatment options: a review. J Am Acad Orthop Surg 28:e888–e899. https://doi. org/10.5435/JAAOS-D-20-00142
- McQueen FM (2007) A vital clue to deciphering bone pathology: MRI bone oedema in rheumatoid arthritis and osteoarthritis. Ann Rheum Dis 66:1549–1552. https://doi.org/10.1136/ ard.2007.082875
- Xu L, Hayashi D, Roemer FW et al (2012) Magnetic resonance imaging of subchondral bone marrow lesions in association with osteoarthritis. Semin Arthritis Rheum 42:105–118. https://doi. org/10.1016/j.semarthrit.2012.03.009
- Felson DT, Chaisson CE, Hill CL et al (2001) The association of bone marrow lesions with pain in knee osteoarthritis. Ann Intern Med 134:541–549. https://doi. org/10.7326/0003-4819-134-7-200104030-00007
- Felson DT, McLaughlin S, Goggins J et al (2003) Bone marrow edema and its relation to progression of knee osteoarthritis. Ann Intern Med 139:330–336. https://doi. org/10.7326/0003-4819-139-5 part 1-200309020-00008
- Baumbach SF, Pfahler V, Bechtold-Dalla Pozza S et al (2020) How we manage bone marrow Edema-An Interdisciplinary Approach. J Clin Med 9:551. https://doi.org/10.3390/jcm9020551
- Hofmann S (2005) The painful bone marrow edema syndrome of the hip joint. Wien Klin Wochenschr 117:111–120. https://doi. org/10.1007/s00508-005-0322-2
- Serrano DV, Saseendar S, Shanmugasundaram S et al (2022) Spontaneous osteonecrosis of the knee: state of the art. J Clin Med 11:6943. https://doi.org/10.3390/jcm11236943
- Schapira D (1992) Transient osteoporosis of the hip. Semin Arthritis Rheum 22:98–105. https://doi. org/10.1016/0049-0172(92)90003-V
- Ochi J, Nozaki T, Nimura A et al (2022) Subchondral insufficiency fracture of the knee: review of current concepts and radiological differential diagnoses. Jpn J Radiol 40:443–457. https://doi.org/10.1007/s11604-021-01224-3
- O'Hare A, Shortt C, Napier N, Eustace SJ (2006) Bone marrow edema: patterns and clinical implications. Semin Musculoskelet Radiol 10:249–257. https://doi.org/10.1055/s-2007-971996
- Foti G, Mantovani W, Faccioli N et al (2021) Identification of bone marrow edema of the knee: diagnostic accuracy of dualenergy CT in comparison with MRI. Radiol Med 126:405–413. https://doi.org/10.1007/s11547-020-01267-y
- Papadopoulos EC, Papagelopoulos PJ, Kaseta M et al (2003) Bone marrow edema syndrome of the knee: a case report and review of the literature. Knee 10:295–302. https://doi.org/10.1016/ s0968-0160(02)00105-9
- 32. Albers A, Carli A, Routy B et al (2015) Treatment with acetylsalicylic acid prevents short to mid-term radiographic progression of nontraumatic osteonecrosis of the femoral head: a pilot study. Can J Surg 58:198–205. https://doi.org/10.1503/cjs.016814
- Ringe et al (2005) Effective and rapid treatment of painful localized transient osteoporosis (bone marrow edema) with intravenous ibandronate. https://doi.org/10.1007/s00198-005-2001-6
- Kuchler et al (2020) Pain control with ibandronate for bone marrow oedema of the knee. https://doi.org/10.4414/smw.2020.20384
- Mirghasemi SA, Trepman E, Sadeghi MS et al (2016) Bone marrow Edema Syndrome in the Foot and Ankle. Foot Ankle Int 37:1364–1373. https://doi.org/10.1177/1071100716664783
- 36. Agarwala S, Sharoff L, Jagani N (2020) Effect of Zoledronic Acid and Alendronate on Bone Edema and Pain in spontaneous osteonecrosis of the knee: a New Paradigm in the Medical

Management. Rev Bras Ortop (Sao Paulo) 55:543–550. https:// doi.org/10.1016/j.rboe.2017.12.008

- D'Alessandro R, Falsetti P, Conticini E et al (2022) Efficacy of intravenous neridronate in transient osteoporosis of the hip. Clin Exp Rheumatol 40:1681–1685. https://doi.org/10.55563/ clinexprheumatol/vzknda
- Meizer R, Radda C, Stolz G et al (2005) MRI-controlled analysis of 104 patients with painful bone marrow edema in different joint localizations treated with the prostacyclin analogue iloprost. Wien Klin Wochenschr 117:278–286. https://doi.org/10.1007/ s00508-005-0326-y
- Tosun HB, Uludağ A, Demir S et al Effectiveness of Iloprost in the treatment of bone marrow Edema. Cureus 12:e10547. https:// doi.org/10.7759/cureus.10547
- Häußer J, Wieber J, Catalá-Lehnen P (2021) The use of extracorporeal shock wave therapy for the treatment of bone marrow oedema - a systematic review and meta-analysis. J Orthop Surg Res 16:369. https://doi.org/10.1186/s13018-021-02484-5
- Ozturan B, Akyuerek M (2023) Effectiveness of hyperbaric oxygen therapy in bone marrow edemas of the knee: a retrospective study. Med (Baltim) 102:e33498. https://doi.org/10.1097/ MD.000000000033498
- 42. Ververidis AN, Paraskevopoulos K, Keskinis A et al (2020) Bone marrow edema syndrome/transient osteoporosis of the hip joint and management with the utilization of hyperbaric oxygen therapy. J Orthop 22:29–32. https://doi.org/10.1016/j.jor.2020.03.062
- 43. Marcheggiani Muccioli GM, Grassi A, Setti S et al (2013) Conservative treatment of spontaneous osteonecrosis of the knee in the early stage: pulsed electromagnetic fields therapy. Eur J Radiol 82:530–537. https://doi.org/10.1016/j.ejrad.2012.11.011
- Martinelli N, Bianchi A, Sartorelli E et al (2015) Treatment of bone marrow edema of the talus with pulsed electromagnetic fields: outcomes in six patients. J Am Podiatr Med Assoc 105:27– 32. https://doi.org/10.7547/8750-7315-105.1.27
- 45. Lin W, Xie L, Zhou L et al (2023) Effects of platelet-rich plasma on subchondral bone marrow edema and biomarkers in synovial fluid of knee osteoarthritis. Knee 42:161–169. https://doi. org/10.1016/j.knee.2023.03.002
- Pasculli RM, Kenyon CD, Berrigan WA et al (2022) Mesenchymal stem cells for subchondral bone marrow lesions: from bench to bedside. Bone Rep 17:101630. https://doi.org/10.1016/j. bonr.2022.101630
- 47. Ivković A, Glavčić M, Vuletić F, Janković S (2023) Core decompression combined with Intraosseous Autologous conditioned plasma injections decreases Pain and improves function in patients with symptomatic knee bone marrow lesions. Biomedicines 11:1799. https://doi.org/10.3390/biomedicines11071799
- Jacobs MA, Loeb PE, Hungerford DS (1989) Core decompression of the distal femur for avascular necrosis of the knee. J Bone Joint Surg Br 71:583–587. https://doi. org/10.1302/0301-620X.71B4.2768301
- Nazal MR, Parsa A, Martin SD (2019) Mid-term outcomes of arthroscopic-assisted core decompression of Precollapse osteonecrosis of femoral head—minimum of 5 year follow-up. BMC Musculoskelet Disord 20:448. https://doi.org/10.1186/ s12891-019-2853-0
- Yoon TR, Song EK, Rowe SM, Park CH (2001) Failure after core decompression in osteonecrosis of the femoral head. Int Orthop 24:316–318. https://doi.org/10.1007/s002640000186
- 51. Lyu J, Ma T, Huang X et al (2023) Core decompression with β-tri-calcium phosphate grafts in combination with platelet-rich plasma for the treatment of avascular necrosis of femoral head. BMC Musculoskelet Disord 24:40. https://doi.org/10.1186/ s12891-022-06120-z
- 52. Andelman SM, Mandelbaum BR, Fitzsimmons KP, Pace JL (2020) Retroarticular Core Decompression with Biologic Augmentation

for Juvenile Osteochondritis dissecans of the knee. Arthrosc Tech 9:e1003–e1009. https://doi.org/10.1016/j.eats.2020.03.020

- 53. Wang G, Xin H, Tian G et al (2021) Core decompression combined with implantation of β-tricalcium phosphate modified by a BMSC affinity cyclic peptide for the treatment of early osteonecrosis of the femoral head. Am J Transl Res 13:967–978
- Pelucacci LM, LaPorta GA (2018) Subchondroplasty: treatment of bone marrow lesions in the Lower Extremity. Clin Podiatr Med Surg 35:367–371. https://doi.org/10.1016/j.cpm.2018.06.001
- 55. Pasqualotto S, Sgroi AV, Causero A et al (2019) Subchondroplasty in the treatment of bone marrow lesions of the knee: preliminary experience on First 15 patients. Joints 7:174–181. https://doi.org/ 10.1055/s-0041-1730984
- Cohen SB, Sharkey PF (2016) Subchondroplasty for treating bone marrow lesions. J Knee Surg 29:555–563. https://doi.org/10 .1055/s-0035-1568988
- Marulanda G, Seyler TM, Sheikh NH, Mont MA (2006) Percutaneous drilling for the treatment of secondary osteonecrosis of the knee. J Bone Joint Surg Br 88:740–746. https://doi. org/10.1302/0301-620X.88B6.17459
- Mont MA, Tomek IM, Hungerford DS (1997) Core decompression for avascular necrosis of the distal femur: long term followup. Clin Orthop Relat Res 124–130
- Zellner J, Grechenig S, Pfeifer CG et al (2017) Clinical and radiological regeneration of large and deep Osteochondral defects of the knee by bone augmentation combined with matrix-guided autologous chondrocyte transplantation. Am J Sports Med 45:3069–3080. https://doi.org/10.1177/0363546517717679
- 60. Filardo G, Andriolo L, Soler F et al (2019) Treatment of unstable knee osteochondritis dissecans in the young adult: results and limitations of surgical strategies-the advantages of allografts to address an osteochondral challenge. Knee Surg Sports Traumatol Arthrosc 27:1726–1738. https://doi.org/10.1007/ s00167-018-5316-5
- Saltzman BM, Riboh JC (2018) Subchondral bone and the Osteochondral Unit: Basic Science and Clinical implications in Sports Medicine. Sports Health 10:412–418. https://doi. org/10.1177/1941738118782453
- 62. Kröner AH, Berger CE, Kluger R et al (2007) Influence of high tibial osteotomy on bone marrow edema in the knee. Clin

Orthop Relat Res 454:155–162. https://doi.org/10.1097/01. blo.0000238806.87411.33

- Karim AR, Cherian JJ, Jauregui JJ et al (2015) Osteonecrosis of the knee: review. Ann Transl Med 3:6. https://doi.org/10.3978/j. issn.2305-5839.2014.11.13
- 64. Jacobs CA, Berend KR, Lombardi AV, Christensen CP (2016) The location and severity of preoperative subchondral bone marrow lesions were not Associated with Inferior postoperative outcomes after medial unicompartmental knee arthroplasty or total knee arthroplasty. J Arthroplasty 31:2476–2480. https://doi. org/10.1016/j.arth.2016.05.009
- Zmerly H, Moscato M, Akkawi I et al (2022) Treatment options for secondary osteonecrosis of the knee. Orthop Rev (Pavia) 14:33639. https://doi.org/10.52965/001c.33639
- Ollivier M, Jacquet C, Lucet A et al (2019) Long-term results of medial unicompartmental knee arthroplasty for knee avascular necrosis. J Arthroplasty 34:465–468. https://doi.org/10.1016/j. arth.2018.11.010
- Servien E, Verdonk PCM, Lustig S et al (2008) Medial unicompartimental knee arthroplasty for osteonecrosis or osteoarthritis. Knee Surg Sports Traumatol Arthrosc 16:1038–1042. https://doi. org/10.1007/s00167-008-0617-8
- Zhang Q, Guo W, Liu Z et al (2015) Minimally invasive unicompartmental knee arthroplasty in treatment of osteonecrosis versus osteoarthritis: a matched-pair comparison. Acta Orthop Belg 81:333–339
- 69. Jacobs CA, Christensen CP, Karthikeyan T (2016) Subchondral bone marrow Edema had Greater Effect on Postoperative Pain after Medial Unicompartmental knee Arthroplasty Than total knee arthroplasty. J Arthroplasty 31:491–494. https://doi. org/10.1016/j.arth.2015.09.023
- Radke S, Wollmerstedt N, Bischoff A, Eulert J (2005) Knee arthroplasty for spontaneous osteonecrosis of the knee: unicompartimental vs bicompartimental knee arthroplasty. Knee Surg Sports Traumatol Arthrosc 13:158–162. https://doi.org/10.1007/ s00167-004-0551-3

Publisher's Note Springer Nature remains neutral with regard to jurisdictional claims in published maps and institutional affiliations.