SHORT REPORT



Ethmoidal silent sinus syndrome after nasal swab test

Suheyla Pollyana Pereira Ribeiro¹ · Rafael Maffei Loureiro¹ · Julio Miranda Gil² · Daniel Lorena Dutra³ · Regina Lucia Elia Gomes¹ · Mauro Miguel Daniel¹

Received: 30 September 2021 / Accepted: 6 November 2021 / Published online: 13 November 2021 © The Author(s), under exclusive licence to Springer-Verlag GmbH Germany, part of Springer Nature 2021

Abstract

This study reported the case of a healthy male in his 40s who presented with a 3-month history of frontal headache and post-nasal drip, which did not improve with oral antibiotics. One month prior to the onset of the symptoms, he underwent a nasopharyngeal swab testing for SARS-CoV-2 (which yielded a negative result) for a history of malaise and cough. The patient claimed that the swab insertion into the nasal cavity was particularly painful on the left side. Sinus computed tomography (CT) scan showed deformity of the left middle nasal turbinate with occlusion of the osteomeatal complex, resulting in ethmoid silent sinus syndrome. This study makes a significant contribution to the literature because nasopharyngeal, midturbinate and anterior nasal swabs have been recommended as initial diagnostic specimen collection methods by the US Centers for Disease Control and Prevention (CDC) for the coronavirus disease 2019. These methods require introducing an instrument into the nasal cavity, potentially leading to adverse effects due to the delicate and complex nasal anatomy. However, complications related to swab testing for respiratory pathogens have not yet been fully discussed in the literature.

Keywords Silent sinus syndrome · COVID-19 · Coronavirus · Nasopharyngeal swab

Introduction

The coronavirus disease 2019 (COVID-19) pandemic, caused by the severe acute respiratory syndrome coronavirus 2 (SARS-CoV-2) infection, has rapidly spread worldwide since December 2019. Anterior nasal, midturbinate, and nasopharyngeal swabs have been recommended as initial diagnostic specimen collection methods by the US Centers for Disease Control and Prevention (CDC) [1]. These methods require introducing an instrument into the nasal cavity, potentially leading to adverse effects due to the delicate and complex nasal anatomy. However, complications related to swab testing for respiratory pathogens have not yet been

Suheyla Pollyana Pereira Ribeiro suheylapollyana@gmail.com

- ¹ Department of Radiology, Hospital Israelita Albert Einstein, Av Albert Einstein 627/701, Sao Paulo 05652-900, Brazil
- ² Department of Otorhinolaryngology, Hospital Israelita Albert Einstein, Sao Paulo, Brazil
- ³ Division of Otorhinolaryngology, Hospital das Clínicas, Faculdade de Medicina da Universidade de São Paulo, Sao Paulo, Brazil

fully discussed in the literature [2]. To our knowledge, this was the first case of iatrogenic ethmoidal silent sinus syndrome after nasopharyngeal swab testing for SARS-CoV-2.

Report of a case

A healthy male in his 40s presented with a 3-month history of frontal headache and post-nasal drip, which did not improve with oral antibiotics. One month prior to the onset of the symptoms, he underwent a nasopharyngeal swab testing for SARS-CoV-2 (which yielded a negative result) for a history of malaise and cough. The patient claimed that the swab insertion into the nasal cavity was particularly painful on the left side. He denied any history of facial trauma, nasal surgery, or chronic sinusitis, and his medical history was unremarkable.

Sinus computed tomography (CT) scan showed a lateral deviation of the left middle nasal turbinate. It abutted the nasal cavity's lateral wall and uncinate process, resulting in the occlusion of the osteomeatal complex (Fig. 1 A and B). CT also showed opacification and reduced volume of the left anterior ethmoidal cells (including the ethmoidal bulla)

Fig. 1 CT findings. Coronal (A) CT image shows a lateral deviation of the left middle nasal turbinate (arrowhead), with consequent enlargement of the common nasal meatus (asterisk) and occlusion of the osteomeatal complex. Axial (B) CT image shows opacification and reduced volume of the left anterior ethmoidal cells (long arrow). A mild medial displacement with bowing of the left lamina papyracea is also observed (short arrow). Coronal (C) and axial (D) CT images of 2 years before show that these findings were absent

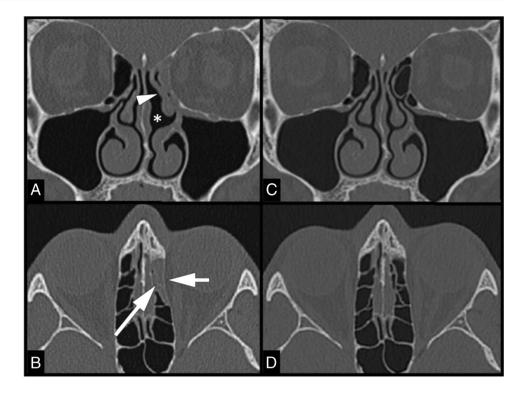

with mild medial displacement and bowing of the left lamina papyracea. These findings were absent in a prior sinus CT scan performed 2 years earlier (Fig. 1 C and D) for acute sinusitis. The patient was diagnosed with ethmoid silent sinus syndrome. He was admitted to the hospital for endoscopic surgical repair. Intraoperative endoscopy revealed that the left middle turbinate was laterally deviated, with an umbilication-like deformity in its middle third. The findings were consistent with a fracture, and it was likely related to the nasopharyngeal swab testing performed 1 month before the onset of symptoms (Fig. 2). The patient underwent an uneventful partial resection of the left middle turbinate. He successfully recovered, and no residual symptoms were noted.

Discussion

Silent sinus syndrome was first reported as an imploding antrum by Montgomery in 1964 [3]. He described a case of enophthalmos caused by a mucocele in the maxillary sinus. Soparkar et al. termed this entity "silent sinus syndrome" in 1994 [4]. The terms imploding antrum, maxillary atelectasis, and, more classically, silent sinus syndrome have been used to describe the presentation of spontaneous enophthalmos and hypoglobus associated with an ipsilateral contracted maxillary sinus. Silent sinus syndrome classically refers to maxillary sinus atelectasis due to negative pressure resulting from chronic obstruction of the sinus drainage. This leads

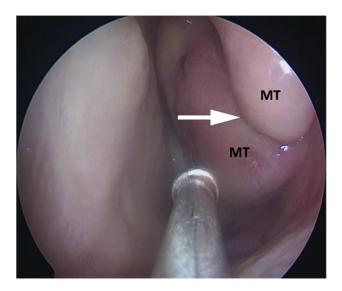

Fig. 2 Endoscopic findings. An intraoperative photograph of the left nasal cavity showed a lateral deviation of the middle turbinate (MT) with a cleft-like deformity (arrow), consistent with fracture

to orbital floor depression, enophthalmos, hypoglobus, enlargement of the middle nasal meatus, and facial asymmetry [5]. Evolution time of silent sinus syndrome is variable; in a review of 84 patients, the duration of symptoms prior to presentation ranged from 1 to 24 months, with a mean of 6.5 months [6]. Silent sinus syndrome is typically an idiopathic condition, but it results from trauma to the ostiomeatal complex in a few cases [7], such as in the case reported by Levine et al. [8], in which it occurred after endoscopic sinus surgery.

Ethmoidal sinus involvement in silent sinus syndrome is rare in the literature [9]. Our case was more occasional because it had a traumatic origin and was related to nasopharyngeal swab testing for SARS-CoV-2 detection. Recent retrospectives reviews assessed the complications related to swab testing during the COVID-19 pandemic. Fabbris et al. [2] found a low number of complications (0.16%), and Koskinen et al. [10] reported an even lower rate (0.001%). Most were related to epistaxis (in some cases severe, requiring surgical procedures and blood transfusion) or broken swab impacted in the nasal cavity [2, 10]. Other complications of nasal swabs have been described, such as nasal septum abscess, cerebrospinal fluid leak, and cribriform lamina fracture [2, 11, 12]. The nasopharyngeal swab test is more prone to complications since it requires a considerably deeper swab insertion into the patient's nostrils, passing throughout the nasal cavity and reaching the posterior wall of the nasopharynx. While the insertion depth is 8-10 cm in the nasopharyngeal test (in adults) [13], the insertion depth is about 1.5 cm and 2 cm in the anterior nasal test and midturbinate test, respectively [2]. Moreover, nasopharyngeal swab testing is the most commonly performed among these methods, probably resulting in more complications [13]. Therefore, to our knowledge, our case represented the first report of iatrogenic ethmoid silent sinus syndrome related to a turbinate fracture caused by a nasopharyngeal swab for SARS-CoV-2.

Acknowledgements We thank the patient for granting permission to publish this information.

Funding The authors did not receive support from any organization for the submitted work.

Data availability The data that support the findings of this study are available from the corresponding author, upon reasonable request.

Code availability No software or custom code was used in this article.

Declarations

Conflict of interest The authors have no conflicts of interest to declare that are relevant to the content of this article.

Ethical approval The work was approved by the research ethics committee of Hospital Israelita Albert Einstein.

Informed consent The study participant provided informed consent about participation and publication. The document on the authors' contribution was attached separately. We have read and understood your journal's policies, and we believe that neither the manuscript nor the study violates any of these.

References

- Centers for Disease Control and Prevention (2021) Interim guidelines for collecting, handling, and testing clinical specimens for COVID-19. https://www.cdc.gov/coronavirus/2019-ncov/lab/ guidelines-clinical-specimens.html. Accessed 30 Oct 2021
- Fabbris C, Cestaro W, Menegaldo A, Spinato G, Frezza D, Vijendren A, Borsetto D, Boscolo-Rizzo P (2021) Is oro/nasopharyngeal swab for SARS-CoV-2 detection a safe procedure? Complications observed among a case series of 4876 consecutive swabs. Am J Otolaryngol 42:102758. https://doi.org/10.1016/j.amjoto. 2020.102758
- Montgomery WW (1964) Mucocele of the maxillary sinus causing enophthalmos. Eye Ear Nose Throat Mon 43:41–42
- Soparkar CN, Patrinely JR, Cuaycong MJ et al (1994) The silent sinus syndrome: a cause of spontaneous enophthalmos. Ophthalmology 101:772–778. https://doi.org/10.1016/s0161-6420(94) 31267-x
- Illner A, Davidson HC, Harnsberger HR, Hoffman J (2002) The silent sinus syndrome: clinical and radiographic findings. AJR Am J Roentgenol 178:503–506. https://doi.org/10.2214/ajr.178.2. 1780503
- Numa WA, Desai U, Gold DR, Heher KL, Annino DJ (2005) Silent sinus syndrome: a case presentation and comprehensive review of all 84 reported cases. Ann Otol Rhinol Laryngol 114:688–694. https://doi.org/10.1177/000348940511400906
- Février E, Vandersteen C, Castillo L, Savoldelli C (2017) Silent sinus syndrome: a traumatic case. J Stomatol Oral Maxillofac Surg 118:187–190. https://doi.org/10.1016/j.jormas.2017.04.004
- Levine SB, Mitra S (2000) Maxillary sinus involution after endoscopic sinus surgery in a child: a case report. Am J Rhinol 14:7– 11. https://doi.org/10.2500/105065800781602966
- McArdle B, Perry C (2010) Ethmoid silent sinus syndrome causing inward displacement of the orbit: case report. J Laryngol Otol 124:206–208. https://doi.org/10.1017/S0022215109990521
- Koskinen A, Tolvi M, Jauhiainen M, Kekäläinen E, Laulajainen-Hongisto A, Lamminmäki S (2021) Complications of COVID-19 nasopharyngeal swab test. JAMA Otolaryngol Head Neck Surg 147:672–674. https://doi.org/10.1001/jamaoto.2021.0715
- Sullivan CB, Schwalje AT, Jensen M, Li L, Dlouhy BJ, Greenlee JD, Walsh JE (2020) Cerebrospinal fluid leak after nasal swab testing for coronavirus disease 2019. JAMA Otolaryngol Head Neck Surg 146:1179–1181. https://doi.org/10.1001/jamaoto.2020.3579
- Knížek Z, Michálek R, Vodička J, Zdobinská P (2021) Cribriform plate injury after nasal swab testing for COVID-19. JAMA Otolaryngol Head Neck Surg 147:915–917. https://doi.org/10.1001/ jamaoto.2021.2216
- Pondaven-Letourmy S, Alvin F, Boumghit Y, Simon F (2020) How to perform a nasopharyngeal swab in adults and children in the COVID-19 era. Eur Ann Otorhinolaryngol Head Neck Dis 137:325–327. https://doi.org/10.1016/j.anorl.2020.06.001

Publisher's note Springer Nature remains neutral with regard to jurisdictional claims in published maps and institutional affiliations.