Article is available online at http://www.webio.hu/por/2007/13/1/0015

ARTICLE

Clinicopathological Significance and Linkage of the Distribution of HIF-1α and GLUT-1 in Human Primary Colorectal Cancer

Andrzej WINCEWICZ, Mariola SULKOWSKA, Mariusz KODA, Stanislaw SULKOWSKI

Departments of Clinical and General Pathomorphology, Medical University of Bialystok, Bialystok, Poland

HIF-1 α induces GLUT-1 expression, and their presence has been evaluated in colorectal cancer. However, the expressions of GLUT-1 and HIF-1 α have not been investigated together with reference to clinicopathological characteristics in human colorectal cancer. The aim of our study was to compare the expression of HIF-1 α and GLUT-1 with various clinicopathological features of colorectal cancer. The presence of HIF-1 α and GLUT-1 was visualized immunohistochemically in 123 primary tumors. Membranous localization of GLUT-1 was found in multifocally necrotizing cancer samples, while pure cytoplasmic perinuclear, mostly supranuclear GLUT-1 accumulation was characteristic of cancer fields with lack of necrosis. HIF-1 α was located in the cytoplasm and occasionally in the nuclei of cancer cells. Immunoreactivity to GLUT-1 was significantly higher in node-positive cancers compared with nodenegative ones (p=0.04), confirming our earlier results obtained on a larger number of patients. Non-muci-

Key words: HIF-1a, GLUT-1, colorectal cancer, cell survival

Introduction

HIF-1 (hypoxia-inducible factor 1) functions as a heterodimeric transcription factor consisting of constantly expressed HIF-1 β and hypoxia-induced HIF-1 α .¹ HIF-1 upregulates HIF-1-dependent genes like GLUT-1 which encodes a membrane glucose transporter protein.² The dependence of GLUT-1 on HIF-1 α has been demonstrated on cell lines. Expression of GLUT-1 was decreased in hypoxic culture of hepatocytes which were devoid of HIF-1 α ,

Received: Oct 11, 2006; accepted: Jan 10, 2007

nous adenocarcinomas expressed GLUT-1 and HIF- 1α with significantly greater frequency than mucinous adenocarcinomas (p=0.002, p=0.0002, respectively). GLUT-1 and HIF-1 α expression did not differ in relation to tumor stage, location, or patients' age or gender. In contrast to that of GLUT-1, expression of HIF-1 α correlated with grade (p=0.00003) without difference with regard to pN status. HIF-1a expression correlated with GLUT-1 expression in the whole patient population, as well as in all clinicopathological groups except for the pT1+pT2 group. Although the coexpression of cytoplasmic HIF-1 α and GLUT-1 does not directly prove the dependence between HIF-1 as a nuclear transcriptional factor and GLUT-1 as its downstream protein, it is evidence of their simultaneous upregulation. The extranuclear accumulation of HIF-1 α and GLUT-1 requires further studies to explain its significance in colorectal cancer. (Pathology Oncology Research Vol 13, No 1, 15 - 20)

whereas GLUT-1 was upregulated in cells that contained HIF-1 α .³ HIF-1 α -negative pancreatic tumors failed to express GLUT-1.⁴ HIF-1 α -deficient tumor cells, also lacking GLUT-1 expression, were less resistant to hypoglycemia and redox injury and less malignant than tumors with presence of both genes.⁵

HIF-1 α and GLUT are predictors of poor prognosis in malignancies.^{6,7} The reports on the impact of HIF-1 α on prognosis are diverse and sometimes lead to opposing conclusions in colorectal cancer. Combined analysis of HIF-1 α and HIF-2 α found them of prognostic significance together; however, HIF-1 α alone failed to be a predictive factor in colorectal cancer.⁸ Furthermore, a poor prognosis and aggressive course of the disease were associated with overexpression of GLUT-1 in colorectal cancer.⁹⁻¹¹

Correspondence: Prof. Stanislaw SULKOWSKI MD, PhD, Department of Pathomorphology, Medical University of Bialystok, Waszyngtona St 13, 15-269 Bialystok, tel.: +48-85-748 59 45, fax: +48-85-748 59 44, e-mail: sulek@zeus.amb.edu.pl

HIF-1a regulation of GLUT-1 expression was confirmed by a correlation between HIF-1a and GLUT-1 near sites of necrosis in human breast cancer.⁶ In human bladder cancer tissue expressions of HIF-1a and GLUT-1 were also associated with each other, and in separate analysis with unfavorable outcome of patients.¹² They were also evaluated in colorectal cancer but without finding an association with clinicopathological characteristics of the tumors.¹³ This is why we decided to determine expression of GLUT-1 and HIF-1 α in primary tumors of this neoplasm and their association with clinicopathological features. We also aimed to evaluate correlations between GLUT-1 and HIF-1 α in all patients, as well as in groups of different clinicopathological characteristics. To the best of our knowledge, our present report is the first to indicate a strong relationship between GLUT-1 and HIF-1a with regard to various clinical and pathological features of human primary colorectal cancer.

Methods

Our study included tissue samples of surgically removed colorectal cancers from 123 patients. No individuals underwent any radiotherapy or chemotherapy before tumor resection. These human studies were conducted in respect to the ethical standards laid down in the 1975 Declaration of Helsinki and its revision in 1983 and 2000, with the approval of the ethics committee of the Medical University of Bialystok. All subjects gave their informed consent before inclusion in the study. The biopsy material was fixed in 10% buffered formaldehyde solution for 48 hours and then embedded in paraffin blocks at 56°C according to standard procedures. Two independent pathologists produced diagnoses on the basis of 5-ìm-thick hematoxylin and eosin-stained specimens, and determined conventional histopathologic parameters of colorectal cancers, including AJCC/UICC TNM stage, tumor type and grade of differentiation (G). Due to the relatively low number of pT1 tumors, pT1 and pT2 neoplasms were combined into one group that corresponded to stage A of the Dukes' system. pT3 and pT4 tumors comprised a separate group which corresponded to stage B and C of Dukes' classification. This division was justified by the expected dramatically different prognosis of patients with stage A in comparison to those with stage B and C cancers. The tumors were divided in two histopathological groups: non-mucinous adenocarcinomas and mucinous adenocarcinomas; in the latter, the mucin-secreting component made up more than 50% of all microscopically examined cancer fields of each tumor.

Prior to immunohistochemical staining, tissue sections were incubated with blocking serum for one hour. HIF- 1α and GLUT-1 proteins were detected with rabbit poly-

clonal antibodies against HIF-1 α (sc-10790, Santa Cruz Biotechnology, Inc., Santa Cruz, CA; 1:150) and GLUT-1 (A3536, Dako, Glostrup, Denmark; 1:250), respectively. Specimens were incubated with the primary antibody overnight at 4°C. Then, reactions for GLUT-1 were developed using the LSAB method with 5 minutes of exposure to DAB (diaminobenzidine), while for HIF-1 α detection, the EnVision method was used with 7 minutes of exposure to DAB. Sections were then counterstained with hematoxylin. Negative controls were prepared with the omission of the primary antibodies, while specimens of breast cancer stained for GLUT-1 or HIF-1 α served as positive controls.

Scoring and statistical analysis

The results were analyzed with Spearman's rank correlation and Pearson's and Mantel-Haenszel's Chi-square tests. Statistical results with p<0.05 were assumed to be significant. We applied a 3-grade scoring system for Spearman's rank correlation as follows: 0 if there were less than 10% immunoreactive cancer cells, 1 if there were 10-50% immunoreactive cancer cells, and 2 if more than 50% of malignant cells were immunoreactive. We used a 2-grade scale for Pearson's and Mantel-Haenszel's Chi-square tests, assigning 0 for less 10% and 1 for more than 10% immunoreactive cells in each tumor. The immunohistochemical stainings for GLUT-1 and HIF-1a were assessed by two pathologists in 10 high-power fields of each tumor with light microscopy, and the mean rate of positive tumor cells was calculated. Besides Pearson's test we performed Mantel-Haenszel's Chi-square test because it is considered more reliable when small numbers of cases are statistically analyzed; however, the results of the two statistical evaluations were very similar, therefore, we present only p values from Pearson's Chi-square test.

Results

HIF-1 α and GLUT-1 were visualized in cancer cells by immunohistochemistry. Both HIF-1 α and GLUT-1 expressions were generally increased in the vicinity of necrotic foci (*Fig. 1a,c*). Other cells failed to stain for these factors, except for a variable positivity found in dysplastic intestinal epithelium and strong immunoreactivity exclusively to GLUT-1 in red blood cells.

Characteristics of HIF-1a immunoreactivity and associations with clinicopathological variables

The staining for HIF-1 α was localized mainly in the cytoplasm of cancer cells in a granular and diffuse pattern. Sometimes the protein accumulated at the nuclear mem-

brane but only occasionally and discretely appeared in the nuclei of colorectal cancer cells. Comparison between G2 and G3 cancers (p=0.00003) resulted in a significantly higher rate of HIF-1 α immunoreactivity in moderately differentiated tumors (G2) (*Table 1, Fig. 1a,b*). Non-mucinous adenocarcinomas expressed HIF-1 α with a greater frequency than mucinous adenocarcinomas (p=0.0002). There were no significant differences in the expression of HIF-1 α according to the depth of invasion (pT), nodal involvement (pN), patients' age, gender and tumor location (*Table 1*).

Characteristics of GLUT-1 immunoreactivity and associations with clinicopathological variables

In most of the cases the pattern of immunoreactivity to GLUT-1 was mixed. Namely, it was finely granular in the cytoplasm and formed an intense contour of the cell membrane (approximately 50% of positive specimens). The closer to necrosis the more frequent and intense membranous staining was for GLUT-1. With the increasing distance cancer clusters were characterized by more frequent cytoplasmic localization of GLUT-1. Multifocal necrosis

was a common finding in cancer fields, in which exclusively membranous immunoreactive cells outnumbered the cell population with microgranular or diffuse cytoplasmic GLUT-1 staining pattern (about 21% of positive cancer samples) (*Fig. 1c*). Among cases with pure cytoplasmic expression of GLUT-1 (29% of all positive cancers), there were also examples of perinuclear staining (about 12% of all positive cases), which was finely granular or coarse-grained and mostly supranuclear, while rarely an infranuclear pattern of GLUT-1 immunostaining also occurred (*Fig. 1d*).

Significant difference in the expression of GLUT-1 was revealed between node-positive and node-negative primary tumors: a higher rate of GLUT-1 immunoreactive cells was found in cancers that gave metastases to lymph nodes (p=0.04). Non-mucinous adenocarcinomas expressed GLUT-1 in significantly greater numbers than mucinous adenocarcinomas (p=0.002). We did not find any statistically significant difference in GLUT-1 expression between moderately (G2) and poorly differentiated (G3) tumors, pT1+pT2 and pT3+pT4 cancers or according to patients' gender or age, or location of the primary neoplasm (*Table 1*).

Groups of patients			GLUT-1			HIF-1a		
n=123	ullenii5	п	negative n (%)	positive n (%)	р	negative n (%)	positive n (%)	р
N	pN (-)	59	26 (44.1)	33 (55.9)	0.04195	5 (8.5)	54 (91.5)	0.09902
	pN (+)	64	17 (26.6)	47 (73.4)		12 (18.8)	52 (81.3)	
Т	pT1+2	11	6 (54.5)	5 (45.5)	0.15340	0 (0.0)	11 (100)	0.16395
	pT3+4	112	37 (33.0)	75 (67.0)		17 (15.2)	95 (84.8)	
G	G2	88	27 (30.7)	61 (69.3)	0.11467	5 (5.7)	83 (94.3)	0.00003
	G3	35	16 (45.7)	19 (54.3)		12 (34.3)	23 (65.7)	
HP type	ad	107	32 (29.9)	75 (70.1)	0.00237	10 (9.3)	97 (90.7)	0.0002
	ad-muc	16	11 (68.8)	5 (31.3)		7 (43.8)	9 (56.3)	
Sex	male	65	24 (36.9)	41 (63.1)	0.62874	10 (15.4)	55 (84.6)	0.59481
	female	58	19 (32.8)	39 (67.2)		7 (12.1)	51 (87.9)	
Age	≤60	40	12 (30)	28 (70.0)	0.42328	9 (22.5)	31 (77.5)	0.05285
	>60	83	31 (37.3)	52 (62.7)		8 (9.6)	75 (90.4)	
Location	rectum	53	16 (30.2)	37 (69.8)	0.33430	7 (13.2)	46 (86.8)	0.86377
	colon	70	27 (38.6)	43 (61.4)		10 (14.3)	60 (85.7)	

Table 1. Differences in the expression of HIF-1α and GLUT-1 in relation to clinicopathologic parameters of colorectal cancers and patients (Pearson's test)

HP type: histopathologic type, pT: depth of invasion, N: lymph node involvement, G: grading of cell differentiation, ad: nonmucinous adenocarcinoma, ad-muc: mucinous adenocarcinoma

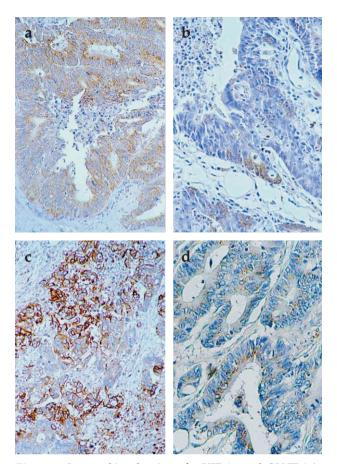

Figure 1. Immunohistochemistry for HIF-1 α and GLUT-1 in human colorectal cancer. (a) Abundant cytoplasmic immunostaining for HIF-1 α in gland-like structures of well-differentiated region of colorectal cancer surrounding necrotic foci (x100). (b) Focal and clumped granular, cytoplasmic positivity for HIF-1 α dispersed in cells of poorly differentiated colorectal cancer sheet in the vicinity of necrosis (x200). (c) Immunoreactivity to GLUT-1 is intensified predominantly in membranes of colorectal cancer cells in the vicinity of necrosis (x100). (d) Supranuclear accumulation of GLUT-1 in colorectal cancer cells forming gland-like structures (no necrosis present) (x200).

Comparison between HIF-1 a and GLUT-1 expressions in groups of clinicopathological variables

The expression of HIF-1 α correlated with that of GLUT-1 in the whole patient population, as well as in all groups of various clinicopathological features with the exception of the pT1+pT2 group including relatively small number of cases, which could affect the statistical analysis (*Table 2*).

Discussion

GLUT-1 was shown to be overexpressed in hypoxic cells and to be one of the HIF-1 α -induced genes.² HIF-1 α stimulated survival of cancer cells and expression of GLUT-1, but reversibly dominant-negative HIF-1 α accelerated apoptosis and severely decreased expression of GLUT-1 in pancreatic cancer cells.⁴ By induction of GLUT-1, HIF-1 α improved glucose consumption that increased in hypoxic cancer cells due to glycolysis. The cells tried to adjust to worse circumstances and overexpressed HIF-1 α and GLUT-1, which were real proteins of rescue from hypoxic injury. In colorectal cancer cells coexpression of GLUT-1 and HIF-1 α was discovered by immunohistochemical analysis of Koukourakis et al¹³ who noticed that GLUT-1 positivity was harbored not only by cancer cells but also by the endothelium. Stromal fibroblasts appeared to express HIF-1 α and GLUT-1 at low levels while they abundantly expressed monocarboxylate transporter (MCT1) and lactate dehydrogenase 1 (LDH1).

In our studies we observed membranous or cytoplasmic, perinuclear, mostly supranuclear finely granular immunoreactivity to GLUT-1. There were lots of cases with a mixture of these types of protein accumulation. Similarly, two different patterns of GLUT-1 staining (supranuclear and membranous) were also reported earlier in studies of benign colon conditions.15 Membranous immunoreactivity of GLUT-1, which Fogt et al associated with colon dysplasia,15 was encountered by us in multifocally necrotizing cancers, in which many cells underwent degenerative changes. GLUT-1 accumulated in the vicinity of necrosis in rectal cancers in other studies.9 We suggest that the hypoxia and disarrangement of cell structure could associate with membranous location of GLUT-1. The pure supranuclear localization, which was suspected to be caused by specific growth factors,15 was generally characteristic for cancers with no visible necrosis of examined fields in our studies. In the light of our results we conclude that necrosis strongly affects the pattern of GLUT-1 appearance in cancer cells. The membranous immunoreactivity is a manifestation of functioning GLUT-1 as a transmembrane glucose transporter which is hyperactivated in endangered cells in a hypoxic and necrotizing environment.

The expression GLUT-1 was not significantly higher in tumors with deeper invasion (pT3+pT4) in comparison with more superficial ones (pT1+pT2). The lack of difference could come from the low number of pT1+pT2 cases, which could affect statistical analysis. According to Ito et al, GLUT-1 was coexpressed with factors of neoplastic invasiveness as matrix metalloproteinase-2 (MMP-2) in cell lines of pancreatic cancer. If GLUT-1 was downregulated, levels of this proteinase were also limited, cellular invasiveness was decreased and the metastatic capacity of the tumor was abolished.¹⁶ On the basis of our findings we did not associate upregulation of GLUT-1 with advancement in mural invasion of colorectal cancer. Sakashita et al found that expression of GLUT-1 showed significant differences in well-differentiated colorectal cancers in comparison with moderately and poorly differentiated ones.¹⁷

Groups	Comparison between GLUT-1 and HIF-1 α						
of patients		n (%)	р	r			
All patients		123 (100.0)	< 0.0001	0.4492			
N	pN (-)	59 (48)	< 0.0001	0.4511			
10	pN (+)	64 (52)	< 0.0001	0.5221			
T	<i>pT1</i> +2	11 (9)	0.272	0.3634			
1	pT3+4	112 (91)	< 0.0001	0.4707			
G	G2	88 (72)	0.001	0.3338			
G	G3	35 (28)	< 0.0001	0.6467			
UD tama	ad	107 (87)	< 0.0001	0.3710			
HP type	ad-muc	16 (13)	0.002	0.7088			
Sex	male	65 (53)	< 0.0001	0.4351			
Sex	female	58 (47)	0.01	0.4381			
4.00	<i>≤ 60</i>	40 (33)	< 0.0001	0.5825			
Age	>60	83 (67)	0.001	0.3719			
Location	rectum	53 (43)	0.015	0.3313			
Locution	colon	70 (57)	< 0.0001	0.5229			

Table 2. Correlation between HIF-1 α and GLUT-1 expression in various groups of different clinicopathological features of colorectal cancer (Spearman's correlation test)

HP type: histopathologic type, pT: depth of invasion, N: lymph node involvement, G: grading of cell differentiation, ad: non-mucinous adenocarcinoma, ad-muc: mucinous adenocarcinoma

Nevertheless, we did not find a significant difference in GLUT-1 expression between G2 and G3 tumors.

In this study we demonstrated that GLUT-1 overexpression was significantly more frequent in cancers with metastases to local lymph nodes, confirming our earlier results obtained from a larger number of patients, in which case the level of significance was greater.¹⁴ Our results are in harmony with the observations of Younes et al who described GLUT-1 as a marker of poor prognosis and lymph node involvement in transitional cell carcinoma of the urinary bladder.¹⁸ Moreover, in our study most node-positive colorectal cancers presented membranous GLUT-1 immunoreactivity (data not shown), which was suggested to predict greater metastasizing potential.¹⁵ Thus, our results showed that increased immunoreactivity for GLUT-1 seems to be a marker of nodal involvement. Association of GLUT-1 expression with carcinomatous involvement of lymph nodes corresponds with the results of Cooper et al, too.⁹ They showed that immunoreactivity of the tumor to GLUT-1 predicted shortened survival of rectal cancer patients in association with a faster appearance of metastases. GLUT-1 expression proved a marker of invasiveness of breast cancer cell lines,¹⁹ and a relationship between metastasis-free survival and lack of GLUT-1 expression was discovered in cervical cancer.²⁰ A question arises as to whether monitoring of GLUT-1 expression can serve as a reliable indicator of disease regression in response to therapy.⁹

HIF-1 α overexpression was reported to associate with lymph node involvement in human breast cancer.²¹ On the other hand, Yoshimura et al⁷ reported that expression of HIF-1 α did not correlate with pT stage, grading of histological differentiation and lymph node status in colorectal cancer, but it is worth mentioning that HIF-2 did. Likewise, in our study HIF-1 α expression failed to have any relation to the advancement of the growth of colorectal cancer at the primary site. However, in the contrast to Yoshimura's findings, we found positive correlation between HIF-1 α expression and grade or different histological types.⁷

Localization of HIF-1a immunoreactivity was various in the different evaluations. It was expected to be inside the nucleus, which would reflect the transcriptional activity of this factor;⁷ however, findings appeared to differ from expectations. Human pancreatic endocrine tumors (PET) showed nuclear staining at a low level of histological differentiation, but significantly more well-differentiated benign tumors exhibited intense cytoplasmic staining for HIF-1 α .²² We also associated cytoplasmic appearance of HIF-1 α with better differentiated neoplasms. Hypoxia was demonstrated to limit maturation of cancer cells.²³ Moreover, human endometrial carcinomas were characterized by nuclear and cytoplasmic expression of HIF-1 α .²⁴ Some explanations for HIF-1 α localization were provided by studies on an orphan nuclear receptor Nur77 that was reported to sustain activation of HIF-1 α and stabilize it in human and murine cancer cell lines. Coexpression of Nur77 and HIF-1 α caused exclusively nuclear localization of the latter.²⁵ It cannot be excluded that loss of Nur77 function might lead to cytoplasmic storage of HIF-1 α , which we observed.

We would suggest that GLUT-1 and HIF-1 α might modulate the progression of colorectal cancer variably. On the basis of our results it is difficult to prove a HIF-1 α -dependent induction of GLUT-1,^{2,4} because HIF-1 α was mostly detected in the cytoplasm and it exerts its transcriptional activity in the nucleus. However, evident positive correlation between HIF-1 α and GLUT-1 expressions indicates a close association between these proteins in human colorectal cancer. This linkage was apparent in the whole patient group regardless of the various clinicopathological features considered. In addition, cytoplasmic coexpression of HIF-1 α and GLUT-1 is evidence for their simultaneous upregulation. Their extranuclear storage calls for further studies to elucidate its significance in colorectal cancer.

References

- Wang GL, Jiang BH, Rue EA, Semenza GL: Hypoxia-inducible factor 1 is a basic-helix-loop-helix-PAS heterodimer regulated by cellular O2 tension. Proc Natl Acad Sci USA 92: 5510-5514, 1995
- Wood SM, Wiesener MS, Yeates KM, Okada N, Pugh CW, Maxwell PH, Ratcliffe PJ: Selection and analysis of a mutant cell line defective in the hypoxia-inducible factor-1 alpha-subunit (HIF-1alpha). Characterization of hif-1alpha-dependent and -independent hypoxia-inducible gene expression. J Biol Chem 273: 8360-8368, 1998
- Allen JW, Johnson RS, Bhatia SN: Hypoxic inhibition of 3methylcholanthrene-induced CYP1A1 expression is independent of HIF-1alpha. Toxicol Lett 155: 151-159, 2005
- 4. Chen J, Zhao S, Nakada K, Kuge Y, Tamaki N, Okada F, Wang J, Shindo M, Higashino F, Takeda K, Asaka M, Katoh H, Sugiyama T, Hosokawa M, Kobayashi M: Dominant-negative hypoxia-inducible factor-1 alpha reduces tumorigenicity of pancreatic cancer cells through the suppression of glucose metabolism. Am J Pathol 162: 1283-1291, 2003
- Williams KJ, Telfer BA, Airley RE, Peters HP, Sheridan MR, van der Kogel AJ, Harris AL, Stratford IJ: A protective role for HIF-1 in response to redox manipulation and glucose deprivation: implications for tumorigenesis. Oncogene 21: 282-290, 2002
- Vleugel MM, Greijer AE, Shvarts A, van der Groep P, van Berkel M, Aarbodem Y, van Tinteren H, Harris AL, van Diest PJ, van der Wall E: Differential prognostic impact of hypoxia induced and diffuse HIF-1alpha expression in invasive breast cancer. J Clin Pathol 58: 172-177, 2005
- Kunkel M, Reichert TE, Benz P, Lehr HA, Jeong JH, Wieand S, Bartenstein P, Wagner W, Whiteside TL: Overexpression of Glut-1 and increased glucose metabolism in tumors are associated with a poor prognosis in patients with oral squamous cell carcinoma. Cancer 97: 1015-1024, 2003
- Yoshimura H, Dhar DK, Kohno H, Kubota H, Fujii T, Ueda S, Kinugasa S, Tachibana M, Nagasue N: Prognostic impact of hypoxia-inducible factors 1alpha and 2alpha in colorectal cancer patients: correlation with tumor angiogenesis and cyclooxygenase-2 expression. Clin Cancer Res. 10: 8554-8560, 2004
- Cooper R, Sarioglu S, Sokmen S, Fuzun M, Kupelioglu A, Valentine H, Gorken IB, Airley R, West C: Glucose transporter-1 (GLUT-1): a potential marker of prognosis in rectal carcinoma? Br J Cancer 89: 870-876, 2003
- Furudoi A, Tanaka S, Haruma K, Yoshihara M, Sumii K, Kajiyama G, Shimamoto F: Clinical significance of human erythrocyte glucose transporter 1 expression at the deepest invasive site of advanced colorectal carcinoma. Oncology 60: 162-169, 2001
- Haber RS, Rathan A, Weiser KR, Pritsker A, Itzkowitz SH, Bodian C, Slater G, Weiss A, Burstein DE: GLUT1 glucose transporter expression in colorectal carcinoma: a marker for poor prognosis. Cancer 83: 34-40, 1998
- Palit V, Phillips RM, Puri R, Shah T, Bibby MC: Expression of HIF-1alpha and Glut-1 in human bladder cancer. Oncol Rep 14: 909-913, 2005

- Koukourakis MI, Giatromanolaki A, Harris AL, Sivridis E: Comparison of metabolic pathways between cancer cells and stromal cells in colorectal carcinomas: a metabolic survival role for tumor-associated stroma. Cancer Res 66: 632-637, 2006
- Wincewicz A, Sulkowska M, Koda M, Kanczuga-Koda L, Witkowska E, Sulkowski S: Significant co-expression of GLUT-1, Bcl-xl and Bax in colorectal cancer. Ann N Y Acad Sci 2007 (accepted)
- Fogt F, Wellmann A, Urbanski SJ, Noffsinger A, Poremba C, Zimmerman RL, Alsaigh N: Glut-1 expression in dysplastic and regenerative lesions of the colon. Int J Mol Med 7: 615-619, 2001
- Ito H, Duxbury M, Zinner MJ, Ashley SW, Whang EE: Glucose transporter-1 gene expression is associated with pancreatic cancer invasiveness and MMP-2 activity. Surgery 136: 548-556, 2004
- Sakashita M, Aoyama N, Minami R, Maekawa S, Kuroda K, Shirasaka D, Ichihara T, Kuroda Y, Maeda S, Kasuga M: Glut1 expression in T1 and T2 stage colorectal carcinomas: its relationship to clinicopathological features. Eur J Cancer 37: 204-209, 2001
- Younes M, Juarez D, Lechago LV, Lerner SP: Glut 1 expression in transitional cell carcinoma of the urinary bladder is associated with poor patient survival. Anticancer Res 21: 575-578, 2001
- Grover-McKay M, Walsh SA, Seftor EA, Thomas PA, Hendrix MJ: Role for glucose transporter 1 protein in human breast cancer. Pathol Oncol Res 4: 115-120, 1998
- 20. Airley R, Loncaster J, Davidson S, Bromley M, Roberts S, Patterson A, Hunter R, Stratford I, West C: Glucose transporter glut-1 expression correlates with tumor hypoxia and predicts metastasis-free survival in advanced carcinoma of the cervix. Clin Cancer Res 7: 928-934, 2001
- 21. Bos R, van der Groep P, Greijer AE, Shvarts A, Meijer S, Pinedo HM, Semenza GL, van Diest PJ, van der Wall E: Levels of hypoxia-inducible factor-1alpha independently predict prognosis in patients with lymph node negative breast carcinoma. Cancer 97: 1573-1581, 2003
- 22. Couvelard A, O'Toole D, Turley H, Leek R, Sauvanet A, Degott C, Ruszniewski P, Belghiti J, Harris AL, Gatter K, Pezzella F: Microvascular density and hypoxia-inducible factor pathway in pancreatic endocrine tumours: negative correlation of microvascular density and VEGF expression with tumour progression. Br J Cancer 92: 94-101, 2005
- 23. Garofalo C, Koda M, Cascio S, Sulkowska M, Kanczuga-Koda L, Golaszewska J, Russo A, Sulkowski S, Surmacz E: Increased expression of leptin and the leptin receptor as a marker of breast cancer progression: possible role of obesity-related stimuli. Clin Cancer Res 12: 1447-1453, 2006
- 24. Sivridis E, Giatromanolaki A, Gatter KC, Harris AL, Koukourakis MI; Tumor and Angiogenesis Research Group: Association of hypoxia-inducible factors 1alpha and 2alpha with activated angiogenic pathways and prognosis in patients with endometrial carcinoma. Cancer 95: 1055-1063, 2002
- 25. *Yoo YG, Yeo MG, Kim DK, Park H, Lee MO:* Novel function of orphan nuclear receptor Nur77 in stabilizing hypoxia-inducible factor-1alpha. J Biol Chem 279: 53365-53373, 2004