Adamantiades-Behçet Disease

3

Christos C. Zouboulis

Key Points

- Rare disease with a worldwide distribution but strongly varying prevalence; certain ethnic groups are mainly affected.
- A genetically determined disorder with a probable environmental triggering factor.
- Multisystem occurrence, with oral aphthous ulcers, genital ulcers, papulopustules, erythema nodosum-like lesions, uveitis, and arthropathy as most common signs.
- Inflammatory disease representing a neutrophilic vascular reaction or vasculitis.
- Diagnosis is defined by new clinical criteria.
- Chronic relapsing progressive course and potentially poor prognosis (especially in males with systemic presenting signs; mortality, 0–6 %).

Definition and Epidemiology

Adamantiades-Behçet disease is a multisystem inflammatory disease of unknown etiology, classified as systemic vasculitis involving all types and sizes of blood vessels and characterized clinically by recurrent oral aphthous and genital ulcers, skin lesions, and iridocyclitis/posterior uveitis, occasionally accompanied by arthritis and vascular, gastrointestinal, neurologic, or other manifestations (McCarty et al. 2003; Suzuki Kurokawa and Suzuki 2004).

Historical Aspects

The disease is named after Benediktos Adamantiades, a Greek ophthalmologist, and Hulûsi Behçet, a Turkish dermatologist, who, in 1931 and 1937, respectively, described patients with the characteristic clinical complex insisting for a single clinical entity (Zouboulis and Keitel 2002).

Epidemiology

Adamantiades-Behçet disease presents a worldwide occurrence with varying prevalence, being endemic in the eastern and central Asian and the eastern Mediterranean countries (along the so-called Silk Road) and rare in northern European countries, central and southern Africa, the American continent, and Australia (Zouboulis

C.C. Zouboulis
Departments of Dermatology,
Venereology, Allergology and Immunology,
Dessau Medical Center, Dessau, Germany
e-mail: christos.zouboulis@klinikum-dessau.de

A.D. Katsambas et al. (eds.), *European Handbook of Dermatological Treatments*,
DOI 10.1007/978-3-662-45139-7_3, © Springer-Verlag Berlin Heidelberg 2015

et al. 2003c). A prevalence of 80–420 patients per 100,000 inhabitants has been reported in Turkey (Azizlerli et al. 2003), whereas only 1.5 to 7.5:100,000 in southern Europe and 0.12 to 1.18:100,000) in Northern Europe and the United States (Zouboulis et al. 2003c). Its annual incidence is low; 0.75–1.0 new cases per 100,000 inhabitants were assessed in Japan (1990) and Germany (2005) (Altenburg et al. 2006).

Adamantiades-Behçet disease most often affects patients in their 20s and 30s; however, early and late onsets (first year of life to 72 years) have been reported. Both genders are equally affected; a male predominance is still observed in Arab populations, whereas female predominance is evident in Korea, China, some northern European countries, and the United States.

Etiology and Pathogenesis

The etiology of the disease remains unknown, although genetic factors, infectious agents, environmental pollution, immunologic mechanisms, and endothelial and clotting factors have been implicated and studied intensively (Zouboulis and May 2003; Hirohata and Kikutchi 2003). The endemic occurrence along the historical Silk Road, the major involvement of certain ethnic groups (mostly of Turkmen and Mongol descent), and associated immunogenetic data support the hypothesis that the disease followed the migration of these old nomadic tribes. On the other hand, the wide variation of the disease prevalence in the same ethnic group in association with different geographic areas of residence indicates an additional environmental triggering factor. Therefore, transfer of genetic material and/or of an unknown exogenous agent may have been responsible for the expansion of the disease.

There is no specific mode of Mendelian transmission in Adamantiades-Behçet disease (Zouboulis and May 2003; Hirohata and Kikutchi 2003). Familial occurrence with regional differences has been reported. A significant association exists between the disease and human leukocyte antigen (HLA)-B_{51} in Japan, the Middle East, and the Mediterranean countries (de Menthon et al. 2009). The allele also seems to be associated with a more severe prognosis (Zouboulis et al. 2003a). Its exact role in the disease mechanism is still unknown; however, it may be involved in the disease development through specific antigen presentation, molecular mimicry with microbial antigens, or participation in linkage disequilibrium with a presently unknown susceptibility gene (Fietta 2005; Durrani and Papaliodis 2008). Among the 24 currently described alleles, HLA-B5101 and B_{5108} have most frequently been associated with Adamantiades-Behçet disease (Zierhut et al. 2003). Shared amino acid residues (defining the Bw4 epitope) are crucial for antigen binding and natural killer cell interactions (Remmers et al. 2010), and Bw_4 was also reported to contribute to the severity of the disease (Papoutsis et al. 2010). Genes possibly associated with the disease have been localized on chromosome six in the region between the tumor necrosis factor gene and HLA-B or HLA-C genes, including the major histocompatibility complex class I chain A gene (A6 allele) and genes for heat shock proteins (Hirohata and Kikutchi 2003; Fietta 2005; Zierhut et al. 2003; Escudier et al. 2006).

Adamantiades-Behçet disease is not considered contagious, as no horizontal transmission has ever been reported. However, viral and bacterial infections have been implicated in initiating immunopathologic pathways, leading to the onset of the disease (Zouboulis and May 2003; Hirohata and Kikutchi 2003).

Immunologic mechanisms are considered to play a major role in the pathogenesis of Adamantiades-Behçet disease (Zouboulis and May 2003; Hirohata and Kikutchi 2003; Zierhut et al. 2003; Escudier et al. 2006). The disease has currently been classified among the autoinflammatory disorders (Gül 2005), which are caused by primary dysfunction of the innate immune system.

Clinical Presentation

Adamantiades-Behçet disease is a chronic, recurrent, multisystem, and, occasionally, life-threatening disorder (McCarty et al. 2003;

Altenburg et al. 2006). Recurrent oral aphthous ulcers, recurrent genital ulcers, skin manifestations, ocular lesions, and arthritis/arthropathy are the most frequent clinical manifestations. Vascular, gastrointestinal, neurologic, psychiatric, pulmonary, renal, and cardiac manifestations, epididymitis, and other findings can also occur. The clinical picture usually develops within a few months after the presenting sign; both an acute multisystem presentation and long-term development of the disease over years are possible.

Approach to the Patient

Diagnosis of Adamantiades-Behçet disease is based on clinical signs, as pathognomonic laboratory test or histologic characteristics are absent. There are several sets of diagnostic criteria, the most popular of them being the criteria of the International Study Group (International Study Group for Behçet's Disease 1990) and those of the Behçet Disease Research Committee of Japan (Kaneko et al. 1999). However, there have been several problems with these criteria, including their performance in selectivity and specificity, so that both of them have currently been revised (International Team for the Revision of the International Criteria for Behçet's Disease (ITR-ICBD) et al. 2013) (Table 3.1).

Table 3.1 Revised international criteria for Behçet's disease (International Team for the Revision of the International Criteria for Behçet's Disease (ITR-ICBD) et al. 2013)

Symptom	Points
Ocular lesions (recurrent)	2
Oral aphthosis (recurrent)	2
Genital aphthosis (recurrent)	2
Skin lesions (recurrent)	1
Central nervous system	1
Vascular manifestations	1
Positive pathergy test[a]	1

Scoring: score ≥4 indicates Adamantiades-Behçet disease

[a]Though the main scoring system does not include pathergy test, where pathergy testing is conducted, a positive result may be included for one extra point

Mucocutaneous Lesions

Recurrent oral aphthous and genital ulcers are the most frequently observed mucosal manifestations. Oral aphthous ulcers are the presenting sign in more than 80 % of the cases (McCarty et al. 2003; Altenburg et al. 2006). Although recurrent aphthous stomatitis is a common disorder, only a few patients progress to Adamantiades-Behçet disease, and it is not possible to determine in whom or when the transition may occur (Oh et al. 2009). Typically, lesions are multiple, painful, 1–3 cm in diameter, and sharply margined with a fibrin-coated base and surrounding erythema (Fig. 3.1). Oral aphthous ulcers usually heal without scarring (92 %). Genital ulcers may not recur as often and usually heal with a characteristic scar (64–88 %; Fig. 3.2). Spontaneous healing of aphthae occurs within 4 days to 1 month; genital ulcers may persist longer. Large oral ulcerations can also be associated with problems such as pharyngeal involvement, dysphagia, and dyspnea or fistulae involving the pharynx, larynx, trachea, or esophagus. Genital ulcers can occur on the penis, scrotum, vagina, labia, and urethra, and also in the anal, perineal, and inguinal regions.

Skin lesions that should be accepted as diagnostically relevant in Adamantiades-Behçet disease should be confined to pustular vasculitic lesions (including pathergy lesions), erythema nodosum-like lesions, Sweet-like lesions, pyoderma gangrenosum-like lesions, and palpable purpuric lesions of necrotizing venulitis (Fig. 3.3). All of these lesions are characterized in their early stages by a neutrophilic vascular reaction (Jorizzo et al. 1995). Acneiform lesions or follicle-based pustules should not be considered relevant.

Systemic Lesions

Ocular involvement is the major cause of morbidity in patients with Adamantiades-Behçet disease. The most diagnostically relevant lesion is posterior uveitis (also called *retinal vasculitis*), which can lead to blindness (Fig. 3.4). Other

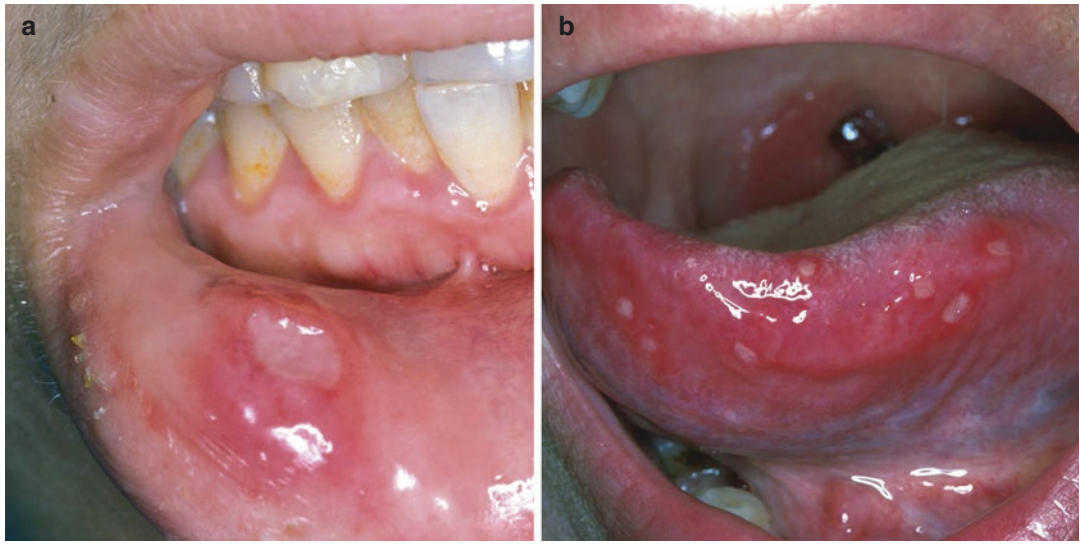

Fig. 3.1 Single (**a**) and multiple (**b**) oral aphthous ulcers (**a** From Altenburg et al. (2006), with permission)

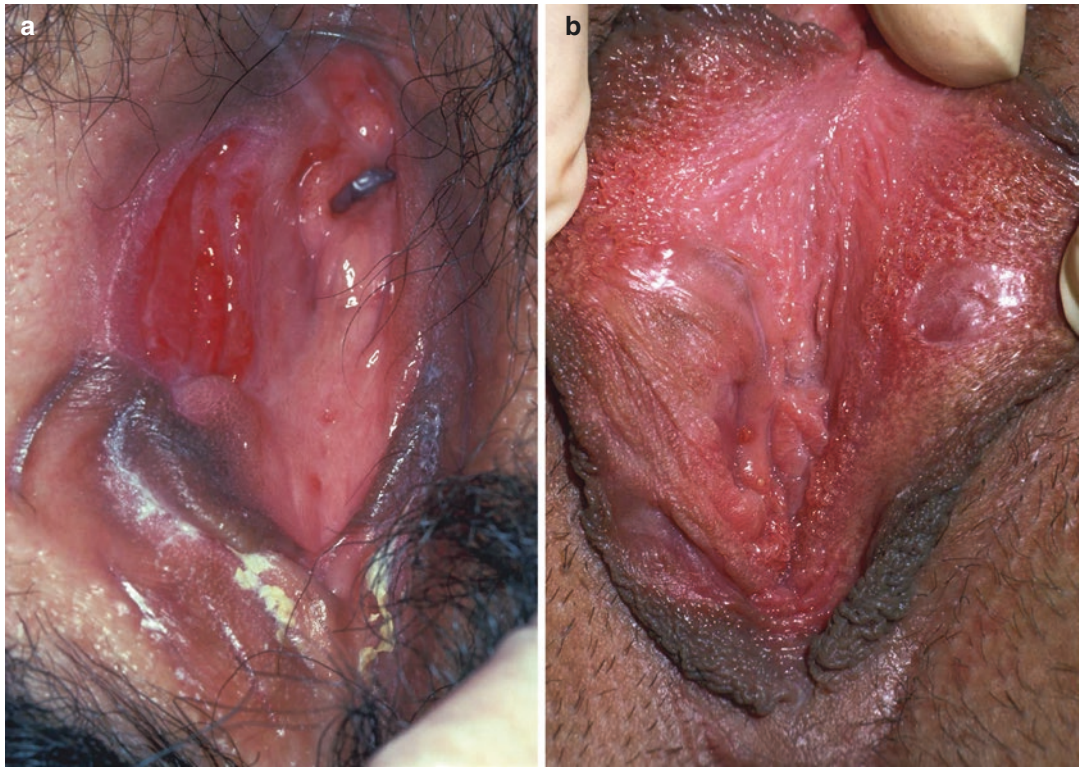

Fig. 3.2 Genital ulcer (**a**) healing with a demarcated flat scar (**b**)

ocular lesions include anterior uveitis, hypopyon (pus in the anterior chamber of the eye, which is now—due to early treatment—uncommon), and secondary complications such as cataract, glaucoma, and neovascular lesions (Krause 2005). Retinal inflammation can lead to vascular occlusion

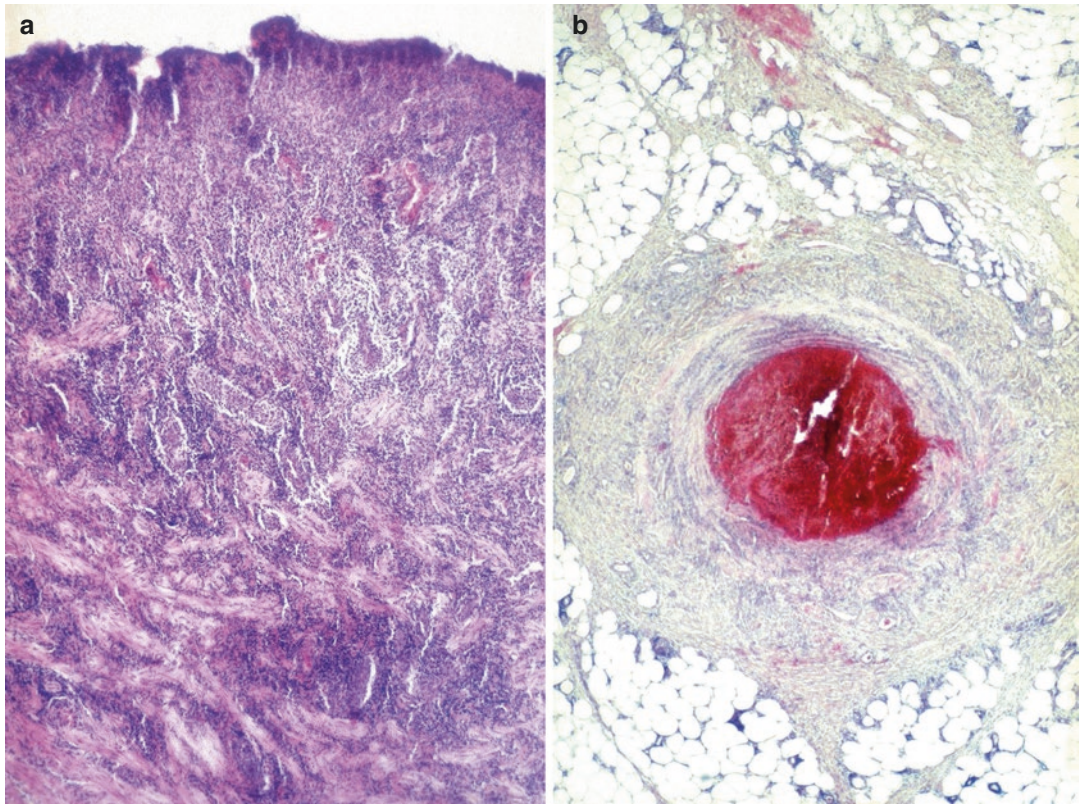

Fig. 3.3 (**a**) Abundant mixed inflammatory infiltrate dominated by neutrophils in an oral ulcer of Adamantiades-Behçet disease. (**b**) Vessel thrombosis in an erythema nodosum-like lesion

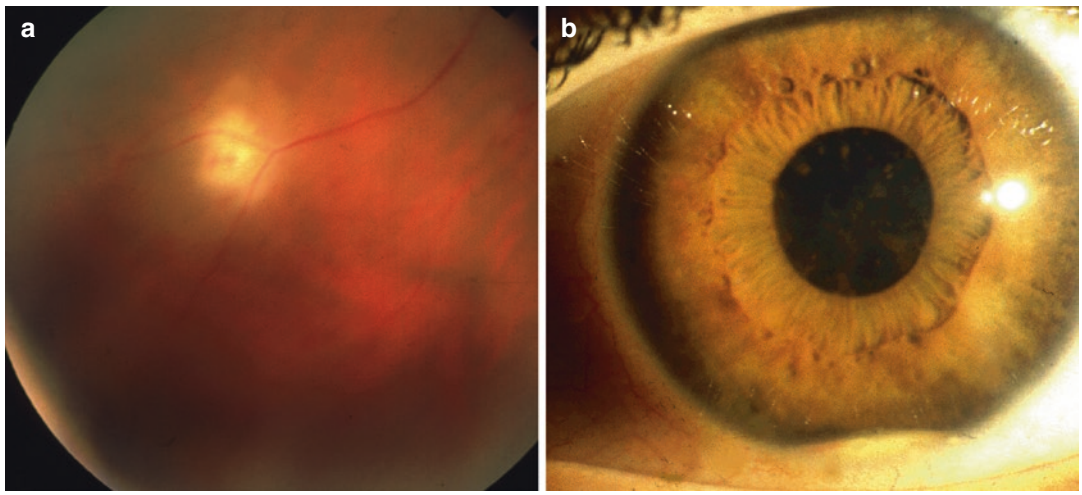

Fig. 3.4 (**a**) Posterior uveitis. (**b**) Hypopyon iritis (From Altenburg et al. (2006), with permission)

and, ultimately, tractional retinal detachment. Severe vitreous involvement, chronic cystoid macular edema, and possible—presumably also vasculitic—involvement of the optic nerve can result in vision loss. Recurrent vasculitic changes can ultimately lead to ischemic optic nerve atrophy.

The characteristic arthritis is a nonerosive, asymmetric, sterile, seronegative oligoarthritis; however, symmetric polyarticular involvement is common. Joint manifestations frequently occur first in one knee or ankle and then the other as migratory monoarthritis, then in both joints simultaneously, and finally affecting nearly all joints. An HLA-B27-positive, erosive sacroiliitis has to be excluded.

Systemic vascular involvement can be significant and includes venous occlusions and varices, arterial occlusions, and aneurysms, often being migratory. Cases of large-vein thrombosis (inferior vena cava, cranial venous sinuses) or large-artery aneurysms are potentially fatal (McCarty et al. 2003; Altenburg et al. 2006). Arterial involvement is rather rare and usually presents in the form of thromboses and, less often, of aneurysms, resulting from multicentric arteritis. Pulmonary artery aneurysms are the principal feature of pulmonary involvement in Adamantiades-Behçet disease, occasionally resulting in coughing and hemoptysis. Cardiac involvement can include myocarditis, coronary arteritis, endocarditis, and valvular disease. A wide spectrum of renal manifestations can occur, varying from minimal change disease to proliferative glomerulonephritis and rapidly progressive crescentic glomerulonephritis. Immune complex deposition is thought to be responsible for the underlying pathogenesis in some cases of glomerulonephritis. Gastrointestinal complaints can be a symptom for aphthae throughout the gastrointestinal tract and can rarely result in perforation and peritonitis (0.5 %). Inflammatory bowel disease has to be excluded. Sterile prostatitis and epididymitis can be present in male patients without genital ulcers.

Significant neurologic manifestations occur in approximately 10 % of patients and may be delayed in onset. Meningoencephalitis, cerebral venous sinus thrombosis, benign intracranial hypertension, cranial nerve palsies, brainstem lesions, and pyramidal or extrapyramidal lesions have been described. Poor prognosis is associated with a progressive course, relapses after treatment, repeated attacks, and cerebellar symptoms or parenchymal disease. Neurologic manifestations usually present with severe headache. Further symptoms include gait disturbance, dysarthria, vertigo, and diplopia as well as hyperreflexia, epileptic seizures, hemiplegia, ataxia, or a positive Babinski reflex. Psychiatric symptoms, such as depression, insomnia, or memory impairment, are also signs of neurologic involvement.

Histopathology

Characteristic histopathologic features of Adamantiades-Behçet disease are vasculitis and thrombosis (Fig. 3.3). Biopsies from early mucocutaneous lesions show a neutrophilic vascular reaction with endothelial swelling, extravasation of erythrocytes, and leukocytoclasia or a fully developed leukocytoclastic vasculitis with fibrinoid necrosis of blood vessel walls (McCarty et al. 2003; Altenburg et al. 2006). Although there are reports of lesions that consist primarily of a lymphocytic perivasculitis, most of these lesions are likely older. The neutrophilic vascular reaction should be considered the predominant histopathologic finding (Jorizzo et al. 1995). Aneurysms can also develop in large arteries as a result of vasculitis of the vasa vasorum with penetration of the lamina elastica.

Special Tests

Pathergy Test

A positive pathergy test (hyperreactivity reaction) manifests within 48 h as an erythematous papule (>2 mm) or pustule at the site of a skin needle prick or after intracutaneous injection of 0.1-ml isotonic salt solution using a 20-gauge needle without prior disinfection of the injection site. The skin prick is generally placed at an angle of 45° 3–5 mm intracutaneously on the volar forearm. Erythema without infiltration is considered a negative finding. Provoked oral aphthae and genital ulcers after injection or injury (such as chorioretinitis in the corneal region of the eye after photocoagulation of the ocular fundus region) can also be considered as positive pathergy

phenomenon. Broader pathergy phenomena also include the occurrence of aneurysms around vascular anastomoses as well as local recurrence of ulcers after resection of affected bowel segments. Although a positive pathergy reaction is a sign of Adamantiades-Behçet disease, it is not pathognomonic, as it can also occur in patients with pyoderma gangrenosum, rheumatoid arthritis, Crohn disease, and genital herpes infection.

Radiologic Findings

Scintigraphic evidence of arthritis is found in 50 % of the patients (Altenburg et al. 2006). Cranial magnetic resonance imaging allows documentation of hypodense or atrophic changes in the brain. Electroencephalographic detection of diffuse α waves is considered a positive finding. Vascular lesions can be detected by angiography

Differential Diagnosis (Table 3.2)

Table 3.2 Differential diagnosis of Adamantiades-Behçet disease

Oculocutaneous/mucocutaneous syndromes
Erythema multiforme exudativum and variants, including Stevens-Johnson syndrome
Vogt-Koyanagi-Harada syndrome
Reiter disease
Bullous autoimmune diseases: pemphigus vulgaris, cicatricial mucous membrane pemphigoid, epidermolysis bullosa acquisita
Viral infections (herpes, coxsackie, echo)
Syphilis
Articulomucocutaneous syndromes
Systemic lupus erythematosus
MAGIC syndrome (*m*outh *a*nd *g*enital ulcers with *i*nflamed *c*artilage)
Yersiniosis
Arthropathic psoriasis
Gastrointestinal/mucocutaneous syndromes
Ulcerative colitis, Crohn disease
Tuberculosis
Bowel-associated dermatitis-arthritis syndrome
Aphthae
Recurrent aphthous stomatitis (RAS)
Cyclic neutropenia
Herpes simplex infection
Genital ulcers
Ulcus vulvae acutum (Lipschütz ulcer)
Herpes simplex infection
Sexually transmitted infections
Uveitis
Other forms of uveitis
Arthritis
Ankylosing spondylitis
Juvenile rheumatoid arthritis
Central nervous system manifestation
Multiple sclerosis
Neuro-Sweet disease
Lung manifestation
Sarcoidosis

Adapted from Altenburg et al. (2006)

Clinical Course and Prognosis

The clinical course of Adamantiades-Behçet disease is variable. There can be a delay of up to several years before the diagnosis is made, and this may influence the prognosis. Mucocutaneous and joint manifestations usually occur first. Recurrent erythema nodosum and $HLAB_{51}$ positivity are risk factors for the development of superficial thrombophlebitis and vision loss (Zouboulis et al. 2003a, b; Sakamoto et al. 1995), and superficial thrombophlebitis, ocular lesions, and male gender are risk factors for the development of systemic vessel involvement (Zouboulis et al. 2003a, b; Coskun et al. 2005). A severe course, including blindness, meningoencephalitis, hemoptysis, intestinal perforation, and severe arthritis, occurs in approximately 10 % of patients. Blindness can often be prevented with early aggressive therapy of posterior uveitis. Lethal outcome has been seen in 0–6 % of affected patients in different ethnic groups. Central nervous system and pulmonary and large vessel involvement, as well as bowel perforation, are the major life-threatening complications; death may also result as a complication of immunosuppressive therapy. Markers of severe prognosis include HLA-B_{51} positivity, male gender, and early development of systemic signs (Zouboulis et al. 2003a). Onset in childhood

does not necessarily predict a poor prognosis. Spontaneous remissions of certain or all manifestations of the disease have been observed. Ophthalmic and neurologic sequelae are leading causes of morbidity, followed by severe vascular and gastrointestinal manifestations, and their effects on morbidity may be cumulative.

General Principles of Treatment

The choice of treatment for patients with Adamantiades-Behçet disease depends on the site and severity of the clinical manifestations of the disease. Recurrent aphthae are most often treated with palliative agents, such as mild diet, avoidance of irritating agents, and potent topical glucocorticoids and local anesthetics (Zouboulis 2003a; Alpsoy 2005); lately topical hyaluronic acid 0.2 % gel 2×/day over 30 days was found effective (Table 3.3) (Altenburg et al. 2007). For the topical treatment of genital ulcers and skin lesions, corticosteroid and antiseptic creams can be applied for up to 7 days. Painful genital ulcerations can be managed by topical anesthetics in cream. Corticosteroid injections (triamcinolone acetonide, 0.1–0.5 ml/lesion) can be helpful in recalcitrant ulcerations. They can also be beneficial on panuveitis and cystoid macular edema as a single intravitreal injection (triamcinolone acetonide 4 mg) (Atmaca et al. 2007; Tuncer et al. 2007).

Patients with mucocutaneous lesions resistant to topical treatment, those with systemic involvement, and patients with markers of poor prognosis are candidates for systemic treatment (Zouboulis 2003a; Pipitone et al. 2006; Hatemi et al. 2009). Several compounds have been found effective in randomized, double-blind, placebo-controlled trials (Mat et al. 2006; Matsuda et al. 2003; Davatchi et al. 2009; Yurdakul et al. 2001; Aktulga et al. 1980; Sharquie et al. 2002; Yazici et al. 1990; Alpsoy et al. 2002; Davies et al. 1998) (Table 3.4). Additional treatments have been successful in studies with a lower grade of evidence (Suzuki Kurokawa and Suzuki 2004; Zouboulis 2003a; Kiliç et al. 2009; Hamuryudan et al. 1998; Masuda et al. 1989; Ozyazgan et al. 1992; BenEzra et al. 1988; Melikoglu et al. 2005; Davies et al. 1988; Moral et al. 1995; Sfikakis et al. 2007; Nanke et al. 2008; Zouboulis and Orfanos 1998; Krause and Altenburg 2008; Guillaume-Czitrom et al. 2007; Zouboulis 2003b) (Table 3.5). Oral and intravenous prednisolone can be combined with other immunosuppressants, colchicine, dapsone, sulfasalazine, or interferon-α. A synergistic effect with cyclosporin A has been described in patients with ocular involvement. Prednisolone is one of the few medications that can be used

Table 3.3 Topical treatment of oral aphthous ulcers

Mild diet
Avoidance of hard, spicy, or salty nutrients and irritating chemicals, such as toasted bread, nuts, oranges, lemons, tomatoes, spices (pepper, paprika, curry), alcohol- or CO_2-holding drinks, mouthwashes, toothpastes containing sodium lauryl sulfate[a]
Topical treatment of the aphthous oral ulcers includes:
Caustic solutions (silver nitrate, 1–2 %; tinctura myrrha, 5–10 % weight/volume; H_2O_2, 0.5 %; methyl violet, 0.5 %) 1–2×/day
Antiseptic and anti-inflammatory preparations (amlexanox, 5 % in oral paste[a]; triclosan, 0.1 % mouthwash solution and in toothpastes[a]; amyloglucosidase- and glucose oxidase-containing toothpastes[a]; hexetidine, 1 %, chlorhexidine, 1–2 % mouthwash solutions; benzydamine; chamomile extracts) 3 % diclofenac in 2.5 % hyaluronic acid[a]; hyaluronic acid 0.2 % gel; tetracycline mouthwash (as glycerine solution 250 mg/5 mL glycerine) 2 min 4–6×/day[a] (caveat: pregnancy); doxymycine in isobutyl cyanoacrylate[a]
Corticosteroids (triamcinolone mucosal ointment, dexamethasone mucosal paste, betamethasone pastilles) 4×/day or during the night (ointment/paste) or intrafocal infiltrations with triamcinolone suspension 0.1–0.5 mL per lesion
Anesthetics (lidocaine, 2–5 %; mepivacaine, 1.5 %; tetracaine, 0.5 %–1 % gels or mucosal ointments) 2–3×/day (caveat: allergy)
5-Aminosalicylic acid (5 % cream) 3×/day (reduces the duration of lesions and the pain intensity)
Cyclosporin A, 500-mg solution for mouthwash 3×/day (effective as topical immunosuppressive drug)
Sucralfate suspension, 5 mL × 4/day[a] (for oral aphthous and genital ulcers)
A close association of smoking with a decrease of recurrences of oral aphthous ulcers has been described

[a]Small, randomized, double-blind, placebo-controlled trial against placebo

Table 3.4 Systemic treatment of Adamantiades-Behçet disease

Drug	Dose	Indication
Methylprednisolone	40 mg/every 3 weeks IM	Erythema nodosum (but not orogenital ulcers)
Rebamipide	300 mg/day PO (caveat: pregnancy, lactation)	Oral ulcers
Colchicine	1–2 mg/day PO (caveat: pregnancy, lactation—induces oligozoospermia)	Oral aphthous ulcers, genital ulcers, folliculitis, erythema nodosum
	1.5 mg/day	Erythema nodosum, arthritis, genital ulcers (oral ulcers in females)
		Ineffective
Dapsone	100 mg/day PO (caveat: pregnancy, lactation—methemoglobin increase: ascorbic acid, 500 mg/day)	Oral ulcers, genital ulcers, skin lesions, pathergy test
Azathioprine	2.5 mg/kg/day (caveat: pregnancy, lactation, severe liver disease, bone marrow depression, severe infection, children)	Recent onset ocular disease
Interferon-α 2a	6×10^6 IU/3×/week SC (caveat: pregnancy, lactation—induces psychotic signs, psoriasis, myopathy)	Oral ulcers, genital ulcers, papulopustular lesions
Interferon-α	1,000 and 2,000 IU/day PO	Ineffective
Thalidomide	100 mg/day or 300 mg/day (caveat: pregnancy, lactation—induces polyneuropathy: minimized at 25 mg/day)	Oral ulcers, genital ulcers, papulopustular lesions
Cyclosporin A	10 mg/kg/day PO (against colchicine, 1 mg/day PO) (caveat: lactation, renal insufficiency—induces pathologic central nervous system findings)	Ocular manifestations, oral ulcers, skin lesions, genital ulcers
	5 mg/kg/day PO (against cyclophosphamide pulses)	Visual acuity
	5 mg/d PO (against conventional treatment)	Ocular attacks
Etanercept	25 mg/2×/week PO (caveat: pregnancy, lactation)	Oral ulcers, nodular lesions, papulopustular lesions (not pathergy test)
Acyclovir	5 × 800 mg for 1 week +2 × 400 mg/day for 11 week	Ineffective
Azapropazone	900 mg/day over 3 weeks PO	Arthritis

Evidence grade A—randomized, double-blind, placebo-controlled trial (RCT) against placebo except otherwise mentioned

Table 3.5 Systemic treatment of Adamantiades-Behçet's disease

Drug	Dose	Indication
Corticosteroids	5–60 mg/day prednisolone equivalent PO	Active disease
	100–1,000 mg/day IV over 1–3 days (alone or in combinations) (can induce diabetes or psychosis)	Acute exacerbation (partic. uveitis, neurological manifestations)
Indomethacin	100 mg/day PO	Mucocutaneous lesions, arthritis
Pentoxifylline	300 mg × 1–3/day PO	Oral ulcers (partic. in children)
Oxpentifylline	400 mg × 3/day PO	
Irsogladine	2–4 mg/day PO	Recurrent aphthous ulcers
Cyclosporin A	3–6 mg/kg/day PO (serum levels: 100–150 ng/ml) (caveat: lactation, renal insufficiency – induces pathologic CNS findings)	Uveitis, mucocutaneous signs, thrombophlebitis, acute hearing loss
Tacrolimus	0.05–0.2 mg/kg/day PO (serum levels: 15–25 ng/ml)	Refractory uveitis
Interferon-α	9×10^6 IU × 3/week/3–9×10^6 IU × 5/week SC (3 10^6 IU × 3/week maintenance dose) (caveat: pregnancy, lactation – induces psychotic signs, psoriasis, myopathy)	Ocular lesions, long-term visual prognosis, arthritis, vascular lesions
	1.5–3 × 10^6 IU × 3/week according to body weight	Corticodependent uveitis in children

(continued)

Table 3.5 (continued)

Drug	Dose	Indication
Cyclophosphamide	1 g/month IV bolus (caveat: hemorrhagic cystitis: mesna 200 mg)	Uveitis, neurologic manifestations
Chlorambucil	0.1 mg/day PO (2 mg/day maintenance dose) (caveat: cumulative toxicity)	Neurologic manifestations, uveitis, thrombosis, mucocutaneous lesions
Methotrexate	7.5–20 mg/1× week PO (caveat: pregnancy, lactation, severe bone marrow depression, liver dysfunction, acute infections, gastrointestinal ulcers, kidney insufficiency)	Severe mucocutaneous lesions, arthritis, progressive psychosis, or dementia
Infliximab	5 mg/kg IV days 1, 7, 14, and 28 or days 1, 14/1, 30/1, and 45 (caveat: pregnancy, lactation)	Acute uveitis, refractory posterior uveitis, neurologic manifestations, intestinal involvement
Adalimumab		Refractory ocular lesions
Sulfasalazine	1.5–3 g/day PO	gastrointestinal ulcers
Thalidomide	2 mg/kg/day PO; increased to 3 mg/kg/day if necessary or decreased to 1–0.5 mg/kg/day according to the response (caveat: neurotoxicity)	Intestinal involvement (in children)

Evidence grade B—well-conducted open clinical trial

during pregnancy. Colchicine can be combined with immunosuppressants and interferon-α. A rapid relapse often occurs after discontinuing cyclosporin A, interferon-α, dapsone, or infliximab (Hamuryudan et al. 1998; BenEzra et al. 1988; Davies et al. 1988).

Prevention

- Patients with severe or progressive recurrent aphthous stomatitis should be followed up for years as potential candidates for Adamantiades-Behçet disease, particularly those patients with familial occurrence of the disease.
- Patients with suspected Adamantiades-Behçet disease should be referred early for specialist advice.
- Male patients with systemic involvement as a presenting sign and/or an early age of onset should be treated systemically because of the poor prognosis.

References

Aktulga E, Altac M, Muftuoglu A, et al. A double blind study of colchicine in Behcet's disease. Haematologica. 1980;65:399.

Alpsoy E. Behçet's disease: treatment of mucocutaneous lesions. Clin Exp Rheumatol. 2005;23:532.

Alpsoy E, Durusoy C, Yilmaz E, et al. Interferon alfa-2a in the treatment of Behçet's disease: a randomized placebo-controlled and double-blind study. Arch Dermatol. 2002;138:467.

Altenburg A, Papoutsis N, Orawa H, et al. Epidemiology and clinical manifestations of Adamantiades-Behçet disease in Germany – Current pathogenetic concepts and therapeutic possibilities. J Dtsch Dermatol Ges. 2006;4:49.

Altenburg A, Abdel-Naser B, Abdallah M, Seeber H, Zouboulis CC. Practical aspects of management of recurrent aphthous stomatitis. J Eur Acad Dermatol Venereol. 2007;21:1019–26.

Atmaca LS, Yalçindağ FN, Ozdemir O. Intravitreal triamcinolone acetonide in the management of cystoid macular edema in Behçet's disease. Graefes Arch Clin Exp Ophthalmol. 2007;245:451.

Azizlerli G, Koese AK, Sarica R, et al. Prevalence of Behçet's disease in Istanbul. Turkey Int J Dermatol. 2003;42:803.

BenEzra D, Cohen E, Chajek T, et al. Evaluation of conventional therapy versus cyclosporine A in Behcet's syndrome. Transplant Proc. 1988;20 suppl 4:136.

Coskun B, Öztürk P, Saral Y. Are erythema nodosum-like lesions and superficial thrombophlebitis prodromal in terms of visceral involvement in Behçet's disease? Int J Clin Pract. 2005;59:69.

Davatchi F, Sadeghi Abdollahi B, Tehrani Banihashemi A, et al. Colchicine versus placebo in Behçet's disease: randomized, double-blind, controlled crossover trial. Mod Rheumatol. 2009;19:542.

Davies UM, Palmer RG, Denman AM. Treatment with acyclovir does not affect orogenital ulcers in Behcet's syndrome: a randomized double-blind trial. Br J Rheumatol. 1988;27:300.

Davies UM, Palmer RG, Denman AM. Treatment with acyclovir does not affect orogenital ulcers in Behcet's syndrome: a randomized double-blind trial. Br J Rheumatol. 1998;27:300.

de Menthon M, Lavalley MP, Maldini C, et al. HLA-B51/B5 and the risk of Behçet's disease: a systematic review and meta-analysis of case-control genetic association studies. Arthritis Rheum. 2009;61:1287.

Durrani K, Papaliodis GN. The genetics of Adamantiades-Behcet's disease. Semin Ophthalmol. 2008;23:73.

Escudier M, Bagan J, Scully C. Behçet's disease (Adamantiades syndrome). Oral Dis. 2006;12:78.

Fietta P. Behçet's disease: familial clustering and immunogenetics. Clin Exp Rheumatol. 2005;23 suppl 38:S96.

Guillaume-Czitrom S, Berger C, Pajot C, et al. Efficacy and safety of interferon-alpha in the treatment of corticodependent uveitis of paediatric Behcet's disease. Rheumatology (Oxford). 2007;46:1570.

Gül A. Behçet's disease as an autoinflammatory disorder. Curr Drug Targets Inflamm Allergy. 2005;4:81.

Hamuryudan V, Mat C, Saip S, et al. Thalidomide in the treatment of the mucocutaneous lesions of the Behçet syndrome. A randomized, double-blind, placebo-controlled trial. Ann Intern Med. 1998;128:443.

Hatemi G, Silman A, Bang D, et al. Management of Behçet disease: a systematic literature review for the European League Against Rheumatism evidence-based recommendations for the management of Behçet disease. Ann Rheum Dis. 2009;68:1528.

Hirohata S, Kikutchi H. Behçet's disease. Arthritis Res Ther. 2003;5:139.

International Study Group for Behçet's Disease. Criteria for diagnosis of Behçet's disease. Lancet. 1990;335:1078.

International Team for the Revision of the International Criteria for Behçet's Disease (ITR-ICBD), Davatchi F, Assaad-Khalil S, Calamia KT, Crook JE, Sadeghi-Abdollahi B, Schirmer M, Tzellos T, Zouboulis CC, Akhlagi M, Al-Dalaan A, Alekberova ZS, Ali AA, Altenburg A, Arromdee E, Baltaci M, Bastos M, Benamour S, Ben Ghorbel I, Boyvat A, Carvalho L, Chen W, Ben-Chetrit E, Chams-Davatchi C, Araújo Correia J, Crespo J, Dias C, Dong Y, Paixão-Duarte F, Elmuntaser K, Elonakov AV, Graña Gil J, Haghdoost A-A, Hayani RF, Houman H, Isayeva AR, Jamshidi AR, Kaklamanis P, Kumar A, Kyrgidis A, Madanat W, Nadji A, Namba K, Ohno S, Olivieri I, Vaz Patto J, Pipitone N, de Queiroz MV, Ramos F, Resende C, Rosa CM, Salvarani C, Serra MJ, Shahram F, Shams H, Sharquie KE, Sliti-Khanfir M, Tribolet de Abreu T, Vasconcelos C, Vedes J, Wechsler B, Cheng YK, Zhang Z, Ziaei N. The International Criteria for Behçet's Disease (ICBD): a collaborative study of 27 countries on the sensitivity and specificity of the new criteria. J Eur Acad Dermatol Venereol. 2014;28:338–47.

Jorizzo JL, Abernethy JL, White WL, et al. Mucocutaneous criteria for the diagnosis of Behçet's disease: an analysis of clinicopathologic data from multiple international centers. J Am Acad Dermatol. 1995;32:968.

Kaneko F, Oyama T, Sato M et al. Behçet's disease and diseases for its differential diagnosis in dermatology. An annual report of the Behçet's Disease Research Committee of Japan, 1999, p 128.

Kiliç H, Zeytin HE, Korkmaz C, et al. Low-dose natural human interferon-alpha lozenges in the treatment of Behçet's syndrome. Rheumatology (Oxford). 2009; 48:1388.

Krause L. Morbus Adamantiades-Behcet. Ophthalmologe. 2005;102:329.

Krause L, Altenburg A, Pleyer U, et al. Longterm visual prognosis of patients with ocular Adamantiades-Behçet's disease treated with interferon-alpha-2a. J Rheumatol. 2008;35:896.

Masuda K, Nakajima A, Urayama A, et al. Double-masked trial of cyclosporin versus colchicine and long-term open study of cyclosporin in Behçet's disease. Lancet. 1989;1(8647):1093.

Mat C, Yurdakul S, Uysal S, et al. A double-blind trial of depot corticosteroids in Behçet's syndrome. Rheumatology (Oxford). 2006;45:348.

Matsuda T, Ohno S, Hirohata S, et al. Efficacy of rebamipide as adjunctive therapy in the treatment of recurrent oral aphthous ulcers in patients with Behçet's disease: a randomised, double-blind, placebo-controlled study. Drugs R D. 2003;4:19.

McCarty MA, Garton RA, Jorizzo JL. Complex aphthosis and Behçet's disease. Dermatol Clin. 2003;21:41.

Melikoglu M, Fresko I, Mat C, et al. Short-term trial of etanercept in Behçet's disease: a double blind, placebo controlled study. J Rheumatol. 2005;32:98.

Moral F, Hamuryudan V, Yurdakul S, et al. Inefficacy of azapropazone in the acute arthritis of Behcet's syndrome: a randomized, double blind, placebo controlled study. Clin Exp Rheumatol. 1995;13:493.

Nanke Y, Kamatani N, Okamoto T, et al. Irsogladine is effective for recurrent oral ulcers in patients with Behçet's disease: an open-label, single-centre study. Drugs R D. 2008;9:455.

Oh SH, Han EC, Lee JH, et al. Comparison of the clinical features of recurrent aphthous stomatitis and Behçet's disease. Clin Exp Dermatol. 2009;34:e208.

Ozyazgan Y, Yurdakul S, Yazici H, et al. Low dose cyclosporin A versus pulsed cyclophosphamide in Behcet's syndrome: a single masked trial. Br J Ophthalmol. 1992;76:241.

Papoutsis N, Bonitsis N, Altenburg A et al. HLA-antigens and their importance as prognostic-marker in Adamantiades-Behçet's disease (ABD) – is HLA-Bw4 a new prognostic marker? Abstracts of the 14th International Conference on Behçet's disease, London, UK, 2010, p 163.

Pipitone N, Olivieri I, Cantini F, et al. New approaches in the treatment of Adamantiades-Behçet's disease. Curr Opin Rheumatol. 2006;18:3.

Remmers EF, Cosan F, Kirino Y, et al. Genome-wide association study identifies variants in the MHC class I, IL10, and IL23R-IL12RB2 regions associated with Behçet's disease. Nat Genet. 2010;42:698.

Sakamoto M, Akazawa K, Nisioka Y, et al. Prognostic factors of vision in patients with Behçet disease. Ophthalmology. 1995;102:317.

Sfikakis PP, Markomichelakis N, Alpsoy E, et al. Anti-TNF therapy in the management of Behçet's disease: review and basis for recommendations. Rheumatology (Oxford). 2007;46:736.

Sharquie KE, Najim RA, Abu-Raghif AR. Dapsone in Behçet's disease: a double-blind, placebo-controlled, cross-over study. J Dermatol. 2002;29:267.

Suzuki Kurokawa M, Suzuki N. Behçet's disease. Clin Exp Med. 2004;4:10.

Tuncer S, Yilmaz S, Urgancioglu M, et al. Results of intravitreal triamcinolone acetonide (IVTA) injection for the treatment of panuveitis attacks in patients with Behçet disease. J Ocul Pharmacol Ther. 2007;23:395.

Yazici H, Pazarli H, Barnes CG, et al. A controlled trial of azathioprine in Behçet's disease. N Engl J Med. 1990;322:281.

Yurdakul S, Mat C, Tuzun Y, et al. A double-blind trial of colchicine in Behçet's syndrome. Arthritis Rheum. 2001;44:2686.

Zierhut M, Mizuki N, Ohno S, et al. Immunology and functional genomics of Behçet's disease. Cell Mol Life Sci. 2003;60:1903.

Zouboulis CC. Adamantiades-Behçet's disease. In: Katsambas AD, Lotti TM, editors. European Handbook of Dermatological Treatments. 2nd ed. Berlin Heidelberg: Springer; 2003a. p. 16.

Zouboulis CC. Morbus Adamantiades-Behçet. In: Mrowietz U, editor. Ciclosporin in der Dermatologie. Stuttgart: Thieme; 2003b. p. 38.

Zouboulis CC, Keitel W. A historical review of early descriptions of Adamantiades-Behçet's disease. J Invest Dermatol. 2002;119:201.

Zouboulis CC, May T. Pathogenesis of Adamantiades-Behçet's disease. Med Microbiol Immunol. 2003; 192:149.

Zouboulis CC, Orfanos CE. Treatment of Adamantiades-Behçet's disease with systemic interferon alfa. Arch Dermatol. 1998;134:1010.

Zouboulis CC. Epidemiology of Adamantiades-Behçet's disease. In: Zierhut M, Ohno S, editors. Immunology of Behçet's disease. Lisse: Swets & Zeitlinger; 2003c. p. 1.

Zouboulis CC, Turnbull JR, Martus P. Univariate and multivariate analyses comparing demographic, genetic, clinical, and serological risk factors for severe Adamantiades-Behçet's disease. Adv Exp Med Biol. 2003a;528:123.

Zouboulis CC, Kötter I, Djawari D, et al. Current epidemiological data from the German Registry of Adamantiades-Behçet's disease. Adv Exp Med Biol. 2003b;528:43.

Further Reading

Bawazeer A, Raffa LH. Clinical experience with adalimumab in the treatment of ocular Behçet disease. Ocul Immunol Inflamm. 2010;18:226.

Naganuma M, Sakuraba A, Hisamatsu T, et al. Efficacy of infliximab for induction and maintenance of remission in intestinal Behçet's disease. Inflamm Bowel Dis. 2008;14:1259.

Niccoli L, Nannini C, Benucci M, et al. Long-term efficacy of infliximab in refractory posterior uveitis of Behcet's disease: a 24-month follow-up study. Rheumatology (Oxford). 2007;46:1161.

Pipitone N, Olivieri I, Padula A, et al. Infliximab for the treatment of Neuro-Behçet's disease: a case series and review of the literature. Arthritis Rheum. 2008; 59:285.

Tognon S, Graziani G, Marcolongo R. Anti-TNF-alpha therapy in seven patients with Behcet's uveitis: advantages and controversial aspects. Ann N Y Acad Sci. 2007;1110:474.

Yasui K, Uchida N, Akazawa Y, et al. Thalidomide for treatment of intestinal involvement of juvenile-onset Behçet disease. Inflamm Bowel Dis. 2008; 14:396.