

2 The Chest Wall

G. Mathis, W. Blank

2.1 Soft Tissue – 12

- 2.1.1 Accumulation of Fluid – 12
 - 2.1.1.1 Hematoma – 12
 - 2.1.1.2 Seroma, Lymphatic Cyst – 12
 - 2.1.1.3 Abscess – 12
- 2.1.2 Tumors – 13
 - 2.1.2.1 Lipoma, Fibroma – 13
 - 2.1.2.2 Sarcomas, Soft-Tissue Metastases – 14
- 2.1.3 Lymph Nodes – 14
 - 2.1.3.1 Inflammatory Lymph Nodes – 14
 - 2.1.3.2 Malignant Lymphoma – 16
 - 2.1.3.3 Lymph Node Metastases – 16

2.2 The Bony Chest – 17

- 2.2.1 Fractures of the Ribs and the Sternum – 17
- 2.2.2 Osteolysis – 19

2.3 Summary – 21

References – 21

The chest wall—with the exception of the parietal pleura behind the ribs—is well accessed by sonography because of its position immediately next to the ultrasound transducer (Sakai et al. 1990). Any suspicious findings on palpation of the chest (whether inflammatory or neoplastic) may be an indication for chest sonography. Quite often the subsequent procedure consists of sonographic control investigations and sonography-guided aspiration. Chest trauma is an excellent indication for sonography of the chest wall. Fractures of the rib and the sternum can be diagnosed with great accuracy. Concomitant conditions such as local hematoma, pleural effusion or pneumothorax can also be identified by sonography (Mathis 1997).

Indications for sonography of the chest wall:

- Pain
- Ambiguous findings on palpation
- Ambiguous X-ray findings
- Chest trauma
- Tumor staging
- Intervention
- Follow-up

Pathological sonography findings in the chest wall:

1. Soft tissue
 - (a) Accumulation of fluid
 - Hematoma
 - Seroma
 - Lymphatic cyst
 - Abscess
 - (b) Tumors
 - Lipoma
 - Fibroma
 - Sarcoma
 - Metastases
 - Invasion by carcinoma
 - (c) Lymph nodes
 - Inflammatory lymph nodes
 - Malignant lymphoma
 - Lymph node metastases
2. Bone
 - (a) Fractures
 - Ribs
 - Sternum
 - Clavicle
 - Scapula
 - (b) Osteolysis—metastases
 - Bronchial carcinoma

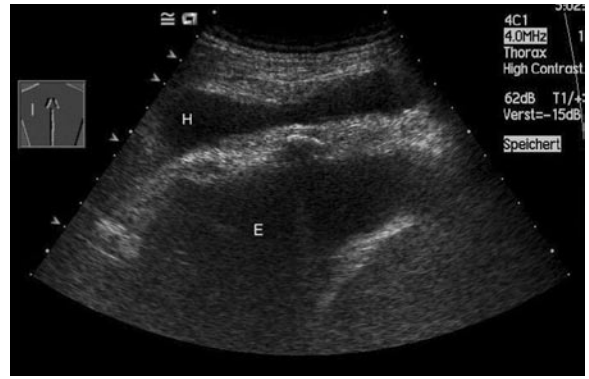

Fig. 2.1 A subcutaneous hematoma after blunt trauma (*H*). At this site the hematoma is largely anechoic. Pleural fluid (*E*) behind the chest wall—hemothorax

- Breast carcinoma
- Prostate carcinoma
- Multiple myeloma
- Others

2.1 Soft Tissue

2.1.1 Accumulation of Fluid

2.1.1.1 Hematoma

Depending on the erythrocyte content and the degree of organization—hence also depending on the age of the lesion—hematomas may be accompanied by various echo patterns. They are usually anechoic or hypoechoic (Fig. 2.1). Occasionally one finds fine, hazy central echoes. In rare cases there may be intermediate forms or denser echoes in the central region. Organized hematomas may have very inhomogeneous echoes.

2.1.1.2 Seroma, Lymphatic Cyst

Postoperative seromas are largely anechoic, round or bizarre in shape and have no capsule. Lymphatic cysts are similar in terms of structure, usually round or oval. The occluded lymphatic vessel can be visualized (Fig. 2.2).

2.1.1.3 Abscess

The cellular and protein content of the cavity of an abscess may result in different central structures. The content of

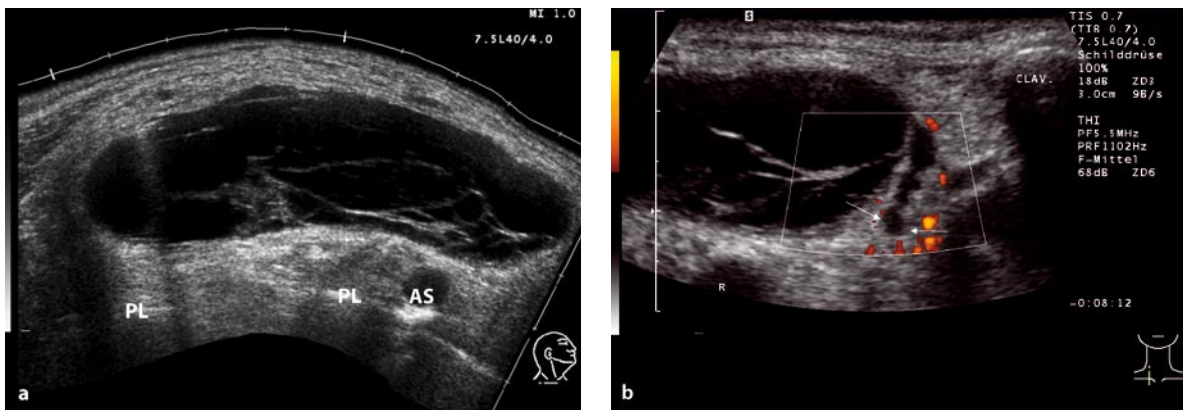

Fig. 2.2 Painful postoperative swelling in the lateral region of the neck on the left side. **a** Sonography reveals an echo-free, chambered space-occupying lesion measuring 10 cm×4.3 cm in size. **b** An occluded lymph tract (arrows)

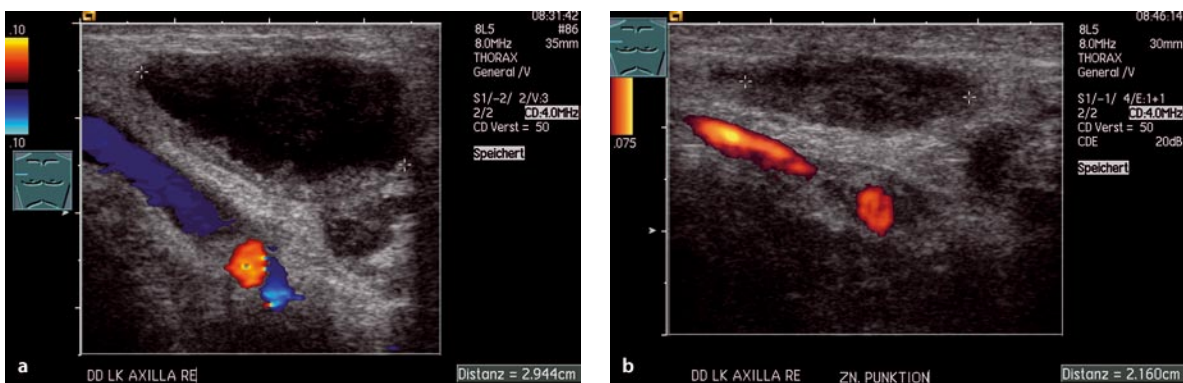

Fig. 2.3 A painful swelling in the region of the right axilla is indicative of a sweat gland abscess. **a** Sonography reveals a largely anechoic space-occupying lesion measuring 3 cm×1.5 cm in size. The mod-

erately echogenic margin is indicative of a starting capsular formation. **b** Sonography-guided aspiration yields pus. The residual fluid is absorbed

abscesses may be similar to that of hematomas. Differentiation may be difficult because intermediate stages such as infected hematomas may be present. Capsular formations of different degrees are an important distinction criterion for abscesses. Floating internal structures may be present (Fig. 2.3).

2.1.2 Tumors

2.1.2.1 Lipoma, Fibroma

The echogenicity of lipomas and fibromas depends on their cellular fat content, their connective tissue content, and impedance differences in interstitial tissue. The sonographic texture may vary from hypoechoic to relatively echodense forms and the lesions may be poorly demar-

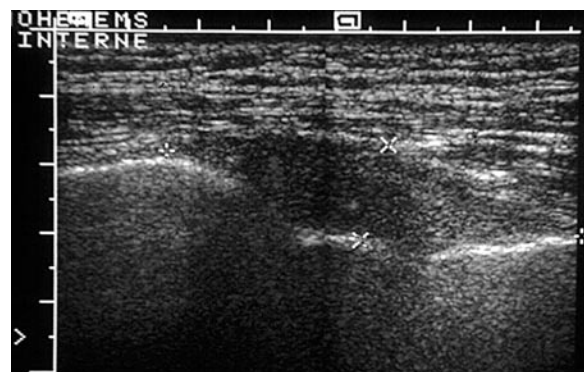

Fig. 2.4 Fibrolipoma in the parietal pleura. The reason for referring the patient was a suspected peripheral lung carcinoma on the chest X-ray. On the basis of the sonographic investigation, the tumor was attributed to pleural gliding of the chest wall and could be demarcated from the lung. The diagnosis was confirmed by sonography-guided biopsy. There has been no change in size for 10 years

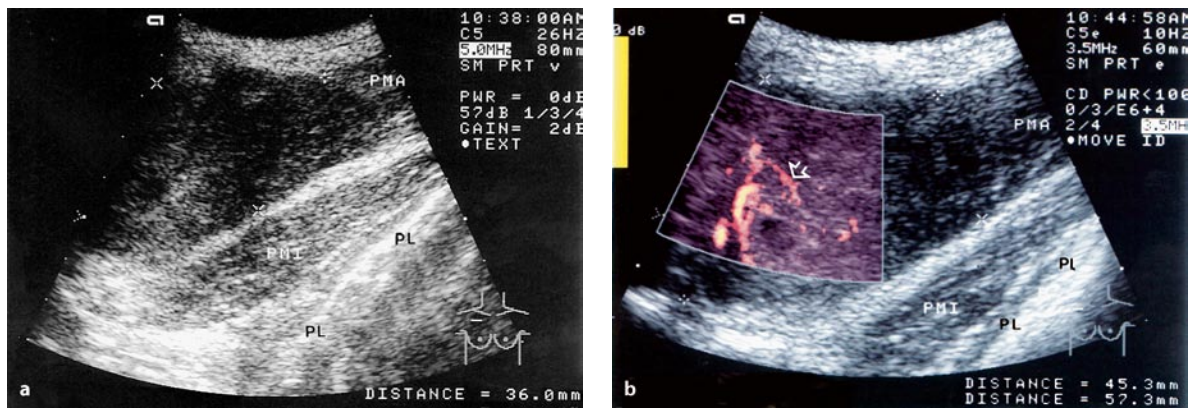

Fig. 2.5 a Muscle lymphoma. A 20-year-old man who experienced pain in the chest wall when exercising (bodybuilding). Clinical investigation showed hardening and swelling in the pectoral muscles on the right side. On sonography there was a hypoechoic transformation in the lateral portions of the pectoralis major muscle, which was

interpreted as hemorrhage on B-mode sonography. b. Evidence of a markedly vascularized lesion on color-Doppler sonography; atypical vessels (corkscrew, fluctuations in diameter, "high-velocity" signals) The surgical biopsy revealed a non-Hodgkin's lymphoma in the pectoral muscle

cated from the surrounding tissue. A capsule may be present (Fig. 2.4).

2.1.2.2 Sarcomas, Soft-Tissue Metastases

Invasive growth is one of the main criteria of a malignant space-occupying lesion. The texture is usually hypoechoic and may be combined with inhomogeneous hyperechoic portions. Color-Doppler sonography may be useful for the assessment of hypoechoic structures suspected of malignancy. The type of vascularization and the course of the vessels may help to confirm a suspected malignant lesion (Fig. 2.5).

Knowledge of the vascularization pattern is also very useful when performing sonography-guided aspiration. At this favorable location close to the transducer, sonography-guided aspiration is a most useful method to obtain histological material and finally to confirm the diagnosis.

2.1.3 Lymph Nodes

Subcutaneous palpable swellings are usually caused by lymph nodes. The sonomorphology of lymph nodes is indicative of their origin and allows cautious assessment of the benign or malignant nature of the lesion when viewed in conjunction with the clinical condition. High-frequency probes yield a differentiated B-mode image. The vascularization pattern on color-Doppler sonography images provides further information about the type of lymph node (Bruneton et al. 1986; Hergan et al. 1994). The possibilities of assessing the benign or malignant

nature of a lesion have been definitely improved by better resolution of the B-mode image as well as the use of various Doppler procedures to assess the pattern of vascularization (Chang et al. 1994; Tschammler et al. 1998; Table 2.1).

However, the benign or malignant nature of a lesion should be established with caution on the basis of sonomorphological criteria alone; the final assessment can only be made by histological confirmation of the diagnosis after aspiration or on the basis of disease progression. Changes in sonomorphology are of great significance in clinical practice. Thus, sonography controls may be used to confirm the diagnosis in cases of inflammatory disease and to document the success of therapy in cases of malignant lymph nodes.

2.1.3.1 Inflammatory Lymph Nodes

Inflammatory lymph nodes seldom exceed 20 mm in size. Usually they have smooth margins, are oval, triangular or longitudinal in shape (Fig. 2.6). In cases of lymphadenitis, lymph nodes are typically arranged in a pearl-like fashion along the lymph node sites. In keeping with the anatomy, one frequently finds a more or less marked echogenic central zone which is termed a hilar fat sign, representing fat and connective tissue in the center of the lymph node. This sign is seen particularly during the healing phase of inflammatory processes (Fig. 2.7). The zone that is sharply demarcated from the surrounding tissue is hypoechoic. In this region one frequently finds vessels running a regular course on Doppler ultrasound images. The hilum of the lymph node with its arteries and veins is also visualized.

■ **Table 2.1** Sonomorphology of lymph nodes

	Inflammatory	Malignant lymphoma	Lymph node metastasis
Morphology	Oval, longitudinal	Round, oval	Round
Margin	Smooth	Smooth	Irregular
Demarcation	Sharp	Sharp	Blurred
Growth	Bead-like	Expansive, displacing	Invasive
Mobility	Good	Good, moderate	Poor
Echogenicity	Hypochoic margin "signs of hilar fat"	Hypochoic, cystic	Inhomogeneous echoes
Vascularization	Regular, central	Irregular	Corkscrew-like



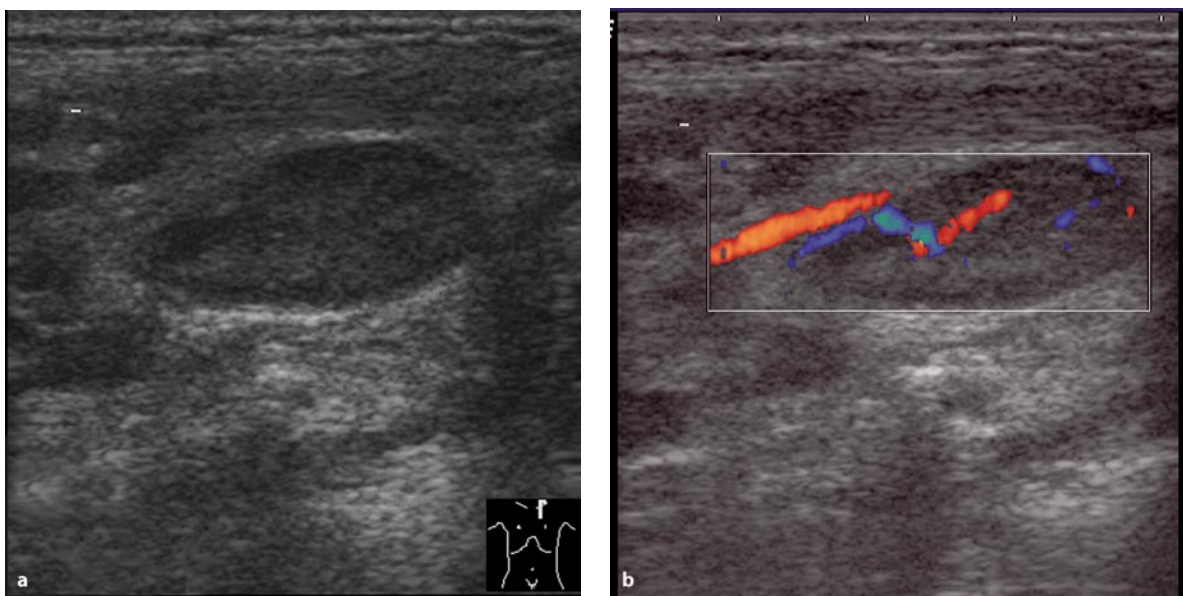

■ **Fig. 2.6** Reactive inflammatory lymph node in the presence of listeriosis. Hypochoic margin, regular perfusion



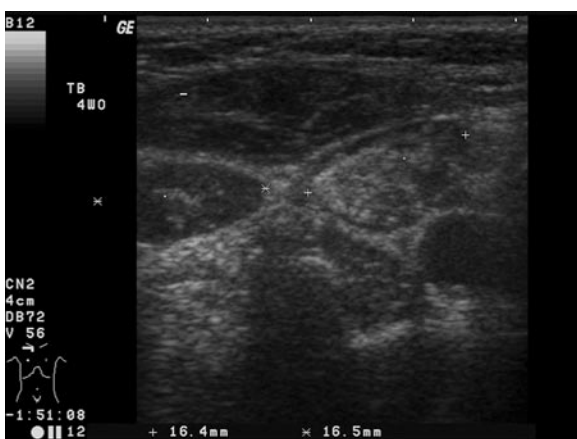

■ **Fig. 2.7** Healing lymph node in the presence of tuberculosis. A narrow hypochoic margin and a large echogenic center

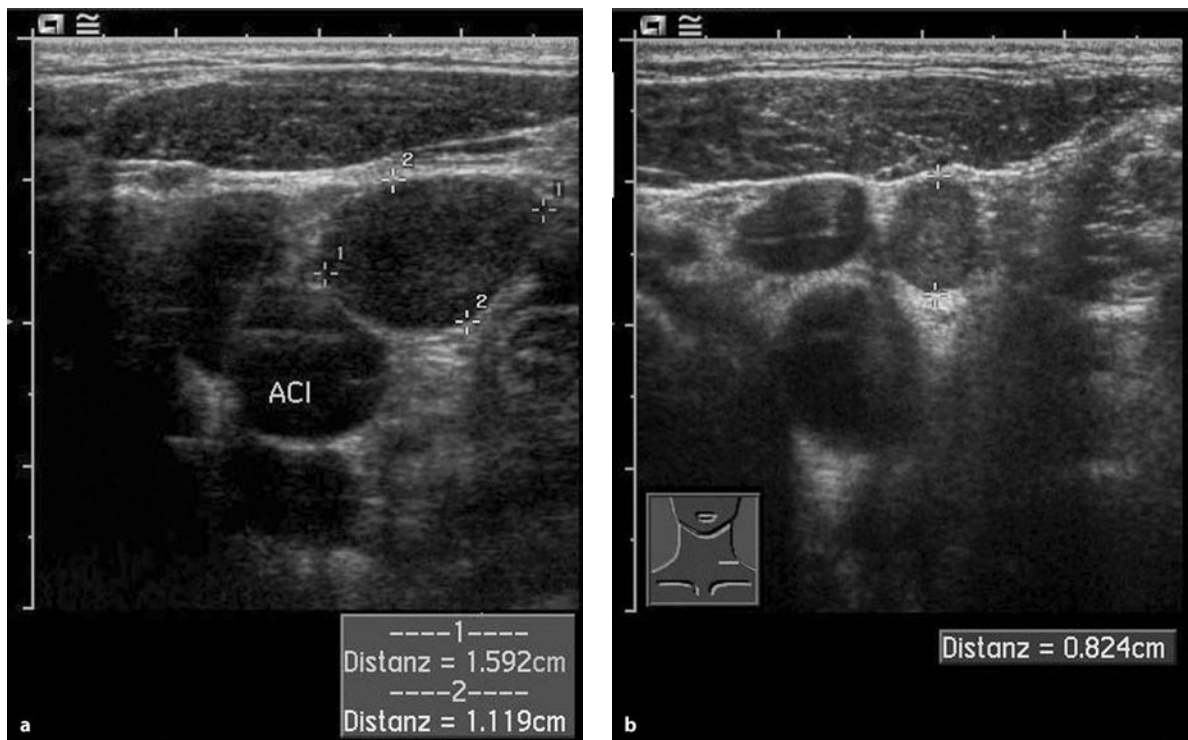

Fig. 2.8 Hodgkin's lymphoma. **a** At the time of diagnosis. **b** After three chemotherapy cycles. Reduced in size by more than 50%, then complete remission

2.1.3.2 Malignant Lymphoma

A homogeneous, hypoechoic lesion with sharp margins is characteristic of malignant lymphoma. Centrocystic and Hodgkin's lymphomas are usually nearly anechoic in terms of structure and look like cysts in such cases. Malignant lymphomas may be round, tightly oval, or very rarely triangular in shape (Figs. 2.8, 2.9). The presence of vessels on both sides (sandwich) is also indicative of a malignant lymphoma. Malignant lymphomas may be strongly vascularized, but the vascularization may be irregular in the margins.



Acutely inflammatory lymph nodes look very similar to malignant lymphoma

2.1.3.3 Lymph Node Metastases

Lymph node metastases appear inhomogeneous on the ultrasound image. Moderately hyperechoic portions are often predominant. The demarcation to the surrounding tissue is usually blurred. Aggressive growth may be mani-

fested as invasion of muscles and vessels (Gritzmann et al. 1990; Fig. 2.10). The size of lymph nodes is an unreliable criterion. However, metastases are more often larger than the maximum size of 20 mm achieved by inflammatory lymph nodes. Morphology is an important criterion. Metastatic lymph nodes tend to be round. One occasionally finds reactive lymph nodes in the vicinity of metastatic ones.

The vascularization pattern of lymph node metastases is typical: vessels are frequently located at the margin, irregularly organized, run a chaotic course, flow in various directions, and tend to change their color (Tschammler et al. 2002).

Nonpalpable lymph nodes can also be visualized; therefore, sonography of the axilla is recommended for preoperative staging and monitoring the progress of breast carcinoma (Bruneton et al. 1984; Hergan et al. 1996; Fig. 2.11).

Currently, sonography is routinely demanded for staging a bronchial carcinoma because it is markedly superior to computed tomography in showing lymph node metastases in the supraclavicular groove (N3) and invasion of the chest wall (Suzuki et al. 1993). Nonpalpable lymph nodes are frequently discovered by this procedure (Fultz et al. 2002; van Overhagen et al. 2004). The cervical



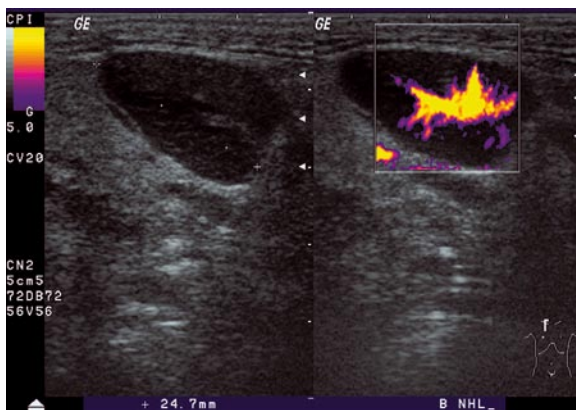

■ **Fig. 2.9** B-cell chronic lymphocytic leukemia : hypoechoic lymph node with minimal hilar signs; strong and somewhat irregular vascularization



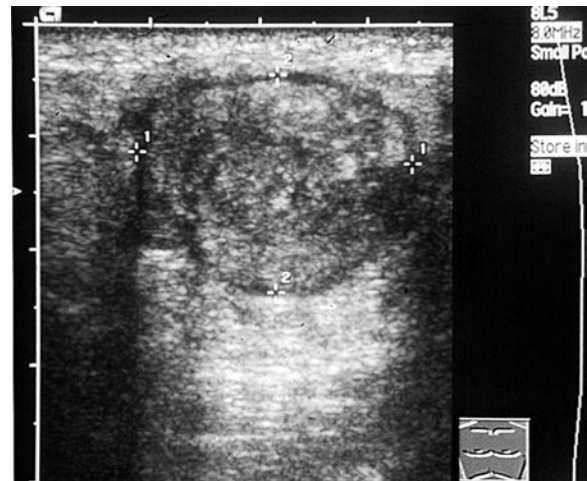

■ **Fig. 2.10** Lymph node metastasis of an epidermoid lung carcinoma. Invasive growth into the vicinity. On palpation the mobility of the lesion was markedly reduced. The affected lymph node itself is characterized by inhomogeneous echoes, is onion-shaped in terms of structure, and invades its surroundings.



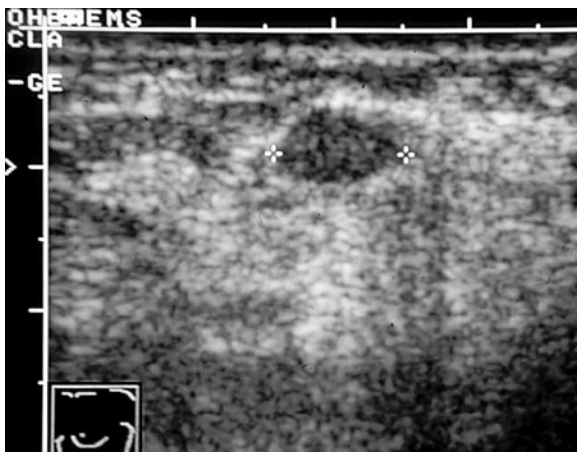

■ **Fig 2.11** Nonpalpable axillary lymph node metastasis measuring 7 mm in size, in the presence of breast carcinoma

lymph nodes must be searched for because their presence indicates stage M1 disease.

Lymph node metastases are good parameters to monitor therapy. If the patient responds to chemotherapy or radiotherapy, reactive lymph nodes may persist (Fig. 2.12).

2.2 The Bony Chest

2.2.1 Fractures of the Ribs and the Sternum

Radiological diagnosis of the chest may prove difficult; nondislocated fractures are frequently not seen. Lesions in the ribs and the sternum can be visualized well by so-

nography (Fenkl et al. 1992; Dubs-Kunz 1992; Bitschnau et al. 1997; Table 2.2). The fracture gap, dislocation and bone fragments are directly visualized. Soft-tissue hematoma, fluid in the pleura and lung contusions are also seen (Wüstner et al. 2005).

The following procedure proved its worth in clinical practice: The patient points to the site of maximum pain. This area is investigated. Quite often a fracture can be diagnosed immediately at this site

If the fracture gap is larger than the lateral resolution capacity of the ultrasound device, the gap is directly accessible to ultrasound diagnosis—which is usually the case. A nondislocated fracture can also be identified indirectly by reverberation echoes—the so-called chimney phenomenon. These reverberation artifacts occur at the



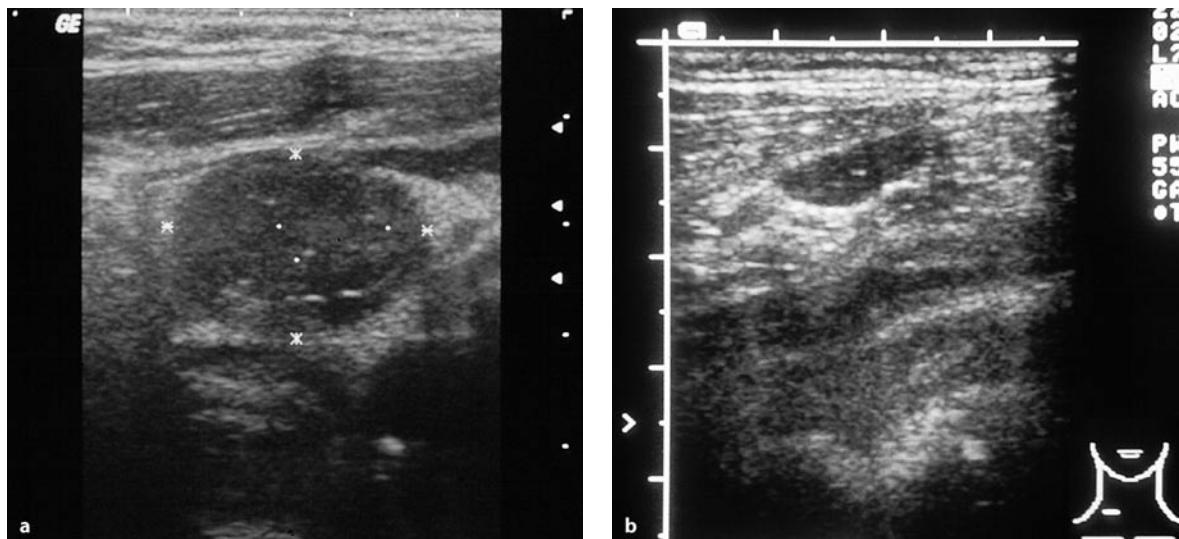

■ **Fig. 2.12** a Cervical lymph node metastasis of a large-cell carcinoma of the lung. b After two cycles of chemotherapy this lymph node metastasis had resolved and now looks like a reactive lymph node

■ **Table 2.2** Sonography criteria for fractures of the ribs and the sternum

Direct signs	Concomitant indirect signs
At the site of pain	Hematoma
Cortical gap	Reverberation echoes/ "chimney phenomenon"
Step in cortical bone	Pleural effusion
Dislocation	Pneumothorax
	Lung contusion lesions

margins of the fracture fragments and extend vertically in depth. In the absence of dislocation, the chimney phenomenon can be triggered by gentle pressure on the site of pain. Fractures in the rib and the sternum are characterized by the same sonomorphology. The criteria are direct evidence of a cortical gap or a cortical step (Fig. 2.13), and are indirect evidence of a local hematoma, a chimney phenomenon or an accompanying pleural effusion (Fig. 2.14).

Knowledge of the anatomy and anatomical variants is the most important requirement for assessment of the sternum. Thus, the usually discreet interruption of cortical bone in the region of synchondrosis between the corpus and the manubrium of the sternum should not be mistaken for a fracture. Besides, various possibilities of

incorrect fusion of bones, which may occur in rare cases, should be taken into account (Fig. 2.15).

When monitoring the progression of disease one first finds a local hematoma as a hypoechoic/anechoic margin in the region of the fracture gap. Subsequent callus formation is marked by initial organization of the structure and thickening. The starting calcification causes fine acoustic shadows and may extend to complete ossification. Once ossification has occurred, one may find just a protrusion of the continuous, marked cortical reflex (Fig. 2.16). Healing disorders also can be easily identified by the absence of continuous ossification. Thickening starts from the third or fourth week after trauma. Complete restitution is usually achieved after a few months (Friedrich and Volkenstein 1994; Riebel and Nasir 1995).

Several studies have confirmed that chest sonography is a useful procedure in traumatology (Leitgeb et al. 1990; Mariacher Gehler and Michel 1994). As an adjunct to conventional X-rays, sonography provides significant additional information (Griffith et al. 1999). In a nonselected patient population with suspected rib fractures, sonography demonstrated twice as many fractures as did chest X-rays, including a targeted X-ray (Bitschnau et al. 1997). Sonography was particularly useful to assess the ventral region. In cases of rib fractures in conjunction with a fracture of the clavicle, however, conventional X-rays were superior.

For the patient it is very important to establish whether he/she has a chest contusion or a fracture because the two conditions have different consequences for his/her ability to work. In cases of severe chest trauma, the extent of an accompanying pleural effusion or hema-



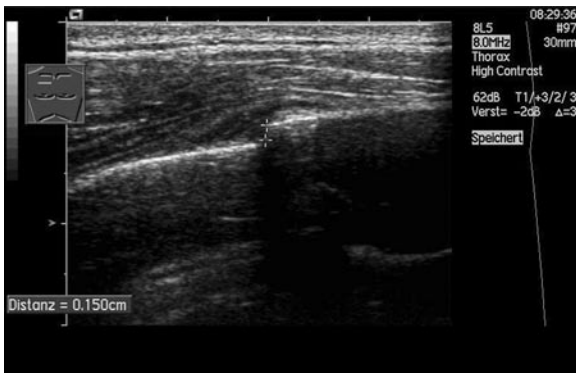

■ **Fig. 2.13** Rib fracture with a step of 1.5 mm. This fracture could not be seen on X-rays. No accompanying hematoma above the fracture site



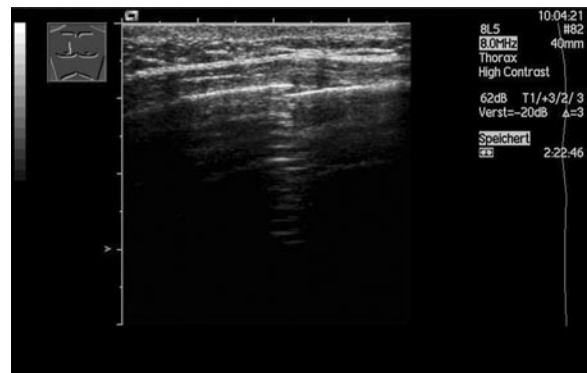

■ **Fig. 2.14** Rib fracture with reverberation echoes, the “chimney phenomenon.” In the absence of dislocation this phenomenon can be provoked by gentle pressure on the site of pain



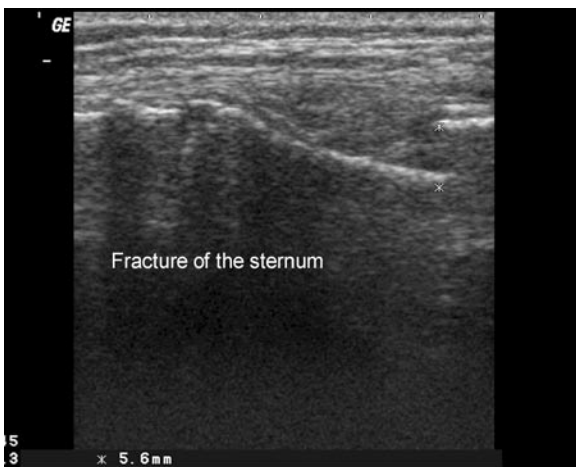

■ **Fig. 2.15** *Right:* Fracture of the sternum after a rear-end collision (+ - +). *Left:* the uneven surface at the synchondrosis of the manubrium



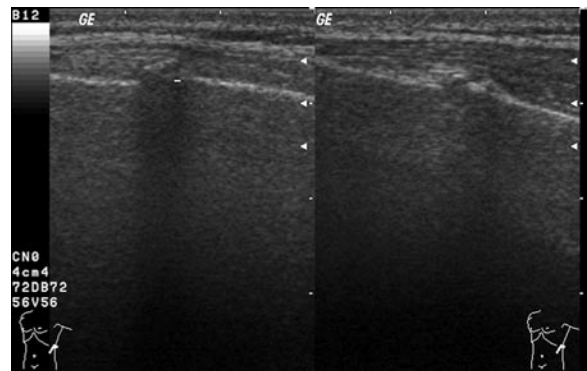

■ **Fig. 2.16** Ten-week-old rib fracture. Recalcified uneven protrusion at the previous fracture site

toma or lung contusion (Figs. 2.17, 2.18) can be rapidly and accurately estimated by sonography. Thus, the use of sonography is very meaningful in the emergency setting (Walz and Muhr 1990; Wischofer et al. 1995; Wüstner et al. 2005).

2.2.2 Osteolysis

Osteolyses are usually metastases and are characterized by an interrupted and destroyed cortical reflex with pathological echo transmission (Fig. 2.19). Osteolytic metastases are usually seen as well-demarcated round or oval space-occupying lesions with a partly hypoechoic and a partly rough echo structure. Color-coded duplex sonography reveals corkscrew-like neof ormation of vessels (Fig. 2.20).

Sonography-guided aspiration is the procedure to be used if the clinician wishes to make a histological diagnosis of the osteolysis because osteolyses are located close to the transducer head—in a very favorable location for sonographic diagnosis. During ongoing therapy, osteolyses may serve as monitoring parameters for the bony chest in the presence of diseases such as multiple myeloma (Figs. 2.21), small-cell bronchial carcinoma (Fig. 2.22), prostate carcinoma or breast carcinoma. Any increase or decrease in size and any change in the somorphological internal structure can be compared and documented. Recalcification under therapy is seen earlier than it is on X-rays.

A peripheral bronchial carcinoma invading the chest wall (Pancoast’s tumor) is better assessed by sonography than by computed tomography; the same is true for invasion of the subclavian vessels (Suzuki et al. 1993; Fig. 2.23).

2



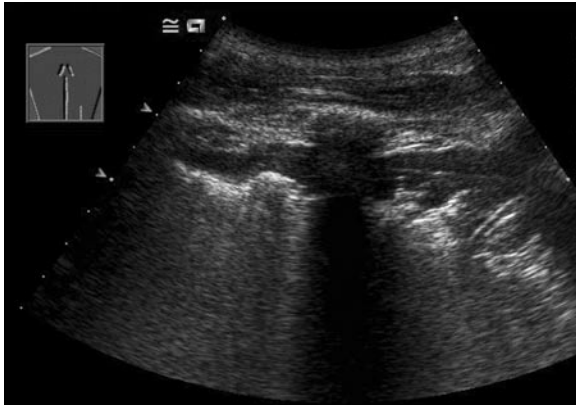

■ Fig. 2.17 Lung contusion: plate formed supleural lung consolidation

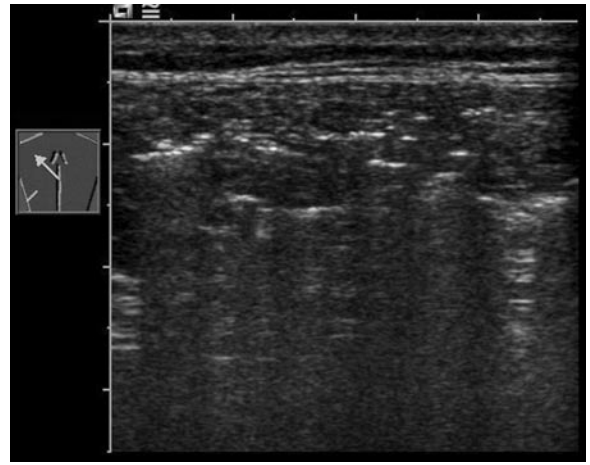

■ Fig. 2.18 Emphysema of the skin. Numerous subcutaneous air reflections greatly impair the image in terms of depth. The chest wall is not seen



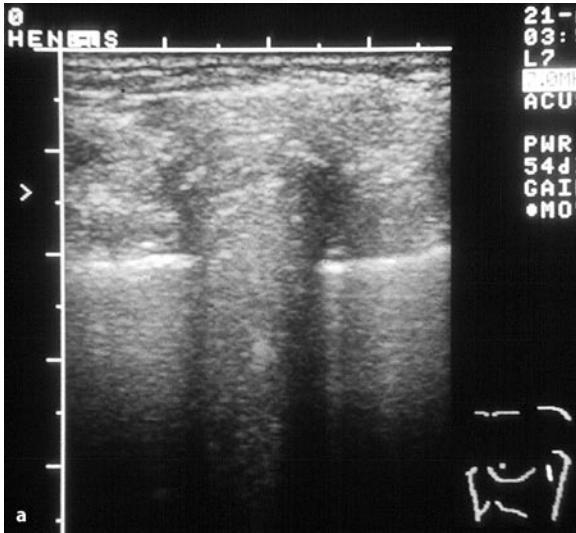

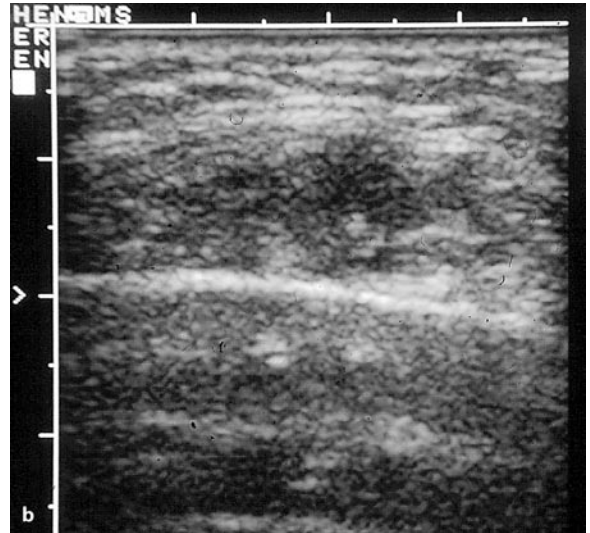

■ Fig. 2.19 a Cross section of an osteolytic rib metastasis in the presence of a pleuropulmonary adenocarcinoma. b Longitudinal section of the metastasis. The rib is raised, the cortical reflex largely destroyed,

the echotexture of the metastasis is inhomogeneous. The pathological echo transmission also allows the pleura to be visualized

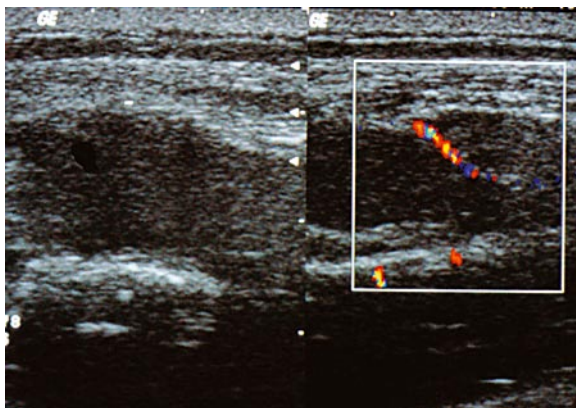

■ Fig. 2.20 A highly malignant non-Hodgkin's lymphoma invading the ribs, with pathological neoformation of vessels on color-Doppler sonography. The diagnosis was established by sonography-guided aspiration

2.3 • Summary



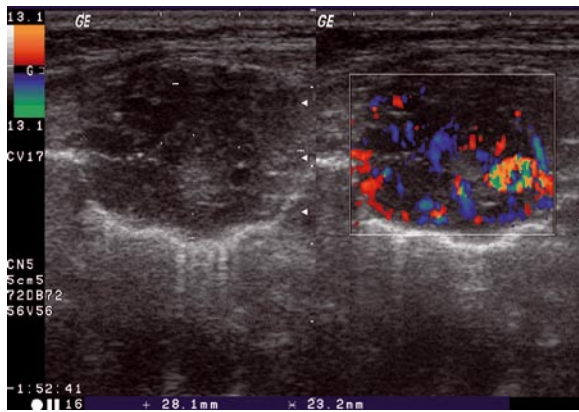

■ Fig. 2.21 Multiple myeloma with typically strong vascularization. The diagnosis was established by sonography-guided biopsy



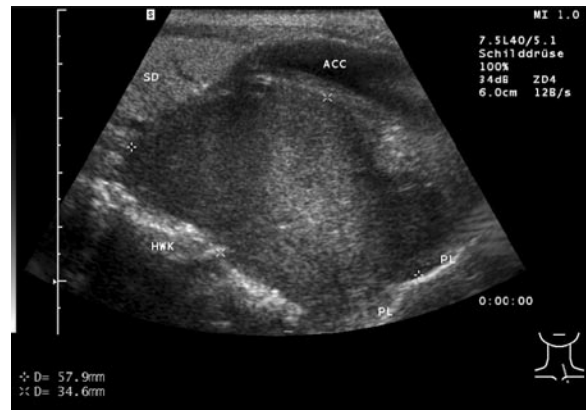

■ Fig. 2.22 Lung carcinoma growing into the upper aperture of the thorax. ACC a. carotis communis



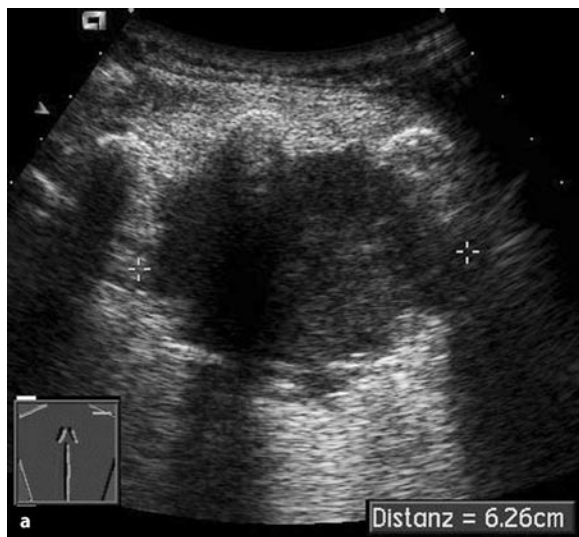

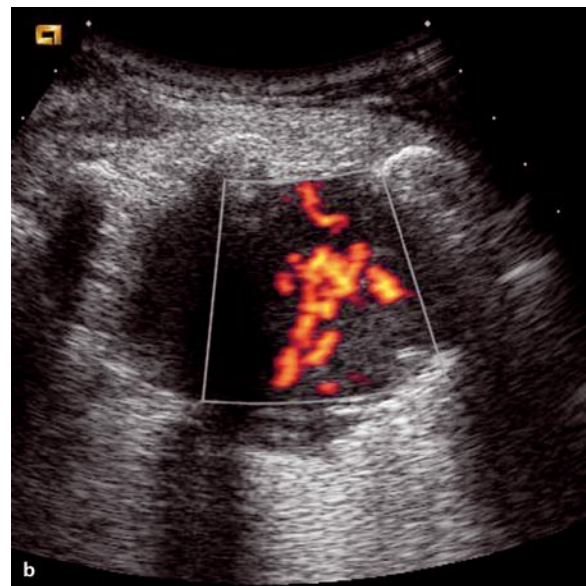

■ Fig. 2.23 a Epidermoid carcinoma at the right apex of the lung, in dorsal location, invading the chest wall. b Irregular vascularization pattern—vascular inferno

2.3 Summary

Visualization of lymph nodes and cautious assessment of the malignant or benign nature of a lesion is an important indication for sonography of the chest wall. All ambiguous lesions in the chest wall are well accessible to sonography-guided aspiration for histological confirmation of the diagnosis, if such confirmation is required for therapy. The risk of aspiration is very low owing to the favorable location of the lesions. Once malignancy has been proven, the progression of chest wall lesions under therapy can be monitored.

Fractures of the ribs as well as the sternum can be visualized well by sonography. Fracture diagnosis by sonography is not only much more sensitive than with conventional X-rays but also allows accompanying soft-tissue lesions, hematomas and pleural effusions to be detected rapidly and reliably.

References

- Bitschnau R, Gehmacher O, Kopf A, Scheier M, Mathis G (1997) Ultraschalldiagnostik von Rippen- und Sternumfrakturen. *Ultraschall Med* 18:158–161

- Bruneton JN, Caramella E, Aubanel D, Hery M, Ettore F, Boubilil JL, Picard L (1984) Ultrasound versus clinical examination for axillary lymph node involvement in breast cancer. *Ultrasound* 153:297
- Bruneton JN, Caramella E, Hery M, Aubanel D, Manzano JJ, Picard L (1986) Axillary lymph node metastases in breast cancer: preoperative detection with US. *Radiology* 158:325–326
- Chang DB, Yuan A, Yu CJ, Luh KT, Kuo SH, Yang PC (1994) Differentiation of benign and malignant cervical lymph nodes with color doppler sonography. *AJR Am J Roentgenol* 162:965–968
- Dubs-Kunz B (1992) Sonographische Diagnostik von Rippenfrakturen. In: Anderegg A, Despland P, Henner H, Otto R (eds) *Ultraschalldiagnostik '91*. Springer, Berlin, pp 268–273
- Dubs-Kunz B (1996) Sonography of the chest wall. *Eur J Ultrasound* 3:103–111
- Fenkl R, v Garrel T, Knappler H (1992) Diagnostik der Sternumfraktur mit Ultraschall—eine Vergleichsstudie zwischen Radiologie und Ultraschall. In: Anderegg A, Despland P, Henner H, Otto R (eds) *Ultraschalldiagnostik '91* Springer, Berlin, pp 274–279
- Friedrich RE, Volkenstein RJ (1994) Diagnose und Repositionskontrolle von Jochbogenfrakturen. *Ultraschall Med* 15:213–216
- Fultz PJ, Feins RH et al (2002) Detection and diagnosis of nonpalpable supraclavicular lymph nodes in lung cancer at CT and US. *Radiology* 222:245–251
- Griffith JF, Rainer TH, Ching AS, Law KL, Cocks RA, Metreweli C (1999) Sonography compared with radiography in revealing acute rib fracture. *AJR Am J Roentgenol* 173:1603–1609
- Gritzmann N, Grasl MC, Helmer M, Steiner E (1990) Invasion of the carotid artery and jugular vein by lymph node metastases: detection with sonography. *AJR Am J Roentgenol* 154:411–414
- Hergan K, Amann T, Oser W (1994) Sonopathologie der Axilla: Teil II. *Ultraschall Med* 15:11–19
- Hergan K, Haid A, Zimmermann G, Oser W (1996) Preoperative axillary sonography in breast cancer: value of the method when done routinely. *Ultraschall Med* 17:14–17
- Leitgeb N, Bodenteich A, Schweighofer F, Fellinger M (1990) Sonographische Frakturdiagnostik. *Ultraschall Med* 11:206–209
- Mariacher Gehler S, Michel BA (1994) Sonography: a simple way to visualize rib fractures (letter). *AJR Am J Roentgenol* 163:1268
- Mathis G (1997) Thoraxsonographie—Part I: chest wall and pleura. *Ultrasound Med Biol* 23:1141–1153
- Riebel T, Nasir R (1995) Sonographie geburtstraumatischer Extremitätenläsionen. *Ultraschall Med* 16:196–199
- Sakai F, Sone S, Kiyono K et al (1990) High resolution ultrasound of the chest wall. *Fortschr Röntgenstr* 153:390–394
- Suzuki N, Saitoh T, Kitamura S (1993) Tumor invasion of the chest wall in lung cancer: diagnosis with US. *Radiology* 187:39–42
- Tschammler A, Ott G, Schang T, Seelbach-Goebel B, Schwager K, Hahn D (1998) Lymphadenopathy: differentiation of benign from malignant disease—color Doppler US assessment of intranodal angioarchitecture. *Radiology* 208:117–123
- Tschammler A, Beer M, Hahn D (2002) Differential diagnosis of lymphadenopathy: power Doppler vs color Doppler sonography. *Eur Radiol* 12:1794–1799
- van Overhagen H et al (2004) Metastases in supraclavicular lymph nodes in lung cancer: assessment with palpation, US and CT: *Radiology* 232:75–80
- Walz M, Muhr G (1990) Sonographische Diagnostik beim stumpfen Thoraxtrauma. *Unfallchirurg* 93:359–363
- Wischofer E, Fenkl R, Blum R (1995) Sonographischer Nachweis von Rippenfrakturen zur Sicherung der Frakturdiagnostik. *Unfallchirurg* 98:296–300
- Wüstner A, Gehmacher O, Hämmerle S, Schenkenbach C, Häfele H, Mathis G (2005) Ultraschalldiagnostik beim stumpfen Thoraxtrauma. *Ultraschall Med* 26:285–290