

Tracheostomy 30

Tarik Kirat, Federico Perez, Gilberto Alemar, and Emanuele Lo Menzo

Preference Card

- Shiley tracheostomy tube
- 15- and 11-blade scalpel
- Electrocautery
- Self-retained retractor
- 2-silk suture on SH needle
- · Three limb trachea spreader

Patient Positioning

- The patient is placed in supine position.
- Extend the patient's neck, and elevate patient's shoulders on a small roll exposing more of the upper trachea.
- Avoid overextension of the neck.
- Prep the skin from the chin to below the clavicles sterilely.
- Place sterile drapes creating an opening from hyoid cartilage to the suprasternal notch.
- ChloraPrep is used as skin preparation.
- · Maximum sterile barrier is used.

Nodal Points

Evaluation and Incision

Evaluate the landmarks of larynx, trachea, and the thickness of the soft tissue.

T. Kirat \cdot F. Perez \cdot G. Alemar

Department of General Surgery, Cleveland Clinic Florida,

Weston, FL, USA

e-mail: kirath@ccf.org; perezf@ccf.org; alemarg@ccf.org

E. Lo Menzo (⊠)

The Bariatric and Metabolic Institute, Digestive Disease Institute, Weston, FL, USA

Department of General Surgery, Cleveland Clinic Florida, Weston, FL, USA

e-mail: lomenze@ccf.org

- Based on this evaluation, select the appropriate size and type of tracheostomy tube.
- Make sure that more than one size tracheostomy tube is available in the room.
- Make a 3 cm horizontal incision using a 15-blade scalpel at the half point between the cricoid cartilage and suprasternal notch (Fig. 30.1).
- Proceed with the dissection through the platysma until the midline raphe between the strap muscles is identified.
- Ligate with 2-0 silk suture the aberrant anterior jugular veins and smaller vessels if needed.
- Separate the strap muscles and retract laterally, exposing the pretracheal fascia and the thyroid isthmus (Fig. 30.2).
- Divide the thyroid isthmus using electrocautery.
- If isthmus was not divided, retract the thyroid cranially to gain access to the trachea.
- Continue blunt dissection longitudinally through the pretracheal fascia.

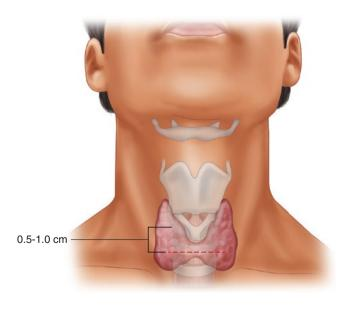

Fig. 30.1 Make a 3 cm horizontal incision using a 15-blade scalpel at the half point between the cricoid cartilage and suprasternal notch

Tracheostomy

- Deflate the cuff of the endotracheal tube, and place tracheal hooks between cricoid cartilage and first tracheal ring.
- · Inflate the cuff.
- Make a horizontal incision using an 11-blade scalpel between second and third cartilage anteriorly from 10 o'clock to 2 o'clock position (Fig. 30.3).
- Avoid making too big opening, if you create flaps.
- See endotracheal tube via the opening with the cuff below the stoma site, then deflate the cuff, and withdraw the endotracheal tube above the incision.
- Dilate the incision with tracheal spreader; leave the spreader in place to facilitate insertion.

Placement of the Tracheostomy Tube and Confirm Positioning

- Lubricate the tip of the tracheostomy tube.
- Place the tracheostomy tube into the lumen (Fig. 30.4).
- Remove the tracheostomy tube cannula.
- Inflate the cuff.
- Connect the tracheostomy tube to an airway circuit and ventilate the patient.
- Using CO2 monitor, listening the breath sounds and checking the pressure of ventilation, make sure that position of tracheostomy tube is correct, that the tube is not kinked or too long, and that ventilation is effective.

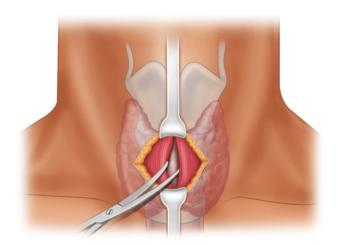

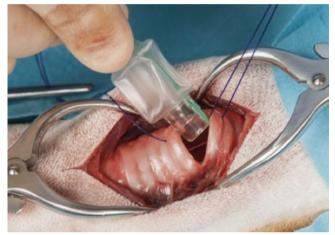

Fig. 30.4 Place the tracheostomy tube into the tracheal lumen

Fig. 30.2 Separate the strap muscles and retract laterally, exposing the pretracheal fascia and the thyroid isthmus

Fig. 30.3 Make a horizontal incision using an 11-blade scalpel between second and third cartilage anteriorly from 10 o'clock to 2 o'clock position

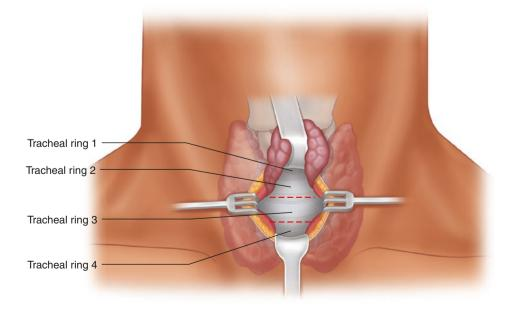

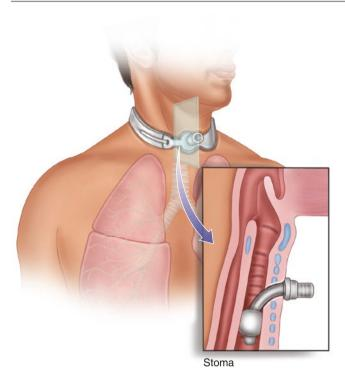

Fig. 30.5 Secure tracheostomy in place

Hemostasis and Closure

- Remove the endotracheal tube, hooks, and retractors.
- Close the skin if the incision is too big.
- Suture the tracheostomy tube to the skin using 2-0 silk.
- Place gauze between skin and tracheostomy tube to protect the skin.
- Further secure the tracheostomy tube with a collar strap (Fig. 30.5).

Pitfalls and Pearls

- For all intubated patients in the intensive care unit, always consider tracheostomy as a long-term solution.
- Review the anatomy of the neck before starting the procedure as bleeding can make it more difficult to complete.
 This can also be facilitated by staying in the midline as much as possible.
- Using a bronchoscope can facilitate visualization and ensure correct placement if needed

144 T. Kirat et al.

Access Reader Checklist Appendix

✓ READER CHECKLIST **Tracheostomy**

PREFERENCE CARD

▶ Instruments

- _Shiley tracheostomy tube
- 15 and 11 blade scalpel
- _Electrocautery
- Self retained retractor
- _Three limb trachea spreader

▶ Sutures

__2-silk suture on SH needle

PATIENT POSITIONING/ OPERATING ROOM SETUP

▶ Patient Positioning

- Patient is placed in supine position
- Extend patient's neck and elevate patient's shoulders on small roll exposing more of upper trachea
- Avoid over extension of neck
- Prep skin from chin to below clavicles sterilely
- _Place sterile drapes creating opening from hyoid cartilage to suprasternal notch
- ChloraPrep used as skin preparation
- __Maximum sterile barrier used

✓ NODAL POINTS

► Evaluation and Incision

- _Evaluate landmarks of larynx, trachea and thickness of soft tissue
- Based on this evaluation, select appropriate size and type of tracheostomy tube
- Make sure more than one size tracheostomy tube available
- _Make 3-cm horizontal incision using15-blade scalpel at half point between cricoid cartilage and suprasternal notch
- Proceed with dissection through platysma until midline raphe between strap muscles identified
- Ligate with 2-0 silk suture aberrant anterior jugular veins and smaller vessels, if needed
- Separate strap muscles and retract laterally, exposing pretracheal fascia and thyroid isthmus
- Divide thyroid isthmus using electrocautery
- _If isthmus was not divided, retract thyroid cranially to gain access to trachea
- Continue blunt dissection longitudinally through pretracheal fascia

▶ Tracheostomy

- Deflate cuff of endotracheal tube and place tracheal hooks between cricoid cartilage and 1st tracheal ring
- Make horizontal incision using 11-blade scalpel between 2nd and 3rd cartilage anteriorly from 10 o'clock to 2 o'clock
- Avoid making too big opening, if flaps are created
- View endotracheal tube via opening with cuff below stoma site
- Deflate cuff and withdraw endotracheal tube above incision
- Dilate incision with tracheal spreader
- Leave spreader in place to facilitate insertion

▶ Placement of Tracheostomy Tube and Confirm Positioning

- Lubricate tip of tracheostomy tube
- Place tracheostomy tube into lumen
- Remove tracheostomy tube cannula
- Inflate cuff
- _Connect tracheostomy tube to airway circuit and ventilate patient
- _Using CO2 monitor, listening to breath sounds and checking pressure of ventilation, make sure that position of tracheostomy tube correct: tube is not kinked or too long and ventilation is

► Hemostasis and Closure

- Remove endotracheal tube, hooks and retractors
- __Close skin if incision is too big
- _Suture tracheostomy tube to skin using 2-0 silk
- _Place gauze between skin and tracheostomy tube to protect
- __Further secure tracheostomy tube with collar strap