

Chapter 15 Medical Therapy in Stricturing Inflammatory Bowel Diseases

Damien Soudan and Yoram Bouhnik

Abstract Both, Crohn's Disease (CD) and Ulcerative Colitis (UC) may be complicated by the occurrence of strictures. They appear in 50% of patients after 20 years of CD evolution, but are less common in UC. The management of stricturing inflammatory bowel diseases has long been based on surgery and steroid therapy. In recent years and due to the advent of biologics, medical therapy has been increasingly used. Based on their clinical experience, physicians should be able to determine stricture features and patient characteristics to make the best tailored therapeutic decision. Anti-tumor necrosis factor (TNF) antibodies are currently the most effective drugs available in specific cases of stricturing CD.

Keywords Fibrostenoting IBD \cdot Anti-TNF \cdot Infliximab \cdot Adalimumab \cdot Prevention \cdot Cancer \cdot Crohn's disease \cdot Ulcerative colitis

Abbreviations

CD	Crohn's Disease
CDAI	Crohn's Disease Activity Index
CDEIS	Crohn's Disease Endoscopic Index Score
ECM	Extracellular Matrix
HBI	Harvey Bradshaw Index
IBD	Inflammatory Bowel Diseases
OR	Odds Ratio
SES-CD	Simple Endoscopic Score in Crohn's Disease
TNF	Tumor Necrosis Factor
UC	Ulcerative Colitis
UCEIS	Ulcerative colitis endoscopic index of severity

D. Soudan \cdot Y. Bouhnik (\boxtimes)

Gastroentérologie, MICI et Assistance Nutritive, PMAD—DHU UNITY—CRI UMR 1149 Inserm—Labex Inflamex, Université Paris Diderot Hôpital Beaujon, APHP, Clichy, France e-mail: yoram.bouhnik@aphp.com

[©] Springer International Publishing AG, part of Springer Nature 2018

F. Rieder (ed.), Fibrostenotic Inflammatory Bowel Disease, https://doi.org/10.1007/978-3-319-90578-5_15

15.1 Introduction

Inflammatory bowel diseases (IBD) are chronic relapsing disorders resulting in structural bowel damage over time. Both Crohn's disease (CD) and ulcerative colitis (UC) may be complicated by chronic inflammatory mechanisms triggering excessive extracellular matrix (ECM) production [1, 2]. The accumulation of collagenrich ECM (fibrosis) in the intestinal wall leads to a narrowing of the gut lumen diameter and results in stenosis up to the point of occlusion [3]. Strictures are more common in CD, with an incidence of about 50% after 20 years of disease evolution [4]. Stricturing UC is less common, with a frequency ranging between 1.5% and 11.2% [5]. A prevalence of colonic strictures of 2.4% has been reported in IBD in a large retrospective study and colonic strictures appeared to be an independent risk factor for adenocarcinoma in the IBD population (OR = 8.42; CI_{95%} [3.85-16.79]) [6]. In this study, 80% of adenocarcinomas where located in the stricture site, a meticulous pathological assessment of the entire colonic mucosa is therefore essential, especially in stricturing IBD. The management of fibrostricturing IBD has for long been empirically based on surgery or endoscopy, and medical therapy was limited to steroids and bowel rest. Since the advent of biologics, the place of medical therapy has evolved in this clinical scenario.

15.2 Stricturing IBD: A Multifaceted Disease for Clinicians

15.2.1 Stricturing IBD

In clinical practice, the term "stricturing IBD" includes various diseases. There is no consensual definition for this condition and clinical study criteria, mainly used for the small bowel, vary from localized luminal narrowing to luminal narrowing and bowel wall thickening with pre-stricture dilation and the presence of obstructive symptoms [7–9]. A dilation of the upstream tract seems to be the most rigorous definition but it remains limited.

15.2.2 Stricturing CD

European guidelines define stricturing CD as a localized, persistent narrowing, whose functional effects may be apparent from prestenotic dilation, and include obstructive symptoms (EL5) [10]. In the Montreal classification, the B2 phenotype corresponds to intestinal strictures. It is important to keep in mind that the B3 phenotype corresponding to fistulizing intestinal disease is associated with intestinal strictures in more than 80% of cases so that stricturing CD is the most common complication of CD [11, 12]. Ileal stricture is the most common location due to

possibly due to location of inflammation and its narrow luminal diameter; 20% of fibrostenotic CD only affect the colon, and about 10% affect the upper tract [13, 14]. The prevalence of multifocal small bowel strictures has been estimated at 28.8% in a multicentric prospective cohort study conducted in B2 patients [15].

Stricturing CD may be diagnosed during an *endoscopic* procedure and is defined by a luminal narrowing, impossible or difficult to pass with an adult endoscope assessed using the CDEIS [16]. The SES-CD describes 3 groups of stricturing lesions with increasing significance: single passable narrowing (grade 1), multiple passable narrowing (grade 2) or impossible to pass (grade 3) [17]. Ileo-colonoscopy is recommended for the detection of colonic or ileal strictures.

Cross-sectional imaging (Magnetic resonance enterography (MRE) or CT enterography) is required in all cases of passable or non-passable strictures to assess their features and associated lesions. One study has suggested the superiority of enteroclysis in the diagnosis of low-grade stenosis [18]. The Lemann Index [19] allows defining stricturing lesions into three groups as a wall thickening <3 mm or segmental enhancement without prestenotic dilation (grade 1) or a wall thickening \geq 3 mm or mural stratification without prestenotic dilation (grade 2) or a stricture with prestenotic dilation (grade 3). MRE is helpful to use another usual classification based on the discrimination between inflammatory, fibrotic or mixed narrowing (cf. Chap. 14) [20]. Predominantly inflammatory strictures are more likely to resolve through the use of anti-inflammatory drugs via edema resorption [21] but the distinction between inflammatory and fibrotic strictures, based on imaging criteria, is more theoretical than reflecting reality. A pathological study has shown that CD patients who undergo surgery for obstructive symptoms have mixed histopathological findings of inflammation, fibrosis and muscle hypertrophy [22]. It has also been shown and confirmed that inflammation was positively correlated with fibrosis in stenotic CD [23, 24].

Another definition of stricturing CD is a *capsule endoscopic retention* event. That is why in patients with small bowel CD capsule examination should be preceded by patency capsule [25]. The definition of retention is the capsule staying in the small bowel for longer than 2 weeks after ingestion, which may require endoscopic or surgical removal. It has been reported to occur from 0 to 13% of all examinations [26, 27]. Thus, patency capsule is required in patient with suspected intestinal stricture. If there is no impediment of patency progression, patency capsule should have passed out of the body within 30 h or observed in the colon on a radiograph or CT scan at least 30 h after being swallowed. All other cases are not considered patent and capsule endoscopy is contraindicated. Patency capsule retention is not specific for stricturing IBD, many other disease can cause retention such as tumors, larges polyps, radiation therapy, long-term use of nonsteroidal antiinflammatory drugs (NSAIDs) [28]. In a CD population, capsule endoscopy retention occurs in 13%, while it occurs in 1.6% in a suspected CD population [27]. The sensitivity of patency capsule for detecting significant small bowel stricture is superior to other examinations [29, 30]. Positive predictive value of the patency capsule examination for detection of severe intestinal strictures vary from 44 to 62% [31, 32].

Clinically, symptoms of stricturing CD may range from highly symptomatic (Konïg syndrome caused by incomplete obstruction of small bowel, includes abdominal pain related to meal, constipation alternating with diarrhea, meteorism, gurgling sounds (hyper-peristalsis) on auscultation (especially in the right iliac fossa), and abdominal distension [33] to mildly symptomatic or asymptomatic. In case of asymptomatic strictures, it is essential to ensure that patients are on a normal diet, due to adaption of their diet based on stricture symptoms. In our practice, it is uncommon since patients usually are on a low-fiber diet, except in case of long-lasting strictures. Patients that adapt nutritional habits such as a low-residue or low-fiber diet, become secondarily asymptomatic. Because of its larger bowel diameter, a colonic stricture may remain asymptomatic, whereas a duodenal or ileal stricture may early be sub occlusive.

It is of note that there is a poor correlation between stricture symptoms and severity. Indeed, in a retrospective study including patients with long colonic CD strictures (6-cm length, $Q_{25-75\%}$ [4–10 cm]) who underwent surgery, 27% of patients were asymptomatic [34]. The clinical scores commonly used in CD based on stool frequency such as the Crohn's disease activity index (CDAI) [35] or Harvey Bradshaw Index (HBI) [36] are not adapted to monitor patients with stricturing CD. A small bowel narrowing may lead to sub occlusion with reduced stool number while a colonic stricture may lead to chronic diarrhea in addition to the inflammatory activity of the disease. There is no validated score to monitor symptomatic stricturing disease. The use of a specific score referred to as CDOS (Crohn's Disease Obstructive Score) based on symptoms related to bowel strictures (obstructive pain, nausea, vomiting, dietary restriction and occlusion) developed empirically in the CREOLE cohort study [15] has been suggested, but this score has not yet been validated.

Finally, before considering medical therapy in stricturing CD, stricture location, diameter, length (\pm 5 cm [37]) and shape (a major angulation make endoscopic dilatation difficult or impossible) should be investigated. Other factors should be considered, including a distinct pathogenesis of anastomotic strictures that may be explained by a locally reduced vascular flow, high luminal pressure and bacterial stasis [38]. These parameters may impact the efficacy of medical therapy. Abscess and fistula may be more likely to occur in areas with high pressure, upstream of a stricture. The positive value of fistula to predict stricture has previously been shown to be 86.2% [39].

15.2.3 Stricturing UC

Stricturing UC should be separately considered, because of the high rate of dysplasia- or cancer-related stenosis. Patients with stricturing UC have a longer disease duration than those with non-stricturing UC [40]. ECCO guidelines recommend to perform a careful pathological assessment, complete colonoscopy or if impossible CT or MRI colonography [41]. The definition of stricturing UC has not been clearly characterized. A fixed narrowing of the colonic lumen excluding an obvious polypoid lesion is the most accepted definition in the literature. Both the UCEIS and endoscopic Mayo score do not allow grading strictures as a severity indicator [42, 43]. In most cases, colonic stricture is pauci- or asymptomatic. Symptomatic strictures are more likely to be malignant according to former studies based on mixed stricture definitions (colonoscopy or Barium Enema) [28, 29].

The prevalence of strictures in UC is underestimated and only old data are available. It varies from 0.4% [44] to 11.2% [45] depending on the definition. A large retrospective study including 1156 consecutive UC patients has shown that 59 (5%) patients had a stricturing disease and 9 (0.7%) patients had multiple strictures [5]. Among the 70 strictures, 17 (24%) were malignant. Three features were found to be associated with the presence of a malignant stricture: disease duration >20 years (61% risk of malignancy *versus* 0% if the disease duration was <10 years), location proximal to the splenic flexure (86% risk of malignancy *versus* 47 and 10% in the sigmoid and rectum) and obstructive symptoms. Among all strictures reported in the literature, 70–100% appear to be benign [5, 30, 31]. The rectal location seems to be the most common, and proximal strictures appear to be more often malignant.

It should be mentioned that there is an increased risk of dysplasia or cancer in case of colonic stricturing IBD. In a large retrospective study, an incidence of dysplasia or cancer in IBD colonic strictures (after surgery and dysplasia-free preoperative biopsies) of 3.5% has been reported (2.4% for CD and 10% for UC) [34].

15.3 Towards a Tailored Strategy

In IBD, one of the major challenges is to identify predictors for medical or nonmedical therapy failure. To clearly determine the place of medical therapy in stricturing CD, it is important to define the clinical situations that can obviously not be medically treated: complete occlusion despite IV steroid course, bowel rest, IV fluids, and nasogastric tube require intestinal resection. A prestenotic dilation or local complications (abscess, fistula or peritonitis) are also usual surgical indications. A recent retrospective study including 221 subjects aimed to identify factors that predicted surgery within 2 years of hospitalization for CD, to guide medical versus surgical management decisions[46]. Multivariate modeling demonstrated small bowel dilation >35 mm (hazard ratio, 2.92; 95% confidence interval, 1.73-4.94) and a platelet: albumin ratio ≥ 125 (hazard ratio, 2.13; 95% confidence interval, 1.15– 3.95) to predict surgery. The complications of surgical resection mainly include postoperative morbidity, the risk of transient stoma up to one third of patients and the high rate of postoperative surgical recurrence (44% at 10 years) [47]. Both British, American and European guidelines recommend endoscopic dilation (ED) in case of short (≤ 4 cm) symptomatic strictures, but surgery in case of longer strictures in addition to optimal medical systemic therapy [10, 12, 48, 49].

Type of	Strictures that should be considered for	Strictures that should be considered		
stricturing IBD	medical therapy	for surgical therapy		
Stricturing Crohn's disease	Clinical features and patient characteristics – Previous resection/short bowel syndrome – Current smoking – Naive to anti-TNF – Severe nutritional impairment – Short history of obstructive symptoms <i>Morphological features</i> – Multifocal strictures – Very long stricture (>40 cm) – Presence of inflammation (late contrast enhancement) – Limited dilation of the upstream tract (≤35 mm) – Absence of complex fistula <i>Histological features</i> Absence of dysplasia or adenocarcinoma	 Clinical features and patient characteristics No risk of short bowel syndrome Previous failure of anti-TNF Long history of obstructive symptoms Low risk of postoperative recurrence Morphological features Single stricture Limited stricture (<40 cm) Predominant fibrotic stricture Large dilation of the upstream tract (>35 mm) Presence of complex fistula, abscess Histological features Presence of dysplasia or adenocarcinoma 		
Stricturing ulcerative colitis	Clinical features and patient characteristics – Asymptomatic – Disease duration <20 years – Naive to anti-TNF Morphological features – Complete colonoscopy with careful biopsies throughout the colon – Single lesion – Absence of polypoid lesion – Rectal or sigmoid stricture Histological features – Absence of dysplasia or cancer	Clinical features and patient characteristics – Disease duration >20 years – Symptomatic – Previous failure of anti-TNF <i>Morphological features</i> – Proximal (before splenic flexure) – Non-passable, incomplete colonoscopy – Multifocal lesion <i>Histological features</i> – Presence of dysplasia or cancer		

Table 15.1 Parameters to be considered for stricturing IBD management

In other cases, the decision may be more difficult and clinicians need to be aware of the specific context. Previous resection, current smoking and penetrating disease are independent risk factors for postoperative recurrence, and should lead to initiation of medical therapy. A recent prospective cohort has shown that administering an anti-TNF therapy during the last 6 months before ileocecal resection increased the risk of postoperative morbidity [50]. These data stress the importance of implementing a tailored strategy (Table 15.1).

15.4 Medical Therapy in Fibrostricturing IBD

No specific anti-fibrotic drugs are currently available for treating the digestive tract [2]. Clinical trials assessing the efficacy of medical therapy on fibrosis-related UC strictures are lacking. Most publications are focused on CD.

15.4.1 Steroids

The effects of corticosteroids on fibrosis are unclear. Indeed, in in vitro studies, they have been shown to induce procollagen expression in human intestinal myofibroblasts [51]. On the other hand, a decreased procollagen expression has been reported with dexamethasone administration in animal models [45]. The indications of systemic steroid therapy are limited to brief (60 mg/day methylprednisolone for 5–7 days) IV bolus in symptomatic inflammatory strictures as a "therapeutic test" to induce clinical remission [52]. A former study has provided data on steroid infusions during occlusion due to small bowel strictures in 26 CD patients. Occlusion resolved within 72 h in 96% of cases, but 75% of patients experienced re-occlusion [53]. Corticosteroids have been shown to be an independent risk factor for postoperative morbidity as well as severe nutritional impairment and perforation [54, 55]. Using corticosteroids has been shown to be associated with intestinal stricture, or obstructive symptoms in the TREAT registry, as well as an ileal location and disease duration [56]. The long-term use of steroids should be avoided due to serious adverse events, and their known inability to induce mucosal healing, a condition necessary to prevent evolution to a fibrostricturing phenotype [57]. Intralesional injections of steroids did not seem to have a major impact on endoscopic dilation outcomes despite promising results in small case reports [58].

15.4.2 5-ASA

There is no evidence to support the use of 5-aminosalycilates (mesalamine) as a therapeutic agent or in the prevention of transmural stricturing CD [10]. Overall, in a meta-analysis, Hanauer and Strömberg have shown in CD that mesalamine may slightly reduce the CDAI with no clinical significance [59].

15.4.3 Purine Analogs

A prospective randomized study including 72 sub occlusive patients with ileal CD stricture, responding to IV steroids has compared the efficacy of mesalamine *versus* azathioprine 2–3 mg/kg [60]. The rate of rehospitalization-free survival was significantly higher in the azathioprine groups than in the mesalamine group, especially at 1 year. Among the 36 patients with azathioprine, the mean time to rehospitalization was 27 ± 10.4 months (*vs.* 18 ± 10.7 with mesalamine), 38.9% were admitted for occlusion and 22.2% for intestinal resection. There are not enough data available to support the use of purine analogs alone in stricturing CD.

Using azathioprine or 6-mercaptopurine has been shown to induce complete or partial mucosal healing of inflammatory ileitis following resection [61] and to delay clinical and endoscopic fibrostricturing recurrence after surgery [62]. Unexpectedly, the early prescription of thiopurines in naive patients did not change the rate of stricture occurrence or the frequency of surgical interventions [63]. More recently,

the POCER study has provided information about the post-operative medical strategy to be used to prevent CD recurrence. In the population with a high risk of recurrence (i.e. current smokers, previous resection and penetrating disease), purine analogs were prescribed in addition to metronidazole in the first 3 months after resection, and in case of intolerance, adalimumab was initiated. After 6 months, the most advanced forms of the disease (i3, i4 including stricture) were found in 8% of patients in the thiopurine group *vs.* 4% in the adalimumab group. Purine analogs did not appear to be the best medical therapy to prevent fibrostenoting CD.

15.4.4 Methotrexate

There is no specific data on the efficacy of methotrexate in fibrostricturing CD used either as a therapeutic or preventive agent. What is known is that mucosal healing is less frequently achieved with methotrexate than with thiopurines or infliximab in CD [64].

15.4.5 Anti-TNFs

The last two decades have seen the advent of anti-TNFs in severe IBD. Does stricturing CD benefit from anti-TNF therapy? In the early twenty-first century, retrospective studies have reported a potentially increased risk of complete bowel obstruction when using infliximab in stricturing CD [65, 66]. In 2006, Lichtenstein et al. have reported that the use of infliximab was not associated with stricture occurrence [67]. Between 2003 and 2011, three uncontrolled studies have confirmed the finding that using anti-TNF α (infliximab, n = 3) is safe and effective in inflammatory stricturing CD. Most of these studies included small bowel strictures, and stricture definition was heterogeneous [7, 54, 56]. A randomized controlled trial has stressed the preventive effect of infliximab intravenous injection for anastomotic stricture relapse (0% vs. 30% for Rutgeerts i4 at 1 year) [68].

The CREOLE study, a large prospective interventional cohort study, has recently provided more information about the safety and efficacy of adalimumab in CD patients with symptomatic small bowel stricture [15]. Stricture was defined as a constant luminal narrowing associated with upstream dilation or obstructive symptoms. They were defined using a score specifically built for this trial, the CDOS, to show that all patients had a severe clinical obstruction. After week 24, the treatment was successful in 62/97 (64%) patients. Thirty-five patients failed to achieve success for the following reasons: 14 needed corticosteroids after week 8, two patients were switched to infliximab, 8 patients underwent an intestinal resection, 2 patients had an endoscopic dilation, 10 patients had a severe adverse effect leading to adalimumab discontinuation, 2 patients interrupted adalimumab treatment and 5 patients withdrew from the study (four were lost to follow-up, one withdrew consent). In 8 cases, the failure was due to multiple reasons. After a long follow-up (3.8 ± 0.1 years), 29% of patients were still under adalimumab with no need for surgery or endoscopic dilation. Among patients in whom treatment was successful at week 24, 21

underwent subsequent intestinal resection and $64.9 \pm 6.6\%$ of patients did not need surgery 4 years after inclusion. The predictive factors for treatment success were analyzed using a multivariate analysis showing that the use of immunosuppressive agents at the time of adalimumab initiation, the presence of obstructive symptoms for <5 weeks and a CDOS >4, a small bowel stricture length <12 cm, a maximum small bowel diameter proximal to stricture(s) of 18–29 mm, a marked improvement in the delayed phase and the absence of fistula had an independent predictive value for adalimumab success (Table 15.2). In other words, combotherapy (immunosuppressant + adalimumab) seems to be more effective on short, symptomatic, inflammatory strictures with a short period of evolution. The median time to intestinal resection in the whole cohort was 3.8 years (Fig. 15.1). Because of the need to better

	Coefficient	Odds ratio		Number of
Factor/group with a high success rate	estimate \pm SE	estimate	р	points
Immunosuppressant/yes	1.23 ± 0.62	3.42	0.040	1
CDOS/>4ª	1.25 ± 0.65	3.48	0.046	1
Duration of obstructive symptoms (week)/<5	1.79 ± 0.81	6.00	0.016	1
Length of stricture (cm)/<12	1.80 ± 0.67	6.04	0.0042	1
Maximum proximal diameter (mm)/[18–29]	1.99 ± 0.68	7.32	0.0013	1
T1 delayed enhancement intensity/severe	1.78 ± 0.66	5.92	0.0034	1
Fistula/no	1.55 ± 0.76	4.72	0.035	1

 Table 15.2
 Prognostic factors associated with a high success rate according to the CREOLE study

^aCDOS >4 is defined by daily mild to moderate obstructive pain with more than 3 days of associated nausea-vomiting, or severe obstructive pain during 1–7 days for the previous 8 weeks

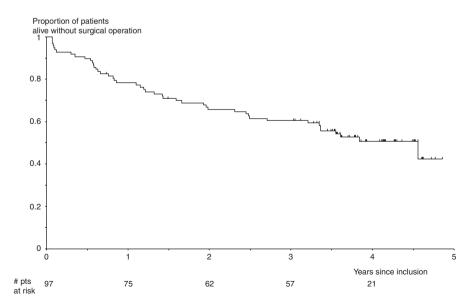

Fig. 15.1 Time to intestinal resection from inclusion in the 97 Crohn's disease patients with symptomatic small bowel stricture treated with anti-TNF (median follow-up \pm SE, 3.8 \pm 0.1 years, 46 resections were needed) [15]

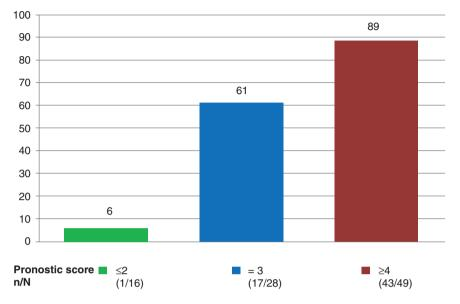

% Success

Fig. 15.2 Probability of success at week 24 in the 93 Crohn's disease patients withsymptomatic small bowel stricture(s) according to the clinicoradiological prognostic score [15]

determine in which patients' medical therapy will be successful, the authors have developed a prognostic score based on these parameters. Patients with a score of less than 3 points had a treatment success rate of 6% and in those with a score of at least 4 points, the treatment success rate was of 89% (Fig. 15.2).

15.4.6 Other Biologics

There are no specific data on the use of ustekinumab in stricturing CD. Symptomatic stricturing CD has been excluded from the UNITI studies [69]. The VICTORY consortium assessing vedolizumab use in a real-life setting in a CD population, included 118/212 (55.7%) patients with stricturing or penetrating CD, and after 12 months, resection was needed in 3 colonic and 2 small bowel strictures [70]. Mongersen (SMAD 7 antisense oligonucleotides) may restore TGF β 1 activity, leading to the inhibition of inflammatory pathways, and the resolution of enteritis in CD patients. TGF β 1 has also been shown to have profibrotic properties through stromal cell collagen stimulation [71]. In a phase I study, patients were closely monitored for the development of small bowel strictures by imaging and quantification of a fibrosis serological marker and no significant change was observed [72]. More data are

needed on the safety and efficacy of mongersen in stricturing IBD. However, phase 3 trials evaluating this drug in active CD patients were prematurely interrupted for lack of efficacy. No specific data are currently available on other biologics, such as janus kinase inhibitors, and fibrostricturing CD.

15.5 Other Measures

As in all chronic diseases, the medical treatment of stricturing IBD is not limited to pharmacological treatments. Medical therapy should always be based on a multimodal approach. ECCO guidelines recommend to treat patients with obstructive symptoms in the context of a multidisciplinary team (EL5) [73]. IBD are nutritional debilitating diseases and the intestinal narrowing worsens the nutritional impairment by increasing painful symptoms related to the alimentary bolus passage. In 2014, the British Dietetic Association has established guidelines for stricturing CD [74]. Oral or enteral nutritional supplementation may be required, especially in case of weight loss. Nutritional components that may cause a mechanical obstruction [e.g. fibrous parts of fruits and vegetables (skins, seeds, woody stalks), whole grains, nuts and seeds, gristle on meat, skin on meat or fish, edible fish bones] or food leading to excess gas production driving prestricturing pain should be excluded from the diet. Pre- or probiotics have been assessed in several studies but no obvious efficacy in maintaining remission or preventing or relieving stricturing IBD has been shown [66, 67, 75–77]. Current smoking worsens the clinical course and induces stricture occurrence in CD, reduces the therapeutic response, and is associated with post-surgical recurrence [78]. ECCO guidelines state that smoking is a risk factor for postoperative recurrence after resection or stricturoplasty for fibrostricturing CD (EL4) [73]. Therefore, all smoking patients with CD should be referred to a smoking cessation program (EL1) [10].

15.6 Conclusion

Medical therapy for stricturing IBD has recently become available. Anti-TNFs are currently the best molecules to be used in this context. Their administration implies the use of strict selection criteria to identify the best candidates and to balance the benefit-risk ratio with surgery. Further studies are needed to define the potential effect of other biologics in stricturing IBD. A major challenge for the coming years will be to identify a specific intestinal anti-fibrotic agent like those that are already available in skin healing [79], interstitial renal fibrosis [80], and systemic sclerosis [81].

References

- Gordon IO, Agrawal N, Goldblum JR, Fiocchi C, Rieder F. Fibrosis in ulcerative colitis: mechanisms, features, and consequences of a neglected problem. Inflamm Bowel Dis. 2014;20:2198–206.
- Rieder F, Zimmermann EM, Remzi FH, Sandborn WJ. Crohn's disease complicated by strictures: a systematic review. Gut. 2013;62:1072–84.
- 3. Speca S. Cellular and molecular mechanisms of intestinal fibrosis. World J Gastroenterol. 2012;18:3635.
- Cosnes J, Cattan S, Blain A, Beaugerie L, Carbonnel F, Parc R, Gendre J-P. Long-term evolution of disease behavior of Crohn's disease. Inflamm Bowel Dis. 2002;8:244–50.
- Gumaste V, Sachar DB, Greenstein AJ. Benign and malignant colorectal strictures in ulcerative colitis. Gut. 1992;33:938–41.
- Sonnenberg A, Genta RM. Epithelial dysplasia and Cancer in IBD strictures. J Crohns Colitis. 2015;9:769–75.
- Gasche C, Moser G, Turetschek K, Schober E, Moeschl P, Oberhuber G. Transabdominal bowel sonography for the detection of intestinal complications in Crohn's disease. Gut. 1999;44:112–7.
- Pallotta N, Barberani F, Hassan N-A, Guagnozzi D, Vincoli G, Corazziari E. Effect of infliximab on small bowel stenoses in patients with Crohn's disease. World J Gastroenterol. 2008;14:1885–90.
- Fiorino G, Bonifacio C, Peyrin-Biroulet L, et al. Prospective comparison of computed tomography enterography and magnetic resonance enterography for assessment of disease activity and complications in ileocolonic Crohn's disease. Inflamm Bowel Dis. 2011;17:1073–80.
- Gionchetti P, Dignass A, Danese S, et al. 3rd European evidence-based consensus on the diagnosis and management of Crohn's disease 2016: part 2: surgical management and special situations. J Crohns Colitis. 2017;11:135–49.
- 11. Silverberg MS, Satsangi J, Ahmad T, et al. Toward an integrated clinical, molecular and serological classification of inflammatory bowel disease: report of a Working Party of the 2005 Montreal World Congress of Gastroenterology. Can J Gastroenterol. 2005;19(Suppl A):5A–36A.
- 12. Paine E, Shen B. Endoscopic therapy in inflammatory bowel diseases (with videos). Gastrointest Endosc. 2013;78:819–35.
- Gasche C, Scholmerich J, Brynskov J, et al. A simple classification of Crohn's disease: report of the Working Party for the World Congresses of Gastroenterology, Vienna 1998. Inflamm Bowel Dis. 2000;6:8–15.
- Freeman HJ. Natural history and clinical behavior of Crohn's disease extending beyond two decades. J Clin Gastroenterol. 2003;37:216–9.
- Bouhnik Y, Carbonnel F, Laharie D, et al. Efficacy of adalimumab in patients with Crohn's disease and symptomatic small bowel stricture: a multicentre, prospective, observational cohort (CREOLE) study. Gut. 2017;67:53.
- 16. Mary JY, Modigliani R. Development and validation of an endoscopic index of the severity for Crohn's disease: a prospective multicentre study. Groupe d'Etudes Thérapeutiques des Affections Inflammatoires du Tube Digestif (GETAID). Gut. 1989;30:983–9.
- 17. Daperno M, D'Haens G, Van Assche G, et al. Development and validation of a new, simplified endoscopic activity score for Crohn's disease: the SES-CD. Gastrointest Endosc. 2004;60:505–12.
- Maccioni F, Bruni A, Viscido A, Colaiacomo MC, Cocco A, Montesani C, Caprilli R, Marini M. MR imaging in patients with Crohn disease: value of T2- versus T1-weighted gadoliniumenhanced MR sequences with use of an oral Superparamagnetic contrast agent. Radiology. 2006;238:517–30.
- 19. Pariente B, Mary J-Y, Danese S, et al. Development of the Lémann index to assess digestive tract damage in patients with Crohn's disease. Gastroenterology. 2015;148:52–63.e3.

- Herraiz Hidalgo L, Alvarez Moreno E, Carrascoso Arranz J, Cano Alonso R, Martínez de Vega Fernández V. [Magnetic resonance enterography: review of the technique for the study of Crohn's disease]. Radiologia. 2011;53:421–33.
- Schoepfer AM, Safroneeva E, Vavricka SR, Peyrin-Biroulet L, Mottet C. Treatment of fibrostenotic and fistulizing Crohn's disease. Digestion. 2012;86(Suppl 1):23–7.
- 22. Jacene HA, Ginsburg P, Kwon J, Nguyen GC, Montgomery EA, Bayless TM, Wahl RL. Prediction of the need for surgical intervention in obstructive Crohn's disease by 18F-FDG PET/CT. J Nucl Med. 2009;50:1751–9.
- 23. Zappa M, Stefanescu C, Cazals-Hatem D, et al. Which magnetic resonance imaging findings accurately evaluate inflammation in small bowel Crohn's disease? A retrospective comparison with surgical pathologic analysis. Inflamm Bowel Dis. 2011;17:984–93.
- 24. Rimola J, Planell N, Rodríguez S, et al. Characterization of inflammation and fibrosis in Crohn's disease lesions by magnetic resonance imaging. Am J Gastroenterol. 2015;110:432–40.
- 25. Delvaux M, Ben Soussan E, Laurent V, Lerebours E, Gay G. Clinical evaluation of the use of the M2A patency capsule system before a capsule endoscopy procedure, in patients with known or suspected intestinal stenosis. Endoscopy. 2005;37:801–7.
- 26. Cave D, Legnani P, de Franchis R, Lewis BS. ICCE consensus for capsule retention. Endoscopy. 2005;37:1065–7.
- Cheifetz AS, Kornbluth AA, Legnani P, Schmelkin I, Brown A, Lichtiger S, Lewis BS. The risk of retention of the capsule endoscope in patients with known or suspected Crohn's disease. Am J Gastroenterol. 2006;101:2218–22.
- Storch I, Barkin JS. Contraindications to capsule endoscopy: do any still exist? Gastrointest Endosc Clin N Am. 2006;16:329–36.
- 29. Zhang W, Han ZL, Cheng Y, Xu YZ, Xiao K, Li AM, Wang YD, Li Y, Liu SD. Value of the patency capsule in pre-evaluation for capsule endoscopy in cases of intestinal obstruction: evaluation of intestinal obstruction. J Dig Dis. 2014;15:345–51.
- Rondonotti E, Herrerias JM, Pennazio M, Caunedo A, Mascarenhas-Saraiva M, de Franchis R. Complications, limitations, and failures of capsule endoscopy: a review of 733 cases. Gastrointest Endosc. 2005;62:712–6.
- Yadav A, Heigh RI, Hara AK, et al. Performance of the patency capsule compared with nonenteroclysis radiologic examinations in patients with known or suspected intestinal strictures. Gastrointest Endosc. 2011;74:834–9.
- 32. Sawada T, Nakamura M, Watanabe O, et al. Clinical factors related to false-positive rates of patency capsule examination. Ther Adv Gastroenterol. 2017;10:589–98.
- Konig F. Die stricturirende Tuberculose des Darmes und ihre Behandlung. Langenbecks Arch Klin Chir Ver Dtsch Z Chir. 1892;34:65–81.
- 34. Fumery M, Pineton de Chambrun G, Stefanescu C, et al. Detection of dysplasia or cancer in 3.5% of patients with inflammatory bowel disease and colonic strictures. Clin Gastroenterol Hepatol. 2015;13:1770–5.
- Best WR, Becktel JM, Singleton JW, Kern F. Development of a Crohn's disease activity index. National Cooperative Crohn's Disease Study. Gastroenterology. 1976;70:439–44.
- 36. Harvey RF, Bradshaw JM. A simple index of Crohn's-disease activity. Lancet. 1980;1:514.
- 37. Bettenworth D, Gustavsson A, Atreja A, Lopez R, Tysk C, van Assche G, Rieder F. A pooled analysis of efficacy, safety, and long-term outcome of endoscopic balloon dilation therapy for patients with stricturing Crohn's disease. Inflamm Bowel Dis. 2017;23:133–42.
- Foster EN, Quiros JA, Prindiville TP. Long-term follow-up of the endoscopic treatment of strictures in pediatric and adult patients with inflammatory bowel disease. J Clin Gastroenterol. 2008;42:880–5.
- 39. Jürgens M, Brand S, Laubender RP, et al. The presence of fistulas and NOD2 homozygosity strongly predict intestinal stenosis in Crohn's disease independent of the IL23R genotype. J Gastroenterol. 2010;45:721–31.
- 40. Yamagata M, Mikami T, Tsuruta T, Yokoyama K, Sada M, Kobayashi K, Katsumata T, Koizumi W, Saigenji K, Okayasu I. Submucosal fibrosis and basic-fibroblast growth factor-positive neutrophils correlate with colonic stenosis in cases of ulcerative colitis. Digestion. 2011;84:12–21.

- 41. Magro F, Gionchetti P, Eliakim R, et al. Third European evidence-based consensus on diagnosis and management of ulcerative colitis. Part 1: definitions, diagnosis, extra-intestinal manifestations, pregnancy, cancer surveillance, surgery, and ileo-anal pouch disorders. J Crohns Colitis. 2017. https://doi.org/10.1093/ecco-jcc/jjx008.
- 42. Travis SPL, Schnell D, Krzeski P, et al. Developing an instrument to assess the endoscopic severity of ulcerative colitis: the Ulcerative Colitis Endoscopic Index of Severity (UCEIS). Gut. 2012;61:535–42.
- 43. Rutgeerts P, Sandborn WJ, Feagan BG, et al. Infliximab for induction and maintenance therapy for ulcerative colitis. N Engl J Med. 2005;353:2462–76.
- Edwards FC, Truelove SC. The course and prognosis of ulcerative colitis. III. Complications. Gut. 1964;5:1–22.
- De Dombal FT, Watts JM, Watkinson G, Goligher JC. Local complications of ulcerative colitis: stricture, pseudopolyposis, and carcinoma of colon and rectum. Br Med J. 1966;1:1442–7.
- 46. Stidham RW, Guentner AS, Ruma JL, Govani SM, Waljee AK, Higgins PDR. Intestinal dilation and platelet:albumin ratio are predictors of surgery in stricturing small bowel Crohn's disease. Clin Gastroenterol Hepatol. 2016;14:1112–1119.e2.
- 47. Bernell O, Lapidus A, Hellers G. Risk factors for surgery and postoperative recurrence in Crohn's disease. Ann Surg. 2000;231:38–45.
- 48. Terdiman JP, Gruss CB, Heidelbaugh JJ, Sultan S, Falck-Ytter YT, AGA Institute Clinical Practice and Quality Management Committee. American Gastroenterological Association Institute guideline on the use of thiopurines, methotrexate, and anti-TNF- α biologic drugs for the induction and maintenance of remission in inflammatory Crohn's disease. Gastroenterology. 2013;145:1459–63.
- 49. National Clinical Guideline Centre (UK). Crohn's disease: management in adults, children and young people. London: Royal College of Physicians; 2012.
- 50. OP027. Anti-tumour necrosis factor therapy is associated with increased risk of postoperative morbidity after surgery for ileocolonic Crohn's disease: outcome analysis in a prospective nationwide cohort of 592 patients conducted by the GETAID chirurgie group. J Crohns Colitis. 2016;10:S22–3.
- Graham MF, Willey A, Adams J, Diegelmann RF. Corticosteroids increase procollagen gene expression, synthesis, and secretion by human intestinal smooth muscle cells. Gastroenterology. 1995;109:1454–61.
- Irving PM, Gearry RB, Sparrow MP, Gibson PR. Review article: appropriate use of corticosteroids in Crohn's disease. Aliment Pharmacol Ther. 2007;26:313–29.
- Yaffe BH, Korelitz BI. Prognosis for nonoperative management of small-bowel obstruction in Crohn's disease. J Clin Gastroenterol. 1983;5:211–5.
- 54. Alves A, Panis Y, Bouhnik Y, Pocard M, Vicaut E, Valleur P. Risk factors for intra-abdominal septic complications after a first ileocecal resection for Crohn's disease: a multivariate analysis in 161 consecutive patients. Dis Colon Rectum. 2007;50:331–6.
- Yamamoto T, Allan RN, Keighley MR. Risk factors for intra-abdominal sepsis after surgery in Crohn's disease. Dis Colon Rectum. 2000;43:1141–5.
- Lichtenstein GR, Feagan BG, Cohen RD, Salzberg BA, Diamond RH, Chen DM, Pritchard ML, Sandborn WJ. Serious infections and mortality in association with therapies for Crohn's disease: TREAT registry. Clin Gastroenterol Hepatol. 2006;4:621–30.
- 57. Rutgeerts P, Vermeire S, Van Assche G. Mucosal healing in inflammatory bowel disease: impossible ideal or therapeutic target? Gut. 2007;56:453–5.
- Bharadwaj S, Fleshner P, Shen B. Therapeutic armamentarium for stricturing Crohn's disease: medical versus endoscopic versus surgical approaches. Inflamm Bowel Dis. 2015;21:2194–213.
- Hanauer SB, Strömberg U. Oral Pentasa in the treatment of active Crohn's disease: a metaanalysis of double-blind, placebo-controlled trials. Clin Gastroenterol Hepatol. 2004;2:379–88.
- 60. Chebli JMF. Effect of azathioprine or mesalazine therapy on incidence of re-hospitalization in sub-occlusive ileocecal Crohn's disease patients. Med Sci Monit. 2013;19:716–22.
- D'Haens G, Geboes K, Ponette E, Penninckx F, Rutgeerts P. Healing of severe recurrent ileitis with azathioprine therapy in patients with Crohn's disease. Gastroenterology. 1997;112:1475–81.

- 62. Peyrin-Biroulet L, Deltenre P, Ardizzone S, D'Haens G, Hanauer SB, Herfarth H, Lémann M, Colombel J-F. Azathioprine and 6-mercaptopurine for the prevention of postoperative recurrence in Crohn's disease: a meta-analysis. Am J Gastroenterol. 2009;104:2089–96.
- Cosnes J, Nion-Larmurier I, Beaugerie L, Afchain P, Tiret E, Gendre J-P. Impact of the increasing use of immunosuppressants in Crohn's disease on the need for intestinal surgery. Gut. 2005;54:237–41.
- 64. Laharie D, Reffet A, Belleannée G, Chabrun E, Subtil C, Razaire S, Capdepont M, de Lédinghen V. Mucosal healing with methotrexate in Crohn's disease: a prospective comparative study with azathioprine and infliximab. Aliment Pharmacol Ther. 2011;33:714–21.
- Vasilopoulos S, Kugathasan S, Saeian K, Emmons JE, Hogan WJ, Otterson MF, Telford GL, Binion DG. Intestinal strictures complicating initially successful infliximab treatment for luminal Crohn's disease. Am J Gastroenterol. 2000;95:2503.
- 66. Toy LS, Scherl EJ, Kornbluth A, Marion JF, Greenstein AJ, Agus S, Gerson C, Fox N, Present DH. Complete bowel obstruction following initial response to infliximab therapy for Crohn's disease: a series of a newly described complication. Gastroenterology. 2000;118:A569.
- 67. Lichtenstein GR, Olson A, Travers S, et al. Factors associated with the development of intestinal strictures or obstructions in patients with Crohn's disease. Am J Gastroenterol. 2006;101:1030–8.
- Regueiro M, Schraut W, Baidoo L, Kip KE, Sepulveda AR, Pesci M, Harrison J, Plevy SE. Infliximab prevents Crohn's disease recurrence after ileal resection. Gastroenterology. 2009;136:441–450.e1; quiz 716.
- 69. Sandborn W, Gasink C, Blank M, et al. O-001 a multicenter, double-blind, placebo-controlled phase3 study of ustekinumab, a human IL-12/23P40 mAB, in moderate-service Crohn's disease refractory to anti-TFNα: UNITI-1. Inflamm Bowel Dis. 2016;22(Suppl 1):S1.
- Dulai PS, Singh S, Jiang X, et al. The real-world effectiveness and safety of vedolizumab for moderate-severe Crohn's disease: results from the US VICTORY consortium. Am J Gastroenterol. 2016;111:1147–55.
- Di Sabatino A, Jackson CL, Pickard KM, et al. Transforming growth factor signalling and matrix metalloproteinases in the mucosa overlying Crohn's disease strictures. Gut. 2009;58:777–89.
- 72. Zorzi F, Calabrese E, Monteleone I, Fantini M, Onali S, Biancone L, Pallone F, Monteleone G. A phase 1 open-label trial shows that smad7 antisense oligonucleotide (GED0301) does not increase the risk of small bowel strictures in Crohn's disease. Aliment Pharmacol Ther. 2012;36:850–7.
- Rieder F, Latella G, Magro F, et al. European Crohn's and colitis organisation topical review on prediction, diagnosis and management of fibrostenosing Crohn's disease. J Crohns Colitis. 2016;10:873–85.
- 74. Lee J, Allen R, Ashley S, et al. British dietetic association evidence-based guidelines for the dietary management of Crohn's disease in adults. J Hum Nutr Diet. 2014;27:207–18.
- Holtmann M, Wanitschke R, Helisch A, Bartenstein P, Galle PR, Neurath M. [Anti-TNF antibodies in the treatment of inflammatory intestinal stenoses in Crohn's disease]. Z Gastroenterol. 2003;41:11–7.
- 76. Bouguen G, Trouilloud I, Siproudhis L, Oussalah A, Bigard M-A, Bretagne J-F, Peyrin-Biroulet L. Long-term outcome of non-fistulizing (ulcers, stricture) perianal Crohn's disease in patients treated with infliximab. Aliment Pharmacol Ther. 2009;30:749–56.
- Pelletier A-L, Kalisazan B, Wienckiewicz J, Bouarioua N, Soulé J-C. Infliximab treatment for symptomatic Crohn's disease strictures. Aliment Pharmacol Ther. 2009;29:279–85.
- Nos P, Domènech E. Management of Crohn's disease in smokers: is an alternative approach necessary? World J Gastroenterol. 2011;17:3567–74.
- Samuel CS, Summers RJ, Hewitson TD. Antifibrotic actions of serelaxin new roles for an old player. Trends Pharmacol Sci. 2016;37:485–97.
- Boor P, Ostendorf T, Floege J. Renal fibrosis: novel insights into mechanisms and therapeutic targets. Nat Rev Nephrol. 2010;6:643–56.
- Varga J, Pasche B. Antitransforming growth factor-β therapy in fibrosis: recent progress and implications for systemic sclerosis. Curr Opin Rheumatol. 2008;20:720–8.