Chronic Abdominal Wall Pain: Diagnosis and Interventional Treatment

Samer Narouze

Chronic pain stemming from the abdominal wall is frequently overlooked or misdiagnosed as visceral pain, often leading to extensive diagnostic testing and unnecessary treatments.

Chronic abdominal wall pain (CAWP) has been diagnosed in up to 10 % of patients with abdominal pain referred to gastroenterologists. The peak incidence of CAWP is between the ages of 30 and 50 years and women are more likely to be affected than men [1-3].

Differential Diagnosis of Abdominal Wall Pain

Although the list of differential diagnosis can be very extensive (Table 18.1), the most important cause of CAWP is entrapment of a cutaneous branch of the lower (T7–T12) intercostal nerves, the so-called anterior cutaneous nerve entrapment syndrome (ACNES) [4].

Clinical Presentation and Diagnosis

CAWP is best diagnosed based on patient's history and a physical examination. An important finding is that the pain is usually well localized with point tenderness on palpation. On the contrary, visceral pain is usually more dispersed and poorly localized [5].

Carnett's test is the hallmark of the physical examination for diagnosing abdominal wall pain [6]. The patient is placed in the prone position with slightly flexed knees and hips to relax the abdominal wall. The painful area is palpated while in this relaxed position, then the patient is asked to tighten his abdominal muscles by staining or lifting his head and shoulders off the bed. A positive test is demonstrated by increased tenderness as the patient tenses the abdominal wall indicating that the pain arises from the abdominal wall. On the other hand, when pain arises from an intra-abdominal source, the tensed abdominal wall muscles guard the underlying organs, thus reducing the pain.

A working clinical diagnosis of CAWP can be confirmed by a positive response to trigger point injections or nerve blocks. A successful injection after a positive Carnett sign was needed to be one of the most cost-effective procedures in gastroenterology [5]. Limitations to this approach are the high placebo response to injections especially in pain patients [7] and visceral abdominal disease with involvement of the peritoneum may give a false positive Carnett test as well [8].

Others advocated the use of differential epidural block to allow characterization of chronic abdominal pain into visceral and non-visceral pain.

Only few reports with small cohort of patients discussed the role of differential epidural block and showed weak evidence that it can predict treatment response [9-11].

Differential Epidural Block

Differential epidural block is a diagnostic nerve block that was initially described in 1964 for the evaluation of lowerback and lower-extremity pain [12]. Since then, several modifications of the procedure have been implemented using both subarachnoid and epidural approaches.

Differential epidural block involves the placement of a thoracic epidural catheter and the injection of saline (placebo) and different concentrations or incremental doses of local anesthetics. The procedure relies on the variable sensitivity of nerve fibers of various size, myelination, and function to local anesthetics. Sympathetic fibers and visceral afferent nerves are relatively more sensitive to local anesthetic blockade than large sensory or motor fibers (Table 18.2).

S. Narouze, M.D., Ph.D. (🖂)

Center for Pain Medicine, Western Reserve Hospital, 1900 23rd Street, Cuyahoga Falls, OH 44333, USA e-mail: narouzs@hotmail.com

Table 18.1	Differential	diagnosis of	abdominal	wall pain
-------------------	--------------	--------------	-----------	-----------

Abdominal cutaneous nerve entrapment syndrome
Abdominal wall hernias and post-herniorrhaphy pain
Surgical scars and neuromas
Abdominal wall or rectus sheath hematoma
Thoracic disc degeneration and thoracic radiculopathy
Herpes Zoster infection and post-herpetic neuralgia
Chest wall pain etiologies, slipping rib, or ribs on pelvis syndrome
Abdominal wall endometriosis

Referred pain from an abdominal or thoracic source

Table 18.2 Interpretation of differential epidural block

- Visceral pain: No pain after surgical anesthesia of the relevant dermatome with persistent pain relief after the dermatomal somatic anesthesia level recedes
- Somatosensory: No pain after surgical anesthesia to the relevant dermatome with the return of pain as somatic dermatomal anesthesia level recedes
- 3. Central: Persistent pain in spite of surgical anesthesia
- 4. Mixed: mixed picture between the above three scenarios. Often encountered secondary to the subjective nature of pain
- 5. Placebo responders: prolonged pain relief with saline injection

Pitfalls of the Differential Epidural Block Test

- 1. The interpretation of the differential block is non-standardized.
- 2. The interpretation of the differential block is very subjective.
- 3. The interaction between local anesthetic and nerve fibers is a dynamic and unpredictable phenomenon that may be influenced by a multitude of factors.
- 4. Overlap in the range of nerve fiber sizes makes it unlikely that any fiber type can be reliably isolated by this procedure.
- 5. As a result of the above, the interpretation of the test is often mixed (visceral/somatic/central), which defeats the purpose of the study!
- 6. The procedure takes between 4 and 8 h and requires continuous monitoring of the patient.
- 7. It has the limitations and disadvantages of neuraxial blocks.

Transversus Abdominis Plane Block for Chronic Abdominal Wall Pain

The transversus abdominis plane (TAP) block is very appealing as a valuable test in diagnosing pain stemming from the abdominal wall and thus helps differentiating somatosensory from visceral origin of pain [13].

The TAP block is a new regional anesthesia technique that provides analgesia to the abdominal wall. First described in

2001, the technique involves the injection of local anesthetic into the plane between the internal oblique and transversus abdominis muscles, the TAP [14, 15]. TAP block targets the entire anterolateral abdominal wall between the costal margin and inguinal ligament [16]. The introduction of ultrasound-guided TAP block allows the successful installation of local anesthetics around the anterior branches of the thoracolumbar ventral rami blocking "somatic sensations" from the anterior abdominal wall. As stated above, the limitations of differential epidural block are numerous and, contrary to TAP block (somatic) and celiac/hypogastric block (visceral), different nerve fibers cannot be reliably isolated. The author has found that transversus abdominus plane (TAP) block is very valuable in diagnosing pain originating from the abdominal wall and differentiating somatosensory from visceral pain [13]. Single injection as well as continuous infusions can be used for treatment of various abdominal wall pain syndromes [17].

Figure 18.1 offers a suggested algorithm with incorporation of TAP block in the diagnosis and management of chronic abdominal pain.

Anatomy and Innervation of the Anterior Abdominal Wall

The intercostal nerves run a very tortuous course through the abdominal wall muscle. After turning at a 90° angle, the nerve passes from the posterior sheath of the abdominal wall muscle (rectus abdominis) through a fibrous opening and then branches at right angles while passing through its anterior sheath. It has been thought that the underlying problem is nerve compression with resulting ischemia or lack of blood supply, explained by the nerve's course through the muscle. Applegate termed the condition as "anterior cutaneous nerve entrapment syndrome" and suggested the entrapped nerve may also be pushed by intra- or extra-abdominal pressure or pulled by a scar causing pain in the abdominal wall.

The abdominal wall consists of three muscle layers; the external oblique, the internal oblique, and the transversus abdominis and their associated fascial sheaths. These muscles are innervated via the ipsilateral ventral rami of T7-L1 thoraco-lumbar nerves.

After emerging through the intervertebral foramina, they follow a tortuous course through the abdominal wall muscles. They enter a fascial plane between the transversus abdominis and the internal oblique muscles what is known as the TAP accompanied by blood vessels. This neurovascular plan continues as far as the semilunar line. At the lateral border of the rectus, abdominis muscle, the external oblique and the anterior lamella of the internal oblique aponeuroses pass anterior to the muscle forming the anterior rectus sheath.

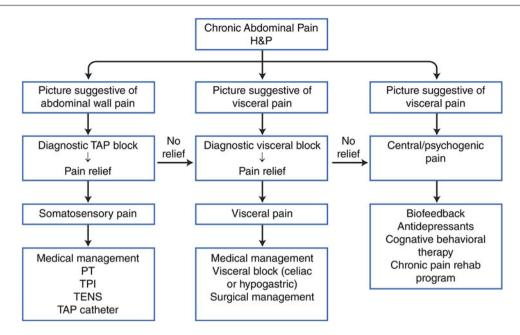

Fig. 18.1 Suggested algorithm for the management of chronic abdominal pain

The aponeuroses from the posterior lamella of the internal oblique muscle and the transversus abdominis muscle pass posterior to the rectus muscle forming the posterior layer of the sheath. At this point, the ventral rami of the thoracic spinal nerves are located between the posterior border of the rectus muscle and the posterior rectus sheath. They run medially within the sheath, through the rectus muscle, then branches at right angles while passing through its anterior sheath [16]. It has been postulated that the nerve's course through the muscle make it vulnerable to compression and entrapment. Applegate termed the condition ACNES and suggested that the entrapped nerve may also be pulled by a scar or pushed by an intra-abdominal or extra-abdominal pressure causing abdominal wall pain [4].

The Classic Approach for TAP Block

The TAP block was first described by Rafi and McDonell as a blind "double-pop" technique using a blunt needle introduced through the external and internal oblique muscles and fascia at the ilio-lumbar triangle of Petit [14, 15]. This triangle is bounded posteriorly by the latissimus dorsi muscle and anteriorly by the external oblique, with the iliac crest forming the base of the triangle. The introduction of ultrasound allows modification of this technique and the TAP can be accessed anywhere between the iliac crest and costal margin behind the anterior axillary line. A higher subcostal approach may block the upper thoraco-lumbar nerves more effectively than a lower approach immediately above the iliac crest.

Ultrasound-Guided Technique for TAP Block

The patient is positioned in the lateral decubitus position with the side to be blocked upward. A wedge can be placed underneath the patient in order to stretch the flank on the upper side. A high frequency or lower frequency transducers may be used according to body habitus. Pre-procedural scanning of the anterior abdominal wall along the midaxillary line is recommended to decide the best view of the three muscle layers. Care should be taken that scanning more medially may only show two layers of muscles since the external oblique muscle forms an aponeurosis that joins the rectus sheath. From superficial to deep the following structures are recognized: skin and subcutaneous fat, external oblique, internal oblique, and transversus abdominis muscles with their investing fascia (Figs. 18.2 and 18.3). Deeper to the transversus abdominis and its fascia, there is the pre-peritoneal fat separating it from the peritoneum and the bowels, which are often identified by its peristaltic movements. With ultrasound, the fascial layers appear as hyperechoic layers, and the muscles are identified by their relative hypoechoic structure with multiple striations.

The needle is usually inserted in-plane from the posterolateral side of the probe and is advanced in a medial and anterior direction. The needle is advanced through the different layers with a tactile feeling of a "pop" when crossing each fascial layer. Hydrolocalization is very helpful in identifying the tip of the needle while advancing under real-time sonography. Correct placement is identified by the solution separating the internal oblique muscle from the transversus abdominis muscle (Fig. 18.4). For single shot block, a blunt 22G needle can be used while a Tuohy needle is used for continuous catheter technique. When a catheter is required, the space is dissected using 10 mL of saline followed by catheter insertion for about 5 cm beyond the tip of the needle.

Post-inguinal Herniorrhaphy Pain

Pain that persist after inguinal herniorrhaphy affecting daily activities is seen in 5-10 % of patients [18]. At least half the patient who suffers post-herniorrhaphy pain is thought to be due to entrapment or injury to the ilioinguinal, iliohypogastric, or genitofemoral nerves [19].

Aasvang et al. [20] conducted a large scaled multifactorial study reporting on the predictive risk factors for persistent post-herniotomy pain (PPP). The study showed that

TAM Peritoneum

Skin

fat

EOM

IOM

Subcutaneous

Fig. 18.2 Illustration showing the abdominal wall muscle layers and the needle in place for performing TAP block

PPP is the result of both patient and surgical factors. Independent factors for PPP-related activity impairment are preoperative activity assessment scale (AAS) score, increased pain to preoperative heat stimulation, nerve injury, and early postoperative pain. Preoperative data on AAS score and response to heat stimulation can help clinicians in guiding high-risk patients to laparoscopic surgery with reduced risk for PPP.

Ilioinguinal and Iliohypogastric Nerve Blocks

Ilioinguinal and iliohypogastric nerve blocks can be used as a diagnostic, therapeutic, or preoperative block.

- Diagnostic nerve blocks: Ilioinguinal and iliohypogastric nerve blocks can help diagnosing injury or entrapment neuropathy of the specific nerves.
- Therapeutic nerve blocks: Few studies reported the effectiveness of ilioinguinal and iliohypogastric nerve blocks in the treatment of PPP [21–23]. However; one report showed that that ultrasound-guided ilioinguinal and iliohypogastric nerve blocks at the level of the ASIS were not useful in diagnosis and management of PPP [24].
- Pre-operative nerve blocks: Ilioinguinal and iliohypogastric nerve blocks may predict which patients will benefit from surgical neurectomy or neurolysis and have been used preoperatively in few studies [25, 26].

Ultrasound-Guided Technique for Ilioinguinal and Iliohypogastric Nerve Blocks

Traditionally these blocks have been performed with surface landmark technique at the ASIS, either blindly or with nerve stimulation.

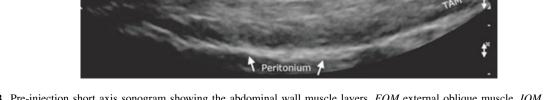

Fig. 18.3 Pre-injection short axis sonogram showing the abdominal wall muscle layers. *EOM* external oblique muscle, *IOM* internal oblique muscle, *TAM* transversus abdominis muscle. (Reprinted with permission from Ohio Pain and Headache Institute)

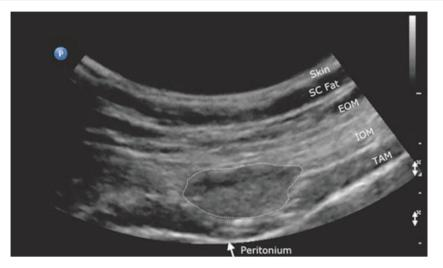

Fig. 18.4 Post-injection short axis sonogram showing the spread of the injectate in the plane between the internal oblique muscle (IOM) and the transversus abdominis muscle (TAM). Note that the TAM and the

peritoneum were pushed away by the injectate. (Reprinted with permission from Ohio Pain and Headache Institute)

Recently, ultrasound-guided technique was described with the advantage of having a more precise block [27, 28]. However, a recent study showed that ultrasound was not superior to nerve stimulator-guided blocks [23].

The iliohypogastric and ilioinguinal nerves follow a similar course as the lower thoracic ventral rami (see above); however, they pierce the internal oblique muscle at different levels near the anterior superior iliac spine to supply the inguinal region. Accordingly the ultrasound-guided technique for ilioinguinal and iliohypogastric nerve blocks is basically a modified TAP block at the level of the ASIS. Even if individual nerves cannot be identified, the injectate can be administered at the fascial plane between internal oblique and transversus abdominis muscles. The spread of the injectate should be monitored under real-time sonography to ensure adequate spread to surround both nerves.

Interventional and Surgical Treatment

Cryablation, alcohol injection, radiofrequency ablation, mesh removal, or surgical neurectomy showed very good results in selected patients. However, all studies had a heterogeneous patient population and were either descriptive studies or case reports [29–34].

References

- Srinivasan R, Greenbaum DS. Chronic abdominal wall pain: a frequently overlooked problem. Am J Gastroenterol. 2002;97: 824–30.
- Costanza CD, Longstreth GF, Liu AL. Chronic abdominal wall pain: clinical features, health care costs and long term outcome. Clin Gastroenterol Hepatol. 2004;2:394–9.

- Langdon DE. Abdominal wall pain will be missed until examinations change! Am J Gastroenterol. 1998;2002:3207–8.
- Applegate WV. Abdominal cutaneous nerve entrapment syndrome. Surgery. 1972;71:118–24.
- Sharpstone D, Colin-Jones DG. Chronic, non-visceral abdominal pain. Gut. 1994;35:833–6.
- Carnett JB. Intercostal neuralgia as a cause of abdominal pain and tenderness. Surg Gynecol Obstet. 1926;42:625–32.
- Straus JL, von Ammon Cavanaugh S. Placebo effects. Issues for clinical practice in psychiatry and medicine. Psychosomatics. 1996;37:315–26.
- Gray DWR, Seabrook G, Dixon JM, et al. Is abdominal wall tenderness a useful sign in the diagnosis of non-specific abdominal pain? Ann R Coll Surg Engl. 1988;70:233–4.
- Conwell DL, Vargo JJ, Zuccaro G, et al. Role of differential neuroaxial blockade in the evaluation and management of pain in chronic pancreatitis. Am J Gastroenterol. 2001;96:431–6.
- Bradley EL, Reynhout JA, Peer GL. Thorascopic splanchnicectomy for a small duct chronic pancreatitis: case selection by differential epidural anesthesia. J Gastrointest Surg. 1998;2:88–94.
- Rizk MK, Tolba R, Kapural L, Mitchell J, Lopez R, Mahboobi R, Vrooman B, Mekhail N. Differential epidural block predicts the success of visceral block in patients with chronic visceral abdominal pain. Pain Pract. 2012;12:595–601.
- McCollum DE, Stephen CR. The use of graduated spinal anesthesia in the differential diagnosis of pain of the back and lower extremities. South Med J. 1964;57:410–6.
- Soilman LM, Narouze S. Ultrasound-guided transversus abdominus plan block for the management of abdominal pain: an alternative to differential epidural block. Tech Reg Anesth Pain Manag. 2009;13:117–20.
- Rafi AN. Abdominal field block: a new approach via the lumbar triangle. Anaesthesia. 2001;56:1024–6.
- McDonnell JG, O'Donnell BD, Curley G, et al. The analgesic efficacy of transverses abdominis plane block after abdominal surgery: a prospective randomized controlled trial. Anesth Analg. 2007;104:193–7.
- Rozen WM, Tran TM, Ashton MW, et al. Refining the course of the thoracolumbar nerves: a new understanding of the innervation of the anterior abdominal wall. Clin Anat. 2008;21:325–33.
- Guirguis MN, Abd-Elsayed AA, Girgis G, Soliman LM. Ultrasoundguided transversus abdominis plane catheter for chronic abdominal pain. Pain Pract. 2013;13:235–8.

- Aasvang E, Kehlet H. Chronic postoperative pain: the case of inguinal herniorrhaphy. Br J Anaesth. 2005;95:69–76.
- Aasvang EK, Brandsborg B, Christensen B, Jensen TS, Kehlet H. Neurophysiological characterization of postherniotomy pain. Pain. 2008;137:173–81.
- Aasvang EK, Gmaehle E, Hansen JB, Gmaehle B, Forman JL, Schwarz J, Bittner R, Kehlet H. Predictive risk factors for persistent postherniotomy pain. Anesthesiology. 2010;112:957–69.
- Deysine M, Deysine GR, Reed Jr WP. Groin pain in the absence of hernia: a new syndrome. Hernia. 2002;6:64–7.
- 22. Loos MJ, Verhagen T, Scheltinga MR, Roumen RM. A randomized controlled trial of injection therapy versus neurectomy for postherniorrhaphy inguinal neuralgia: rationale and study design. Hernia. 2010;14:593–7.
- Thomassen I, van Suijlekom JA, van de Gaag A, Ponten JE, Nienhuijs SW. Ultrasound-guided ilioinguinal/iliohypogastric nerve blocks for chronic pain after inguinal hernia repair. Hernia. 2013;17:329–32.
- Bischoff JM, Koscielniak-Nielsen ZJ, Kehlet H, Werner MU. Ultrasound-guided ilioinguinal/iliohypogastric nerve blocks for persistent inguinal postherniorrhaphy pain: a randomized, doubleblind, placebo-controlled, crossover trial. Anesth Analg. 2012;114(6):1323–9.
- Loos MJ, Scheltinga MR, Roumen RM. Tailored neurectomy for treatment of postherniorrhaphy inguinal neuralgia. Surgery. 2010; 147:275–81.

- Aasvang E, Kehlet H. Surgical management of chronic pain after inguinal hernia repair. Br J Surg. 2005;92:795–801.
- Eichenberger U, Greher M, Kirchmair L, Curatolo M, Moriggl B. Ultrasound-guided blocks of the ilioinguinal and iliohypogastric nerve: accuracy of a selective new technique confirmed by anatomical dissection. Br J Anaesth. 2006;97:238–43.
- Peng P, Narouze S. Ultrasound-guided interventional procedures in pain medicine: a review of anatomy, sonoanatomy, and procedures. Part I nonaxial structures. Reg Anesth Pain Med. 2009;34:458–74.
- Fanelli RD, DiSiena MR, Lui FY, Gersin KS. Cryoanalgesic ablation for the treatment of chronic postherniorrhaphy neuropathic pain. Surg Endosc. 2003;17:196–200.
- Bower S, Moore BB, Weiss SM. Neuralgia after inguinal hernia repair. Am Surg. 1996;62:664–7.
- Cohen SP, Foster A. Pulsed radiofrequency as a treatment for groin pain and orchialgia. Urology. 2003;61:645.
- Mitra R, Zeighami A, Mackey S. Pulsed radiofrequency for the treatment of chronic ilioinguinal neuropathy. Hernia. 2007;11: 369–71.
- Amid PK. Causes, prevention, and surgical management of postherniorrhaphy neuropathic inguidynia: triple neurectomy with proximal end implantation. Hernia. 2004;8:343–9.
- Aasvang EK, Kehlet H. The effect of mesh removal and selective neurectomy on persistent postherniotomy pain. Ann Surg. 2009;249: 327–34.