# Lymphohistiocytic and Granulomatous Dermatitis

13

May P. Chan

# Kikuchi-Fujimoto Lymphohistiocytic Skin Lesion

# Introduction

Kikuchi-Fujimoto disease (KFD) is a self-limited histiocytic necrotizing lymphadenitis of unknown etiology. Many potential causative agents have been proposed, including Epstein-Barr virus (EBV) (Yen et al. 1997), human herpesvirus-6 (HHV-6) (Sumiyoshi et al. 1993), and parvovirus B19 (Zhang et al. 2007), but subsequent confirmatory studies failed to validate direct causality (Hollingsworth et al. 1994; George et al. 2003; Kim et al. 2010).

Diagnosis of KFD requires histologic demonstration of nodal or extranodal tissue necrosis showing abundant histiocytes with karyorrhectic debris but distinctly lacking neutrophilic response (Fujimoto et al. 1972; Kikuchi 1972). Up to 40 % of patients with KFD develop skin eruption, which is the focus of this discussion.

# **Clinical Features**

Kikuchi-Fujimoto disease most often affects young Asians under 40 years of age, with a slight

M.P. Chan, MD

Departments of Pathology and Dermatology, University of Michigan Health System, 1301 Catherine Street, Medical Science I, M3261, Ann Arbor, MI 48109, USA e-mail: mpchan@med.umich.edu female predilection (Kim et al. 2010). The clinical hallmarks of KFD are fever and cervical lymphadenopathy, although infrequently other lymph nodes may also be involved (Fujimoto et al. 1972; Kikuchi 1972). The skin is the most common extranodal site of involvement. Clinically, the cutaneous eruptions are relatively nonspecific but most commonly described as "rash," erythematous macules, patches, papules, or plaques (Atwater et al. 2008). The upper body including the face is typically affected (Spies et al. 1999; Kim et al. 2010). The skin lesions may precede, follow, or develop simultaneously with the lymphadenopathy (Kim et al. 2010).

Kikuchi-Fujimoto disease usually affects otherwise healthy individuals. Association with other diseases is relatively rare and, if found, largely those of autoimmune disorders (Sopeña et al. 2012). Aside from systemic lupus erythematosus, which is a close mimic and may be a related disorder of KFD, other autoimmune conditions such as antiphospholipid syndrome, autoimmune thyroiditis, Sjögren's syndrome, and autoimmune hepatitis have also been reported in patients with KFD (Papaioannou et al. 2002; Santana et al. 2005; Paradela et al. 2008; Shusang et al. 2008; Cheng et al. 2010; Vassilakopoulos et al. 2010; Go et al. 2012).

## Histopathology

The most common finding in the skin lesions of KFD is a lymphohistiocytic infiltrate associated

with non-neutrophilic karyorrhectic debris. The infiltrate involves the superficial and deep dermis and may extend into the subcutis (Atwater et al. 2008; Kim et al. 2010), often with accentuation around blood vessels and adnexal structures (Agel et al. 1997) (Fig. 13.1). In addition to the predominance of phagocytic histiocytes, the infiltrate is also composed of crescentic macrophages and plasmacytoid monocytes similar to those described in nodal KFD (Spies et al. 1999). Crescentic macrophages are characterized by pale cytoplasm and eccentric U-shaped to crenelated nuclei pushed against the cell membrane (Fig. 13.2 and periphery of Fig. 13.3), whereas plasmacytoid monocytes are usually smaller and ovoid, with purplish cytoplasm and round basophilic nuclei (Fig. 13.3 and periphery of Fig. 13.2). The lymphocytes range from small to medium in size and may appear slightly atypical. The karyorrhectic debris is composed of nuclear dusts in the absence of neutrophils (Fig. 13.4). Another common finding is vacuolar interface change with necrotic keratinocytes (Fig. 13.5). Other histologic changes reported in over 10 % of cases include parakeratosis, papillary dermal edema, mucin deposition, and panniculitis. Plasma cells and eosinophils have been observed

only in a small number of cases. The diagnostic criteria for cutaneous KFD as proposed by Kim et al. are listed in Table 13.1 (Kim et al. 2010).

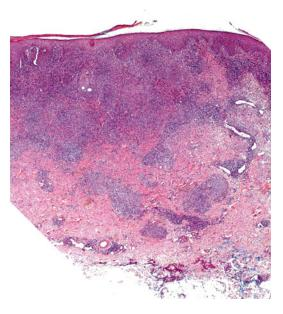

**Fig. 13.1** Cutaneous lesion of Kikuchi-Fujimoto disease (KFD). Low magnification shows a brisk lymphoid infiltrate involving the superficial to deep dermis, with accentuation around blood vessels and adnexal structures (Courtesy of Dr. Hernani Cualing)

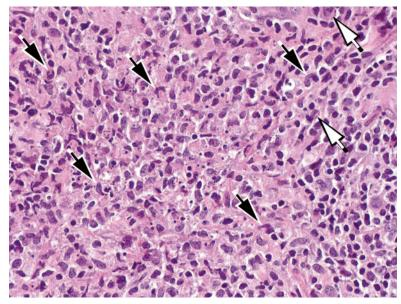

Fig. 13.2 Cutaneous lesion of KFD. The infiltrate in KFD consists of many crescentic macrophages containing pale cytoplasm and eccentric nuclei compressed into a U-shaped crescent against the cell membrane (black arrows). There are scattered karyorrhectic debris, but neutrophils are notably absent. Few plasmacytoid monocytes are also present at the periphery of this photomicrograph (white arrows) (Courtesy of Dr. Hernani Cualing)

**Fig. 13.3** Cutaneous lesion of KFD. Several plasmacytoid monocytes are present in the perivascular infiltrate. Plasmacytoid monocytes contain scant cytoplasm and relatively small, round, and dark nuclei resembling plasma cells (*black arrows*). Few crescentic macrophages are also present at the periphery of this photomicrograph (*white arrows*) (Courtesy of Dr. Hernani Cualing)

**Fig. 13.4** Cutaneous lesion of KFD. A small necrotic focus is present amidst the lymphohistiocytic infiltrate. There is prominent karyorrhexis in the absence of neutrophils (Courtesy of Dr. Hernani Cualing)

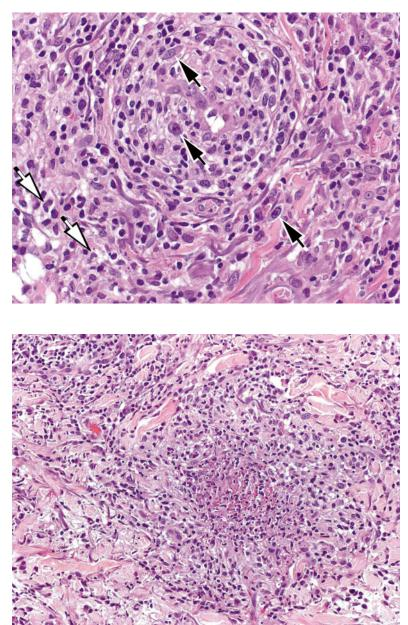

#### Immunophenotype

The lymphocytes in the skin lesions of KFD are CD3-positive T cells. In most cases, there are slightly more CD8-positive cytotoxic T cells than CD4-positive helper T cells (Kim et al. 2010). Only rare cells express CD30 and TIA-1 (Spies et al. 1999). The histiocytes are positive

for CD68 (Fig. 13.6), CD163, and myeloperoxidase (MPO) (Pileri et al. 2001; Fernandez-Flores et al. 2008). In particular, the plasmacytoid monocytes also express CD123 but are negative for fascin, suggesting an immature dendritic cell phenotype (Pilichowska et al. 2009). Occasional cases may demonstrate EBV, HHV-6, parvovirus B19, and other viral

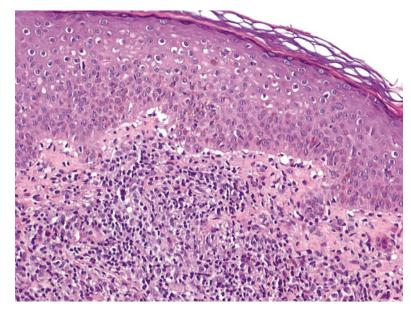

**Fig. 13.5** Cutaneous lesion of KFD. The epidermis demonstrates basal vacuolar degeneration consistent with vacuolar interface dermatitis (Courtesy of Dr. Hernani Cualing)

**Table 13.1** Diagnostic criteria for the cutaneous lesions of Kikuchi-Fujimoto disease

Major criteria	Minor criteria
1. Presence of karyorrhexis	1. Presence of interface dermatitis
2. Absence of neutrophils	2. Presence of inflammatory cell infiltrate in the reticular dermis or subcutaneous fat
	3. The histiocytes are predominant cells of the inflammatory cells
	<ol> <li>The CD8-positive cytotoxic T lymphocytes are predominant lymphocytes</li> </ol>

Diagnosis requires fulfillment of two major criteria and at least two minor criteria

Reprinted from Kim et al. (2010). With permission from Elsevier

antigens in the atypical lymphocytes by immunohistochemistry, in situ hybridization, or polymerase chain reaction studies (Sumiyoshi et al. 1993; Yen et al. 1997; Zhang et al. 2007).

## **Genetics and Molecular Findings**

A T-cell receptor gene rearrangement study has shown the vast majority of KFD cases to be polyclonal. Although some cases demonstrated oligoclonality at the beta and/or gamma loci, spontaneous resolution of all cases within 6 months supports a benign immune reaction (Lin et al. 2002). A Japanese study examined the HLA class II genes (HLA-DR, HLA-DQ, and HLA-DP) and found significantly higher allele frequencies of DPA1\*01 and DPB1\*0202 in patients with KFD compared to normal controls (Tanaka et al. 1999). These findings may explain the higher incidence of KFD in Asians as the DPB1\*0202 allele is extremely rare in Caucasians and Negroids but relatively frequent in Asians (Imanishi et al. 1992). Another study reported familial occurrence of KFD in two non-twin sisters with identical HLA phenotypes, further suggesting genetic predisposition to the disease (Amir et al. 2002).

## **Prognosis or Course**

Most cases of KFD resolve without intervention within 2–6 months (Spies et al. 1999; Lin et al. 2002). Recurrence is observed in about 15–20 % of patients and is associated with a higher incidence of autoimmune diseases and positive antinuclear antibodies (ANA) (Song et al. 2009; Cheng et al. 2010). While skin involvement alone

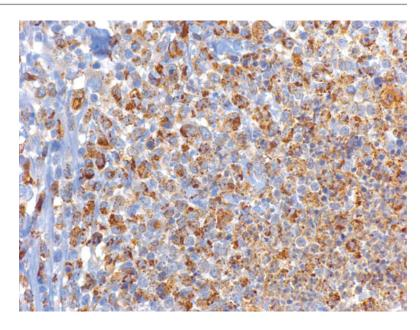

Fig. 13.6 Cutaneous lesion of KFD. CD68 highlights many histiocytes in the infiltrate (Courtesy of Dr. Hernani Cualing)

does not seem to be associated with recurrence or development of autoimmune diseases, interface dermatitis was found to be a consistent finding in cases that evolved into systemic lupus erythematosus (Paradela et al. 2008). Long-term follow-up of patients with skin involvement and/ or positive ANA is therefore recommended (Cheng et al. 2010).

#### **Differential Diagnosis**

The distinction between the skin lesions of KFD and cutaneous lupus erythematosus (LE) can be extremely challenging due to significant histologic overlap, namely, interface dermatitis, dermal mucin deposition, perivascular lymphocytic infiltrate, and panniculitis. The presence of prominent non-neutrophilic karyorrhexis, however, is not a feature of LE. Plasma cells are often present in LE but usually absent or sparse in KFD. Direct immunofluorescence study is useful in confirming LE and excluding KFD when a characteristic "lupus band" (granular immune deposits) is present at the dermoepidermal junction (Kim et al. 2010).

The infiltrate in the cutaneous lesions of KFD may be brisk and, in conjunction with the presence

of atypical lymphocytes and larger monocytes, may raise concern for lymphoma. In particular, cases demonstrating subcutaneous involvement by histiocytes, CD8-positive lymphocytes, and karyorrhectic debris may bear close resemblance to subcutaneous panniculitis-like T-cell lymphoma (SPLTCL). However, the absence of rimming of adipocytes by atypical lymphocytes and the significant dermal (and sometimes epidermal) involvement in KFD would help in its distinction from SPLTCL. An immunoprofile showing CD8 predominance and minimal CD56 and TIA-1 staining also helps to exclude other types of T-cell lymphomas. Molecular analysis for T-cell receptor gene rearrangement may be employed to rule out a clonal process in challenging cases.

A comparison of the histologic findings in KFD, LE, and SPLTCL is summarized in Table 13.2.

# **Rosai-Dorfman Skin Lesion**

# Introduction

Rosai-Dorfman disease (RDD), also known as sinus histiocytosis with massive lymphadenopathy, is a rare histiocytosis of unclear etiology. An infectious cause has long been suspected but

Histologic features	KFD	LE	SPLTCL
Interface dermatitis with necrotic keratinocytes	+	+	_
Dermal infiltrate	+ (may be brisk)	+ (mild)	-
Subcutaneous infiltrate	+/	+ in lupus panniculitis	+
Rimming of adipocytes by atypical lymphocytes	-	-	+
CD8-predominant T cells	+	+	+
Crescentic macrophages	+	-	+/
Plasmacytoid monocytes	+	+	_
Non-neutrophilic karyorrhexis	+	–/rare	+
Mucin	+/	+	_
T-cell receptor gene rearrangement	Polyclonal	Polyclonal	Monoclonal

**Table 13.2** Comparison of the skin lesions of Kikuchi-Fujimoto disease (KFD), lupus erythematosus (LE), and subcutaneous panniculitis-like T-cell lymphoma (SPLTCL)

+, present; -, absent

has not been confirmed. While the condition primarily affects the lymph nodes, up to 43 % of cases also demonstrate extranodal involvement. Skin involvement is present in 10 % of cases and is the most common extranodal manifestation (Rosai and Dorfman 1972). Over the past decades, a rare, pure cutaneous form of RDD (C-RDD) has been increasingly reported and recognized as a distinct clinical entity. Regardless of site, RDD is characterized by the presence of Rosai-Dorfman cells ("RD cells") which engulf intact inflammatory cells in a process known as emperipolesis. This discussion focuses on the skin lesions of RDD.

## **Clinical Features**

Systemic RDD has the highest incidence among African and Caucasian young adults. The disease classically manifests as bilateral, massive, but painless cervical lymphadenopathy, accompanied by fever, leukocytosis, and polyclonal hypergammaglobulinemia (Rosai and Dorfman 1969, 1972). Skin lesions in systemic RDD are usually multiple (Thawerani et al. 1978). In contrast, pure C-RDD mainly affects Asians with a median age of over 40 years (Brenn et al. 2002; Lu et al. 2004; Wang et al. 2006; Kong et al. 2007). Three types of skin lesions have been described, including papulonodular, indurated plaque, and tumor types (Kong et al. 2007). The most common papulonodular type refers to clusters of papules and/or nodules measuring up to 1.5 cm in diameter. The lesions may be erythematous, violaceous, or brown in color. The indurated plaque type refers to flat-topped hyperpigmented plaques with a palpable infiltrated border. Scattered papules may also be found within or surrounding the plaques. The tumor type is the rarest form which presents as exophytic large masses with or without central ulceration.

A case registry study has shown that approximately 10 % of patients with systemic RDD exhibit signs of immune dysfunction (Foucar et al. 1984). Interestingly, a link between systemic RDD and autoimmune lymphoproliferative syndrome (ALPS) has been proposed due to the overlapping clinical features (lymphadenopathy and hypergammaglobulinemia) and the finding of nodal RD cells in over 40 % of patients with ALPS type Ia (Maric et al. 2005). These associations, however, have not been demonstrated in pure C-RDD. Other individual case reports have described the occurrence of RDD in patients with lymphoma, carcinoma, melanoma, sickle cell disease, and morphea; however, no clear association has been established (Ratzinger et al. 2003; Stebbing et al. 2007; Moore et al. 2008; Chappell et al. 2009).

## Histopathology

The cutaneous lesions of RDD are composed of a nodular or diffuse infiltrate which may be purely dermal, dermal and subcutaneous, or purely

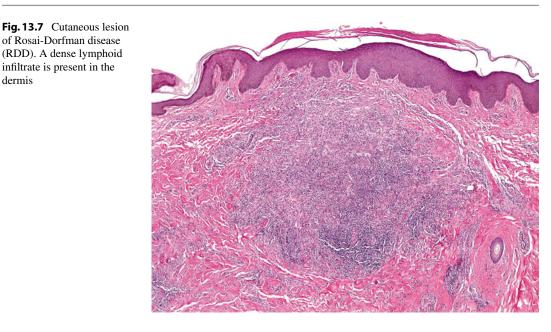

Fig. 13.8 Cutaneous lesion of RDD. This example shows extensive involvement of the subcutaneous fat

of Rosai-Dorfman disease (RDD). A dense lymphoid infiltrate is present in the

dermis

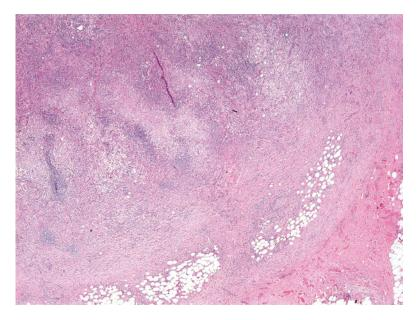

subcutaneous (Figs. 13.7 and 13.8). The overlying epidermis is uninvolved but may be attenuated. Amidst the infiltrate are a variable number of RD cells, which are large polygonal histiocytes containing intact lymphocytes, plasma cells, and/or neutrophils within their pale cytoplasm (Figs. 13.9, 13.10, and 13.11). This process is referred to as "emperipolesis" and is the diagnostic hallmark of this disease. RD cells may sometimes be found within dilated lymphatics (Chu and LeBoit 1992). The rest of the infiltrate consists of lymphocytes, plasma cells, non-RD histiocytes, and neutrophils. Germinal centers and microabscesses may be present (Lu et al. 2004; Kong et al. 2007). A xanthomatous component has been described in a subset of cases (Thawerani et al. 1978; Quaglino et al. 1998), as well as coexisting foci of Langerhans cell histiocytosis

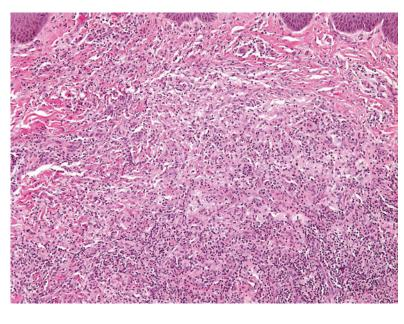

Fig. 13.10 Emperipolesis in cutaneous RDD. Intact lymphocytes are present within the abundant pale cytoplasm of several large Rosai-Dorfman (RD) cells (Courtesy of Dr. David P. Arps, Department of Pathology, University of Michigan)

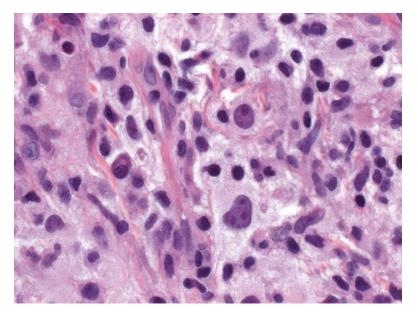

(LCH) (Wang et al. 2002, 2006; Kong et al. 2007). Eosinophils are rare except in the foci of LCH (Cangelosi et al. 2011). Many cases show various degrees of stromal fibrosis with or without a storiform pattern (Kong et al. 2007; Kuo et al. 2009). When the subcutis is involved, a panniculitis-like pattern with secondary vasculitis may be observed (Kong et al. 2007).

No reliable histologic feature is helpful in distinguishing C-RDD from the cutaneous lesions of systemic RDD. A small series has found pseudoepitheliomatous hyperplasia and eosinophils to be present only in one case of C-RDD but not in systemic RDD; however, the small number of cases precludes any definitive conclusion (Chu and LeBoit 1992). Human herpesvirus-6 has

**Fig. 13.9** Cutaneous lesion of RDD. Scattered large pale histiocytes are admixed with a dense lymphocytic infiltrate

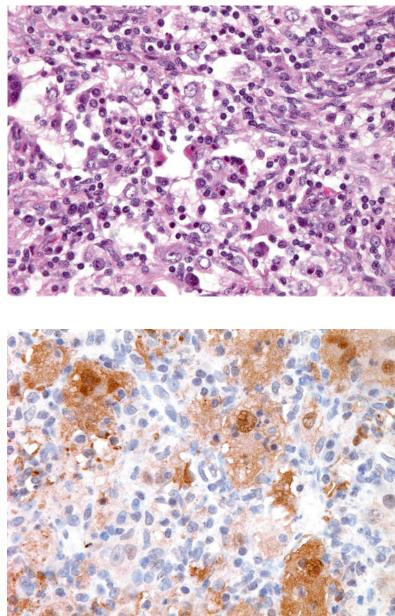

**Fig. 13.11** Emperipolesis in cutaneous RDD. Frequent plasma cells are present, some of which are present within the cytoplasm of RD cells along with lymphocytes and few neutrophils

**Fig. 13.12** Emperipolesis in cutaneous RDD. S100 immunostain highlights the nuclei and the cytoplasm of RD cells, while the engulfed lymphocytes are negative

been detected in some cases of systemic RDD (Levine et al. 1992; Luppi et al. 1998) but not in C-RDD (Ortonne et al. 2002). Other rarely detected viruses include parvovirus B19, EBV, and polyomavirus (Levine et al. 1992; Mehraein et al. 2006; Al-Daraji et al. 2010). However, the causal role of these agents has not been confirmed due to the limited number of cases.

## Immunophenotype

The RD cells are positive for S100 (Bonetti et al. 1987) (Fig. 13.12), CD68, and lysozyme (Kong et al. 2007). Immunoreactivity for fascin and factor XIIIa has also been reported (Perrin et al. 1993; Jaffe et al. 1998). Unlike Langerhans cells, RD cells lack Birbeck granules and are negative

	RDD	LCH	XG
Characteristic histiocytes	"RD cells" with abundant pale cytoplasm showing emperipolesis of lymphocytes, plasma cells, and/or neutrophils	Langerhans cells with moderate amount of eosinophilic cytoplasm and reniform/folded nuclei	Xanthomatous cells with foamy cytoplasm
Other common inflammatory cells	Lymphocytes, plasma cells	Eosinophils	Variable
Immunophenotype	RD cells (+) S100, CD68, lysozyme (-) CD1a, langerin	Langerhans cells (+) S100, CD1a, langerin (-) CD68, lysozyme	Xanthomatous cells (+) CD68, lysozyme (+/-) S100 (-) CD1a, langerin

**Table 13.3** Comparison of cutaneous Rosai-Dorfman disease (RDD) with Langerhans cell histiocytosis (LCH) and xanthogranuloma (XG)

for CD1a and langerin (Rosai and Dorfman 1972; O'Malley et al. 2010). The lymphocytes in RDD are a mixture of T and B cells with T-cell predominance (Yu et al. 2007). The plasma cells are polytypic (Motta et al. 2005). Interestingly, the vast majority of plasma cells in both nodal and extranodal RDD are positive for IgG. There is also an increased proportion of IgG4 positive cells, with a mean IgG4/IgG ratio of over 30 % (Kuo et al. 2009; Zhang et al. 2013). Taken together with the frequent finding of stromal fibrosis, a possible relationship between RDD and IgG4-related sclerosing disease has been suggested and deserves further investigation.

#### **Genetics and Molecular Findings**

Polyclonality has been demonstrated in two cases of RDD (Paulli et al. 1995). Despite the possible relationship between ALPS and RDD, no mutation in the Fas-encoding gene has been illustrated in the few RDD cases studied (Maric et al. 2005).

#### **Prognosis or Course**

RDD typically runs a benign and indolent course. Spontaneous remission of C-RDD occurs in a subset of patients, while the remainder of cases may be treated effectively by surgical excision (Lu et al. 2004; Kong et al. 2007). Other treatment modalities include high-dose thalidomide and radiation therapy for extensive or persistent diseases in the skin or soft tissue (Lu et al. 2004; Al-Daraji et al. 2010).

## **Differential Diagnosis**

RDD needs to be distinguished from other histiocytoses as the clinical manifestations and prognosis may differ significantly. In Langerhans cell histiocytosis, there are clusters or sheets of Langerhans cells with pale eosinophilic cytoplasm and reniform nuclei, often admixed with a large number of eosinophils. Both Langerhans cells and RD cells are positive for S100, whereas CD1a and langerin are expressed by Langerhans cells only. As mentioned above, foci of LCH may be present and do not exclude a diagnosis of C-RDD. Similarly, xanthogranuloma may enter the differential diagnosis when a conspicuous population of xanthomatous cells is present. Recognition of emperipolesis by RD cells, which may be aided by the use of S100 immunostain, should allow for the correct diagnosis of RDD. A comparison of RDD with other cutaneous histiocytoses is summarized in Table 13.3.

Histologic overlap between soft tissue RDD and inflammatory pseudotumor is known to be a diagnostic pitfall. Emperipolesis may be inconspicuous in the soft tissue as the RD cells tend to be more spindle and may be overshadowed by a dense inflammatory infiltrate, including numerous plasma cells which are also characteristic of inflammatory pseudotumor (Veinot et al. 1998; Kroumpouzos and Demierre 2002). Some authors have proposed a temporal sequence in which histiocyte-rich RDD may transform to fibroblastrich inflammatory pseudotumor (Govender and Chetty 1997), a hypothesis that has not been proven. An S100 immunostain to highlight any RD cells is probably prudent before rendering a diagnosis of inflammatory pseudotumor in the soft tissue. Lastly, as with other plasma cell-rich conditions, illustration of polytypic light-chain expression by either immunohistochemistry or in situ hybridization would help to exclude a plasma cell or B-cell neoplasm.

# Sarcoidosis

## Introduction

Sarcoidosis is a multisystem granulomatous disorder. Its incidence is highest among African Americans and peaks in the third to fourth decades of life (Rybicki et al. 1997; Hosoda et al. 2002). The pathogenesis remains elusive, but current data point to immune dysregulation following exposure to certain antigens in genetically predisposed individuals. Due to the diverse clinical morphologies of cutaneous sarcoidosis, skin biopsy is important in excluding other dermatologic conditions. A confirmed diagnosis should prompt clinical evaluation for systemic involvement.

## **Clinical Features**

Sarcoidosis mainly affects the lungs, lymph nodes, and skin, although virtually any organs may be affected. Cutaneous involvement is present in about 25 % of patients with sarcoidosis (Newman et al. 1997) and is the first presenting sign of systemic disease in a third of these patients (Costabel et al. 2007). Isolated cutaneous sarcoidosis without evidence of systemic involvement is less common. The skin lesions may present as maculopapules, infiltrated plaques, subcutaneous nodules, lupus pernio, or infiltrated scars (Mañá et al. 1997; Haimovic et al. 2012). Papular lesions typically occur on the face, while plaques are most commonly found on the buttocks, back, and other extensor surfaces (Elgart 1986). Lupus pernio refers to violaceous induration on the nose and cheeks which may result in significant disfiguration (James 1992). Verrucous sarcoidosis is an uncommon variant which may mimic squamous cell carcinoma clinically (Stockman et al. 2013). Another rare variant is syringotropic sarcoidosis, which presents as multiple erythematous patches or plaques on the lower extremities (Hayakawa et al. 2013). Interestingly, the sweating responses to thermal stress were reported to be markedly diminished in these cases. Other uncommon presentations include annular, photodistributed, ichthyosiform, atrophic, ulcerative, and hypopigmented forms (Haimovic et al. 2012).

Associations between sarcoidosis and various malignancies have been well documented. These include lymphoma, leukemia, cutaneous squamous cell carcinoma, lung cancer, and many others (Brincker and Wilbek 1974; Ji et al. 2009). Sarcoidosis precedes the diagnosis of malignancy by an average of 8 years (Alexandrescu et al. 2011). The risk is highest during the first year following hospitalization for sarcoidosis (Ji et al. 2009). The term "sarcoidosis-lymphoma syndrome" was used to describe the development of lymphoma within 2 years following the diagnosis of sarcoidosis (Brincker 1986). Other reported associations include primary biliary cirrhosis, interferon therapy, and hepatitis C (Kishor et al. 2008; Lee et al. 2011; North and Mully 2011).

## Histopathology

Regardless of site, sarcoidosis is characterized by well-formed, non-necrotizing granulomas. The granulomas are usually numerous and extensively infiltrate the affected organ (Fig. 13.13). The discrete and rounded granulomas typically lack a significant lymphocytic infiltrate, hence the description of "naked granulomas" (Fig. 13.14). The granulomas are composed of predominantly epithelioid histiocytes admixed with scattered multinucleated foreign body-type giant cells (Fig. 13.15). The specificity of "asteroid body" in the giant cells is limited, as it may be encountered in sarcoidosis as well as other

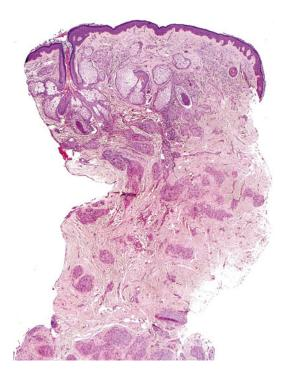

Fig. 13.13 Cutaneous sarcoidosis. Numerous discrete, rounded granulomas are present throughout the dermis

granulomatous conditions. The granulomas sometimes display a periadnexal and/or perivascular distribution (Mangas et al. 2006). Scar sarcoidosis refers to sarcoidosis involving a preexisting scar, including post-herpes zoster scars (Selim et al. 2006). An interesting finding in the syringotropic variant was the profoundly decreased expression of dermcidin and aquaporin 5 in the affected sweat glands (Hayakawa et al. 2013). In vertucous sarcoidosis, there is vertucous pseudoepitheliomatous hyperplasia of the overlying epidermis (Stockman et al. 2013). A study has expanded the histologic spectrum of cutaneous sarcoidosis, including tuberculoid granulomas, interstitial granulomas, focal necrosis, and lichenoid inflammation (Ball et al. 2004). The exclusion of infection, however, is of paramount importance in light of these atypical presentations, despite an established diagnosis of systemic sarcoidosis in these patients.

Although once regarded as an excluding factor, polarizable foreign bodies are now recognized as a fairly common finding in sarcoidosis. Approximately 25 % of the cutaneous lesions of sarcoidosis may contain polarizable foreign bodies (Kim et al. 2000; Mangas et al. 2006). The foreign bodies are composed of calcium, phosphorus, silicon, and aluminum and are thought

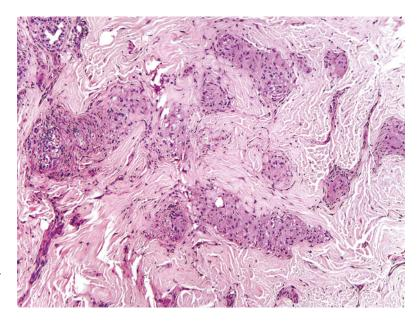

Fig. 13.14 Cutaneous sarcoidosis. The so-called naked granulomas are free of surrounding lymphocytic infiltrate

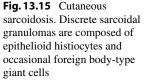

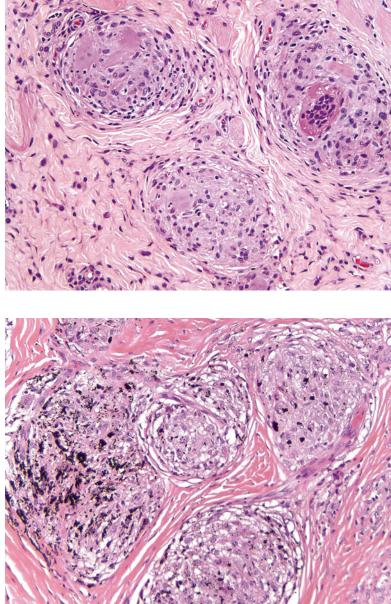

**Fig. 13.16** Sarcoidal granulomatous reaction to tattoo pigment

to serve as a nidus for granuloma formation secondary to an overactive cellular immune response in sarcoidosis patients (Walsh et al. 1993). Some cases of sarcoidal granulomatous response to tattoo granules (Fig. 13.16) or silicone implants may be followed by subsequent development of more widespread sarcoidosis, further supporting a systemic rather than localized disease in these patients (Hanada et al. 1985; Teuber et al. 1994).

#### Immunophenotype

The histiocytes in the sarcoidal granulomas are immunoreactive for CD68 and CD163. The lymphocytes present in sarcoidosis are predominantly CD3-positive and CD4-positive T-helper cells (de Jager et al. 2008). These findings are in keeping with the current understanding of the crucial role of T-cell activation in granuloma formation (Agostini et al. 2000; Chen and Moller 2008).

#### Genetics and Molecular Findings

The initial step in the formation of a sarcoidal granuloma involves recognition and phagocytosis of a putative antigen by the antigen-presenting cell (APC) (Co et al. 2004). The APC in turn presents any nondegradable particles to a T cell, a process that triggers a cellular immune response with the secretion of multiple cytokines including tumor necrosis factor (TNF- $\alpha$ ), interleukins (IL-12, IL-15, and IL-18), and macrophage inflammatory protein (MIP-1), which drive the formation of granulomas (Agostini et al. 2000). The T cells in sarcoidosis are polyclonal (Pfaltz et al. 2011).

Familial clustering of sarcoidosis has been well documented (Iannuzzi 1998). Having a firstdegree relative with sarcoidosis corresponds to a fivefold increase in one's risk of developing the disease (Rybicki et al. 2001). The most widely studied genes are those in the major histocompatibility complex on chromosome 6 which encode the human leukocyte antigens (HLAs). Various studies have correlated different HLA phenotypes with specific manifestations and severity of sarcoidosis. For example, HLA-B13 and HLA-B35 are associated with early disease onset, whereas HLA-A30, HLA-B8, HLA-DR3, and HLA-DR4 are associated with late disease onset (Smith et al. 2008). Studies on cytokine genes such as tumor necrosis factor (TNF) and interferon (IFN) and receptor genes such as Toll-like receptor (TRL4) and butyrophilin-like protein (BTNL2) also reveal possible links to sarcoidosis (Smith et al. 2008). The current data suggest a complex interplay between multiple genes and environmental factors in the pathogenesis of sarcoidosis, which makes genetic studies particularly challenging.

#### **Prognosis or Course**

While the majority of cases resolve spontaneously within 2–5 years, up to 10–30 % of cases may persist or progress (Hunninghake et al. 1999; Baughman et al. 2003). The maculopapular lesions have the best clinical outcome, whereas plaque-type lesions and lupus pernio usually run a chronic and progressive course (Veien et al. 1987;

James 1992; Samtsov 1992; Mañá et al. 1997). Fibrosis is an unfavorable and irreversible sequela of chronic sarcoidal granuloma.

#### **Differential Diagnosis**

Sarcoidosis remains a diagnosis of exclusion. The presence of sarcoidal granulomas in a biopsy should prompt a careful search for microorganisms, in particular fungi and mycobacteria, by Grocott's methenamine silver (GMS) and Ziehl-Neelsen or Fite stains. Although infectious granulomas are more likely to be necrotizing, suppurative, or "tuberculoid" (surrounded by lymphocytes), the absence of these features does not exclude an infectious etiology. Tissue culture is therefore advisable prior to the establishment of a diagnosis of sarcoidosis.

Foreign body granulomas may also mimic sarcoidosis. Examination of the tissue sections under polarized light is often helpful in identifying foreign materials. However, as discussed above, the presence of foreign bodies does not always exclude sarcoidosis. For cases in which the foreign body granulomas display a classic sarcoidal morphology, clinical work-up to rule out sarcoidosis should be considered.

Some cases of cutaneous T-cell lymphoma may consist of a prominent granulomatous component simulating sarcoidosis (Mainguene et al. 1993; Bessis et al. 1996; Telle et al. 1998). A high index of suspicion should be maintained when a lymphocytic infiltrate is present in addition to the epithelioid granulomas. Careful examination for epidermotropism and lymphocytic atypia, followed by immunophenotyping and/or molecular studies, will allow for correct diagnosis of granulomatous mycosis fungoides (Pfaltz et al. 2011). See Chaps. 4 and 6.

# **Granuloma Annulare**

## Introduction

Granuloma annulare is a relatively common and self-limited dermatologic condition characterized by palisaded granulomatous dermatitis and necrobiosis. Many possible pathogenic mechanisms have been proposed; however, none has been universally accepted (Dahl 1985). Cases may be subdivided into localized, generalized, subcutaneous, and perforating forms depending on their clinical and histopathologic presentations. Although most cases of granuloma annulare occur as an isolated phenomenon, its associations with a variety of medical and neoplastic conditions have also been described.

## **Clinical Features**

Granuloma annulare has a predilection for females and young patients under 30 years of age (Dahl 1993; Zax and Callen 1990). In general, the hands and feet are most frequently affected, while the face is often spared; however, involvement of virtually any skin sites has been reported.

The *classic localized form* typically manifests as a limited number of asymptomatic, skincolored, or pink papules or plaques with an annular or arcuate configuration in the absence of surface changes (Muhlbauer 1980). In the generalized form, there are over hundreds of small skincolored papules widely distributed over the trunk and, to a lesser degree, the extremities (Dabski and Winkelmann 1989). The subcutaneous form typically occurs in children (Felner et al. 1997; Grogg and Nascimento 2001), although rarely it may also occur in adults (De Aloe et al. 2006; Salomon et al. 1986). It is characterized by larger and deeper nodules located on the extremities, the buttocks, and/ or the scalp (Felner et al. 1997; Politz and Miller 1983). The rare *perforating form* accounts for approximately 5 % of cases and is more likely to affect older patients (Penas et al. 1997). The dorsal hands and other extensor surfaces of the extremities are the most common sites. These lesions often have a pustular or crusted surface owing to the perforating process.

The occurrence of granuloma annulare in patients with coexisting systemic diseases or malignancies has been well documented. Various studies have shown that approximately 10–20 % of patients with granuloma annulare also carry a diagnosis of diabetes (Dabski and Winkelmann

1989; Jelinek 1993; Studer et al. 1996). However, given the relatively high prevalence of diabetes in the general population, this may be a result of coincidence rather than true association (Smith et al. 1997). A different study failed to confirm any statistically significant association between granuloma annulare and type 2 diabetes (Nebesio et al. 2002). Another frequently reported association is human immunodeficiency virus infection (Cohen 1999; Ghadially et al. 1989; Jones and Harman 1989; O'Moore et al. 2000; Toro et al. 1999). Potential links to various neoplastic conditions have also been suggested. These include hematologic malignancies (both lymphomas and leukemias) and, less often, solid tumors (Barksdale et al. 1994; Cohen 2006). Although no definite association has been established, it is suggested that atypical presentation of granuloma annulare-such as those occurring on the face and in older patients-may warrant clinical work-up to exclude an underlying cancer (Li et al. 2003). Other less common associations include Sjögren's syndrome, autoimmune thyroiditis, uveitis, dyslipidemia, hypercalcemia, hepatitis C virus infection, BCG vaccination, and TNF- $\alpha$  treatment (Baker and Pehr 2006; Granel et al. 2000; Kakurai et al. 2001; Oz et al. 2003; Sumikawa et al. 2010; Vazquez-Lopez et al. 2003; Voulgari et al. 2008; Wu et al. 2012).

## Histopathology

The histologic hallmark of granuloma annulare is palisading granuloma with central necrobiosis (Fig. 13.17). The histiocytes are typically spindle in appearance, although occasional multinucleated giant cells may also be seen (Fig. 13.18). The central necrobiotic zone is composed of degenerated collagen which tends to appear more eosinophilic, swollen, and/or fragmented compared to the normal dermal collagen (Figs. 13.18 and 13.19). A variable amount of mucin is usually present (Fig. 13.19). The histiocytes tend to infiltrate in between collagen bundles at the periphery of the granuloma giving rise to an interstitial pattern. "Interstitial granuloma annulare" is used to describe cases which demonstrate a prominent interstitial pattern in the absence of palisading or necrobiosis (Fig. 13.20). There is usually a mild perivascular lymphocytic infiltrate with or without a few admixed eosinophils.

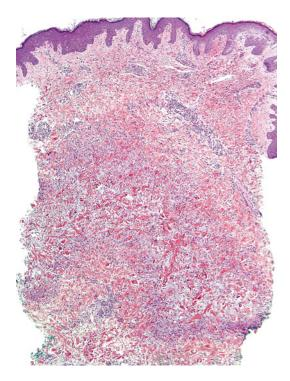

Fig. 13.17 Granuloma annulare. An annular infiltrate is present in the dermis

Sometimes a vaguely annular distribution of a mild perivascular lymphohistiocytic infiltrate may be the only clue to an early granuloma annulare. On rare occasions the lymphocytic infiltrate may be so brisk that it mimics a T-cell lymphoma (see section "Differential diagnosis" below) (Cota et al. 2012). Vascular changes including leukocytoclastic or granulomatous vasculitis and/ or thrombogenic vasculopathy are found to be a marker for underlying systemic diseases (Magro et al. 1996). Cases associated with systemic diseases are also more likely to contain scattered extravascular neutrophils (Magro et al. 1996). Such cases are virtually indistinguishable from "interstitial granulomatous dermatitis" (Peroni et al. 2012) and "palisaded and neutrophilic granulomatous dermatitis" on histologic grounds (Chu et al. 1994).

In the perforating form, a well-developed palisading granuloma comes in direct contact with the overlying invaginated epidermis which has a disrupted basal layer. This forms a perforating channel permitting transepidermal elimination of the necrobiotic collagen (Fig. 13.21). Subcutaneous granuloma annulare is characterized by numerous palisading granulomas located primarily within the subcutaneous fat, with or without involvement of the overlying dermis (Fig. 13.22).

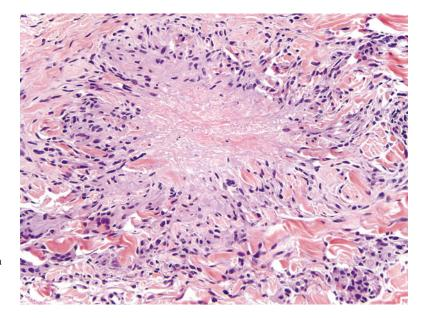

**Fig. 13.18** Granuloma annulare. Spindle-shaped histiocytes palisade around a central zone of necrobiosis composed of swollen and degenerated collagen

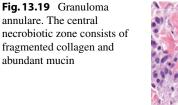

**Fig. 13.20** Interstitial granuloma annulare. In this example the histiocytes percolate between collagen bundles without palisading around a central necrobiotic zone. A mild perivascular lymphocytic infiltrate is also present

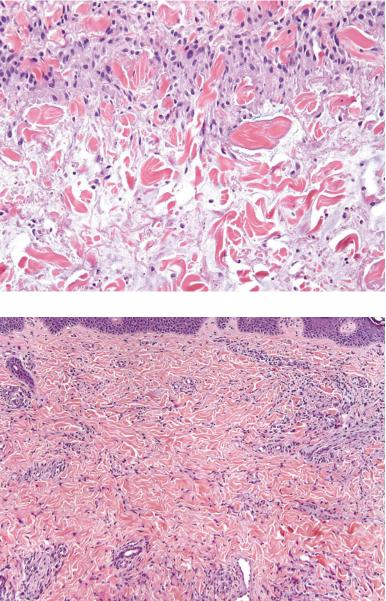

## Immunophenotype

The histiocytes in granuloma annulare are immunoreactive for CD68 and CD163. Staining for lysozyme is variable (Stefanaki et al. 2007). The lymphocytic infiltrate is comprised of mostly T cells, with CD4 predominating over CD8 in most cases except in those associated with immunodeficiency (Morris et al. 2002; Stefanaki et al. 2007).

## **Genetics and Molecular Findings**

A study has found clonal T cells in 2 of 15 cases (13 %) of granuloma annulare by T-cell receptor (TCR) gene rearrangement analysis (Pfaltz et al. 2011). Another study has detected T-cell clonality in 3 of 12 cases (25 %), but the clone was only demonstrable in one of the two biopsies obtained from the same patients (Dabiri et al. 2011).

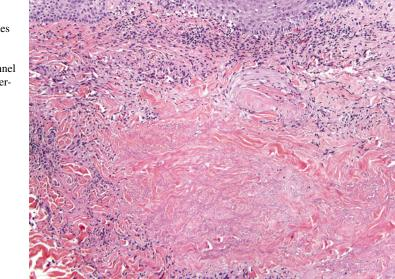

**Fig. 13.21** Perforating granuloma annulare. The palisading granuloma comes in direct contact with the invaginated epidermis, forming a perforating channel in the process of transepidermal elimination of the necrobiotic collagen

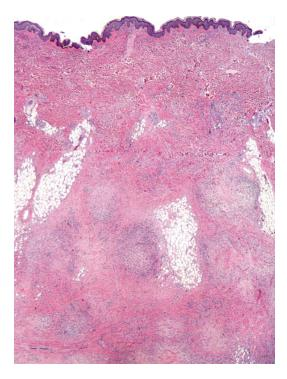

**Fig. 13.22** Subcutaneous granuloma annulare. Numerous palisading granulomas are present exclusively in the subcutaneous tissue

This "dual TCR-PCR" approach supports a false-positive result in some cases of granuloma annulare and is helpful in distinguishing these cases from granulomatous T-cell lymphoma.

## **Prognosis and Course**

More than half of the cases resolve spontaneously within 2 years of onset (Zax and Callen 1990; Dahl 1993). Recurrence at the same sites is not uncommon. The generalized form may result in anetoderma (Ozkan et al. 2000; Kiremitci et al. 2006). The possible role of biopsy in promoting resolution of granuloma annulare remains controversial (Levin et al. 2002; Wells and Smith 1963).

## **Differential Diagnosis**

Necrobiosis lipoidica is another palisading granulomatous dermatitis which may be difficult to distinguish from granuloma annulare. Clinically, the classic presentation of an orange plaque on the shin favors necrobiosis lipoidica. The granulomas in necrobiosis lipoidica tend to be organized horizontally resulting in a "layered" appearance. There is usually more extensive and prominent eosinophilic necrobiosis than in granuloma annulare. Other findings in favor of necrobiosis lipoidica include a conspicuous plasma cell infiltrate, the lack of an interstitial pattern, and the paucity of mucin.

Cutaneous infections caused by certain organisms, such as *Mycobacterium marinum* and *Borrelia burgdorferi*, may elicit an interstitial granulomatous dermatitis simulating interstitial granuloma annulare (Barr et al. 2003; Moreno et al. 2003). Borrelial infection may demonstrate "histiocytic pseudorosettes." Work-up for an infectious cause should be considered in patients with atypical clinical presentations and/or under immunosuppression.

Mycosis fungoides (MF) may contain a reactive granulomatous component in addition to the neoplastic lymphocytic infiltrate (LeBoit et al. 1988). In particular, interstitial MF is a rare variant in which the prominent interstitial distribution of the infiltrate closely mimics that of interstitial granuloma annulare (Su et al. 2002). While some of these cases may be recognized histologically based on the findings of epidermotropism and lymphocytic atypia, others may require molecular analysis to confirm a neoplastic T-cell clone. A study suggested the presence of pseudovascular clefts with "free-floating" collagen fibers as a helpful clue in identifying interstitial MF (Ferrara et al. 2010). Of note, interstitial granuloma annulare may be seen in association with mycosis fungoides, which further adds to the diagnostic challenge (Koochek et al. 2012).

#### References

- Agostini C, Adami F, Semenzato G. New pathogenetic insights into the sarcoid granuloma. Curr Opin Rheumatol. 2000;12(1):71–6.
- Al-Daraji W, Anandan A, Klassen-Fischer M, Auerbach A, Marwaha JS, Fanburg-Smith JC. Soft tissue Rosai-Dorfman disease: 29 new lesions in 18 patients, with detection of polyomavirus antigen in 3 abdominal cases. Ann Diagn Pathol. 2010;14(5):309–16. doi:10.1016/j.anndiagpath.2010.05.006.
- Alexandrescu DT, Kauffman CL, Ichim TE, Riordan NH, Kabigting F, Dasanu CA. Cutaneous sarcoidosis and malignancy: an association between sarcoidosis with skin manifestations and systemic neoplasia. Dermatol Online J. 2011;17(1):2.
- Amir ARA, Amr SS, Sheikh SS. Kikuchi-Fujimoto's disease: report of familial occurrence in two human leucocyte antigen-identical non-twin sisters. J Intern Med. 2002;252(1):79–83.
- Aqel N, Henry K, Woodrow D. Skin involvement in Kikuchi's disease: an immunocytochemical and immunofluorescence study. Virchows Arch. 1997; 430(4):349–52.
- Atwater AR, Longley BJ, Aughenbaugh WD. Kikuchi's disease: case report and a systemic review of cutaneous and histopathologic presentations. J Am Acad

Dermatol. 2008;59(1):130–6. doi:10.1016/j. jaad.2008.03.012.

- Baker K, Pehr K. Granuloma annulare associated with hypercalcemia secondary to hyperparathyroidism. Int J Dermatol. 2006;45(9):1118–20.
- Ball NJ, Kho GT, Martinka M. The histologic spectrum of cutaneous sarcoidosis: a study of twenty-eight cases. J Cutan Pathol. 2004;31(2):160–8.
- Barksdale SK, Perniciaro C, Halling KC, Strickler JG. Granuloma annulare in patients with malignant lymphoma: clinicopathologic study of thirteen new cases. J Am Acad Dermatol. 1994;31(1):42–8.
- Barr KL, Lowe L, Su LD. Mycobacterium marinum infection simulating interstitial granuloma annulare: a report of two cases. Am J Dermatopathol. 2003;25(2): 148–51.
- Baughman RP, Lower EE, du Bois RM. Sarcoidosis. Lancet. 2003;361(9363):1111–8.
- Bessis D, Sotto A, Farcet JP, Barneon G, Guilhou JJ. Granulomatous mycosis fungoides presenting as sarcoidosis. Dermatology. 1996;193(4):330–2.
- Bonetti F, Chilosi M, Menestrina F, Scarpa A, Pelicci PG, Amorosi E, et al. Immunohistological analysis of Rosai-Dorfman histiocytosis. A disease of S-100+ CD1- histiocytes. Virchows Arch A Pathol Anat Histopathol. 1987;411(2):129–35.
- Brenn T, Calonje E, Granter SR, Leonard N, Grayson W, Fletcher CD, et al. Cutaneous Rosai-Dorfman disease is a distinct clinical entity. Am J Dermatopathol. 2002;24(5):385–91.
- Brincker H. The sarcoidosis-lymphoma syndrome. Br J Cancer. 1986;54(3):467–73.
- Brincker H, Wilbek E. The incidence of malignant tumours in patients with respiratory sarcoidosis. Br J Cancer. 1974;29(3):247–51.
- Cangelosi JJ, Prieto VG, Ivan D. Cutaneous Rosai-Dorfman disease with increased number of eosinophils: coincidence or histologic variant? Arch Pathol Lab Med. 2011;135(12):1597–600. doi:10.5858/ arpa.2010-0554-CR.
- Chappell JA, Burkemper NM, Frater JL, Hurley MY. Cutaneous Rosai-Dorfman disease and morphea: coincidence or association? Am J Dermatopathol. 2009;31(5):487–9. doi:10.1097/ DAD.0b013e318196f883.
- Chen ES, Moller DR. Etiology of sarcoidosis. Clin Chest Med. 2008;29(3):365–77. doi:10.1016/j. ccm.2008.03.011. vii.
- Cheng CY, Sheng WH, Lo YC, Chung CS, Chen YC, Chang SC. Clinical presentations, laboratory results and outcomes of patients with Kikuchi's disease: emphasis on the association between recurrent Kikuchi's disease and autoimmune diseases. J Microbiol Immunol Infect. 2010;43(5):366–71. doi:10.1016/S1684-1182(10)60058-8.
- Chu P, Connolly MK, LeBoit PE. The histopathologic spectrum of palisaded and neutrophilic granulomatous dermatitis in patients with collagen vascular disease. Arch Dermatol. 1994;130(10):1278–83.
- Chu P, LeBoit PE. Histologic features of cutaneous sinus histiocytosis (Rosai-Dorfman disease): study of cases

both with and without systemic involvement. J Cutan Pathol. 1992;19(2):201–6.

- Co DO, Hogan LH, Il-Kim S, Sandor M. T cell contributions to the different phases of granuloma formation. Immunol Lett. 2004;92(1–2):135–42.
- Cohen PR. Granuloma annulare: a mucocutaneous condition in human immunodeficiency virus-infected patients. Arch Dermatol. 1999;135(11):1404–7.
- Cohen PR. Granuloma annulare, relapsing polychondritis, sarcoidosis, and systemic lupus erythematosus: conditions whose dermatologic manifestations may occur as hematologic malignancy-associated mucocutaneous paraneoplastic syndromes. Int J Dermatol. 2006;45(1):70–80.
- Costabel U, Guzman J, Baughman RP. Systemic evaluation of a potential cutaneous sarcoidosis patient. Clin Dermatol. 2007;25(3):303–11.
- Cota C, Ferrara G, Cerroni L. Granuloma annulare with prominent lymphoid infiltrates ("pseudolymphomatous" granuloma annulare). Am J Dermatopathol. 2012;34(3):259–62. doi:10.1097/ DAD.0b013e31822a2aca.
- Dabiri S, Morales A, Ma L, Sundram U, Kim YH, Arber DA, Kim J. The frequency of dual TCR-PCR clonality in granulomatous disorders. J Cutan Pathol. 2011;38(9):704–9. doi:10.1111/j.1600-0560.2011.01727.x.
- Dabski K, Winkelmann RK. Generalized granuloma annulare: clinical and laboratory findings in 100 patients. J Am Acad Dermatol. 1989;20(1):39–47.
- Dahl MV. Speculations on the pathogenesis of granuloma annulare. Australas J Dermatol. 1985;26(2):49–57.
- Dahl MV. Granuloma annulare. In: Fitzpatrick TB, Eisen AZ, Wolff K, et al., editors. Dermatology in general medicine. New York: McGraw-Hill; 1993.
- De Aloe G, Risulo M, Sbano P, De Nisi MC, Fimiani M. Subcutaneous granuloma annulare in an adult patient. J Eur Acad Dermatol Venereol. 2006;20(4):462–4.
- de Jager M, Blokx W, Warris A, Bergers M, Link M, Weemaes C, et al. Immunohistochemical features of cutaneous granulomas in primary immunodeficiency disorders: a comparison with cutaneous sarcoidosis. J Cutan Pathol. 2008;35(5):467–72. doi:10.1111/j.1600-0560.2007.00854.x.
- Elgart ML. Cutaneous sarcoidosis: definitions and types of lesions. Clin Dermatol. 1986;4(4):35–45.
- Felner EI, Steinberg JB, Weinberg AG. Subcutaneous granuloma annulare: a review of 47 cases. Pediatrics. 1997;100(6):965–7.
- Fernandez-Flores A, Bouso M, Alonso A, Manjon JA. The histiocytic component of cutaneous manifestations of Kikuchi disease expresses myeloperoxidase. Appl Immunohistochem Mol Morphol. 2008;16(2):202–3. doi:10.1097/PAI.0b013e318074c94c.
- Ferrara G, Crisman G, Zalaudek I, Argenziano G, Stefanato CM. Free-floating collagen fibers in interstitial mycosis fungoides. Am J Dermatopathol. 2010;32(4):352–6. doi:10.1097/DAD.0b013e3181b876d7.
- Foucar E, Rosai J, Dorfman RF, Eyman JM. Immunologic abnormalities and their significance in

sinus histiocytosis with massive lymphadenopathy. Am J Clin Pathol. 1984;82(5):515–25.

- Fujimoto Y, Kojima Y, Yamaguchi K. Cervical subacute lymphadenitis: a new clinicopathologic entity. Naika. 1972;20:920.
- George TI, Jones CD, Zehnder JL, Warnke RA, Dorfman RF. Lack of human herpesvirus 8 and Epstein-Barr virus in Kikuchi's histiocytic necrotizing lymphadenitis. Hum Pathol. 2003;34(2):130–5.
- Ghadially R, Sibbald RG, Walter JB, Haberman HF. Granuloma annulare in patients with human immunodeficiency virus infections. J Am Acad Dermatol. 1989;20(2 Pt 1):232–5.
- Go EJ, Jung YJ, Han SB, Suh BK, Kang JH. A case of Kikuchi-Fujimoto disease with autoimmune thyroiditis. Korean J Paediatr. 2012;55(11):445–8. doi:10.3345/kjp.2012.55.11.445.
- Govender D, Chetty R. Inflammatory pseudotumour and Rosai-Dorfman disease of soft tissue: a histological continuum? J Clin Pathol. 1997;50(1):79–81.
- Granel B, Serratrice J, Rey J, Bouvier C, Weiller-Merli C, Disdier R, et al. Chronic hepatitis C virus infection associated with a generalized granuloma annulare. J Am Acad Dermatol. 2000;43(5 Pt 2):918–9.
- Grogg KL, Nascimento AG. Subcutaneous granuloma annulare in childhood: clinicopathologic features in 34 cases. Pediatrics. 2001;107(3):E42.
- Haimovic A, Sanchez M, Judson MA, Prystowski S. Sarcoidosis: a comprehensive review and update for the dermatologist: part I. Cutaneous disease. J Am Acad Dermatol. 2012;66(5):699.e1–18. doi:10.1016/j. jaad.2011.11.965.
- Hanada K, Chiyoya S, Katabira Y. Systemic sarcoidal reaction in tattoo. Clin Exp Dermatol. 1985;10(5): 479–84.
- Hayakawa J, Mizukawa Y, Kurata M, Shiohara T. A syringotropic variant of cutaneous sarcoidosis: presentation of 3 cases exhibiting defective sweating responses. J Am Acad Dermatol. 2013;68(6):1016–21. doi:10.1016/j.jaad.2012.11.039.
- Hollingsworth HC, Peiper SC, Weiss LM, Raffeld M, Jaffe ES. An investigation of the viral pathogenesis of Kikuchi-Fujimoto disease. Lack of evidence for Epstein-Barr virus or human herpesvirus type 6 as the causative agents. Arch Pathol Lab Med. 1994;118(2):134–40.
- Hosoda Y, Sasagawa S, Yasuda N. Epidemiology of sarcoidosis: new frontiers to explore. Curr Opin Pulm Med. 2002;8(5):424–8.
- Hunninghake GW, Costabel U, Ando M, Baughman R, Cordier JF, du Bois R, et al. ATS/ERS/WASOG statement on sarcoidosis. American Thoracic Society/ European Respiratory Society/World Association of Sarcoidosis and other granulomatous disorders. Sarcoidosis Vasc Diffuse Lung Dis. 1999;16(2):149–73.
- Iannuzzi MC. Genetics of sarcoidosis. Monaldi Arch Chest Dis. 1998;53(6):609–13.
- Imanishi T, Akaza T, Kimura A, Tokunaga K, Gojobori T. Allele frequencies and haplotype frequencies for

HLA and complement loci in various ethnic groups. In: Tsuji K, Aizawa M, Sasazuki T, editors. HLA 1991, vol. 1. Oxford: Oxford University Press; 1992.

- Jaffe R, DeVaughn D, Langhoff E. Fascin and the differential diagnosis of childhood histiocytic lesions. Pediatr Dev Pathol. 1998;1(3):216–21.
- James DG. Lupus pernio. Lupus. 1992;1(3):129-31.
- Jelinek JE. Dermatology. In: Levin ME, O'Neal LW, Bowker JH, editors. The diabetic foot. 5th ed. St. Louis: Mosby Year Book; 1993.
- Ji J, Shu X, Li X, Sundquist K, Sundquist J, Hemminki K. Cancer risk in hospitalized sarcoidosis patients: a follow-up study in Sweden. Ann Oncol. 2009;20(6):1121– 6. doi:10.1093/annonc/mdn767.
- Jones SK, Harman RR. Atypical granuloma annulare in patients with the acquired immunodeficiency syndrome. J Am Acad Dermatol. 1989;20(2 Pt 1):299–300.
- Kakurai M, Kiyosawa T, Ohtsuki M, Nakagawa H. Multiple lesions of granuloma annulare following BCG vaccination: case report and review of the literature. Int J Dermatol. 2001;40(9):579–81.
- Kikuchi M. Lymphadenitis showing focal reticular cell hyperplasia with nuclear debris and phagocytosis. Acta Haematol Jpn. 1972;35:379–80.
- Kim JH, Kim YB, In SI, Kim YC, Han JH. The cutaneous lesions of Kikuchi's disease: a comprehensive analysis of 16 cases based on the clinicopathologic, immunohistochemical, and immunofluorescence studies with an emphasis on the differential diagnosis. Hum Pathol. 2010;41(9):1245–54. doi:10.1016/j.humpath.2010.02. 002.
- Kim YC, Triffet MK, Gibson LE. Foreign bodies in sarcoidosis. Am J Dermatopathol. 2000;22(5):408–12.
- Kiremitci U, Karagulle S, Topcu E, Gurel MS, Erdogan SS, Erdemir AT, et al. Generalized granuloma annulare resolving to anetoderma. Dermatol Online J. 2006;12(7):16.
- Kishor S, Turner ML, Borg BB, Kleiner DE, Cowen EW. Cutaneous sarcoidosis and primary biliary cirrhosis: a chance association or related diseases? J Am Acad Dermatol. 2008;58(2):326–35. doi:10.1016/j.jaad. 2007.07.031.
- Kong YY, Kong JC, Shi DR, Lu HF, Zhu XZ, Wang J, et al. Cutaneous Rosai-Dorfman disease. A clinical and histopathologic study of 25 cases in China. Am J Surg Pathol. 2007;31(3):341–50.
- Koochek A, Fink-Puches R, Cerroni L. Coexistence of patch stage mycosis fungoides and interstitial granuloma annulare in the same patient: a pitfall in the clinicopathologic diagnosis of mycosis fungoides. Am J Dermatopathol. 2012;34(2):198–202. doi:10.1097/ DAD.0b013e318230ee1c.
- Kroumpouzos G, Demierre MF. Cutaneous Rosai-Dorfman disease: histopathological presentation as inflammatory pseudotumor. A literature review. Acta Derm Venereol. 2002;82(4):292–6.
- Kuo TT, Chen TC, Lee LY, Lu PH. IgG4-positive plasma cells in cutaneous Rosai-Dorfman disease: an additional immunohistochemical feature and

possible relationship to IgG4-related sclerosing disease. J Cutan Pathol. 2009;36(10):1069–73. doi:10.1111/j.1600-0560.2008.01222.x.

- LeBoit PE, Zackheim HS, White Jr CR. Granulomatous variants of cutaneous T-cell lymphoma. The histopathology of granulomatous mycosis fungoides and granulomatous slack skins. Am J Surg Pathol. 1988;12(2):83–95.
- Lee YB, Lee JI, Park HJ, Cho BK, Oh ST. Interferonalpha induced sarcoidosis with cutaneous involvement along the lines of venous drainage. Ann Dermatol. 2011;23(2):239–41. doi:10.5021/ad.2011.23.2.239.
- Levin NA, Patterson JW, Yao LL, Wilson BB. Resolution of patch-type granuloma annulare lesions after biopsy. J Am Acad Dermatol. 2002;46(3):426–9.
- Levine PH, Jahan N, Murari P, Manak M, Jaffe ES. Detection of human herpesvirus-6 in tissues involved by sinus histiocytosis with massive lymphadenopathy (Rosai-Dorfman disease). J Infect Dis. 1992;166(2): 291–5.
- Li A, Hogan DJ, Sanusi D, Smoller BR. Granuloma annulare and malignant neoplasms. Am J Dermatopathol. 2003;25(2):113–6.
- Lin CW, Chang CL, Li CC, Chen YH, Lee WH, Hsu SM. Spontaneous regression of Kikuchi lymphadenopathy with oligoclonal T-cell populations favors a benign immune reaction over a T-cell lymphoma. Am J Clin Pathol. 2002;117(4):627–35.
- Lu CI, Kuo TT, Wong WR, Hong HS. Clinical and histopathologic spectrum of cutaneous Rosai-Dorfman disease in Taiwan. J Am Acad Dermatol. 2004;51(6):931–9.
- Luppi M, Barozzi P, Garber R, Maiorana A, Bonacorsi G, Artusi T, et al. Expression of human herpesvirus-6 antigens in benign and malignant lymphoproliferative diseases. Am J Pathol. 1998;153(3):815–23.
- Magro CM, Crowson AN, Regauer S. Granuloma annulare and necrobiosis lipoidica tissue reactions as a manifestation of systemic disease. Hum Pathol. 1996;27(1):50–6.
- Mainguene C, Picard O, Audouin J, Le Tourneau A, Jagueux M, Diebold J. An unusual case of mycosis fungoides presenting as sarcoidosis or granulomatous mycosis fungoides. Am J Clin Pathol. 1993;99(1):82–6.
- Mangas C, Fernández-Figueras MT, Fité E, Fernández-Chico N, Sàbat M, Ferrándiz C. Clinical spectrum and histological analysis of 32 cases of specific cutaneous sarcoidosis. J Cutan Pathol. 2006;33(12):772–7.
- Mañá J, Marcoval J, Graells J, Salazar A, Peyrí J, Pujol R. Cutaneous involvement in sarcoidosis. Relationship to systemic disease. Arch Dermatol. 1997;133(7): 882–8.
- Maric I, Pittaluga S, Dale JK, Niemela JE, Delsol G, Diment J, et al. Histologic features of sinus histiocytosis with massive lymphadenopathy in patients with autoimmune lymphoproliferative syndrome. Am J Surg Pathol. 2005;29(7):903–11.
- Mehraein Y, Wagner M, Remberger K, Fuzesi L, Middel P, Kaptur S, et al. Parvovirus B19 detected in Rosai-

Dorfman disease in nodal and extranodal manifestations. J Clin Pathol. 2006;59(12):1320–6.

- Moore JC, Zhao X, Nelson EL. Concomitant sinus histiocytosis with massive lymphadenopathy (Rosai-Dorfman Disease) and diffuse large B-cell lymphoma: a case report. J Med Case Rep. 2008;2:70. doi:10.1186/1752-1947-2-70.
- Moreno C, Kutzner H, Palmedo G, Goerttler E, Carrasco L, Requena L. Interstitial granulomatous dermatitis with histiocytic pseudorosettes: a new histopathologic pattern in cutaneous borreliosis. Detection of Borrelia burgdorferi DNA sequences by a highly sensitive PCR-ELISA. J Am Acad Dermatol. 2003;48(3):376–84.
- Morris SD, Cerio R, Paige DG. An unusual presentation of diffuse granuloma annulare in an HIV-positive patient – immunohistochemical evidence of predominant CD8 lymphocytes. Clin Exp Dermatol. 2002;27(3):205–8.
- Motta L, McMenamin ME, Thomas MA, Calonje E. Crystal deposition in a case of cutaneous Rosai-Dorfman disease. Am J Dermatopathol. 2005;27(4):339–42.
- Muhlbauer JE. Granuloma annulare. J Am Acad Dermatol. 1980;3(3):217–30.
- Nebesio CL, Lewis C, Chuang TY. Lack of an association between granuloma annulare and type 2 diabetes mellitus. Br J Dermatol. 2002;146(1):122–4.
- Newman LS, Rose CS, Maier LA. Sarcoidosis. N Engl J Med. 1997;336(17):1224–34.
- North J, Mully T. Alpha-interferon induced sarcoidosis mimicking metastatic melanoma. J Cutan Pathol. 2011;38(7):585–9. doi:10.1111/j.1600-0560.2011. 01702.x.
- O'Malley DP, Duong A, Barry TS, Chen S, Hibbard MK, Ferry JA, et al. Co-occurrence of Langerhans cell histiocytosis and Rosai-Dorfman disease: possible relationship of two histiocytic disorders in rare cases. Mod Pathol. 2010;23(12):1616–23. doi:10.1038/ modpathol.2010.157.
- O'Moore EJ, Nandawni R, Uthayakumar S, Nayagam AT, Darley CR. HIV-associated granuloma annulare (HAGA): a report of six cases. Br J Dermatol. 2000;142(5):1054–6.
- Ortonne N, Fillet AM, Kosuge H, Bagot M, Frances C, Wechsler J. Cutaneous Destombes-Rosai-Dorfman disease: absence of detection of HHV-6 and HHV-8 in skin. J Cutan Pathol. 2002;29(2):113–8.
- Oz O, Tursen U, Yildirim O, Kaya TI, Ikizoglu G. Uveitis associated with granuloma annulare. Eur J Ophthalmol. 2003;13(1):93–5.
- Ozkan S, Fetil E, Izler F, Pabucçuoğlu U, Yalçin N, Güneş AT. Anetoderma secondary to generalized granuloma annulare. J Am Acad Dermatol. 2000;42(2 Pt 2):335–8.
- Papaioannou G, Speletas M, Kaloutsi V, Pavlitou-Tsiontsi A. Histiocytic necrotizing lymphadenitis (Kikuchi-Fujimoto disease) associated with antiphospholipid syndrome: case report and literature review. Ann Hematol. 2002;81(12):732–5.
- Paradela S, Lorenzo J, Martínez-Gómez W, Yebra-Pimentel T, Valbuena L, Fonseca E. Interface dermati-

tis in skin lesions of Kikuchi-Fujimoto's disease: a histopathological marker of evolution into systemic lupus erythematosus? Lupus. 2008;17(12):1127–35. doi:10.1177/0961203308092161.

- Paulli M, Bergamaschi G, Tonon L, Viglio A, Rosso R, Facchetti F, et al. Evidence for a polyclonal nature of the cell infiltrate in sinus histiocytosis with massive lymphadenopathy (Rosai-Dorfman disease). Br J Haematol. 1995;91(2):415–8.
- Penas PF, Jones-Caballero M, Fraga J, Sánchez-Pérez J, García-Díez A. Perforating granuloma annulare. Int J Dermatol. 1997;36(5):340–8.
- Peroni A, Colato C, Schena D, Gisondi P, Girolomoni G. Interstitial granulomatous dermatitis: a distinct entity with characteristic histological and clinical pattern. Br J Dermatol. 2012;166(4):775–83. doi:10.1111/j.1365-2133.2011.10727.x.
- Perrin C, Michiels JF, Lacour JP, Chagnon A, Fuzibet JG. Sinus histiocytosis (Rosai-Dorfman disease) clinically limited to the skin. An immunohistochemical and ultrastructural study. J Cutan Pathol. 1993;20(4):368–74.
- Pfaltz K, Kerl K, Palmedo G, Kutzner H, Kempf W. Clonality in sarcoidosis, granuloma annulare, and granulomatous mycosis fungoides. Am J Dermatopathol. 2011;33(7):659–62. doi:10.1097/ DAD.0b013e318222f906.
- Pileri SA, Facchetti F, Ascani S, Sabattini E, Poggi S, Piccioli M, et al. Myeloperoxidase expression by histiocytes in Kikuchi's and Kikuchi-like lymphadenopathy. Am J Pathol. 2001;159(3):915–24.
- Pilichowska ME, Pinkus JL, Pinkus GS. Histiocytic necrotizing lymphadenitis (Kikuchi-Fujimoto disease): lesional cells exhibit an immature dendritic cell phenotype. Am J Clin Pathol. 2009;131(2):174–82. doi:10.1309/AJCP7V1QHJLOTKKJ.
- Politz MJ, Miller ML. Subcutaneous granuloma annulare of the foot. An atypical case report. J Am Podiatry Assoc. 1983;73(3):146–52.
- Quaglino P, Tomasini C, Novelli M, Colonna S, Bernengo MG. Immunohistologic findings and adhesion molecule pattern in primary pure cutaneous Rosai-Dorfman disease with xanthomatous features. Am J Dermatopathol. 1998;20(4):393–8.
- Ratzinger G, Zelger BG, Zelger B. Is there a true association between Rosai-Dorfman disease and malignancy? Br J Dermatol. 2003;149(5):1085–6.
- Rosai J, Dorfman RF. Sinus histiocytosis with massive lymphadenopathy: a newly recognized benign clinicopathologic entity. Arch Pathol. 1969;87(1):63–70.
- Rosai J, Dorfman RF. Sinus histiocytosis with massive lymphadenopathy: a pseudolymphomatous benign disorder. Analysis of 34 cases. Cancer. 1972;30(5):1174–88.
- Rybicki BA, Major M, Popovich Jr J, Maliarik MJ, Iannuzzi MC. Racial differences in sarcoidosis incidence: a 5-year study in a health maintenance organization. Am J Epidemiol. 1997;145(3):234–41.
- Rybicki BA, Iannuzzi MC, Frederick MM, Thompson BW, Rossman MD, Bresnitz EA, et al. Familial aggregation of sarcoidosis: A Case Control Etiologic Study

of Sarcoidosis (ACCESS). Am J Respir Crit Care Med. 2001;164(11):2085–91.

- Salomon RJ, Gardepe SF, Woodley DR. Deep granuloma annulare in adults. Int J Dermatol. 1986;25(2):109–12.
- Samtsov AV. Cutaneous sarcoidosis. Int J Dermatol. 1992;31(6):385–91.
- Santana A, Lessa B, Galrão L, Lima I, Santiago M. Kikuchi-Fujimoto's disease associated with systemic lupus erythematosus: case report and review of the literature. Clin Rheumatol. 2005;24(1):60–3.
- Selim A, Ehrsam E, Atassi MB, Khachemoune A. Scar sarcoidosis: a case report and brief review. Cutis. 2006;78(6):418–22.
- Shusang V, Marelli L, Beynon H, Davies N, Patch D, Dhillon AP, et al. Autoimmune hepatitis associated with Kikuchi-Fujimoto's disease. Eur J Gastroenterol Hepatol. 2008;20(1):79–82.
- Smith G, Brownell I, Sanchez M, Prystowsky S. Advances in the genetics of sarcoidosis. Clin Genet. 2008;73(5):401– 12. doi:10.1111/j.1399-0004.2008.00970.x.
- Smith MD, Downie JB, DiCostanzo D. Granuloma annulare. Int J Dermatol. 1997;36(5):326–33.
- Song JY, Lee J, Park DW, Sohn JW, Suh SI, Kim IS, et al. Clinical outcome and predictive factors of recurrence among patients with Kikuchi's disease. Int J Infect Dis. 2009;13(3):322–6. doi:10.1016/j.ijid.2008.06.022.
- Sopeña B, Rivera A, Vázquez-Triñanes C, Fluiters E, González-Carreró J, del Pozo M, et al. Semin Arthritis Rheum. 2012;41(6):900–6. doi: 10.1016/j.semarthrit. 2011.11.001.
- Spies J, Foucar K, Thompson CT, LeBoit PE. The histopathology of cutaneous lesions of Kikuchi's disease (necrotizing lymphadenitis): a report of five cases. Am J Surg Pathol. 1999;23(9):1040–7.
- Stebbing C, van der Walt J, Ramadan G, Inusa B. Rosai-Dorfman disease: a previously unreported association with sickle cell disease. BMC Clin Pathol. 2007;7:3.
- Stefanaki K, Tsivitanidou-Kakourou T, Stefanaki C, Valari M, Argyrakos T, Konstantinidou CV, et al. Histological and immunohistochemical study of granuloma annulare and subcutaneous granuloma annulare in children. J Cutan Pathol. 2007;34(5):392–6.
- Stockman DL, Rosenberg J, Bengana C, Suster S, Plaza JA. Verrucous cutaneous sarcoidosis: case report and review of this unusual variant of cutaneous sarcoidosis. Am J Dermatopathol. 2013;35(2):273–6. doi:10.1097/DAD.0b013e318262ed4c.
- Studer EM, Calza AM, Saurat JH. Precipitating factors and associated diseases in 84 patients with granuloma annulare: a retrospective study. Dermatology. 1996;193(4):364–8.
- Su LD, Kim YH, LeBoit PE, Swetter SM, Kohler S. Interstitial mycosis fungoides: a variant of mycosis fungoides resembling granuloma annulare and inflammatory morphea. J Cutan Pathol. 2002;29(3):135–41.
- Sumikawa Y, Ansai S, Kimura T, Nakamura J, Inui S, Katayama I. Interstitial type granuloma annulare associated with Sjogren's syndrome. J Dermatol. 2010;37(5):493–5. doi:10.1111/j.1346-8138.2010. 00865.x.

- Sumiyoshi Y, Kikuchi M, Oshima K, Yoneda S, Kobari S, Takeshita M, et al. Human herpesvirus-6 genomes in histiocytic necrotizing lymphadenitis (Kikuchi's disease) and other forms of lymphadenitis. Am J Clin Pathol. 1993;99(5):609–14.
- Tanaka T, Ohmori M, Yasunaga S, Ohshima K, Kikuchi M, Sasazuki T. DNA typing of HLA class II genes (HLA-DR, -DQ, and –DP) in Japanese patients with histiocytic necrotizing lymphadenitis (Kikuchi's disease). Tissue Antigens. 1999;54(3):246–53.
- Telle H, Koeppel MC, Jreissati M, Andrac L, Horschowski N, Sayag J. Granulomatous mycosis fungoides. Eur J Dermatol. 1998;8(7):506–10.
- Teuber SS, Howell LP, Yoshida SH, Gershwin ME. Remission of sarcoidosis following removal of silicone gel breast implants. Int Arch Allergy Immunol. 1994;105(4):404–7.
- Thawerani H, Sanchez RL, Rosai J, Dorfman RF. The cutaneous manifestations of sinus histiocytosis with massive lymphadenopathy. Arch Dermatol. 1978; 114(2):191–7.
- Toro JR, Chu P, Yen TS, LeBoit PE. Granuloma annulare and human immunodeficiency virus infection. Arch Dermatol. 1999;135(11):1341–6.
- Vassilakopoulos TP, Pangalis GA, Siakantaris MP, Levidou G, Yiakoumis X, Floudas C, et al. Kikuchi's lymphadenopathy: a relative rare but important cause of lymphadenopathy in Greece, potentially associated with antiphospholipid syndrome. Rheumatol Int. 2010;30(7):925–32. doi:10.1007/s00296-009-1077-2.
- Vazquez-Lopez F, Pereiro Jr M, Manjon Haces JA, Gonzalez Lopez MA, Soler Sanchez T, Fernandez Coto T, et al. Localized granuloma annulare and autoimmune thyroiditis in adult women: a casecontrol study. J Am Acad Dermatol. 2003;48(4): 517–20.
- Veien NK, Stahl D, Brodthagen H. Cutaneous sarcoidosis in Caucasians. J Am Acad Dermatol. 1987;16(3 pt 1): 534–40.
- Veinot JP, Eidus L, Jabi M. Soft tissue Rosai Dorfman disease mimicking inflammatory pseudotumor: a diagnostic pitfall. Pathology. 1998;30(1):14–6.
- Voulgari PV, Markatseli TE, Exarchou SA, Zioga A, Drosos AA. Granuloma annulare induced by antitumour necrosis factor therapy. Ann Rheum Dis. 2008;67(4):567–70.
- Walsh NM, Hanly JG, Tremaine R, Murray S. Cutaneous sarcoidosis and foreign bodies. Am J Dermatopathol. 1993;15(3):203–7.
- Wang KH, Cheng CJ, Hu CH, Lee WR. Coexistence of localized Langerhans cell histiocytosis and cutaneous Rosai-Dorfman disease. Br J Dermatol. 2002;147(4): 770–4.
- Wang KH, Chen WY, Liu HN, Huang CC, Lee WR, Hu CH. Cutaneous Rosai-Dorfman disease: clinicopathological profiles, spectrum and evaluation of 21 lesions in six patients. Br J Dermatol. 2006;154(2): 277–86.
- Wells RS, Smith MA. The natural history of granuloma annulare. Br J Dermatol. 1963;75:199–205.

- Wu W, Robinson-Bostom L, Kokkotou E, Jung HY, Kroumpouzos G. Dyslipidemia in granuloma annulare: a case-control study. Arch Dermatol. 2012;148(10):1131–6.
- Yen A, Fearneyhough P, Raimer SS, Hudnall SD. EBVassociated Kikuchi's histiocytic necrotizing lymphadenitis with cutaneous manifestations. J Am Acad Dermatol. 1997;36(2 Pt 2):342–6.
- Yu JB, Liu WP, Zuo Z, Tang Y, Liao DY, Ji H, et al. Rosai-Dorfman disease: clinicopathologic, immunohistochemical and etiologic study of 16 cases. Zhonghua Bing Li Xue Za Zhi. 2007;36(1):33–8.
- Zax RH, Callen JP. Granulomatous reactions. In: Sams WM, Lynch PJ, editors. Principles and practice of dermatology. New York: Churchill Livingstone; 1990.
- Zhang WP, Wang JH, Wang WQ, Chen XQ, Wang Z, Li YF, et al. An association between parvovirus B19 and Kikuchi-Fujimoto disease. Viral Immunol. 2007; 20(3):421–8.
- Zhang X, Hyjek E, Vardiman J. A subset of Rosai-Dorfman disease exhibits features of IgG4-related disease. Am J Clin Pathol. 2013;139(5):622–32. doi:10.1309/AJCPARC3YQ0KLIOA.