# Chapter 5 Prostate Cancer

Deborah A. Kuban, Karen E. Hoffman, Paul Corn, and Curtis Pettaway

## Introduction

Prostate cancer is one of the most common malignancies in American men, second only to non-melanoma skin cancer. In 2009, an estimated 192,280 new cases of prostate cancer were diagnosed in the United States, and about 27,360 men died of this disease [1]. The median age at diagnosis is 68 years, and the risk of developing the disease increases in men with advancing age, in those with an affected first-degree relative, and in African American men. The behavior of prostate cancer can vary from a microscopic, well-differentiated cancer with a slow clinical course to an aggressive, poorly differentiated cancer with the potential to invade and spread. Men with prostate cancer can be broadly staged as having localized disease (confined to the prostate), regional disease (i.e., spread to periprostatic fat, seminal vesicles, or pelvic lymph nodes), or distant disease (which metastasizes most commonly to distant lymph nodes and bone).

Current American Joint Committee on Cancer staging definitions for the extent of disease are outlined in Table 5.1. Since the introduction of serum prostate-specific antigen (PSA) testing in the 1990s, most cases of prostate cancer have been diagnosed while the disease is confined to the prostate. "Localized" (i.e., nonmetastatic) prostate cancer is further categorized into "low-risk," "intermediate-risk," and "high-risk"

D.A. Kuban (🖂) • K.E. Hoffman

#### C. Pettaway Department of Urology, The University of Texas MD Anderson Cancer Center, Houston, TX, USA

Department of Radiation Oncology, The University of Texas MD Anderson Cancer Center, 1515 Holcombe Boulevard, Unit 1202, Houston, TX 77030, USA e-mail: dakuban@mdanderson.org

P. Corn

Department of GU Medical Oncology, The University of Texas MD Anderson Cancer Center, Houston, TX, USA

M.A. Rodriguez et al. (eds.), 60 Years of Survival Outcomes at The University of Texas MD Anderson Cancer Center, DOI 10.1007/978-1-4614-5197-6\_5, © Springer Science+Business Media New York 2013

ClinicalTxPrimary tumor cannot be assessedT0No evidence of primary tumorT1Clinically inapparent tumor neither palpable nor visible by imagingT1aTumor incidental histologic finding in 5% or less of tissue resectedT1bTumor incidental histologic finding in more than 5% of tissue resectedT1cTissue identified by needle biopsy (e.g., because of elevated PSA)T2Tumor confined within the prostateT2aTumor involves one-half of one lobe or lessT2bTumor involves one-half of one lobe or lessT2cTumor involves toth lobesT3Tumor involves toth lobesT3Tumor involves toth lobesT3Tumor involves toth lobesT3Tumor involves toth lobesT4Tumor involves toth lobesT3Tumor involves toth lobesT4Tumor involves toth lobesT4Tumor involves toth lobesT4Tumor involves toth lobesT4Tumor invades the seminal vesicle(s)T4Tumor invades the seminal vesicle(s)T4Tumor invades adjacent structures other than seminal vesicles such as external sphincter, rectum, bladder, levator muscles and/or pelvic wallPT2cOrgan confined pT2cpT2bUnilateral, involving more than one-half of side but not both sides pT2cpT3Extraprostatic extension pT3apT3aExtraprostatic extension pT3bpT3bSeminal vesicle invasionpT4Invasion of rectum, levator muscles, and/or pelvic wallRegional l	Primary tumor (T)					
ToNon-Vienter Annual NumberT0No evidence of primary tumorT1Clinically inapparent tumor neither palpable nor visible by imagingT1aTumor incidental histologic finding in 5% or less of tissue resectedT1bTumor incidental histologic finding in more than 5% of tissue resectedT1cTissue identified by needle biopsy (e.g., because of elevated PSA)T2Tumor involves one-half of one lobe or lessT2aTumor involves one-half of one lobe but not both lobesT2Tumor involves both lobesT3Tumor extends through the prostatic capsuleT3aExtracapsular extension (unilateral or bilateral)T3bTumor involves adjacent structures other than seminal vesiclessuch as external sphincter, rectum, bladder, levator muscles and/or pelvic wallPT2Organ confinedpT2zDilateral, involving one-half of one side or lesspT2zBilateral diseasepT2zBilateral diseasepT3Extraprostatic extensionpT3aExtraprostatic extensionpT3bSeminal vesicle invasionpT3aExtraprostatic extensionpT3bSeminal vesicle invasionpT3bSeminal vesicle invasionpT4Invasion of rectum, levator muscles, and/or pelvic wallRegional lymph nodes were not assessedNoNo regional lymph node metastasisN1Metastases in regional lymph node(s)PtxRegional lymph node not sampled pN0NoNo positive regional lymph node(	Clinical					
T1Clinically inapparent tumor neither palpable nor visible by imagingT1aTumor incidental histologic finding in 5% or less of tissue resectedT1bTumor incidental histologic finding in more than 5% of tissue resectedT1cTissue identified by needle biopsy (e.g., because of elevated PSA)T2Tumor confined within the prostateT2aTumor involves one-half of one lobe or lessT2bTumor involves more than one-half of one lobe but not both lobesT2cTumor involves both lobesT3Tumor extends through the prostatic capsuleT3aExtracapsular extension (unilateral or bilateral)T3bTumor invades the seminal vesicle(s)T4Tumor is fixed or invades adjacent structures other than seminal vesicles such as external sphincter, rectum, bladder, levator muscles and/or pelvic wallPathologic (pT)pT2Organ confined pT2apT2aUnilateral, involving more than one-half of side but not both sides pT2cpT3aExtraprostatic extension pT3apT3bSeminal vesicle invasionpT3bSeminal vesicle invasionpT3bSeminal vesicle invasionpT4Invasion of rectum, levator muscles, and/or pelvic wallRegional lymph nodes were not assessedN0No regional lymph node metastasisN1Metastases in regional lymph node(s)Pathologic (pN)pNxRegional lymph node not sampled pN0NoNo jositive regional lymph node(s)Distant metastasisM1Distant metastasisM1 <td< td=""><td>Tx</td><td>Primary tumor cannot be assessed</td></td<>	Tx	Primary tumor cannot be assessed				
T1aTumor incidental histologic finding in 5% or less of tissue resectedT1bTumor incidental histologic finding in more than 5% of tissue resectedT1cTissue identified by needle biopsy (e.g., because of elevated PSA)T2Tumor confined within the prostateT2aTumor involves one-half of one lobe or lessT2bTumor involves more than one-half of one lobe but not both lobesT2cTumor involves more than one-half of one lobe but not both lobesT2cTumor involves both lobesT3aExtracapsular extension (unilateral or bilateral)T3bTumor invades the seminal vesicle(s)T4Tumor is fixed or invades adjacent structures other than seminal vesicles such as external sphincter, rectum, bladder, levator muscles and/or pelvic wallPathologic (pT)pT2Organ confined pT2apT3aExtrapostatic extension pT3apT3aExtraprostatic extension pT3bpT3bSeminal vesicle invasion pT3apT4Invasion of rectum, levator muscles, and/or pelvic wallRegional lymph nodes (N)Cliniccal NxRegional lymph node metastasisN1Metastases in regional lymph node(s)Pathologic (pN)pNxRegional lymph node not sampled pN0No opositive regional lymph nodespN1Metastases in regional lymph node(s)Distant metastasisM1Distant metastasisM1Distant metastasisM1Distant metastasisM1Distant me	T0	No evidence of primary tumor				
T1bTumor incidental histologic finding in more than 5% of tissue resectedT1cTissue identified by needle biopsy (e.g., because of elevated PSA)T2Tumor confined within the prostateT2aTumor involves one-half of one lobe or lessT2bTumor involves more than one-half of one lobe but not both lobesT3Tumor extends through the prostatic capsuleT3aExtracapsular extension (unilateral or bilateral)T3bTumor involves both lobesT4Tumor is fixed or invades adjacent structures other than seminal vesiclessuch as external sphincter, rectum, bladder, levator muscles and/or pelvic wallPathologic (pT)pT2Organ confinedpT2aUnilateral, involving one-half of one side or lesspT2bUnilateral, involving one than one-half of side but not both sidespT2cBilateral diseasepT3Extraprostatic extensionpT3aExtraprostatic extensionpT3bSeminal vesicle invasionpT4Invasion of rectum, levator muscles, and/or pelvic wallRegional lymph nodes (N)ClinicalNxRegional lymph node metastasisN1Metastases in regional lymph node(s)Pathologic (pN)pN0No positive regional lymph nodespN1Metastases in regional lymph nodespN1Metastases in regional lymph node(s)Distant metastasisM1Distant metastasisM1Distant metastasisM1Distant metastasisM1Distant metastasisM1	T1	Clinically inapparent tumor neither palpable nor visible by imaging				
T1cTissue identified by needle biopsy (e.g., because of elevated PSA)T2Tumor confined within the prostateT2aTumor involves one-half of one lobe or lessT2bTumor involves more than one-half of one lobe but not both lobesT2cTumor involves more than one-half of one lobe but not both lobesT3Tumor extends through the prostatic capsuleT3aExtracapsular extension (unilateral or bilateral)T3bTumor invades the seminal vesicle(s)T4Tumor is fixed or invades adjacent structures other than seminal vesicles such as external sphincter, rectum, bladder, levator muscles and/or pelvic wallPathologic (pT)pT2Organ confinedpT2aUnilateral, involving one-half of one side or lesspT2bUnilateral, involving more than one-half of side but not both sidespT2cBilateral diseasepT3aExtraprostatic extensionpT3bSeminal vesicle invasionpT3Extraprostatic extensionpT3bSeminal vesicle invasionpT4Invasion of rectum, levator muscles, and/or pelvic wallRegional lymph nodes were not assessedN0No regional lymph node metastasisN1Metastases in regional lymph node(s)Pathologic (pN)Pistant metastasisM1Metastases in regional lymph node(s)Distant metastasisMilM1Distant metastasisM1Distant metastasisM1Distant metastasisM1Distant metastasisM1Distant lymph no	T1a	Tumor incidental histologic finding in 5% or less of tissue resected				
T2Tumor confined within the prostateT2aTumor involves one-half of one lobe or lessT2bTumor involves more than one-half of one lobe but not both lobesT2cTumor involves both lobesT3Tumor extends through the prostatic capsuleT3aExtracapsular extension (unilateral or bilateral)T3bTumor invades the seminal vesicle(s)T4Tumor is fixed or invades adjacent structures other than seminal vesicles such as external sphincter, rectum, bladder, levator muscles and/or pelvic wallPathologic (pT)pT2Organ confinedpT2aUnilateral, involving one-half of one side or lesspT2bUnilateral, involving more than one-half of side but not both sidespT2cBilateral diseasepT3bExtraprostatic extensionpT3bSeminal vesicle invasionpT4Invasion of rectum, levator muscles, and/or pelvic wallRegional lymph nodes were not assessedN1Metastases in regional lymph node(s)Pathologic (pN)pNxRegional lymph node metastasisN1Metastases in regional lymph node(s)Ptathologic (pN)Invasion of rectum, levator muscles, and/or pelvic wallRegional lymph nodes were not assessedN0No regional lymph node (s)Ptathologic (pN)pNxRegional lymph node not sampledpN0No positive regional lymph node(s)Distant metastasisM1Distant metastasisM1Distant metastasisM1Distant metastasis <td< td=""><td>T1b</td><td colspan="5"></td></td<>	T1b					
T2aTumor involves one-half of one lobe or lessT2bTumor involves more than one-half of one lobe but not both lobesT2cTumor rextends through the prostatic capsuleT3aExtracapsular extension (unilateral or bilateral)T3bTumor invades the seminal vesicle(s)T4Tumor in fixed or invades adjacent structures other than seminal vesicles such as external sphincter, rectum, bladder, levator muscles and/or pelvic wallPathologic (pT)pT2Organ confined pT2apT2aUnilateral, involving one-half of one side or less pT2bpT3Extraprostatic extension pT3apT3aExtraprostatic extension pT3apT4Invasion of rectum, levator muscles, and/or pelvic wallRegional lymph nodes (N)Clinical NxRegional lymph nodes were not assessed N0 No regional lymph node metastasisN1Metastases in regional lymph node(s)Pixtan metastasisMM0No distant metastasisM1Distant metastasisM1aNon-regional lymph node(s)M1bBone	T1c	e e				
T2bTumor involves more than one-half of one lobe but not both lobesT2cTumor involves both lobesT3Tumor extends through the prostatic capsuleT3aExtracapsular extension (unilateral or bilateral)T3bTumor invades the seminal vesicle(s)T4Tumor is fixed or invades adjacent structures other than seminal vesicles such as external sphincter, rectum, bladder, levator muscles and/or pelvic wallPathologic (pT)pT2Organ confined pT2apT2aUnilateral, involving one-half of one side or less pT2bpT2aBilateral diseasepT3Extraprostatic extension pT3aExtraprostatic extension pT3bSeminal vesicle invasionpT4Invasion of rectum, levator muscles, and/or pelvic wallRegional lymph nodes NO No regional lymph nodes were not assessedN1Metastases in regional lymph node(s)PixtRegional lymph nodes pixter extensionpixtRegional lymph node not sampled pixter extensionpixtMetastases in regional lymph node(s)Distant metastasisMitMitant metastasisMitant Non-regional lymph node(s)Mitant metastasisMitant Non-regional lymph node(s)Mitant metastasisMitant Non-regional lymph node(s)Mitant metastasisMitant Non-regional lymph node(s)Mitant Non-re	T2					
T2cTumor involves both lobesT3Tumor extends through the prostatic capsuleT3aExtracapsular extension (unilateral or bilateral)T3bTumor invades the seminal vesicle(s)T4Tumor is fixed or invades adjacent structures other than seminal vesicles such as external sphincter, rectum, bladder, levator muscles and/or pelvic wallPathologic (pT)Vertamon (provide)pT2Organ confinedpT2Unilateral, involving one-half of one side or lesspT2bUnilateral, involving more than one-half of side but not both sidespT2Bilateral diseasepT3Extraprostatic extensionpT3aExtraprostatic extensionpT3bSeminal vesicle invasionpT3Extraprostatic extensionpT3bSeminal vesicle invasionpT4Invasion of rectum, levator muscles, and/or pelvic wallRegional lymph nodes (N)ClinicalVariant Metastases in regional lymph node(s)PNxRegional lymph node metastasisN1Metastases in regional lymph nodespN4No regional lymph node(s)PN4Metastases in regional lymph node(s)pN5Metastases in regional lymph node(s)M0No distant metastasisM1Distant metastasisM1Distant metastasisM1Distant metastasisM1Distant metastasisM1Distant metastasisM1Distant metastasisM1Distant metastasisM1Distant metastasisM1Distant meta	T2a	Tumor involves one-half of one lobe or less				
T3Tumor extends through the prostatic capsuleT3aExtracapsular extension (unilateral or bilateral)T3bTumor invades the seminal vesicle(s)T4Tumor is fixed or invades adjacent structures other than seminal vesicles such as external sphincter, rectum, bladder, levator muscles and/or pelvic wallPathologic (pT)pT2Organ confined pT2apT2Unilateral, involving one-half of one side or less pT2bpT2Bilateral diseasepT3Extraprostatic extension pT3apT4Invasion of rectum, levator muscles, and/or pelvic wallRegional lymph nodes (N)ClinicalNxRegional lymph nodes were not assessedN0No regional lymph node metastasisN1Metastases in regional lymph node(s)Physic (pN)pNxRegional lymph node not sampled pN0No distant metastasisM1Distant metastasisM1<	T2b	Tumor involves more than one-half of one lobe but not both lobes				
T3aExtracapsular extension (unilateral or bilateral)T3bTumor invades the seminal vesicle(s)T4Tumor is fixed or invades adjacent structures other than seminal vesicles such as external sphincter, rectum, bladder, levator muscles and/or pelvic wallPathologic (pT)pT2Organ confined pT2apT2aUnilateral, involving one-half of one side or less pT2bpT2cBilateral diseasepT3Extraprostatic extension pT3apT3Extraprostatic extension pT34pT4Invasion of rectum, levator muscles, and/or pelvic wallRegional lymph nodes (N)ClinicalNxRegional lymph nodes were not assessedN0No regional lymph node metastasisN1Metastases in regional lymph node(s)Phologic (pN)pNxRegional lymph node not sampled pN0No positive regional lymph nodespN1Metastases in regional lymph node(s)Distant metastasisM1Distant metastasisM1Distant metastasisM1aNon-regional lymph node(s)M1bBone	T2c	Tumor involves both lobes				
T3bTumor invades the seminal vesicle(s)T4Tumor is fixed or invades adjacent structures other than seminal vesicles such as external sphincter, rectum, bladder, levator muscles and/or pelvic wallPathologic (pT)pT2Organ confined pT2apT2aUnilateral, involving one-half of one side or less pT2bpT2bUnilateral, involving more than one-half of side but not both sides pT2cpT3Extraprostatic extension pT3apT3Extraprostatic extension pT3apT4Invasion of rectum, levator muscles, and/or pelvic wallRegional lymph notes (N)ClinicalNxRegional lymph nodes were not assessedN0No regional lymph nodes were not assessedN1Metastases in regional lymph node(s)PNxRegional lymph node not sampled pN0pN1Metastases in regional lymph node(s)Distant metastasisM1Distant metastasisM1Distant metastasisM1aNon-regional lymph node(s)	T3	Tumor extends through the prostatic capsule				
T4Tumor is fixed or invades adjacent structures other than seminal vesicles such as external sphincter, rectum, bladder, levator muscles and/or pelvic wallPathologic (pT)pT2Organ confined pT2apT2aUnilateral, involving one-half of one side or less pT2bpT2bUnilateral, involving more than one-half of side but not both sides pT2cpT3Extraprostatic extension pT3apT3Extraprostatic extension pT3bpT4Invasion of rectum, levator muscles, and/or pelvic wallRegional lymph noder cetum, levator muscles, and/or pelvic wallRegional lymph nodes were not assessedNXRegional lymph nodes were not assessedN1Metastases in regional lymph node(s)Pathologic (pN)pNxRegional lymph node not sampled pN0pN1Metastases in regional lymph node(s)Distant metastasisM1Distant metastasisM1Distant metastasisM1Mor-regional lymph node(s)M1aNon-regional lymph node(s)	T3a	Extracapsular extension (unilateral or bilateral)				
such as external sphincter, rectum, bladder, levator muscles and/or pelvic wallPathologic (pT)pT2Organ confinedpT2aUnilateral, involving one-half of one side or lesspT2bUnilateral, involving more than one-half of side but not both sidespT2cBilateral diseasepT3Extraprostatic extensionpT3Extraprostatic extensionpT3Seminal vesicle invasionpT4Invasion of rectum, levator muscles, and/or pelvic wallRegional lymph nodes vere not assessedN0No regional lymph nodes were not assessedN1Metastases in regional lymph node(s)PMNRegional lymph node not sampledpN1Metastases in regional lymph nodespN1Metastases in regional lymph node(s)Distant metastasisM1Distant metastasisM1Distant metastasisM1Distant metastasisM1aNon-regional lymph node(s)M1bBone	T3b	Tumor invades the seminal vesicle(s)				
pT2Organ confinedpT2aUnilateral, involving one-half of one side or lesspT2bUnilateral, involving more than one-half of side but not both sidespT2cBilateral diseasepT3Extraprostatic extensionpT3aExtraprostatic extensionpT3bSeminal vesicle invasionpT4Invasion of rectum, levator muscles, and/or pelvic wallRegional lymph nodes were not assessedNxRegional lymph nodes were not assessedN1Metastases in regional lymph node(s)PXxRegional lymph node not sampledpN0No positive regional lymph nodespN1Metastases in regional lymph node(s)Distant metastasisM1M1Distant metastasisM1Mo isitant metastasisM1Mor-regional lymph node(s)M1Mor-regional lymph node(s)	T4	such as external sphincter, rectum, bladder, levator muscles and/or				
pT2Organ confinedpT2aUnilateral, involving one-half of one side or lesspT2bUnilateral, involving more than one-half of side but not both sidespT2cBilateral diseasepT3Extraprostatic extensionpT3aExtraprostatic extensionpT3bSeminal vesicle invasionpT4Invasion of rectum, levator muscles, and/or pelvic wallRegional lymph nodes were not assessedNxRegional lymph nodes were not assessedN1Metastases in regional lymph node(s)PXxRegional lymph node not sampledpN0No positive regional lymph nodespN1Metastases in regional lymph node(s)Distant metastasisM1M1Distant metastasisM1Mo isitant metastasisM1Mor-regional lymph node(s)M1Mor-regional lymph node(s)	Pathologic (pT)					
pT2aUnilateral, involving one-half of one side or lesspT2bUnilateral, involving more than one-half of side but not both sidespT2cBilateral diseasepT3Extraprostatic extensionpT3aExtraprostatic extensionpT3bSeminal vesicle invasionpT4Invasion of rectum, levator muscles, and/or pelvic wallRegional lymph nodes (N)ClinicalNxRegional lymph nodes were not assessedN0No regional lymph node metastasisN1Metastases in regional lymph node(s)Pathologic (pN)pN1Metastases in regional lymph nodespN1Metastases in regional lymph node(s)Distant metastasisM1Distant metastasisM1Distant metastasisM1Distant metastasisM1aNon-regional lymph node(s)M1bBone		Organ confined				
pT2bUnilateral, involving more than one-half of side but not both sidespT2cBilateral diseasepT3Extraprostatic extensionpT3aExtraprostatic extensionpT3bSeminal vesicle invasionpT4Invasion of rectum, levator muscles, and/or pelvic wallRegional lymph notes (N)ClinicalNxRegional lymph nodes were not assessedN0No regional lymph node metastasisN1Metastases in regional lymph node(s)Pathologic (pN)pNxRegional lymph node not sampledpN1Metastases in regional lymph nodespN1Metastases in regional lymph node(s)Distant metastasisMIM1Distant metastasisM1Mo-regional lymph node(s)M1aNon-regional lymph node(s)M1bBone	pT2a	-				
pT2cBilateral diseasepT3Extraprostatic extensionpT3aExtraprostatic extensionpT3bSeminal vesicle invasionpT4Invasion of rectum, levator muscles, and/or pelvic wallRegional lymph roce muscles, and/or pelvic wallRegional lymph roce muscles, and/or pelvic wallNxRegional lymph nodes were not assessedN0No regional lymph node metastasisN1Metastases in regional lymph node(s)Physic (pN)pNxRegional lymph node not sampledpN1Metastases in regional lymph nodespN1Metastases in regional lymph node(s)Distant metastasisMiM0No distant metastasisM1Distant metastasisM1aNon-regional lymph node(s)M1bBone	pT2b	-				
pT3aExtraprostatic extensionpT3bSeminal vesicle invasionpT4Invasion of rectum, levator muscles, and/or pelvic wallRegional lymph nodes (N)ClinicalNxRegional lymph nodes were not assessedN0No regional lymph node metastasisN1Metastases in regional lymph node(s)Pathologic (pN)pNxRegional lymph node not sampledpN0No positive regional lymph nodespN1Metastases in regional lymph node(s)Distant metastasisMM0No distant metastasisM1Distant metastasisM1aNon-regional lymph node(s)M1bBone	pT2c					
pT3bSeminal vesicle invasionpT4Invasion of rectum, levator muscles, and/or pelvic wallRegional lymph nodes (N)ClinicalNxRegional lymph nodes were not assessedN0No regional lymph node metastasisN1Metastases in regional lymph node(s)Pathologic (pN)pNxRegional lymph node not sampledpN0No positive regional lymph nodespN1Metastases in regional lymph node(s)Distant metastasisMM0No distant metastasisM1Distant metastasisM1Distant metastasisM1aNon-regional lymph node(s)M1bBone	pT3	Extraprostatic extension				
pT4Invasion of rectum, levator muscles, and/or pelvic wallRegional lymph nodes (N)ClinicalNxRegional lymph nodes were not assessedN0No regional lymph node metastasisN1Metastases in regional lymph node(s)Pathologic (pN)pNxRegional lymph node not sampledpN0No positive regional lymph nodespN1Metastases in regional lymph node(s)Distant metastasis (M)M0No distant metastasisM1Distant metastasisM1Distant metastasisM1Distant metastasisM1aNon-regional lymph node(s)M1bBone	pT3a	Extraprostatic extension				
Regional lymph nodes (N)ClinicalNxRegional lymph nodes were not assessedN0No regional lymph node metastasisN1Metastases in regional lymph node(s)Pathologic (pN)pNxRegional lymph node not sampledpN0No positive regional lymph nodespN1Metastases in regional lymph node(s)Distant metastasis (M)M0No distant metastasisM1Distant metastasisM1aNon-regional lymph node(s)M1bBone	pT3b	Seminal vesicle invasion				
ClinicalNxRegional lymph nodes were not assessedN0No regional lymph node metastasisN1Metastases in regional lymph node(s)Pathologic (pN)Negional lymph node not sampledpNxRegional lymph node not sampledpN0No positive regional lymph nodespN1Metastases in regional lymph node(s)Distant metastasisMoM0No distant metastasisM1Distant metastasisM1aNon-regional lymph node(s)M1bBone	pT4	Invasion of rectum, levator muscles, and/or pelvic wall				
NxRegional lymph nodes were not assessedN0No regional lymph node metastasisN1Metastases in regional lymph node(s)Pathologic (pN)pNxRegional lymph node not sampledpN0No positive regional lymph nodespN1Metastases in regional lymph node(s)Distant metastasisM0No distant metastasisM1Distant metastasisM1aNon-regional lymph node(s)M1bBone	Regional lymph nod	des (N)				
N0No regional lymph node metastasisN1Metastases in regional lymph node(s)Pathologic (pN)pNxRegional lymph node not sampledpN0No positive regional lymph nodespN1Metastases in regional lymph node(s)Distant metastasis (M)M0No distant metastasisM1Distant metastasisM1aNon-regional lymph node(s)M1bBone	Clinical					
N1Metastases in regional lymph node(s)Pathologic (pN)pNxRegional lymph node not sampledpN0No positive regional lymph nodespN1Metastases in regional lymph node(s)Distant metastasis (M)M0No distant metastasisM1Distant metastasisM1aNon-regional lymph node(s)M1bBone	Nx	Regional lymph nodes were not assessed				
Pathologic (pN)pNxRegional lymph node not sampledpN0No positive regional lymph nodespN1Metastases in regional lymph node(s)Distant metastasis (M)M0No distant metastasisM1Distant metastasisM1aNon-regional lymph node(s)M1bBone	N0	No regional lymph node metastasis				
pNxRegional lymph node not sampledpN0No positive regional lymph nodespN1Metastases in regional lymph node(s)Distant metastasis (M)No distant metastasisM0No distant metastasisM1Distant metastasisM1aNon-regional lymph node(s)M1bBone	N1	Metastases in regional lymph node(s)				
pN0No positive regional lymph nodespN1Metastases in regional lymph node(s)Distant metastasisMoM0No distant metastasisM1Distant metastasisM1aNon-regional lymph node(s)M1bBone	Pathologic (pN)					
pN1Metastases in regional lymph node(s)Distant metastasisMoM0No distant metastasisM1Distant metastasisM1aNon-regional lymph node(s)M1bBone	pNx	Regional lymph node not sampled				
Distant metastasis (M)       M0     No distant metastasis       M1     Distant metastasis       M1a     Non-regional lymph node(s)       M1b     Bone	pN0	No positive regional lymph nodes				
M0No distant metastasisM1Distant metastasisM1aNon-regional lymph node(s)M1bBone	pN1	Metastases in regional lymph node(s)				
M1Distant metastasisM1aNon-regional lymph node(s)M1bBone	Distant metastasis	(M)				
M1aNon-regional lymph node(s)M1bBone	M0	No distant metastasis				
M1b Bone	M1	Distant metastasis				
	M1a	Non-regional lymph node(s)				
M1c Other site(s) with or without bone disease	M1b					
	M1c	Other site(s) with or without bone disease				

 Table 5.1 Prostate cancer staging by 2009 American Joint Committee on Cancer staging system

PSA prostate-specific antigen

Category	Tumor characteristics
Very low risk	T1a; Gleason score ≤6; PSA <10 ng/mL; fewer than 3 biopsy cores positive, ≤50% cancer in each core; and PSA density <0.15 ng/mL/g
Low	T1-T2a, Gleason score 2–6, and PSA <10 ng/mL
Intermediate	T2b-T2c, Gleason score 7, or PSA 10-20 ng/mL
High	T3a, Gleason score 8–10, or PSA >20 ng/mL
Very high	T3b-T4
Metastatic	Any T, N1, M0; or any T, any N, M1

 Table 5.2
 National Comprehensive Cancer Network categorization of recurrence risk (v.1.2010)

PSA prostate-specific antigen

groups on the basis of the extent of local disease, Gleason score, and PSA level. These groups, which reflect the potential (or actual) spread beyond the prostate and the likelihood of recurrence after treatment, are commonly used to guide pretreatment evaluations and treatment recommendations. The current National Comprehensive Cancer Network risk categories are listed in Table 5.2.

In this chapter, we present six decades of the MD Anderson Cancer Center prostate cancer experience.

#### **Historical Perspective**

Diagnosing and staging of prostate cancer have evolved over the past six decades. Historically, prostate cancer was diagnosed when men developed obstructive or irritative urinary symptoms, palpable soft tissue metastases, or symptomatic bony metastases (i.e., back or hip pain). The introduction of PSA testing in the 1990s, however, dramatically changed the stage at which prostate cancer was diagnosed [2], in most cases shifting from an advanced metastatic stage at diagnosis to an asymptomatic, localized, and highly curable stage.

Radiologic advances over the past six decades have led to improved methods of identifying men with only local disease or with disease that has spread only to local lymph node basins. In the 1940s and 1950s, plain radiographs were available for diagnostic purposes. Plain radiographs can visualize bone changes but cannot visualize pelvic lymph node involvement. Lymphangiograms were introduced in the 1960s and used throughout the 1990s to image pelvic lymph nodes [3]. Computed tomographic scans were developed in the 1970s, adopted in the 1980s, and continue to be used to evaluate pelvic lymph nodes. Bone scans, introduced in the 1970s, are still used to evaluate men for bone metastases. In addition, endorectal magnetic resonance imaging is used in selected cases to visualize tissue planes and to define the local extent of disease. These imaging advances have improved the accuracy of identifying disease extent at presentation and have no doubt led to stage migration.

Along with advances in scanning technologies, surgical techniques have been refined as well. The anatomic radical prostatectomy technique, described in the early 1980s [4], improved urinary continence and sexual function after surgical resection based on enhanced visualization and precise dissection in a relatively bloodless field. Radical prostatectomy subsequently became a more common treatment for prostate cancer, and a nerve-sparing radical prostatectomy technique was introduced at MD Anderson Cancer Center in the 1990s. The administration of novel therapeutic strategies, such as targeted molecular systemic agents, before radical prostatectomy among patients with high-risk prostate cancer was established in the late 1990s as a mechanism with which to rapidly evaluate both tissue and molecular effects of new potential agents affecting prostate cancer [5]. Recently, less invasive robotic prostatectomy techniques have been adopted that provide enhanced magnification for even greater precision.

The introduction of urologic oncology fellowships provided an opportunity for physicians to refine their surgical technique and enhance their oncologic knowledge base before practicing independently [6]. The first urologic oncology fellowship at MD Anderson Cancer Center was in the early 1970s, and we continue to train four urologic oncology fellows annually.

Radiotherapeutic techniques have also evolved over the past several decades. The introduction of three-dimensional computed tomography-based planning in the 1990s improved targeting in radiotherapy. The development of intensity-modulated radiation therapy improved dose delivery in the 2000s and permitted the escalation of radiation dose [7]. These dose-escalated treatments led to improved treatment outcome in localized prostate cancer, as shown in a randomized trial at MD Anderson Cancer Center [8]. In addition, the integration of hormone therapy with radiotherapy for men with localized and locally advanced prostate cancer led to improved prostate cancer survival rates [9, 10]. Currently, altered radiation fractionation to improve prostate cancer outcome is being investigated at MD Anderson.

Androgen ablative therapy was introduced in the 1940s and remains the primary systemic therapy for men with metastatic or locally advanced prostate cancer [11]. The methods of delivering androgen ablative therapy have changed over time and include maximum androgen blockade and intermittent androgen ablation. Systemic treatment options for men with castrate-resistant prostate cancer are limited; however, improved survival rates after administration of docetaxel were established in 2004 [12]. Clinical trials at MD Anderson are investigating cytotoxic agents, targeted agents, and immunotherapy to improve outcome for men with castrate-resistant prostate cancer.

Currently, in a large portion of men diagnosed with prostate cancer, the disease is still localized to the prostate. There are several treatment options for these men that offer similar efficacy but have different side effect profiles. Therefore, increased attention is being focused on the long-term sequelae of treatment and the impact of treatment on quality of life during treatment selection and treatment evaluation [13]. Ongoing clinical trials at MD Anderson are evaluating the effects of prostate cancer diagnosis and treatments on quality of life. In addition, active surveillance (frequent monitoring with no immediate cancer-directed treatment) is being studied at MD Anderson in men with early disease who may not require intervention and can therefore be spared the adverse effects of treatment and in those with comorbidities that render prostate cancer therapy unnecessary.

### The MD Anderson Cancer Center Experience

In total, 28,891 men presented to MD Anderson with a diagnosis of prostate cancer from March 1944 through December 2004. Of this group, 13,711 had no prior treatment for their cancer. Excluding men treated elsewhere and those diagnosed with other primary cancers (except superficial skin cancers), 6,675 men received definitive primary treatment for prostate cancer at MD Anderson and made up the cohort for analysis. Survival was calculated from the date of initial presentation to MD Anderson.

The number of patients presenting by decade is shown in Table 5.3. This number increased considerably over time, from 59 in 1944–1954 to 3,979 in 1995–2004, reflecting both the growth of MD Anderson and the national increase in prostate cancer diagnoses. Diagnoses increased nationally because of improved cancer detection, population growth, longer life expectancies, and the aging population. Of note, the number of prostate cancer patients tripled between 1975–1984 (n=529) and 1985–1994 (n=1,631), when serum PSA testing became more widespread. Awareness of the potential benefits of early detection with use of PSA testing led to its adoption in early detection programs in the late 1980s at MD Anderson Cancer Center. The widespread use of PSA testing in the 1990s is also reflected in the larger proportion of men with localized disease in later decades; this proportion had remained stable at about 30% through 1984 but increased to 73% in the 1995–2004 period. The proportion of men with localized disease is smaller than that seen nationally, however, because MD Anderson is a referral center that draws men with more advanced cancer.

Over the 60-year period, survival rates after prostate cancer diagnosis have improved significantly at MD Anderson (P < 0.0001). As illustrated in Fig. 5.1, 5-year survival rates increased from 18.6% to 92.5%, and 10-year survival rates increased from 8.5% to 82.5%. Lengthened survival was the result of both the larger proportion of men being diagnosed with localized disease, when cure is more likely, and the improvements in prostate cancer treatment at MD Anderson, particularly for men with localized and regional disease. Stage migration was a consequence of implementing improved imaging at MD Anderson that could better distinguish men with localized

	SEER stage at presentation						
	Local	Regional	Distant	Unstaged	Total		
Decade	[No. (%) of men diagnosed]						
1944–1954	18 (30.5)	2 (3.4)	34 (57.6)	5 (8.5)	59 (100.0)		
1955–1964	74 (33.9)	26 (11.9)	104 (47.7)	14 (6.4)	218 (100.0)		
1965–1974	73 (28.2)	60 (23.2)	119 (45.9)	7 (2.7)	259 (100.0)		
1975–1984	174 (32.9)	203 (38.4)	147 (27.8)	5 (0.9)	529 (100.0)		
1985–1994	760 (46.6)	642 (39.4)	171 (10.5)	58 (3.6)	1,631 (100.0)		
1995-2004	2,914 (73.2)	770 (19.4)	172 (4.3)	123 (3.1)	3,979 (100.0)		
Total	4,013 (60.1)	1,703 (25.5)	747 (11.2)	212 (3.2)	6,675 (100.0)		

Table 5.3 Prostate cancer stage distribution by decade

SEER Surveillance, Epidemiology, and End Results program

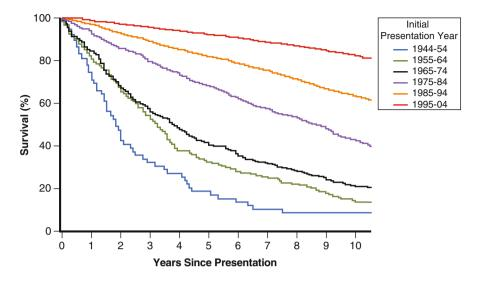

Fig. 5.1 Overall survival rates for patients with prostate cancer (1944-2004) (P < 0.0001, log-rank test for trend).

disease and regional disease while identifying men with earlier metastatic disease. This contributed to increased survival rates among all groups over time. In addition, improvements in overall health contributed to men living longer over time.

In men with localized disease at diagnosis, 5-year survival rates increased from 38.9% to 96.0%, and 10-year survival increased from 22.2% to 87.3% (Fig. 5.2; P < 0.0001). Significant improvements were also seen in men with regional disease (Fig. 5.3; P < 0.0001) and in men with distant disease at diagnosis (Fig. 5.4; P < 0.0001). In men with distant disease at diagnosis, 5-year survival rates increased from 11.8% to 38.8%, and 10-year rates increased from 2.9% to 16.9%. Androgen deprivation therapy was the mainstay of systemic treatment throughout this period. The benefit of docetaxel for castrate-resistant prostate cancer was not established until 2004; therefore, improvements from docetaxel are not reflected in this analysis.

The significant improvements in prostate-cancer survival over the past six decades reflect the development and implementation of advances in imaging, surgery, radiotherapy, and medical oncology at MD Anderson. In addition, the adoption of routine PSA testing and subsequent earlier diagnosis of prostate cancer have contributed to improved prostate cancer survival.

## **Current Management Approach**

Our current approach to the management of prostate cancer is stratified by using "risk group" criteria and anticipated life expectancy. After initial diagnosis by PSA and prostate biopsy, pelvic imaging and a bone scan are obtained for selected men at

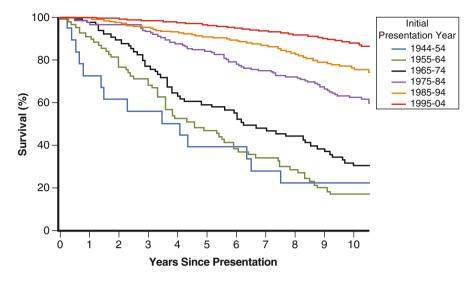

Fig. 5.2 Survival rates for patients with local (SEER stage) prostate cancer (1944–2004) (P < 0.0001, log-rank test for trend).

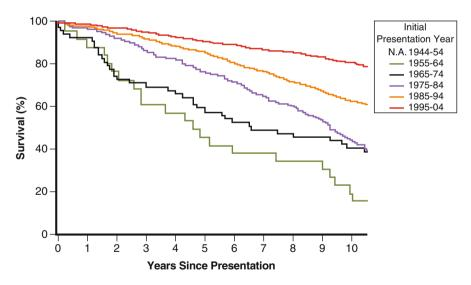

**Fig. 5.3** Survival rates for patients with regional (SEER stage) prostate cancer (1944–2004) (P < 0.0001, log-rank test for trend). Because of the very small number of individuals with regional prostate cancer seen from 1944 to 1954, data from this period were excluded. N.A., not applicable.

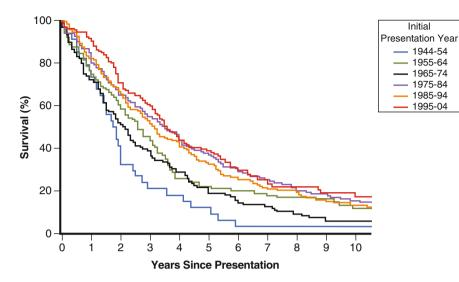

Fig. 5.4 Survival rates for patients with distant (SEER stage) prostate cancer (1944–2004) (P < 0.0001, log-rank test for trend).

increased risk of disease spread beyond the prostate. Men with localized prostate cancer are offered treatment options on the basis of their overall health, prostate size, pubic bone geometry, and urinary function; these patients can often select from several suitable treatment choices, which include active surveillance, external beam radiotherapy, radical prostatectomy, brachytherapy, and cryotherapy.

Men with low-risk disease or those with a short life expectancy may forgo treatment and instead be monitored for progression of symptoms. For men with highrisk disease and for some men with intermediate-risk disease, androgen deprivation therapy is administered along with external beam radiotherapy. Men with nodal involvement are treated with androgen ablation, and locoregional radiation therapy is administered to some men. Men with metastatic disease are treated with systemic therapy. When appropriate, patients are offered enrollment in clinical trials.

To help patients assimilate all of the complex data associated with their disease process, treatment options, and quality-of-life effects, the Multidisciplinary Prostate Cancer Clinic was established at MD Anderson in 2004. In this setting, patients with localized prostate cancer are seen simultaneously by a urologist and radiation oncologist with a medical oncology consultation as appropriate. Patient visits are facilitated by an advanced practice nurse who helps patients navigate through the treatment selection process [14].

In the future, driven by new knowledge gained through the MD Anderson Cancer Center Prostate Cancer Specialized Program of Research Excellence (SPORE) Program, we anticipate that molecular classifications of prostate cancer will be used to define prognosis and guide management. This move toward personalized medicine should reduce the number of cases of overtreatment and undertreatment in men with prostate cancer.

#### 5 Prostate Cancer

Among those requiring treatment strategies to reduce the morbidity of local therapies, maintaining quality of life is paramount. Ongoing investigations at MD Anderson will help elucidate the appropriate length of androgen deprivation therapy, the optimal fractionation of radiotherapy, and the optimal time for administration of radiotherapy after prostatectomy. In addition, ongoing laboratory and clinical studies of cytotoxic, targeted, and immunotherapeutic agents will lead to the development of more effective systemic therapies for men with castrate-resistant prostate cancer, the type that presents the greatest threat to life.

Acknowledgements The authors would like to thank and acknowledge Dr. Vikas Kundra and Dr. David Swanson for their contributions regarding the history and advancement of the fields of radiology and urology, respectively.

### References

- 1. Estimated New Cancer Cases and Deaths by Sex, US, 2009. Cancer Facts & Figures 2009. Vol. 2010: American Cancer Society.
- Catalona WJ, Smith DS, Ratliff TL, Basler JW. Detection of organ-confined prostate cancer is increased through prostate-specific antigen-based screening. JAMA. 1993;270(8):948–54.
- 3. Darget R. The detection of lymph node invasions in tumors of the bladder and prostate [in French]. J Urol Nephrol (Paris). 1964;70:423–4.
- Walsh PC, Donker PJ. Impotence following radical prostatectomy: insight into etiology and prevention. J Urol. 1982;128(3):492–7.
- Pettaway CA, Pisters LL, Troncoso P, et al. Neoadjuvant chemotherapy and hormonal therapy followed by radical prostatectomy: feasibility and preliminary results. J Clin Oncol. 2000;18(5):1050–7.
- Rosser CJ, Kamat AM, Pendleton J, et al. Impact of fellowship training on pathologic outcomes and complication rates of radical prostatectomy. Cancer. 2006;107(1):54–9.
- Zelefsky MJ, Fuks Z, Hunt M, et al. High dose radiation delivered by intensity modulated conformal radiotherapy improves the outcome of localized prostate cancer. J Urol. 2001;166(3):876–81.
- Kuban DA, Tucker SL, Dong L, et al. Long-term results of the MD Anderson randomized dose-escalation trial for prostate cancer. Int J Radiat Oncol Biol Phys. 2008;70(1):67–74.
- D'Amico AV, Chen MH, Renshaw AA, Loffredo M, Kantoff PW. Androgen suppression and radiation vs radiation alone for prostate cancer: a randomized trial. JAMA. 2008;299(3):289–95.
- 10. Bolla M, Gonzalez D, Warde P, et al. Improved survival in patients with locally advanced prostate cancer treated with radiotherapy and goserelin. N Engl J Med. 1997;337(5):295–300.
- Huggins C. Effect of orchiectomy and irradiation on cancer of the prostate. Ann Surg. 1942;115(6):1192–200.
- Tannock IF, de Wit R, Berry WR, et al. Docetaxel plus prednisone or mitoxantrone plus prednisone for advanced prostate cancer. N Engl J Med. 2004;351(15):1502–12.
- Sanda MG, Dunn RL, Michalski J, et al. Quality of life and satisfaction with outcome among prostate-cancer survivors. N Engl J Med. 2008;358(12):1250–61.
- Madsen LT, Craig C, Kuban D. A multidisciplinary prostate cancer clinic for newly diagnosed patients: developing the role of the advanced practice nurse. Clin J Oncol Nurs. 2009;13(3): 305–9.