# 6 Complications of Ophthalmic Regional Anesthesia

Robert C. (Roy) Hamilton

Administering anesthesia blocks for ophthalmic surgery was, in the past, the exclusive domain of the ophthalmologist; however, more and more anesthesiologists are now performing these blocks worldwide. Anesthesiologists now routinely perform many ophthalmic blocks at eye clinics or surgery centers and most of them have expertise that is equal or superior to that of the average ophthalmologist. When anesthesiologists perform ophthalmic blocks, it is advisable to communicate with the ophthalmologist about the relevant anatomy of the eye in question.

# Training of the Ophthalmic Regional Anesthesiologist

Sound knowledge of orbital anatomy, ophthalmic physiology, and the pharmacology of anesthesia and ophthalmic drugs are prerequisites before embarking on orbital regional anesthesia techniques; such information should then be augmented by training in techniques obtained in clinical settings from practitioners with wide experience and knowledge in the field.<sup>1</sup> Neophytes go through an obligatory "learning curve," the gradient of which can be greatly reduced by exposure to expert instruction and supervision.<sup>2</sup> Cadaver dissection is an excellent means of gaining the necessary anatomic knowledge of the orbit.<sup>3</sup>

# **Optimal Management of Patients Undergoing Ophthalmic Regional Anesthesia**

The advantages of regional anesthesia easily surpass those of general anesthesia, in terms of safety, efficacy, and patient comfort. All patients require a thorough preoperative assessment, including history and physical examination with open communication with the patients about risks and potential complications of the procedure. Each patient is expected to provide a list of all current medications to ensure that essential therapy is continued through the perioperative period and to minimize the risk of drug interactions. Laboratory and radiologic investigations are ordered only when indicated and appropriate to the management of the case.<sup>4</sup> The majority of patients presenting for ophthalmic surgery are elderly and many of them have hypertension, coronary artery disease, chronic obstructive pulmonary disease, diabetes, and obesity, which present additional challenges to the operating team. Every effort must be made to have patients in the best possible medical condition before surgery. Most ophthalmic surgery is elective, therefore there is ample opportunity to optimize patients' medical conditions in advance.

The monitoring requirements for ophthalmic anesthesia/surgery, in the awake patient, are no different than those required for procedures being performed under general anesthesia.<sup>5</sup> The elderly require less sedation at the time of surgery than do young patients, and take the discomforts of life "in their stride." If sedation is required, it must be prescribed judiciously and in small increments so that the patient will be comfortable yet remain alert, calm, and cooperative. The advantages of regional anesthesia can be quickly negated with excessive use of sedation.<sup>6</sup> A recent multicenter study confirmed that intravenous anesthetic agents administered to reduce pain and anxiety are associated with an increased incidence of side effects and adverse medical events.<sup>7</sup> Incomplete regional anesthesia is best managed with block supplementation until complete; to operate in the presence of obvious block failure is to subject the patient to an unpleasant and stressful experience. It is hazardous and inappropriate to use intravenous sedation to cover up for gross block inadequacy.

In cataract surgery, a precise axial length measurement of the eye is usually available because it is required for intraocular lens diopter power calculation. It is of the utmost importance to know the axial length of the eye in advance of needle placement to reduce the risk of globe perforation in those patients with longer-than-average axial lengths.

## **Complications of Ophthalmic Regional Anesthesia**

#### Hemorrhage

Retrobulbar hemorrhages vary in severity. Some are of venous origin and spread slowly. Signs of severe arterial hemorrhage are a rapid and taut orbital swelling, marked proptosis with immobility of the globe, and massive blood staining of the lids and conjunctiva.<sup>8</sup> Serious impairment of the vascular supply to the globe may result.<sup>9</sup> More usually, however, an excellent surgical outcome can be achieved.<sup>10,11</sup> Bleeding can be minimized and confined by rapid application of digital pressure over a gauze pad applied to the closed lids, and by constant vigilance and keen observation of the patient immediately after needle withdrawal. The incidence of serious retrobulbar bleeding is reported to be in the range of 1%-3% in one article<sup>12</sup> and as 0.44% in a series of 12,500 cases.<sup>13</sup> Gentle and smooth needle insertion without pivotal or slicing movement is less likely to cause bleeding.<sup>12,13</sup> A strong argument can be made in favor of using small-gauge, disposable needles as opposed to larger-gauge needles,<sup>14-16</sup> on the grounds that if a vessel is perforated, the amount of bleeding that occurs is reduced and less precipitous because of a smaller tear in the vessel. Furthermore, patients tolerate smaller-gauge needles and usually do not experience pain or require sedation during needle placement.

Blood vessels are smaller in the anterior orbital region than in the posterior region. In the interest of avoiding hemorrhage, sites that are relatively avascular are preferred for needle placement. The inferior temporal quadrant and directly nasally in the compartment that is on the nasal side of the medial rectus muscle<sup>17</sup> are recommended. The superior nasal quadrant of the orbit should be avoided because the end vessels of the ophthalmic arterial system are located there, as is the complex trochlear mechanism of the superior oblique muscle. Because orbital blood vessels are largest in the posterior orbit, deep needle placement must be avoided if at all possible (see next section).

#### Brainstem Anesthesia

The most likely situation that may warrant cardiopulmonary resuscitation in ophthalmic regional anesthesia is brainstem anesthesia, which is a form of central nervous system (CNS) toxicity.<sup>18</sup> Brainstem anesthesia is not caused by increasing levels of local anesthetics in the systemic circulation (including CNS) but by direct spread of local anesthetic to the brain from the orbit, along submeningeal pathways (Figure 6-1). The usual doses of local anesthetics used for eye surgery do not result in plasma levels of local anesthetic that result in systemic toxicity.

Brainstem anesthesia is reported to occur in 1 in 350-500 intraconal local anesthesia injections.<sup>18</sup> Typically, the patient first describes symptoms within 2 minutes of the orbital injection. Frequently, the zenith is reached at 10-20 minutes and resolves over 2-3 hours. Because this is a potential complication on each occasion that orbital blocks are performed, patients should not be draped for surgery until 15 minutes have elapsed after completion of the block, otherwise identification and corrective treatment may be dangerously delayed. Ophthalmic regional anesthesia should not be performed in any location unless all the necessary monitoring and resuscitation equipment is immediately available.<sup>8,15,19-22</sup> The clinical picture of brainstem anesthesia is protean in manifestation,<sup>23</sup> producing signs that vary from mild confusion through marked shivering or convulsant behavior,<sup>24</sup> bilateral brainstem nerve palsies (including motor nerve blocking to the contralateral orbit with amaurosis),<sup>25,26</sup> dysarthria,<sup>27</sup> or hemi-, para-, or quadriplegia, with or without loss of consciousness, to apnea with marked cardiovascular instability.<sup>18,28-30</sup> Treatment of these differing manifestations of central spread includes reassurance, ventilatory support with oxygen, intravenous fluid therapy, and pharmacologic circulatory support with vagolytics, vasopressors, vasodilators, or adrenergic blocking agents as appropriate and as dictated by close monitoring of the vital signs.

Much is known about prevention of this syndrome. Unsöld and coworkers<sup>31</sup> in 1981 revealed the danger of the elevated, adducted globe, as advocated by Atkinson<sup>32</sup> during inferior temporal needle placement. This position places the optic nerve closer to the advancing needle. They demonstrated, using computed tomography studies in the fresh cadaver, that with the globe in primary gaze, the optic nerve is less vulnerable. Avoidance of deep penetration of the orbit in any technique is advisable both to prevent this and other serious block complications. Katsev et al.<sup>33</sup> advised that maximum penetration from the orbital rim should not exceed 31 mm. Modern

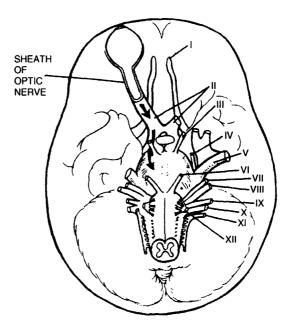

**FIGURE 6-1.** Illustration of the base of the brain and the pathway for spread of local anesthetics inadvertently injected into the subarachnoid space surrounding the optic nerve. Note that this pathway includes the cranial nerves, pons, and midbrain. (Reprinted from Javitt et al.<sup>21</sup> Copyright 1987, with permission from the American Academy of Ophthalmology.)

techniques avoid deep orbital placement and instead promote accurate injection at limited orbital depth and recommend increasing the volume of injectate in order to achieve critical blocking concentration at the apex.

### Globe Penetration and Perforation

The ability to detect subtle changes in tissue densities during needle advancement is a vital part of safe regional anesthesia; it is an acquired skill that requires experience and ongoing practice.<sup>34</sup> Needle advancement within the confines of the orbit is essentially a blind procedure and has the potential for serious complications. In view of the many eye block procedures performed annually, the incidence of globe perforation is low; however, even rare complications become significant.<sup>33</sup> The Atkinson "up and in" globe positioning<sup>30</sup> has been discredited. During inferior temporal needle insertion with the globe elevated and adducted, the optic nerve is brought closer to the needle tip and the macular area is more exposed to damage.<sup>19,29,31,34</sup> Optic nerve sheath penetration, optic nerve trauma, and ocular penetration or perforation by the needle may result. The posterior pole of the globe is endangered, particularly in the ovoid globes of myopic patients.<sup>14</sup> In patients with gross myopia (axial length greater than 29mm), there is a higher incidence of staphyloma usually located inferior to the posterior pole of the globe; single medial canthal blockade<sup>17</sup> is safer in these patients rather than inferior temporal placement.<sup>35</sup> Many serious complications are avoided by having patients direct their eyes in primary gaze position during needle placement and subsequent injection. In the literature, there was a considerable lobby for the use of dull needles to reduce the incidence of bleeding and of ocular penetration. $^{36-38}$  The superiority of blunt- over sharp-tipped needles in reducing these complications has not been demonstrated in a controlled trial.<sup>39</sup> Tactile discrimination is progressively reduced with increasing needle size; the increased resistance caused by a blunt needle is not appreciated because of the necessarily greater preload.<sup>14</sup> To avoid scleral penetration (entrance wound only) or perforation (entrance and exit wounds), the importance of block technique and needle type are stressed. "The equator of the globe, with the eye in the primary position, is the greatest diameter in the coronal plane. Any needle entering the orbital region anteriorly must be directed in such a manner as to avoid encountering the sclera. Only by accurately judging the position of the equator can a needle be inserted in safety." Penetration or perforation of the eye using larger dull needles causes more serious damage than when fine disposable needles are used.<sup>40</sup> The use of blunt-tipped needles does not protect against penetration and perforation.<sup>40,41</sup> Blunt-tipped needles are painful for the patient and require sedation during insertion, whereas fine disposable needles cause much less discomfort and sedatives are usually not required during insertion. The use of blunt-tipped, wider-gauge needles should be abandoned.42

Although there are proponents of both intraconal and periconal techniques, safe anesthesia can be accomplished using either method; likewise, serious complications can arise with either technique if performed incorrectly. A faster onset of anesthesia is achieved when blocking within the muscle cone.<sup>15,43</sup> Approximately 10% of peribulbar blocks are considered failures because they do not provide adequate ocular analgesia.<sup>44</sup> Chemosis is more common with periconal blocks.<sup>45</sup> Although it is possible to achieve effective blocks with small-volume injection at the apex of the orbit,<sup>46</sup> the risks are too great. Needles should never be advanced beyond 31 mm as measured from the orbit rim<sup>33</sup> nor should a needle advancing from an inferior temporal entry be allowed to cross the midsagittal plane of the eye (Figure 6-2).<sup>14</sup> All needles used for intraconal and periconal insertion should be orientated tangentially to the globe with the bevel opening faced toward the globe.<sup>15,47</sup> If a tangentially aligned needle contacts the sclera, globe penetration is less likely to occur than a needle approaching at a greater angle. All needles in the orbit are potentially hazardous in the wrong hands; careful supervision and training in technique have great relevance in the avoid-

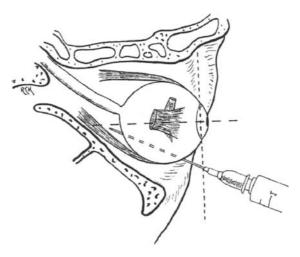

**FIGURE 6-2.** Globe in primary gaze. Fine dashed line indicates the plane of the iris; coarse dashed line indicates the midsagittal plane of the eye and the visual axis through the center of the pupil. The optic nerve lies on the nasal side of the midsagittal plane of the eye. Note how the temporal orbit rim is set back from the rest of the orbit rim at or about the globe equator, making for easy needle access to the retrobulbar compartment. A 31-mm needle is advanced beyond the equator of the globe, and then directed toward an imaginary point behind the macula, being careful not to cross the midsagittal plane of the eye. In a globe with normal axial length as illustrated here, when the needle/hub junction has reached the plane of the iris, the tip of the needle lies 5–7mm beyond the hind surface of the globe. (From Gimbel Educational Services, with permission.)

ance of serious complications.<sup>1</sup> Techniques requiring multiple needle placements are associated with an increased incidence of complications when compared with a single or reduced number of injections.

The author, with an experience of more than 33,000 retrobulbar (intracone) blocks, routinely uses and recommends a percutaneous approach from a more lateral inferior temporal entry point than frequently practiced<sup>48</sup> after preliminary local anesthesia of the skin (Figure 6-3).<sup>49</sup> By using a percutaneous entry, patients with narrow palpebral fissures, and those with excessive blinking strength, present no problem.

Ocular penetration or perforation is more likely in patients with elongated myopic eyes. Patients presenting for retinal detachment or refractive surgery (such as laser in situ keratomileusis) have a higher propensity of longer globes than patients having cataract surgery. In myopic patients, the incidence may be as high as 1 in 140.50 This complication has been reported with both the intraconal and the periconal methods. Nonakinetic anesthesia methods have been developed (see below), partly to avoid the serious complications associated with needle blocks. The diagnosis of penetration may be suspected in the presence of hypotony, poor red reflex, vitreous hemorrhage, and "poking through sensation"<sup>51</sup>; however, more than 50% of iatrogenic needle penetrations of the globe go unrecognized at the time of their occurrence.<sup>52</sup> The patient may report marked pain at the time of the penetration,<sup>53</sup> particularly if the anesthetic is inadvertently injected intraocularly. Funduscopy confirms the diagnosis, if the media are sufficiently clear. Cases involving retinal tears only, with minimal blood-staining of the vitreous, can be managed with laser photocoagulation, cryotherapy, or on occasion observation only. When so much blood is present that the fundus is not visible early vitrectomy may be indicated. Without surgical intervention, vitreous hemorrhage after penetrating injury frequently leads to proliferative vitreoretinopathy with resultant detachment of the retina. Once retinal detachment is diagnosed, whether associated with clear or cloudy media, prompt surgical treatment is indicated. The appropriate management of scleral penetration and perforation is complex and often

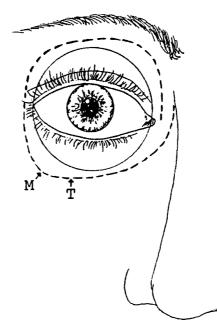

**FIGURE 6-3.** The outline of the globe is superimposed on a template of the orbit rim. The traditional inferior block injection site ("T") is just inside the orbit rim at the junction of the medial two-thirds and lateral third of the inferior orbital rim. The author's modified injection site ("M") is just inside the orbit rim at the junction of the inferior and lateral orbital rims. Injection at the modified site is best done percutaneously, the entry point on the skin being 4–5 mm inferior to the lateral canthus. (From Gimbel Educational Services, with permission.)

drawn out over some weeks involving difficult judgment calls on the part of the ophthalmologist.<sup>54</sup>

Ocular explosion associated with orbital blockade has been described.<sup>55,56</sup> This is a devastating complication with catastrophic visual outcome. It typically occurs in deeply sedated patients, after unrecognized ocular penetration, associated with the use of excessive force of local anesthetic injection. To date, eight cases have been described in the literature. There is a strong argument here to avoid deep sedation. Patients who are fully alert experience severe pain in these circumstances. The precautions described above, if followed, should greatly reduce the likelihood of this complication.

## Myotoxicity

Prolonged extraocular muscle malfunction may follow regional anesthesia of the orbit.<sup>15,57,58</sup> Diplopia and ptosis are common for 24–48 hours postoperatively when long-acting local anesthetics have been used in large volume. However, when this persists for days or weeks, or fails to recover, it may be evidence of toxic change within muscle. In those patients in whom muscle recovery is delayed more than 6 weeks, 25% turn out to be permanent. It is indeed a complication of the greatest magnitude for a patient to have an excellent optical result and end up with devastating diplopia because the eyes are misaligned. Studies of the myotoxicity of local anesthetics have been published.<sup>59-61</sup> Higher concentrations of local anesthetic agents are more likely to result in myotoxicity.<sup>61</sup> A common cause of prolonged muscle malfunction, whatever concentration has been used, is intramuscular injection.<sup>59,61-63</sup> The etiologies of these muscle malfunctions, however, include not only local anesthetic myotoxicity,<sup>59-61</sup> but also surgical trauma, inappropriately placed antibiotic injection,<sup>64</sup> and ischemic contracture of the Volkmann's type after trauma or hemorrhage.<sup>65</sup> Increasing age is associated with poor recovery from anesthesia-induced muscle damage.<sup>66</sup> It is impera-

tive to have a good three-dimensional knowledge of the anatomy of the orbit and its contents to accurately place injections. Of particular note are the number of articles indicating damage to the inferior rectus muscle,<sup>58,62-65</sup> likely caused by inadequate elevation of the needle tip from the orbit floor during attempted intracone placement (Figure 6-4). By meticulous attention to detailed placement of anesthetic needles and with precise knowledge of the anatomy of the six extraocular muscles, the incidence of muscle damage/malfunction can be eliminated. Aiming the retrobulbar needle "midway between the inferior and lateral rectus muscles" to gain clear entry into the intraconal space, avoiding trauma to the inferior rectus muscle is stressed.<sup>65</sup> Extraocular muscles are more easily avoided by using a fully inferior temporal orbital entry point for the retrobulbar injection (Figure 6-3).<sup>48</sup> This more lateral entry point for the retrobulbar block allows for easy and safe access to the intraconal space, because the temporal orbit rim is set back from the rest of the orbit rim. Inferior oblique muscle injury and trauma to its motor nerve by regional anesthesia injection have been reported.<sup>66</sup> Less frequently affected are the superior oblique,<sup>67</sup> the medial rectus,<sup>17</sup> and the lateral rectus muscles.<sup>68</sup> A persistent strabismus may be caused by contracture of an antagonist muscle reacting to an initial temporary paresis of its agonist muscle.<sup>69</sup> For additional information on this topic, please refer to Chapter 5.

### Globe Ischemia

The risk imposed on the blood supply of the globe from retrobulbar hemorrhage has been discussed above.

In intraocular surgery, it is considered advantageous if the intraocular pressure is low and pressure fluctuations are kept to a minimum.<sup>70</sup> In a previous era, it was considered particularly important to maintain a "soft eye" in the avoidance of complications, particularly suprachoroidal hemorrhage.<sup>71</sup> Phacoemulsification techniques, which require a smaller surgical incision, are associated with smaller swings in intraocular pressure than the older intracapsular or extracapsular methods. After completion of regional anesthetic blocks, mechanical orbital decompression devices<sup>72-75</sup> are frequently used to promote ocular hypotony and a reduction in vitreous volume,<sup>76</sup> especially when larger volumes of orbital injectate have been used (as in periconal blocks). Because blood flow to the retina, choroid, and optic nerve depend on the balance between the intraocular pressure and the mean local arterial blood pressure,

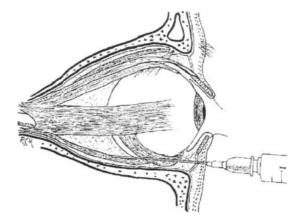

**FIGURE 6-4.** A straight 31-mm needle being advanced from the inferotemporal quadrant in an attempt to enter the intraconal space has failed to adequately clear the orbit floor. The needle tip has entered the belly of the inferior rectus muscle. Hemorrhage into the muscle with subsequent fibrosis, or intramuscular injection of local anesthetic with subsequent myotoxicity, may result in prolonged or permanent imbalance between the superior and inferior rectus muscles and vertical diplopia. (From Gimbel Educational Services, with permission.)

it is possible for these devices to induce global ischemia.<sup>77,78</sup> In the presence of significant local arterial disease, orbital hemorrhage, or in patients with glaucoma, vascular occlusion may result.<sup>79</sup> It may be prudent to omit epinephrine from the anesthesia injectate in these cases.<sup>14,43</sup>

## **Optic Nerve Damage**

Injection at the orbital apex, as was advocated in the distant past,<sup>46</sup> has the potential of frank optic nerve injury (Figure 6-5). The needle length introduced beyond the orbital rim for both intraconal and periconal injections should not exceed 31 mm to assuredly avoid damage to the optic nerve in all patients.<sup>33</sup> In the execution of orbital blocks, it is possible for the needle tip to enter the optic nerve sheath and produce not only brainstem anesthesia, as described above, but also tamponade of the retinal vessels within the nerve and/or the small vessels supplying the nerve itself either by the volume of drug injected or by initiating intrasheath hemorrhage.<sup>12,16,80-82</sup> Even without trauma to the optic nerve, the increased orbital pressure of retrobulbar hemorrhage may tamponade its small nutrient vessels, explaining those cases of profound visual loss in which the findings of retinal vascular occlusion were not seen and late optic atrophy developed.<sup>8,79</sup> Preexisting small vessel disease such as is seen in diabetes mellitus may increase the likelihood of this complication.

## Other Nerve Injury

It is possible for autonomic,<sup>83,84</sup> sensory, or motor nerves<sup>61</sup> in the orbit to be traumatized by a needle. The motor nerve to the inferior oblique muscle may be damaged by a needle entering insufficiently lateral (Figure 6-6) with resultant diplopia.<sup>66</sup>

## Therapeutic Misadventures (Including Systemic Toxicity)

Orbital injections of depot steroid medications and antibiotics are frequently used at the time of ophthalmic surgery for their antiinflammatory and antiinfective properties. The anesthesiologist may be asked to administer such agents and should be aware of the risks involved. Their inadvertent injection into the vitreous has serious implications.<sup>85-91</sup> In delivering steroids and antibiotics in a planned extraocular location, it is important to aspirate before injection to check for inadvertent intravascular needle-tip placement. There are many reports of retinal, ciliary, and choroidal arterial embolism of these medications, often with irreversible vision deterioration.<sup>92-94</sup> Intraocular antibiotics are used to treat established endophthalmitis and are being increasingly used prophylactically in its prevention. The preparation of the special concentration

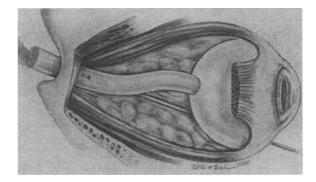

**FIGURE 6-5.** Injections into the deep orbit may perforate the optic nerve or injure other important structures, including vessels, tightly packed at the apex. (Reprinted from Katsev et al.<sup>33</sup> Copyright 1989, with permission from the American Academy of Ophthalmology.)

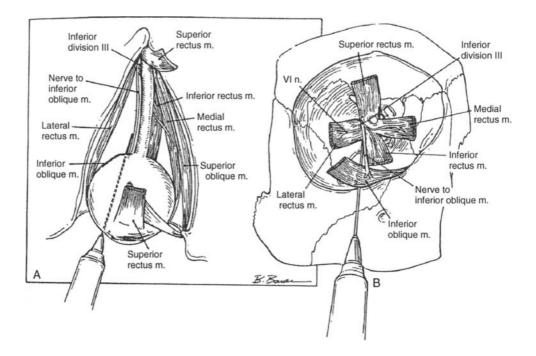

**FIGURE 6-6.** Right orbit. (A) View from above. (B) View from in front with the globe removed. Observe the proximity of the needle path to the inferior oblique muscle belly, its motor nerve, and the lateral border of the inferior rectus muscle. One or more of these three structures can be damaged by a traditionally placed retrobulbar needle. (Reprinted from Hunter et al.<sup>66</sup> Copyright 1995, with permission from the American Academy of Ophthalmology.)

required must be done correctly and is probably best delegated to a pharmacist so as to avoid devastating and irreversible retinotoxic iatrogenic damage.<sup>95</sup>

The incidence of systemic toxicity with local anesthetics is related to total dose given, vascularity of site of injection, drug used, speed of injection, and whether epinephrine has been used as an additive to delay systemic release. The amount of local anesthesia agent required to be effective in ophthalmic anesthesia is relatively small in comparison with regional anesthesia requirements for most other types of surgery, so systemic toxicity is unlikely. Unintentional intravenous injection of the total mass of local anesthetic required for an eye block if given rapidly may result in systemic toxicity with the usual target organs being those with the more excitable membranes, namely, the CNS and myocardium. Aspirating before injection and injecting slowly reduces the likelihood of this complication. Inadvertent intraarterial injection of local anesthetics with retrograde flow to the cerebral circulation may result in an acute grand mal seizure.<sup>96,97</sup>

#### Seventh Nerve Block Complications

An isolated facial nerve block is rarely necessary in modern ophthalmic practice. Complications associated with blocking of the main trunk of the facial nerve at the base of the skull have been reported.<sup>98,99</sup> In these cases, patients experienced difficulty swallowing and respiratory obstruction related to unilateral vagus, glossopharyngeal, and spinal accessory nerve blockade. For facial blockade at this site, it is prudent to inject no deeper than 12 mm and to avoid hyaluronidase in the injectate.<sup>99,100</sup> Bilateral facial nerve block is not recommended.<sup>101</sup>

#### Allergy

True allergy to local anesthetics is extremely rare.<sup>102</sup> Allergic reactions are almost exclusively confined to the ester-linked drugs. The breakdown product of the esters,

paraaminobenzoic acid, is thought to trigger an allergic reaction in certain individuals. Reaction with preservatives, such as methylparabens, in multidose vials is possible; hence, it may be better to use preservative-free vials where a history of the problem exists.<sup>103</sup> A myasthenia-like response to various agents including local anesthetics has been reported<sup>104</sup> and also two well-documented cases of true allergy to amide drugs have been reported.<sup>105,106</sup>

# **Alternative Methods of Ophthalmic Anesthesia**

Ongoing reports of the rare but serious complications of intraconal anesthesia stimulated editorials and reintroduced the concept of alternative nonakinetic methods of regional anesthesia for ophthalmic surgery.<sup>107,108</sup> These fall into three groups: subconjunctival (perilimbal)<sup>107,109-112</sup>; injection of local anesthetic by needle or cannula within Tenon's capsule<sup>113-116</sup>; and solely topical corneoconjunctival anesthesia.<sup>117-119</sup> With these methods, the surgeon encounters a varying degree of muscle action affecting the globe and lids, and sensitivity of intraocular contents (particularly the iris and ciliary muscle with solely topical anesthesia).<sup>109</sup> A systematic search of the literature concluded that retrobulbar block provided better pain control than topical anesthesia.<sup>120</sup>

# **Anticoagulants and Antiplatelet Therapy**

It has been common practice in surgery, including ophthalmic, to reduce or discontinue anticoagulant therapy for some days before an operation. Whereas this action may be appropriate for more major ophthalmic surgical procedures, such as scleral buckling, its advisability for the cataract surgery patient has been questioned.<sup>121,122</sup> Discontinuation of anticoagulant medication may result in thrombotic complications such as cerebral vascular accident, pulmonary embolism, and death.<sup>123</sup> In two reports, the minor hemorrhagic complications associated with continuance of anticoagulants had no long-term effects on visual acuity.<sup>124,125</sup> This implies that the risk of stopping anticoagulants for this type of surgery is probably greater than any risk imposed by their continuance. A recent publication reviews the current literature.<sup>126</sup> Patients receiving antiplatelet therapy may also continue their drugs through cataract surgery if medical reasons dictate.<sup>127</sup>

# References

- 1. Hawkesworth NR. Peribulbar anaesthesia [letter]. Br J Ophthalmol 1992;76:254.
- 2. Kopacz DJ, Neal JM, Pollock MD. The regional anesthesia "learning curve." What is the minimum number of epidural and spinal blocks to reach consistency? Reg Anesth 1996;21:182–190.
- 3. Wong DHW. Regional anaesthesia for intraocular surgery [review]. Can J Anaesth 1993;40:635-657.
- 4. Schein OD, Katz J, Bass E, et al. The value of routine preoperative medical testing before cataract surgery: a randomized trial. N Engl J Med 2000;342:168-175.
- 5. Rubin AP. Anaesthesia for cataract surgery time for change? [editorial] Anaesthesia 1990;45:717–718.
- Smith DC, Crul JF. Oxygen desaturation following sedation for regional analgesia. Br J Anaesth 1989;62:206-209.
- 7. Katz J, Feldman MA, Bass EB, et al. Adverse intraoperative medical events and their association with anesthesia management strategies in cataract surgery. Ophthalmology 2001;108(10):1721-1726.
- 8. Feibel RM. Current concepts in retrobulbar anesthesia. Surv Ophthalmol 1985;30: 102-110.

- 9. Puustjarvi T, Purhonen S. Permanent blindness following retrobulbar hemorrhage after peribulbar anesthesia for cataract surgery. Ophthalmic Surg 1992;23:450-452.
- 10. Ahmed S, Grayson MC. Retrobulbar haemorrhage: when should we operate? Eye 1994;8:336-338.
- 11. Cionni RJ, Osher RH. Retrobulbar hemorrhage. Ophthalmology 1991;98:1153-1155.
- Morgan CM, Schatz H, Vine AK, et al. Ocular complications associated with retrobulbar injections. Ophthalmology 1988;95:660–665.
- 13. Edge KR, Nicoll JMV. Retrobulbar hemorrhage after 12,500 retrobulbar blocks. Anesth Analg 1993;76:1019–1022.
- 14. Grizzard WS. Ophthalmic anesthesia. In: Reinecke RD, ed. Ophthalmology Annual. New York: Raven Press; 1989:265-294.
- 15. Hamilton RC, Gimbel HV, Strunin L. Regional anaesthesia for 12,000 cataract extraction and intraocular lens implantation procedures. Can J Anaesth 1988;35:615-623.
- Pautler SE, Grizzard WS, Thompson LN, Wing GL. Blindness from retrobulbar injection into the optic nerve. Ophthalmic Surg 1986;17:334-337.
- 17. Hustead RF, Hamilton RC, Loken RG. Periocular local anesthesia: medial orbital as an alternative to superior nasal injection. J Cataract Refract Surg 1994;20:197-201.
- Hamilton RC. Brain-stem anesthesia as a complication of regional anesthesia for ophthalmic surgery. Can J Ophthalmol 1992;27:323-325.
- 19. Fletcher SJ, O'Sullivan G. Grand mal seizure after retrobulbar block. Anaesthesia 1990;45:696.
- 20. Hamilton RC. Brain stem anesthesia following retrobulbar blockade. Anesthesiology 1985;63:688-690.
- 21. Javitt JC, Addiego R, Friedberg HL, et al. Brain stem anesthesia after retrobulbar block. Ophthalmology 1987;94:718–724.
- 22. Morgan GE. Retrobulbar apnea syndrome: a case for the routine presence of an anesthesiologist [letter]. Reg Anesth 1990;15:106-107.
- 23. Jackson K, Vote D. Multiple cranial nerve palsies complicating retrobulbar eye block. Anaesth Intensive Care 1998;26:662-664.
- 24. Lee DS, Kwon NJ. Shivering following retrobulbar block. Can J Anaesth 1988; 35:294-296.
- 25. Friedberg HL, Kline OR. Contralateral amaurosis after retrobulbar injection. Am J Ophthalmol 1986;101:688-690.
- 26. Antoszyk AN, Buckley EG. Contralateral decreased visual acuity and extraocular muscle palsies following retrobulbar anesthesia. Ophthalmology 1986;93:462–465.
- 27. Rosen WJ. Brainstem anesthesia presenting as dysarthria. J Cataract Refract Surg 1999;25:1170-1171.
- Ahn JC, Stanley JA. Subarachnoid injection as a complication of retrobulbar anesthesia. Am J Ophthalmol 1987;103:225-230.
- 29. Nicoll JM, Acharya PA, Ahlen K, et al. Central nervous system complications after 6000 retrobulbar blocks. Anesth Analg 1987;66:1298-1302.
- Ruusuvaara P, Setala K, Tarkkanen A. Respiratory arrest after retrobulbar block. Acta Ophthalmol (Copenh) 1988;66:223-225.
- 31. Unsöld R, Stanley JA, DeGroot J. The CT-topography of retrobulbar anesthesia. Albrecht Von Graefes Arch Klin Exp Ophthalmol 1981;217:125-136.
- 32. Atkinson WS. Retrobulbar injection of anesthetic within the muscular cone (cone injection). Arch Ophthalmol 1936;16:494–503.
- 33. Katsev DA, Drews RC, Rose BT. An anatomic study of retrobulbar needle path length. Ophthalmology 1989;96:1221-1224.
- Brown DL, Wedel DJ. Introduction to regional anesthesia. In: Miller RD, ed. Anesthesia. 3rd ed. New York: Churchill Livingstone; 1990:1369–1375.
- Vivian AJ, Canning CR. Scleral perforation with retrobulbar needles. Eur J Implant Ref Surg 1993;5:39-41.
- Liu C, Youl B, Moseley I. Magnetic resonance imaging of the optic nerve in extremes of gaze. Implications for the positioning of the globe for retrobulbar anaesthesia. Br J Ophthalmol 1992;76:728-733.
- 35. Vohra SB, Good PA. Altered globe dimensions of axial myopia as risk factors for penetrating ocular injury during peribulbar anaesthesia. Br J Ophthalmol 2000;85: 242-245.
- 36. Callahan A. Ultrasharp disposable needles [letter]. Am J Ophthalmol 1966;62:173.

- 37. Davis DB, Mandel MR. Posterior peribulbar anesthesia: an alternative to retrobulbar anesthesia. J Cataract Refract Surg 1986;12:182-184.
- 38. Kimble JA, Morris RE, Witherspoon CD, Feist RM. Globe perforation from peribulbar injection. Arch Ophthalmol 1987;105:749.
- 39. Dhaliwal R, Demediuk OM. A comparison of peribulbar and retrobulbar anesthesia for vitreoretinal surgical procedures [comment]. Arch Ophthalmol 1996;114:502.
- 40. Grizzard WS, Kirk NM, Pavan PR, Antworth MV, Hammer ME, Roseman RL. Perforating ocular injuries caused by anesthesia personnel. Ophthalmology 1991;98:1011–1016.
- 41. Hay A, Flynn HW, Hoffman JI, Rivera AH. Needle penetration of the globe during retrobulbar and peribulbar injections. Ophthalmology 1991;98:1017-1024.
- 42. Gardner S, Ryall D. Local anaesthesia within the orbit. Curr Anaesth Crit Care 2000; 11:299-305.
- Loots JH, Koorts AS, Venter JA. Peribulbar anesthesia. A prospective statistical analysis of the efficacy and predictability of bupivacaine and a lignocaine/bupivacaine mixture. J Cataract Refract Surg 1993;19:72-76.
- 44. McGoldrick KE. Anesthesia for Ophthalmic and Otolaryngologic Surgery. Philadelphia: Saunders; 1992:272–290.
- 45. Weiss JL, Deichman CB. A comparison of retrobulbar and periocular anesthesia for cataract surgery. Arch Ophthalmol 1989;107:96-98.
- Gifford H. Motor block of extraocular muscles by deep orbital injection. Arch Ophthalmol 1949;41:5-19.
- 47. Gills JP, Loyd TL. A technique of retrobulbar block with paralysis of orbicularis oculi. J Am Intraocul Implant Soc 1983;9:339-340.
- 48. Hamilton RC. Retrobulbar block revisited and revised. J Cataract Refract Surg 1996; 22:1147-1150.
- 49. Hamilton RC. Retrobulbar anesthesia. Operative techniques in cataract and refractive surgery. 2000;3:116-121.
- 50. Duker JS, Belmont JB, Benson WE, et al. Inadvertent globe perforation during retrobulbar and peribulbar anesthesia. Ophthalmology 1991;98:519-526.
- 51. Gentili ME, Brassier J. Is peribulbar block safer than retrobulbar? [letter] Reg Anesth 1992;17:309.
- 52. Ginsburg RN, Duker JS. Globe perforation associated with retrobulbar and peribulbar anesthesia. Semin Ophthalmol 1993;8:87-95.
- Seelenfreund MH, Freilich DB. Retinal injuries associated with cataract surgery. Am J Ophthalmol 1980;89:654–658.
- 54. Rinkoff JS, Doft BH, Lobes LA. Management of ocular penetration from injection of local anesthesia preceding cataract surgery. Arch Ophthalmol 1991;109:1421–1425.
- 55. Magnante DO, Bullock JD, Green WR. Ocular explosion after peribulbar anesthesia: case report and experimental study. Ophthalmology 1997;104:608-615.
- Bullock JD, Warwar RE, Green WR. Ocular explosions from periocular anesthetic injections. A clinical, histopathologic, experimental, and biophysical study. Ophthalmology 1999;106:2341-2353.
- 57. Carlson BM, Emerick S, Komorowski TE, Rainin EA, Shepard BM. Extraocular muscle regeneration in primates. Ophthalmology 1992;99:582–589.
- Rao VA, Kawatra VK. Ocular myotoxic effects of local anesthetics. Can J Ophthalmol 1988;23:171-173.
- Foster AH, Carlson BM. Myotoxicity of local anesthetics and regeneration of the damaged muscle fibers. Anesth Analg 1980;59:727-736.
- 60. Rainin EA, Carlson BM. Postoperative diplopia and ptosis: a clinical hypothesis on the myotoxicity of local anesthetics. Arch Ophthalmol 1985;103:1337-1339.
- 61. Yagiela JA, Benoit PW, Buoncristiani RD, Peters MP, Fort NF. Comparison of myotoxic effects of lidocaine with epinephrine in rats and humans. Anesth Analg 1981;60: 471-480.
- 62. O'Brien CS. Local anesthesia. Arch Ophthalmol 1934;12:240-253.
- 63. Ong-Tone L, Pearce WG. Inferior rectus muscle restriction after retrobulbar anesthesia for cataract extraction. Can J Ophthalmol 1989;24:162-165.
- 64. Kushner BJ. Ocular muscle fibrosis following cataract extraction. Arch Ophthalmol 1988;106:18-19.
- 65. Hamed LM. Strabismus presenting after cataract surgery. Ophthalmology 1991;98: 247-252.

- Hunter DG, Lam GC, Guyton DL. Inferior oblique muscle injury from local anesthesia for cataract surgery. Ophthalmology 1995;102:501-509.
- 67. Erie JC. Acquired Brown's syndrome after peribulbar anesthesia. Am J Ophthalmol 1990;109:349-350.
- 68. Barrere M. Cut risk of strabismus. Ophthalmol Times 1995; March 27-April 2:12.
- 69. Grimmett MR, Lambert SR. Superior rectus muscle overaction after cataract extraction. Am J Ophthalmol 1992;114:72–80.
- 70. Mackool RJ. Intraocular pressure fluctuations [letter]. J Cataract Refract Surg 1993; 19:563-564.
- Atkinson WS. Observations on anesthesia for ocular surgery. Trans Am Acad Ophthalmol Otolaryngol 1956;60:376-380.
- 72. Buys NS. Mercury balloon reducer for vitreous and orbital volume control. In: Emery J, ed. Current Concepts in Cataract Surgery. St. Louis: CV Mosby; 1980:258.
- 73. Davidson B, Kratz R, Mazzocco T. An evaluation of the Honan intraocular pressure reducer. J Am Intraocul Implant Soc 1979;5:237-238.
- Drews RC. The Nerf ball for preoperative reduction of intraocular pressure. Ophthalmic Surg 1982;13:761.
- 75. Gills JP. Constant mild compression of the eye to produce hypotension. J Am Intraocul Implant Soc 1979;5:52–53.
- 76. Palay DA, Stulting RD. The effect of external ocular compression on intraocular pressure following retrobulbar anesthesia. Ophthalmic Surg 1990;21:503-507.
- 77. Jay WM, Aziz MZ, Green K. Effect of Honan intraocular pressure reducer on ocular and optic nerve blood flow in phakic rabbit eyes. Acta Ophthalmol 1986;64:52-57.
- Loken RG, Coupland SG, Deschênes MC. The electroretinogram during orbital compression following intraorbital (regional) block for cataract surgery. Can J Anaesth 1994;41:802-806.
- 79. Carl JR. Optic neuropathy following cataract extraction. Semin Ophthalmol 1993;8: 144-148.
- Brod RD. Transient central retinal occlusion and contralateral amaurosis after retrobulbar anesthetic injection. Ophthalmic Surg 1989;20:643-646.
- 81. Giuffrè G, Vadala M, Manfrè L. Retrobulbar anesthesia complicated by combined central retinal vein and artery occlusion and massive vitreoretinal fibrosis. Retina 1995;15: 439-441.
- Sullivan KL, Brown GC, Forman AR, Sergott RC, Flanagan JC. Retrobulbar anesthesia and retinal vascular obstruction. Ophthalmology 1983;90:373–377.
- Lam S, Beck RW, Hall D, Creighton JB. Atonic pupil after cataract surgery. Ophthalmology 1989;96:589-590.
- 84. Saiz A, Angulo S, Fernandez M. Atonic pupil: an unusual complication of cataract surgery. Ophthalmic Surg 1991;22:20-22.
- 85. Brown GC, Eagle RC, Shakin EP, Gruber M, Arbizion VV. Retinal toxicity of intravitreal gentamicin. Arch Ophthalmol 1990;108:1740–1744.
- Campochiaro PA, Conway BP. Aminoglycoside toxicity a survey of retinal specialists: implications for ocular use. Arch Ophthalmol 1991;109:946–950.
- Jain VK, Mames RN, McGorray S, Giles CL. Inadvertent penetrating injury to the globe with periocular corticosteroid injection. Ophthalmic Surg 1991;22:508-511.
- 88. Nianiaris NA, Mandelcorn M, Baker G. Retinal and choroidal embolization following soft-tissue maxillary injection of corticosteroids. Can J Ophthalmol 1995;30:321–323.
- 89. Pendergast SD, Eliott D, Machemer R. Retinal toxic effects following inadvertent intraocular injection of Celestone Soluspan [letter]. Arch Ophthalmol 1995;113:1230-1231.
- Schlaegal TF, Wilson FM. Accidental intraocular injection of depot corticosteroids. Trans Am Acad Ophthalmol Otolaryngol 1974;78:847–855.
- Verma LK, Goyal M, Tewari HK. Inadvertent intraocular injection of depot corticosteroids. Ophthalmic Surg Laser 1996;27:73-74.
- Ellis PP. Occlusion of the central retinal artery after retrobulbar corticosteroid injection. Am J Ophthalmol 1978;85:352-356.
- McLean EB. Inadvertent injection of corticosteroid into the choroidal vasculature. Am J Ophthalmol 1975;80:835-837.
- 94. Shorr N, Seiff SR. Central retinal artery occlusion associated with periocular corticosteroid injection for juvenile hemangioma. Ophthalmic Surg 1986;17:229-231.

- 95. McDonald HR, Schatz H, Johnson RN. Aminoglycoside toxicity. Semin Ophthalmol 1993;8:136-143.
- Aldrete JA, Romo-Salas F, Arora S, Wilson R, Rutherford R. Reverse arterial blood flow as a pathway for central nervous system toxic responses following injection of local anesthetics. Anesth Analg 1978;57:428-433.
- 97. Meyers EF, Ramirez RC, Boniuk I. Grand mal seizures after retrobulbar block. Arch Ophthalmol 1978;96:847.
- Koenig SB, Snyder RW, Kay J. Respiratory distress after a Nadbath block. Ophthalmology 1988;95:1285-1287.
- Lindquist TD, Kopietz LA, Spigelman AV, Nichols BD, Lindstrom RL. Complications of Nadbath facial nerve block and review of the literature. Ophthalmic Surg 1988; 19:271-273.
- 100. Nadbath RP, Rehman I. Facial nerve block. Am J Ophthalmol 1963;55:143-146.
- Rabinowitz L, Livingston M, Schneider H, Hall A. Respiratory obstruction following the Nadbath facial nerve block [letter]. Arch Ophthalmol 1986;104:1115.
- Philip BK, Covino BG. Local and regional anesthesia. In: Wetchler BV, ed. Anesthesia for Ambulatory Surgery. 2nd ed. Philadelphia: JB Lippincott; 1991:357.
- Incaudo G, Schatz M, Patterson R, Rosenberg M, Yamamoto F, Hamburger RN. Administration of local anesthetics to patients with a history of prior adverse reaction. J Allergy Clin Immunol 1978;61:339–345.
- 104. Meyer D, Hamilton RC, Gimbel HV. Myasthenia gravis-like syndrome induced by topical ophthalmic preparations. A case report. J Clin Neuroophthalmol 1992;12: 210-212.
- 105. Brown DT, Beamish D, Wildsmith JAW. Allergic reaction to an amide local anaesthetic. Br J Anaesth 1981;53:435-437.
- McLeskey CH. Allergic reaction to an amide local anaesthetic [letter]. Br J Anaesth 1981;53:1105-1106.
- Smith RJH. Cataract extraction without retrobulbar anaesthetic injection. Br J Ophthalmol 1990;74:205–207.
- 108. Lichter PR. Avoiding complications from local anesthesia [editorial]. Ophthalmology 1988;95:565-566.
- Redmond RM, Dallas NL. Extracapsular cataract extraction without retrobulbar anaesthesia. Br J Ophthalmol 1990;74:203-204.
- 110. Hatt M. Cataract extraction with intraocular lens implantation under subconjunctival local anaesthesia. Klin Monatsbl Augenheilkd 1990;196:307-309.
- 111. Furuta M, Toriumi T, Kashiwagi K, Satoh S. Limbal anesthesia for cataract surgery. Ophthalmic Surg 1990;21:22-26.
- 112. Petersen WC, Yanoff M. Subconjunctival anesthesia: an alternative to retrobulbar and peribulbar techniques. Ophthalmic Surg 1991;22:199-201.
- 113. Swan KC. New drugs and techniques for ocular anesthesia. Trans Am Acad Ophthalmol Otolaryngol 1956;60:368-375.
- 114. Tsuneoka H, Ohki K, Taniuchi O, Kitahara K. Tenon's capsule anaesthesia for cataract surgery with IOL implantation. Eur J Implant Refract Surg 1993;5:29-34.
- 115. Stevens JD. A new local anaesthesia technique for cataract extraction by one quadrant sub-Tenon's infiltration. Br J Ophthalmol 1992;76:670-674.
- 116. Greenbaum S. Parabulbar anesthesia [letter]. Am J Ophthalmol 1992;114:776.
- 117. Dillman DM. Topical anesthesia for phacoemulsification. Ophthalmol Clin North Am 1995;8:419-427.
- 118. Novak KD, Koch DD. Topical anesthesia for phacoemulsification: initial 20-case series with one month follow-up. J Cataract Refract Surg 1995;21:672–675.
- 119. Kershner RM. Topical anesthesia for small incision self-sealing cataract surgery: a prospective evaluation of the first 100 patients. J Cataract Refract Surg 1993;19: 290-292.
- 120. Friedman DS, Bass EB, Lubomski LH, et al. Synthesis of the literature on the effectiveness of regional anesthesia for cataract surgery. Ophthalmology 2001;108: 519-529.
- 121. Hall DL, Steen WH, Drummond JW, Byrd WA. Anticoagulants and cataract surgery. Ophthalmic Surg 1988;19:221-222.
- 122. McMahan LB. Anticoagulants and cataract surgery. J Cataract Refract Surg 1988;14: 569-571.

- 123. Stone LS, Kline OR Jr, Sklar C. Intraocular lenses and anticoagulation and antiplatelet therapy. J Am Intraocul Implant Soc 1985;11:165–168.
- 124. Gainey SP, Robertson DM, Fay W, Ilstrup D. Ocular surgery on patients receiving longterm warfarin therapy. Am J Ophthalmol 1989;108:142-146.
- 125. Robinson GA, Nylander A. Warfarin and cataract extraction. Br J Ophthalmol 1989; 3:702-703.
- 126. Konstantatos A. Anticoagulation and cataract surgery: a review of the current literature. Anaesth Intensive Care 2001;29:11-18.
- 127. Shuler JD, Paschal JF, Holland GN. Antiplatelet therapy and cataract surgery. J Cataract Refract Surg 1992;18:567–571.